



JOSHI DIAGNOSTIC CENTRE

Fully Computerised Lab, Digital X-Ray,
Ultrasound, ECG, MRI, CT Scan etc.

RZ-139, Santosh Park, Near Sant Nirankari Bhawan,
Uttam Nagar, New Delhi-59



BIO-RAD

Ph.: 9210061261, 9953834404
www.joshidiagnosticcentre.com

Date	13/11/2024	Srl No.	18	Patient Id	2410240018
Name	Mrs. Lalita	Age	46 Yrs.	Reporting on	14/11/2024
Ref. By	Dr. Ramesh	Gender	Female	Printing on	14/11/2024
Sample	EDTA Blood, Serum				

HAEMATOLOGY

Test Name	Result	Unit	Normal Value
<u>COMPLETE BLOOD COUNT (CBC)</u>			
HAEMOGLOBIN (Hb)	12.80	gm/dl	11.0 - 16.5
TOTAL LEUCOCYTE COUNT (TLC)	5,100	/cumm	4000 - 11000
<u>DIFFERENTIAL LEUCOCYTE COUNT (DLC)</u>			
NEUTROPHIL	62	%	40 - 75
LYMPHOCYTE	31	%	20 - 45
EOSINOPHIL	03	%	01 - 06
MONOCYTE	04	%	02 - 10
BASOPHIL	00	%	0 - 0
R B C COUNT	4.23	Millions/cmm	3.8 - 4.8
P.C.V / HAEMATOCRIT	39.1	%	35 - 45
M C V	95.5	fl.	80 - 100
M C H	31.0	Picogram	27.0 - 31.0
M C H C	33.5	gm/dl	33 - 37
PLATELET COUNT	2.02	Lakh/cmm	1.50 - 4.50

LIVER FUNCTION TEST (LFT)

BILIRUBIN TOTAL	0.38	mg/dl	0.20 - 1.00
CONJUGATED (D. Bilirubin)	0.12	mg/dl	0.00 - 0.25
UNCONJUGATED (I.D. Bilirubin)	0.26	mg/dl	0.00 - 0.70
TOTAL PROTEIN	7.42	gm/dl	6.6 - 8.3
ALBUMIN	3.78	gm/dl	3.4 - 5.3



JOSHI DIAGNOSTIC CENTRE

Fully Computerised Lab, Digital X-Ray,
Ultrasound, ECG, MRI, CT Scan etc.

RZ-139, Santosh Park, Near Sant Nirankari Bhawan,
Uttam Nagar, New Delhi-59

Ph.: 9210061261, 9953834404
www.joshidiagnosticcentre.com



BIO-RAD

Date	13/11/2024	Srl No.	18	Patient Id	2410240018
Name	Mrs. Lalita	Age	46 Yrs.	Reporting on	14/11/2024
Ref. By	Dr. Ramesh	Gender	Female	Printing on	14/11/2024
Sample	Serum, Urine				

GLOBULIN	3.64	gm/dl	2.3 - 3.5
A/G RATIO	1.038		
SGOT	46.20	IU/L	0 - 32
SGPT	41.00	IU/L	0 - 40
ALKALINE PHOSPHATASE	83.30	U/L	42 - 128
IFCC Method			

EXTENDED KIDNEY FUNCTION TEST (RFT)

Test Name	Result	Unit	Normal Value
BLOOD UREA	30.00	mg /dl	15.0 - 45.0
SERUM CREATININE	1.07	mg%	0.5 - 1.2
SERUM URIC ACID	6.68	mg%	2.4 - 6.5
TOTAL PROTEIN	7.42	gm/dl	6.6 - 8.3
ALBUMIN	3.78	gm/dl	3.4 - 5.3
GLOBULIN	3.64	gm/dl	2.3 - 3.5
A/G RATIO	1.038		
BLOOD UREA NITROGEN (BUN)	14.019	mg%	6.0 - 20.0
SODIUM	139.10	mmol/L	136.0 - 149.0
POTASSIUM	4.27	mmol/L	3.5 - 5.5
CALCIUM	8.86	mg/dl	8.5 - 10.5

URINE EXAMINATION TEST

PHYSICAL EXAMINATION

QUANTITY	30	ml.	
COLOUR	PALE YELLOW		PALE YELLOW
TRANSPARENCY	CLEAR		CLEAR
SPECIFIC GRAVITY	1.030		1.001 - 1.030
PH	5.0		5.0 - 8.0



JOSHI DIAGNOSTIC CENTRE

Fully Computerised Lab, Digital X-Ray,
Ultrasound, ECG, MRI, CT Scan etc.

RZ-139, Santosh Park, Near Sant Nirankari Bhawan,
Uttam Nagar, New Delhi-59

Ph.: 9210061261, 9953834404
www.joshidiagnosticcentre.com



BIO-RAD

Date	13/11/2024	Srl No.	18	Patient Id	2410240018
Name	Mrs. Lalita	Age	46 Yrs.	Reporting on	14/11/2024
Ref. By	Dr. Ramesh	Gender	Female	Printing on	14/11/2024
Sample	Urine				

CHEMICAL EXAMINATION

ALBUMIN	TRACE	NIL
REDUCING SUGAR	NIL	NIL

MICROSCOPIC EXAMINATION

PUS CELLS	2-3	/HPF	0-3
RBC'S	NIL	/HPF	NIL
CASTS	NIL		None seen
CRYSTALS	NIL		None seen
EPITHELIAL CELLS	6-8	/HPF	0-5
BACTERIA	NIL		None seen
OTHERS	NIL		None seen

**** End Of Report ****



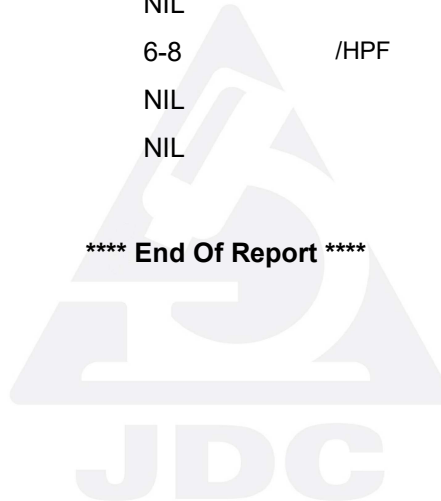

Dr. K.D GANDHI
MBBS, MD. CLINICAL PATHOLOGIST
& MICROBIOLOGIST