COKE

Application mock-up

Creazione del corpus



Upload CSV









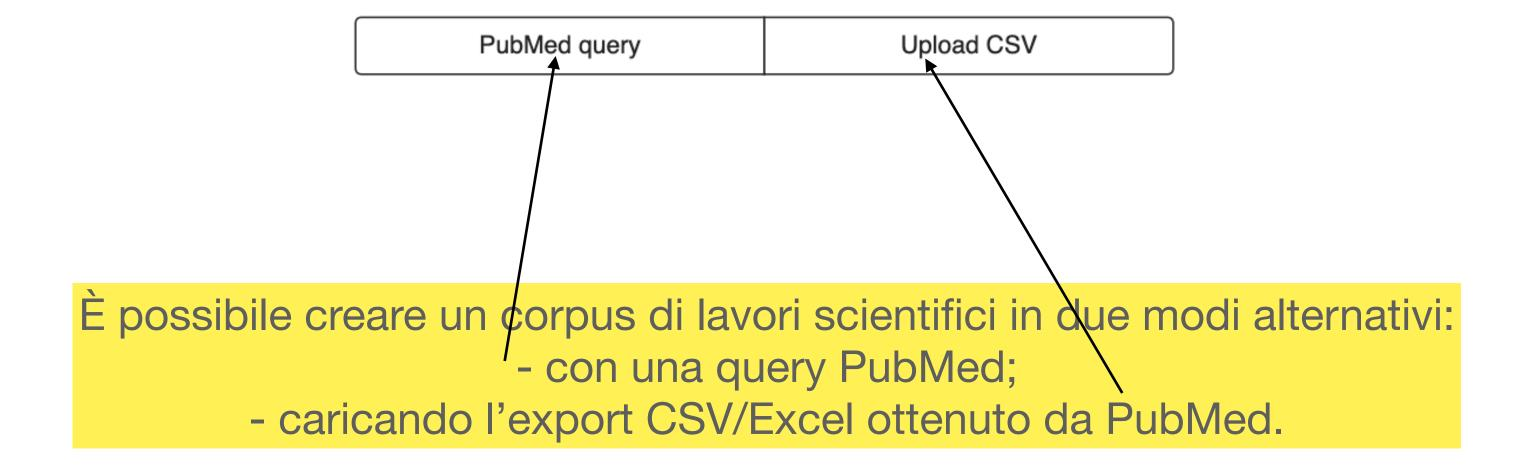

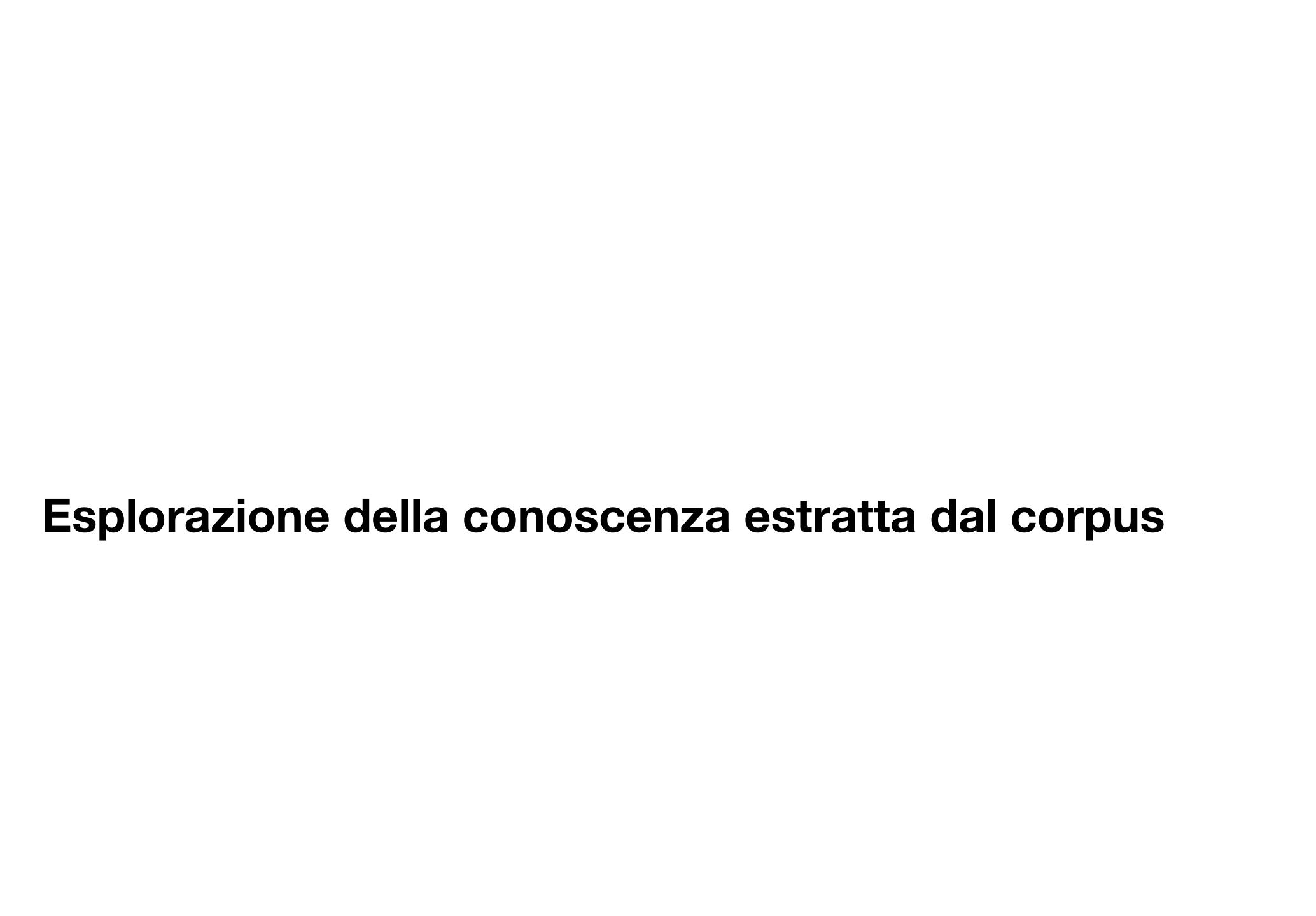

Knowledge Explorer

Aim (A) Participants (P) Intervention (I)	Outcome (O)	Method (M)	Results (R)	Conclusion (C)
---	-------------	------------	-------------	----------------







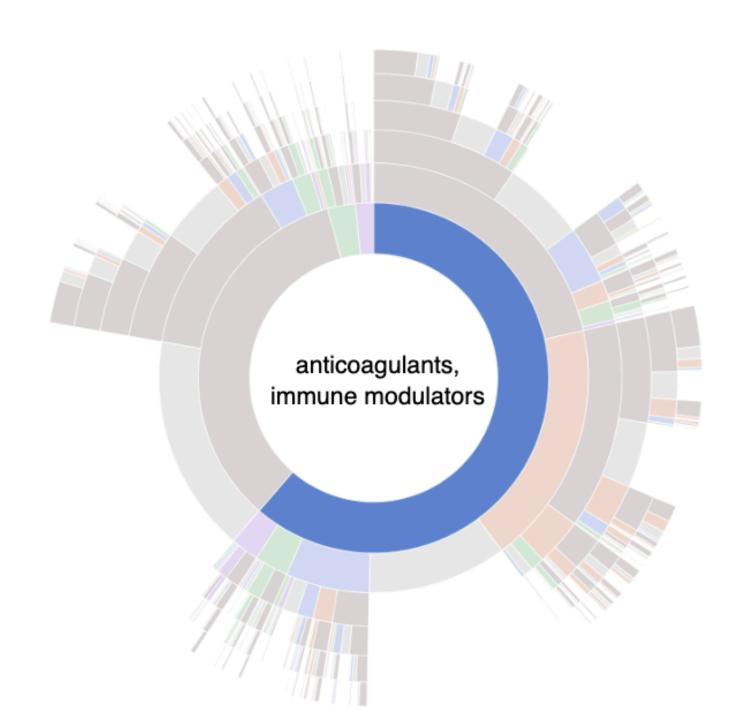

Articles

Annotations	Selection	Title	Authors	Journal	Year
	✓	xxx 1	xxx	xxx	<u>2010</u>
✓ [I, M]		ууу	ууу	ууу	2020

Explanations

- Enamel opacities on the <u>maxillary central incisors</u> were recorded two weeks apart .
- On the first occasion scoring was a ording to the criteria of the TF index and on the symmetry.
- An intraor and these TF index





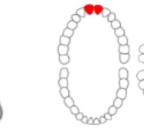

The maxillary central incisor is a human tooth in the front upper jaw, or maxilla, and is usually the most visible of all teeth in the mouth [...]

