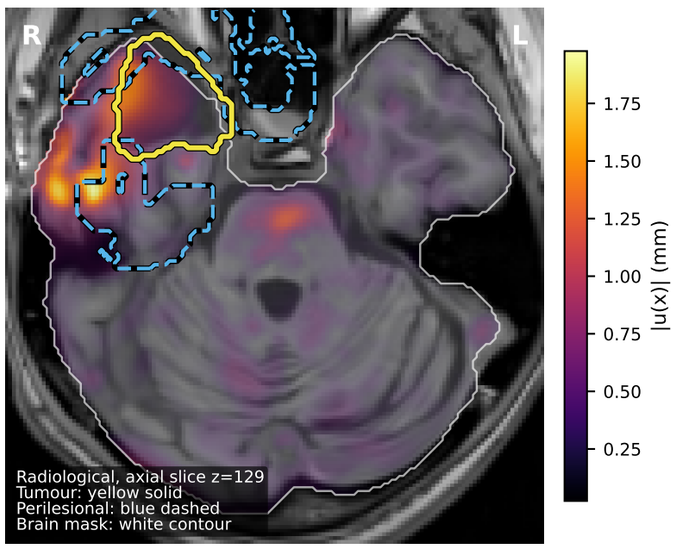
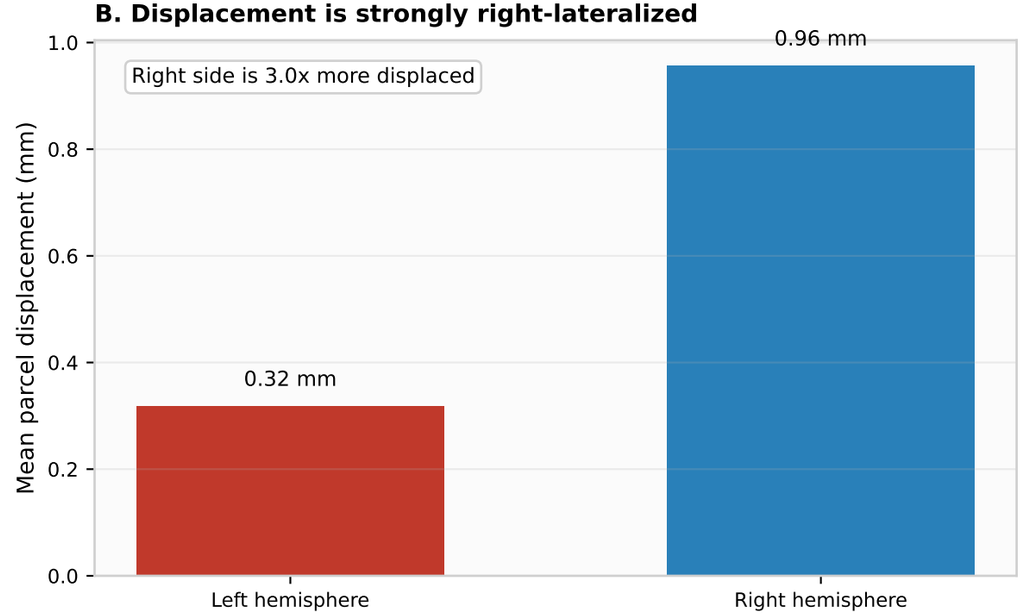
PAT16 takeaway: deformation is asymmetric, focal, and only weakly mirrored in FC

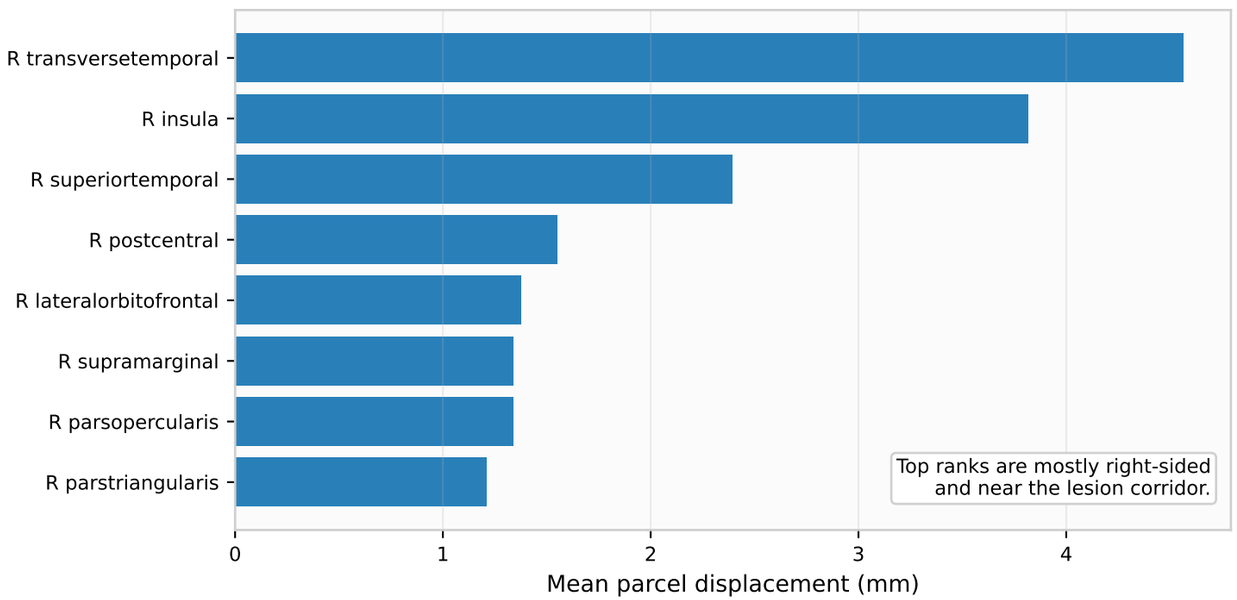
A. Pre-op tumour and displacement in post-op space



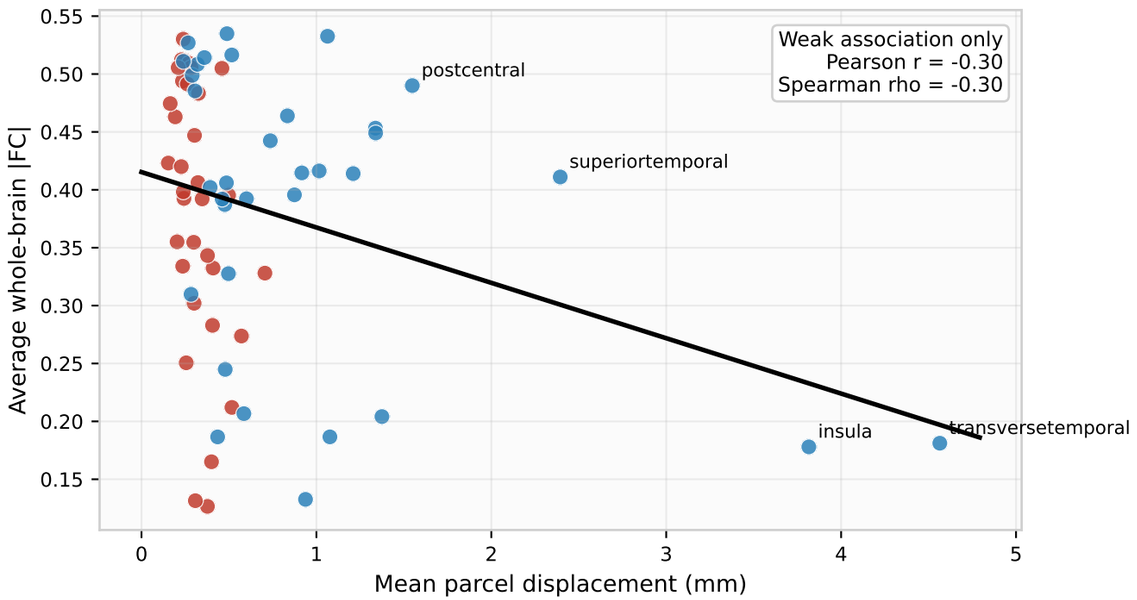
B. Displacement is strongly right-lateralized



C. The perturbation is spatially focused



D. FC changes are real but not governed by a simple rule



Biological message: the lesion perturbs a focused subset of right-sided parcels rather than rescaling the whole network uniformly.