

Kalyani Diagnostic Centre

ECG
Report

Patient ID 51

Patient Name : Not Given

Sex Not selected

Age: Not Given

Monday 21 July 2014



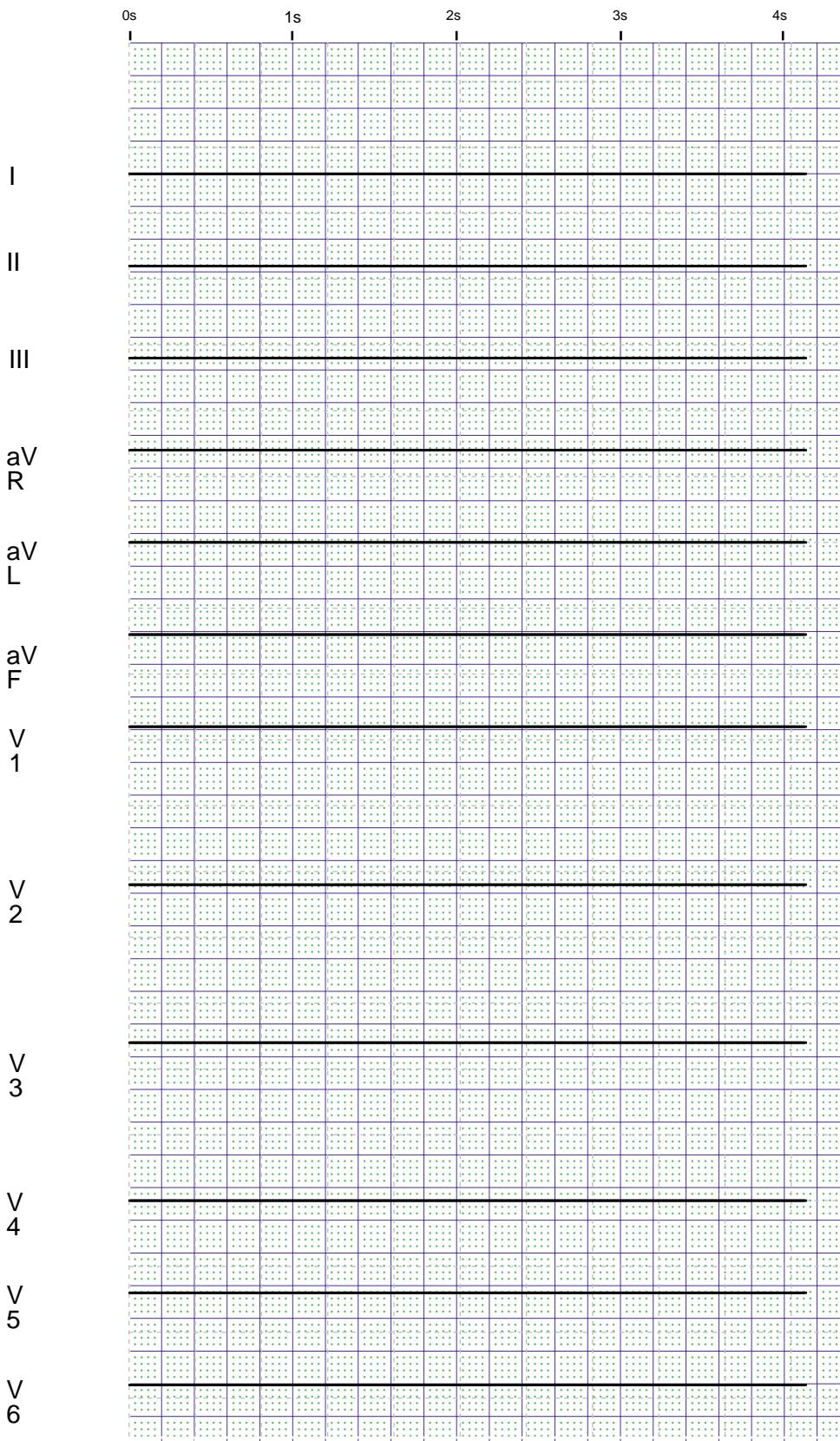

25 mm/sec

10
mm/mV

Rate
Rhythm
P-Wave:
PR Interval:
QRS Complex:
Axis
Q-Wave
QT Interval:
ST Segment:
T-Wave
Other Abnormality:

Comment