

AUTOMATED RADIOGRAPHIC DIAGNOSTIC REPORT

Patient Name:	ali	Scan ID:	#16
Age / Gender:	20 yrs / Male	Modality:	Bone
Contact:	Not on file	Body Region:	Elbow Joint
Reviewing Clinician:	System Administrator	Scan Date:	2026-09-14 15:04:12

Radiographic Imaging Comparison



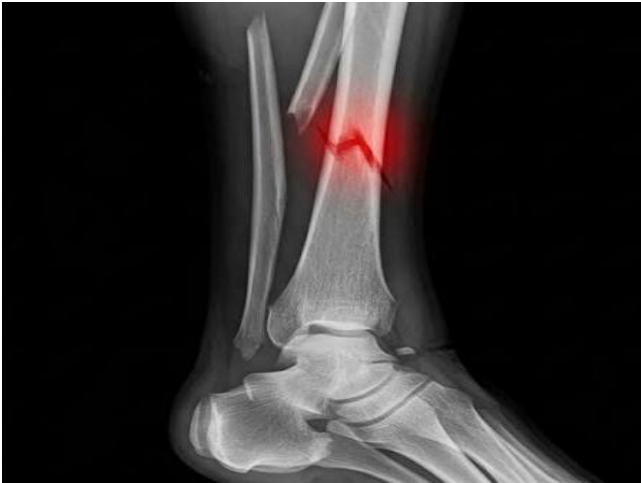

Figure 1: Original Radiograph

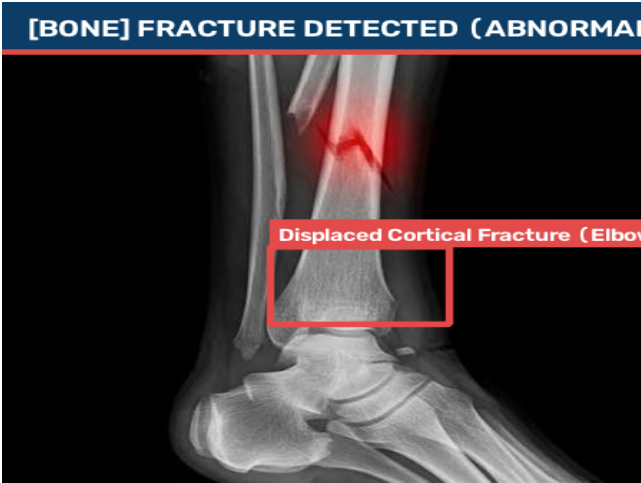

Figure 2: AI Annotated Overlay

Detailed AI Diagnostic Findings

#	Finding / Pathology	Location / Tooth #	Confidence	Diagnostic Classification
1	Displaced Cortical Fracture (Elbow Joint)	Elbow Joint	86.0%	ABNORMAL

Clinical Decision Support Disclaimer: This report was automatically produced by RadiVision AI, an assistive deep learning prototype for academic and decision-support purposes. All findings must be independently correlated and verified by a licensed radiologist or attending physician.

Prepared by: Attending Radiologist
Department of Diagnostic Radiology

Verified by: Department Chief of Radiology
RadiVision AI Clinical Decision Support