

AUTOMATED RADIOGRAPHIC DIAGNOSTIC REPORT

|                      |                      |              |                      |
|----------------------|----------------------|--------------|----------------------|
| Patient Name:        | Test Patient         | Scan ID:     | #7                   |
| Age / Gender:        | 42 yrs / Male        | Modality:    | Dental               |
| Contact:             | +1-555-0199          | Body Region: | Mandibular Panoramic |
| Reviewing Clinician: | System Administrator | Scan Date:   | 2026-09-14 12:38:42  |

Radiographic Imaging Comparison



Figure 1: Original Radiograph

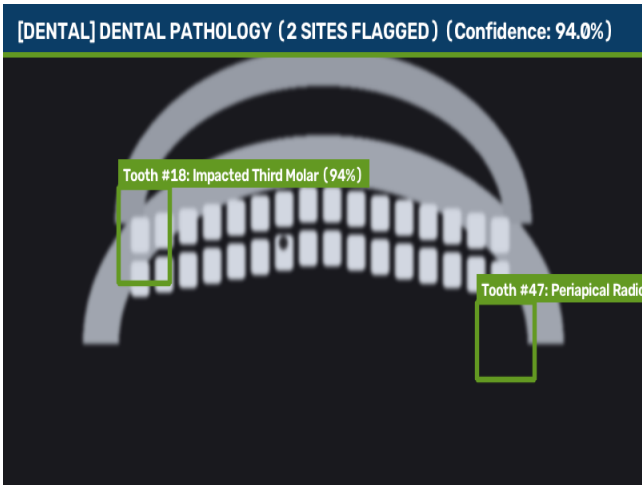

Figure 2: AI Annotated Overlay

Detailed AI Diagnostic Findings

| # | Finding / Pathology     | Location / Tooth # | Confidence | Diagnostic Classification |
|---|-------------------------|--------------------|------------|---------------------------|
| 1 | Impacted Third Molar    | Tooth #18          | 94.0%      | NORMAL                    |
| 2 | Periapical Radiolucency | Tooth #47          | 87.0%      | NORMAL                    |

Clinical Decision Support Disclaimer: This report was automatically produced by RadiVision AI, an assistive deep learning prototype for academic and decision-support purposes. All findings must be independently correlated and verified by a licensed radiologist or attending physician.

Prepared by: Muhammad Awais Mahroof (Roll No: 014)  
Department of Computer Science

Supervised by: Sir Wasim Malik  
National Excellence Institute