

AUTOMATED RADIOGRAPHIC DIAGNOSTIC REPORT

Patient Name:	Test Patient	Scan ID:	#8
Age / Gender:	42 yrs / Male	Modality:	Dental
Contact:	+1-555-0199	Body Region:	Mandibular Panoramic
Reviewing Clinician:	System Administrator	Scan Date:	2026-09-14 12:44:05

Radiographic Imaging Comparison



Figure 1: Original Radiograph

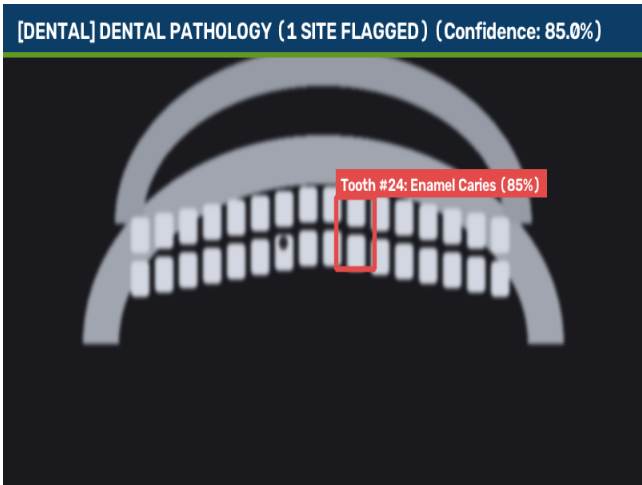

Figure 2: AI Annotated Overlay

Detailed AI Diagnostic Findings

#	Finding / Pathology	Location / Tooth #	Confidence	Diagnostic Classification
1	Enamel Caries	Tooth #24	85.0%	ABNORMAL

Clinical Decision Support Disclaimer: This report was automatically produced by RadiVision AI, an assistive deep learning prototype for academic and decision-support purposes. All findings must be independently correlated and verified by a licensed radiologist or attending physician.

Prepared by: Muhammad Awais Mahroof (Roll No: 014)
Department of Computer Science

Supervised by: Sir Wasim Malik
National Excellence Institute