RADIVERSION AI — Diagnostic Imaging Report

1. PATIENT INFORMATION

Patient Name:	Ahmad Khan	Age:	47
Patient ID:	RV-CHEST-99	Date:	15 Sep 2026
Modality:	Chest Radiograph	Location:	Islamabad

2.



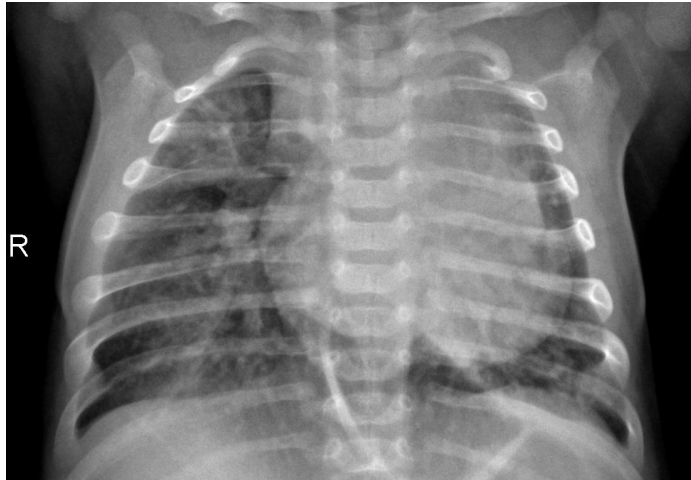

3. DIAGNOSTIC IMPRESSION

PNEUMONIA DETECTED (Abnormal) (94.2% Confidence)

4. LOCAL HEALTHCARE & SPECIALIST REFERRALS

Hospital: Shifa International Hospital

Doctor: Dr. Kamran Siddiqui, MD (Pulmonology)

Phone No: +92 51 846 4646

Email: pulmonology@shifa.com.pk

Hospital: Pakistan Institute of Medical Sciences (PIMS)

Doctor: Dr. Ayesha Farooq, MD (Internal Medicine)

Phone No: +92 51 925 5010

Email: respiratory@pims.gov.pk

Hospital: Maroof International Hospital

Doctor: Dr. Bilal Hameed, MD (Pulmonology)

Phone No: +92 51 261 1111

Email: chest_clinic@maroof.com.pk