

Representative radiographic phenotypes in NIH ChestX-ray14

(a)



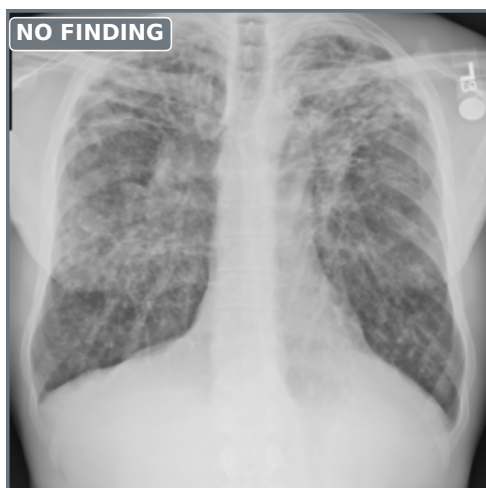

00000022 000.png

(b)



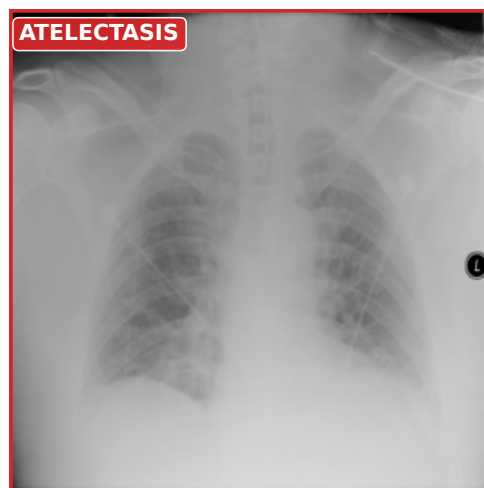

00001107 008.png

(c)



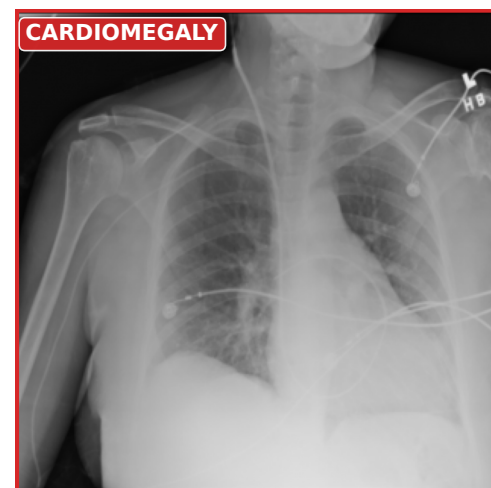

00003990 000.png

(d)



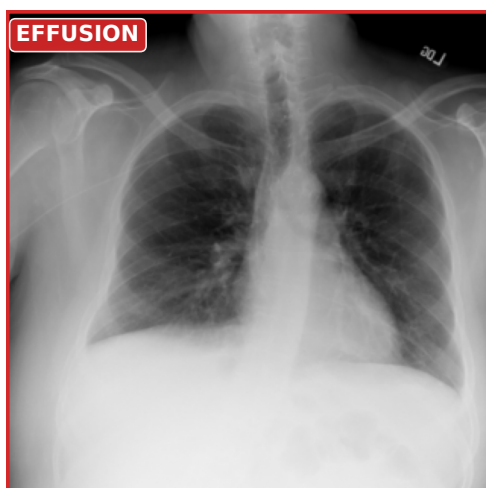

00000121 006.png

(e)



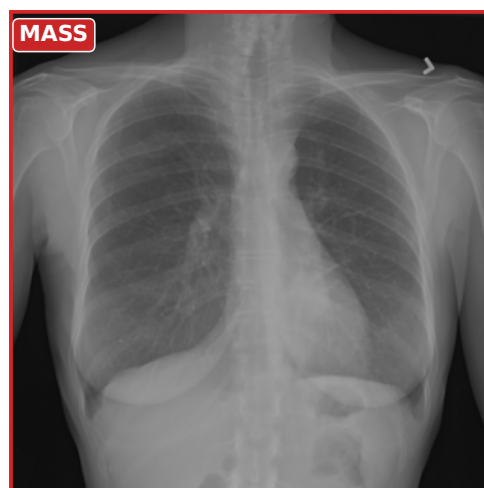

00001014 000.png

(f)



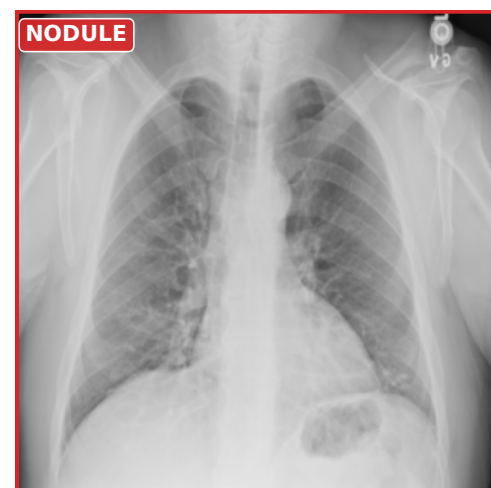

00000105 004.png

(g)



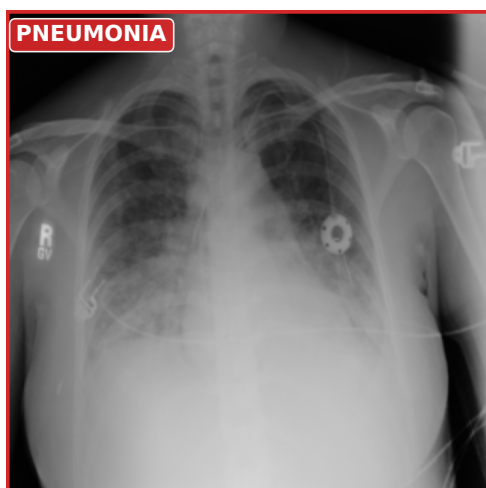

00006490 006.png

(h)



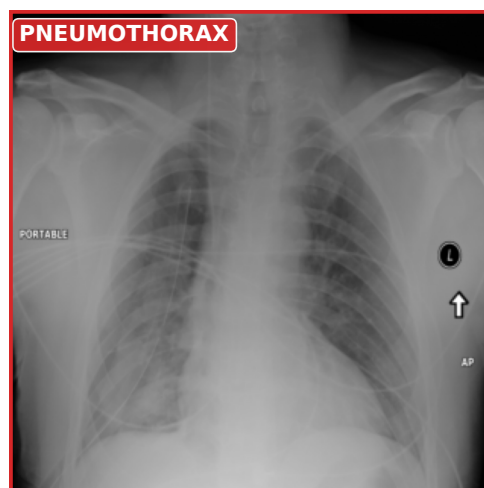

00002201 001.png

(i)



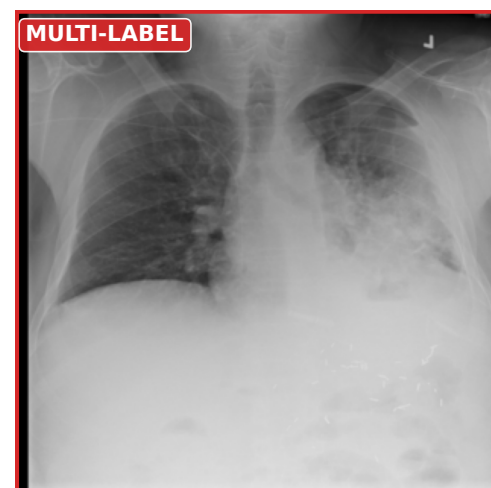

Effusion|Infiltration|Pneumothorax