

Patient Record



ID: **2016083589**

Date Regis : 22/08/2016

Name: **Ngam Cheass**

Sex: F

Age: 67 D.O.B:

Tel:

Address: Kampong Thom

History:

Visual Acuity

IOP

RE Ph REF

RE

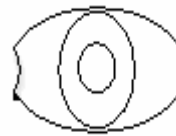
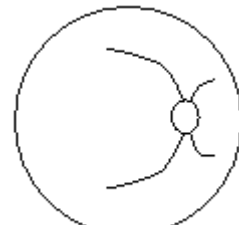

LE Ph REF

LE

RE

Clinical Findings

LE

Anterior Segment		Posterior Segment	
	1.		1.
	2.		2.
	3.		3.
	4.		4.
	5.		5.
	6.		6.

Diagnosis (ICD -10): ☐- Right Eye

☐- Left eye

☐- Both eyes

1-

Management

☐- Out patient

☐- Inpatient

☐- Surgery

Medication

1-

2-

3-

Follow up :

Times

Ophthalmologist