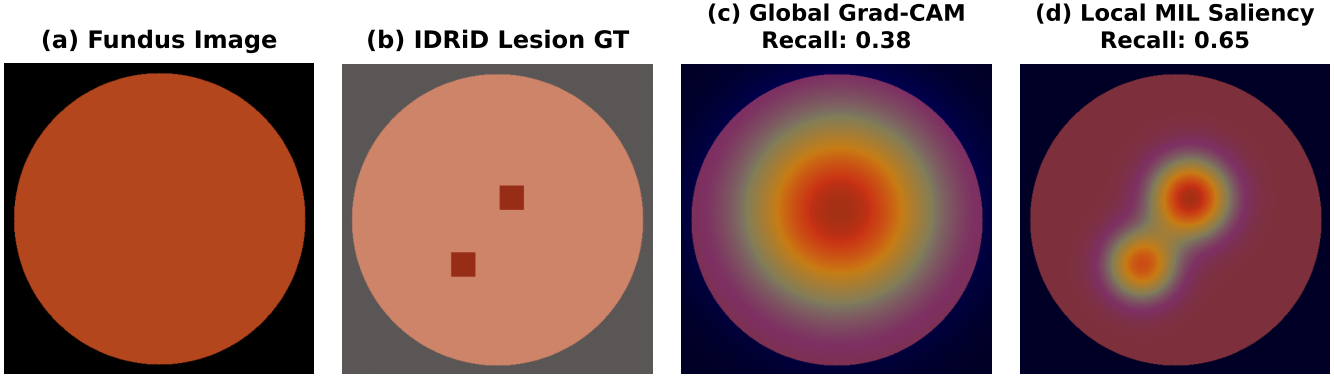

(a) Fundus Image
(b) IDRiD Lesion GT
(c) Global Grad-CAM
Recall: 0.38
(d) Local MIL Saliency
Recall: 0.65