



肚臍

腹股溝疝氣

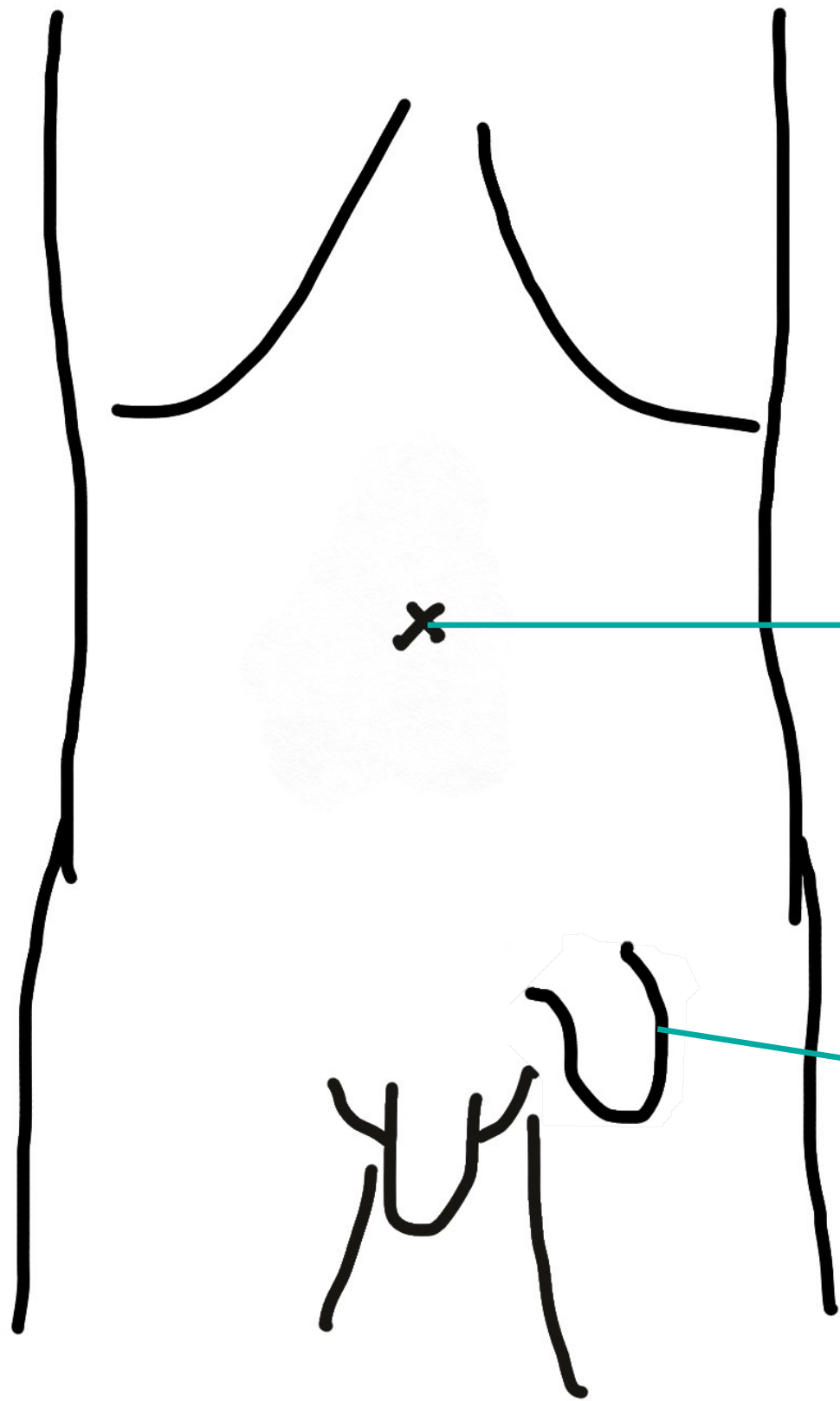

Umbilicus

Inguinal
Hernia

傳統手術

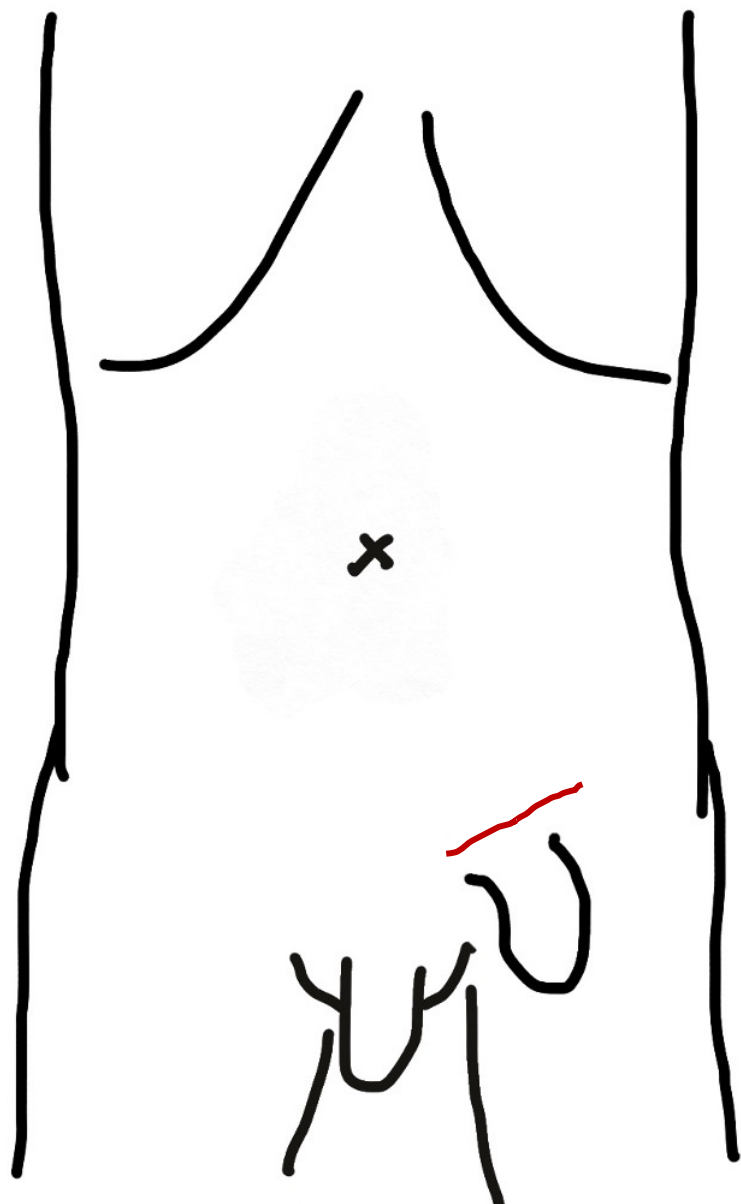

單孔腹腔鏡

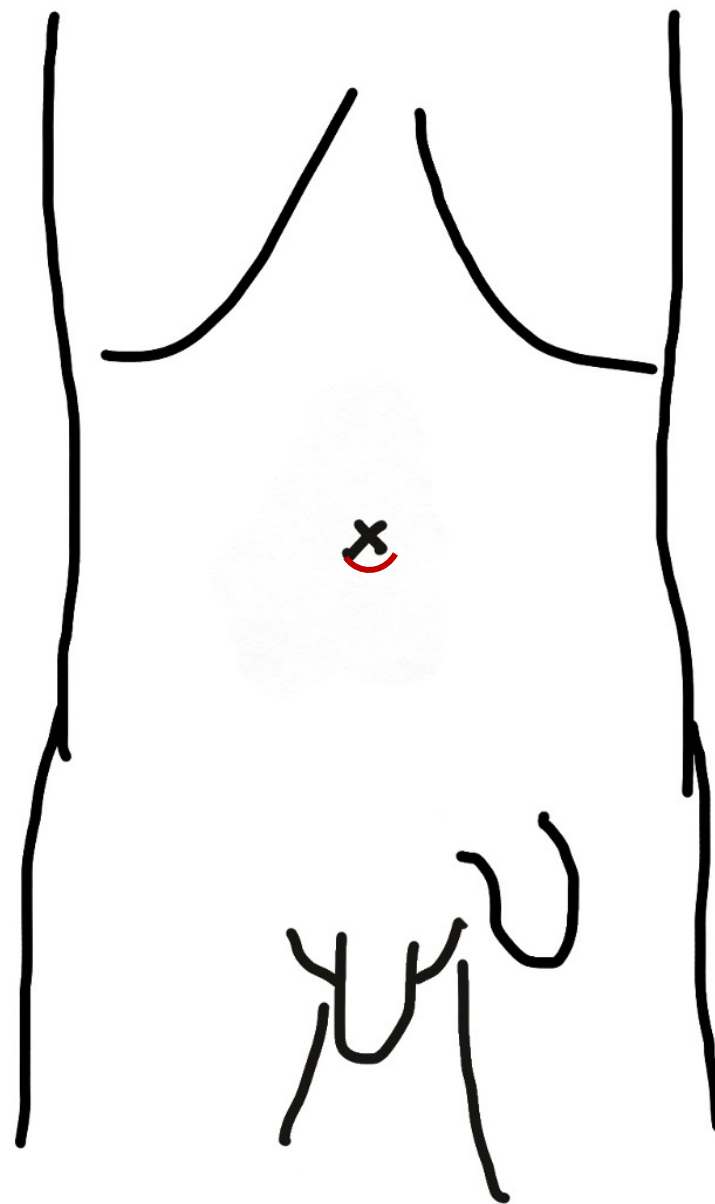

紅線為術後傷口

傳統手術

單孔腹腔镜

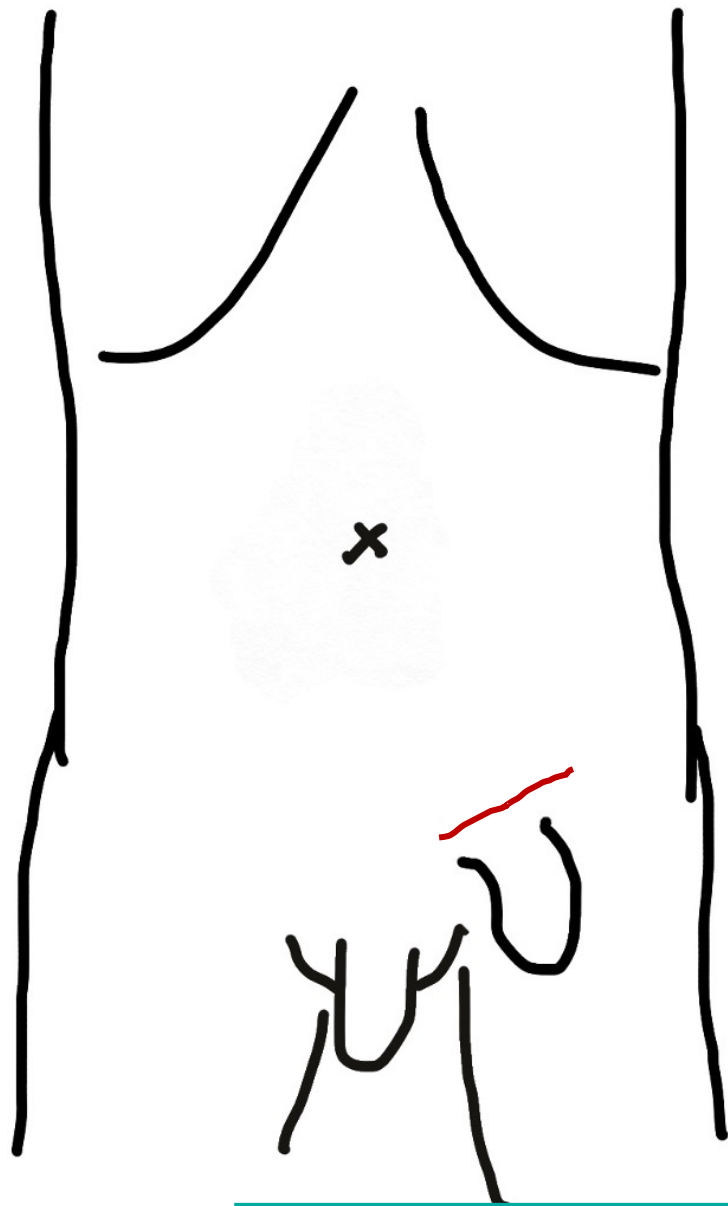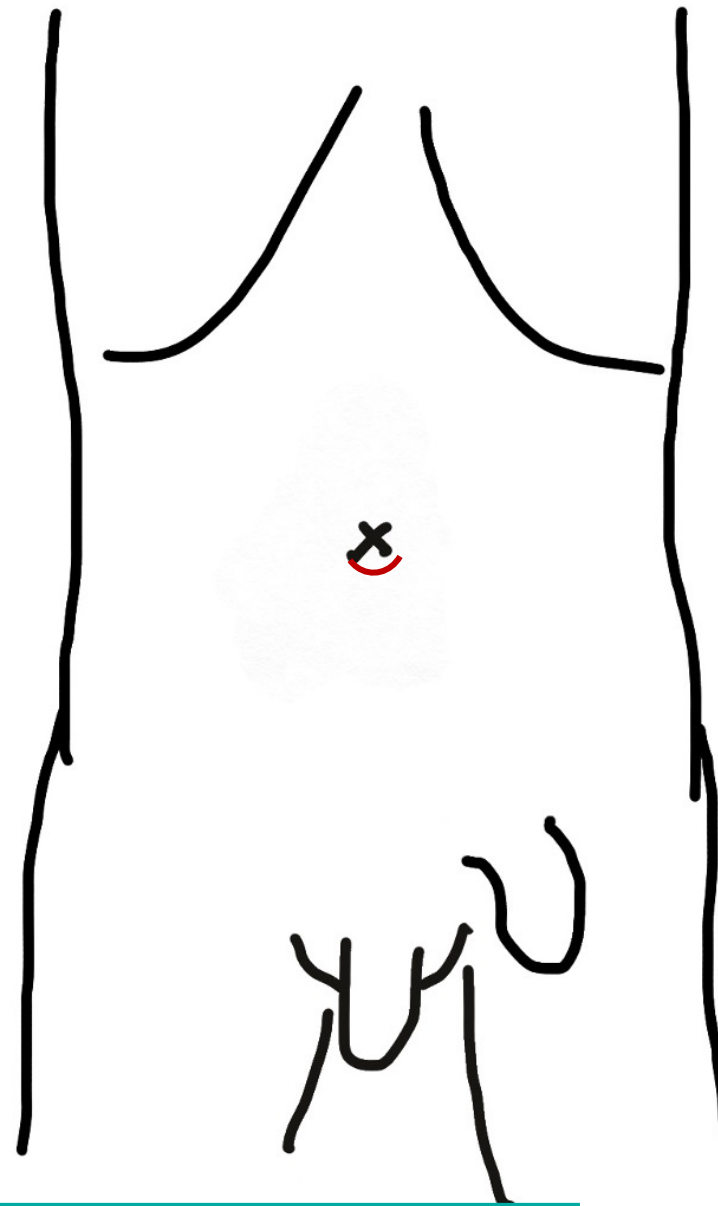

紅線為術後傷口



高雄長庚

泌尿外科

吳彥廷醫師

傳統手術

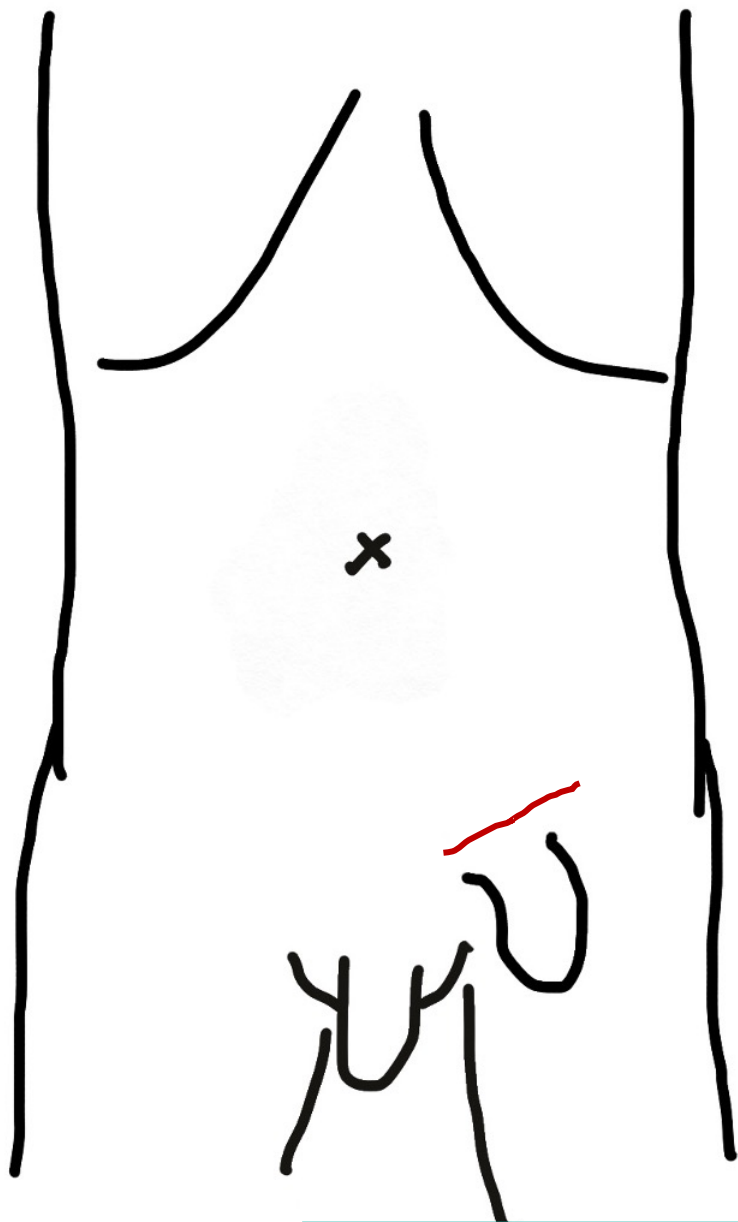

單孔腹腔鏡

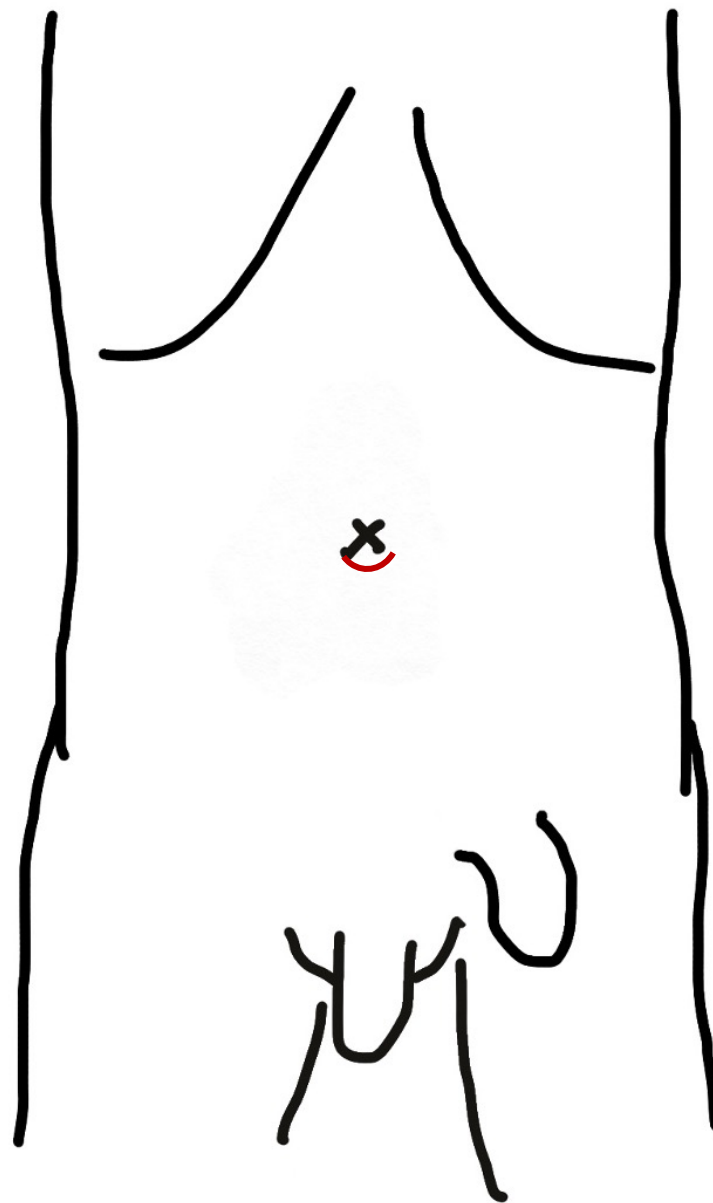

高雄長庚
泌尿外科

紅線為術後傷口

Traditional

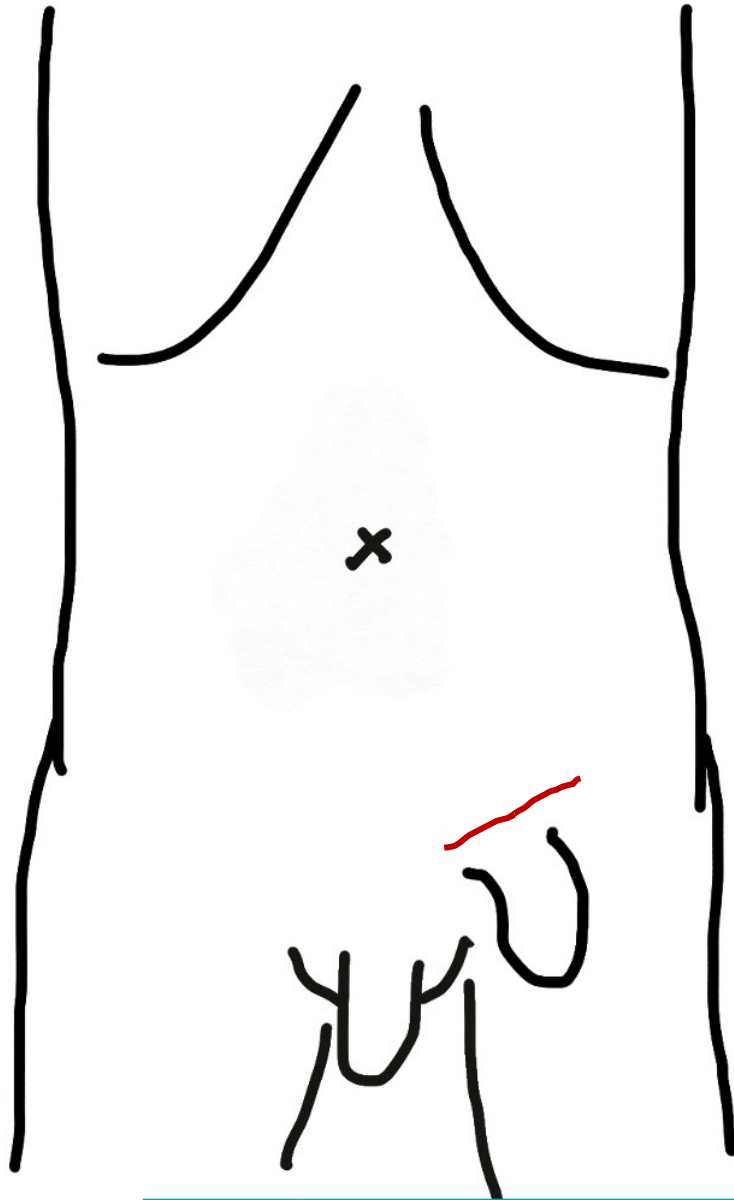

Single Incision Laparoscopic

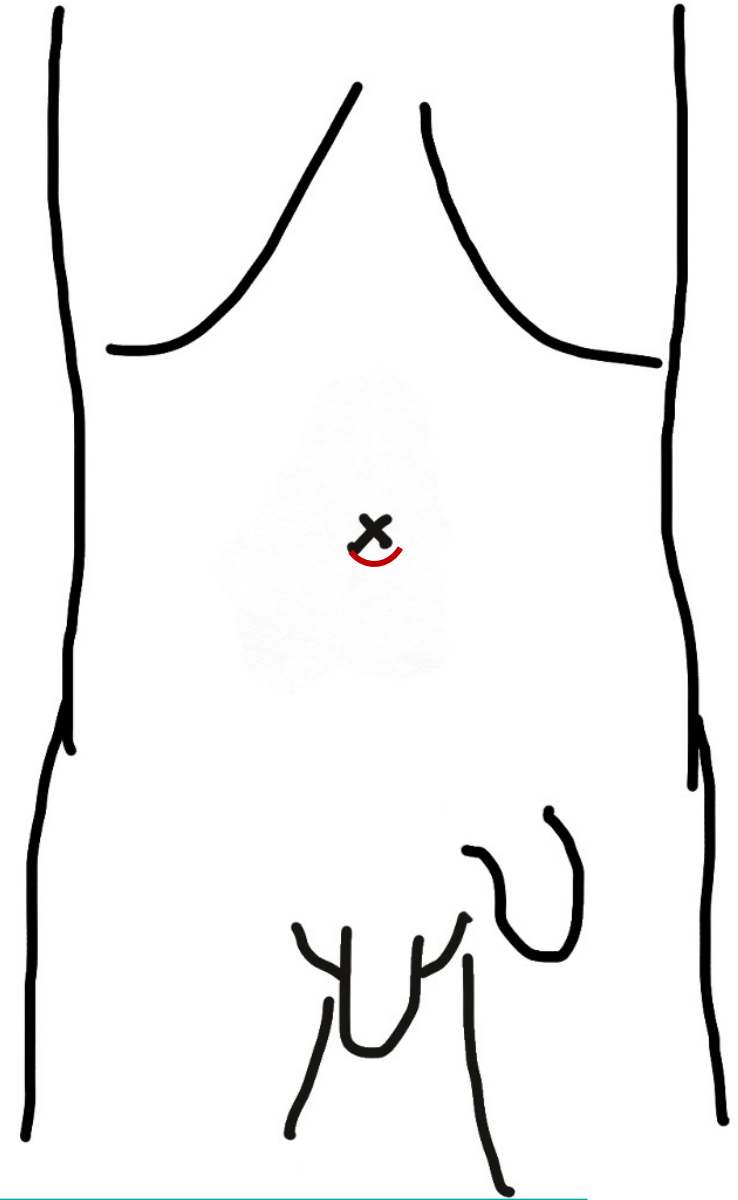

Red line: Surgical wound

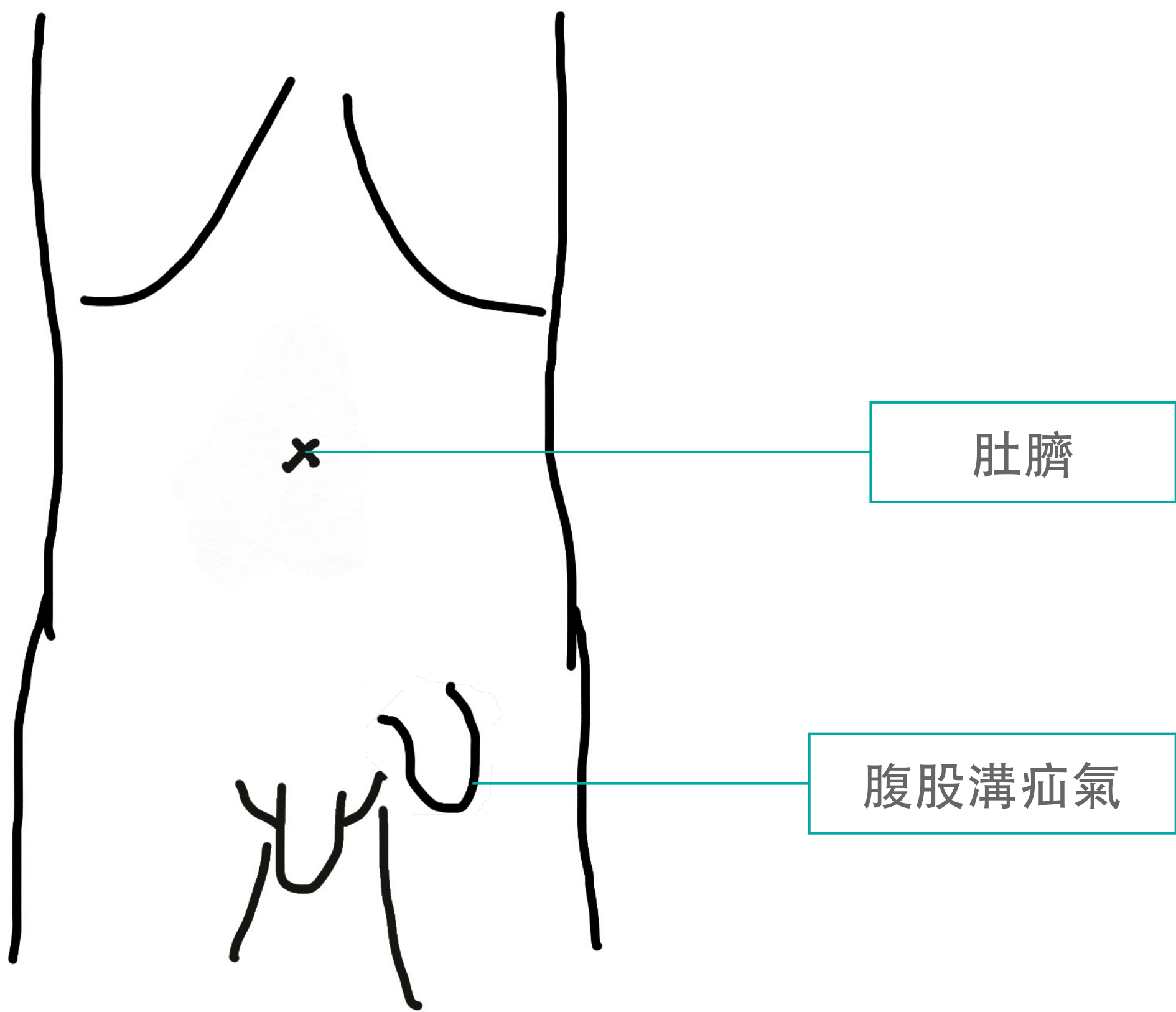

肚臍

腹股溝疝氣

