

Adductor femoris

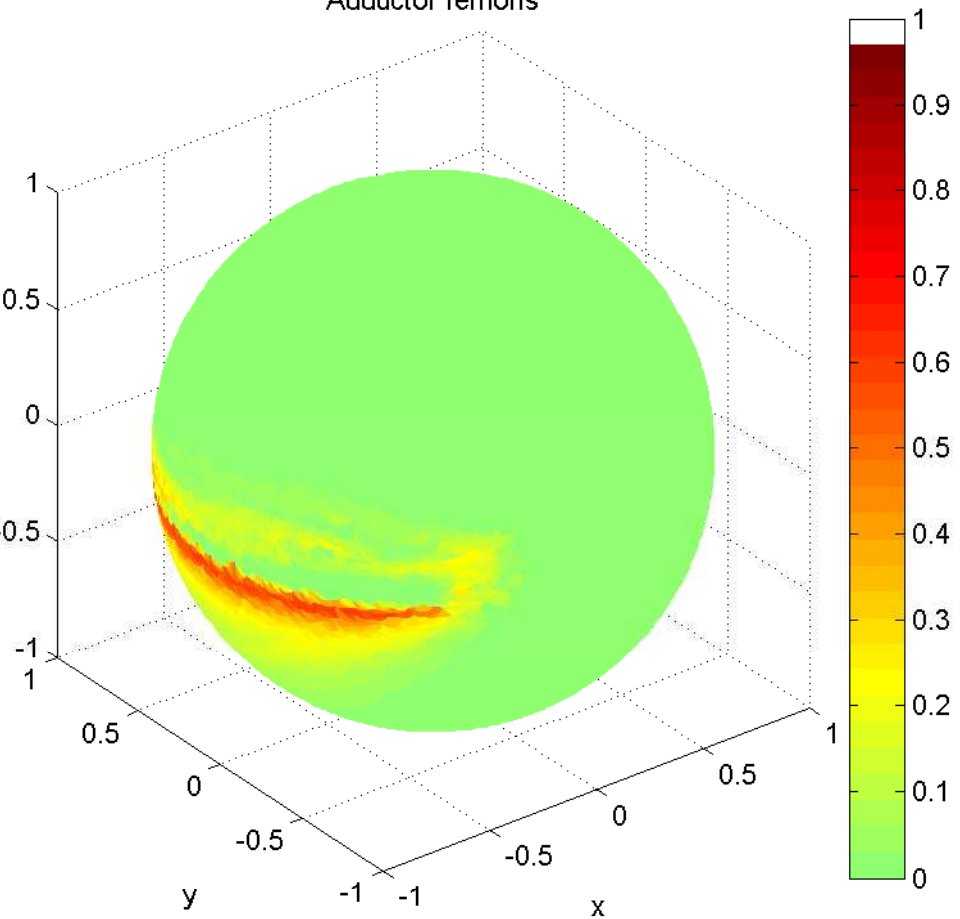

Adductor longus

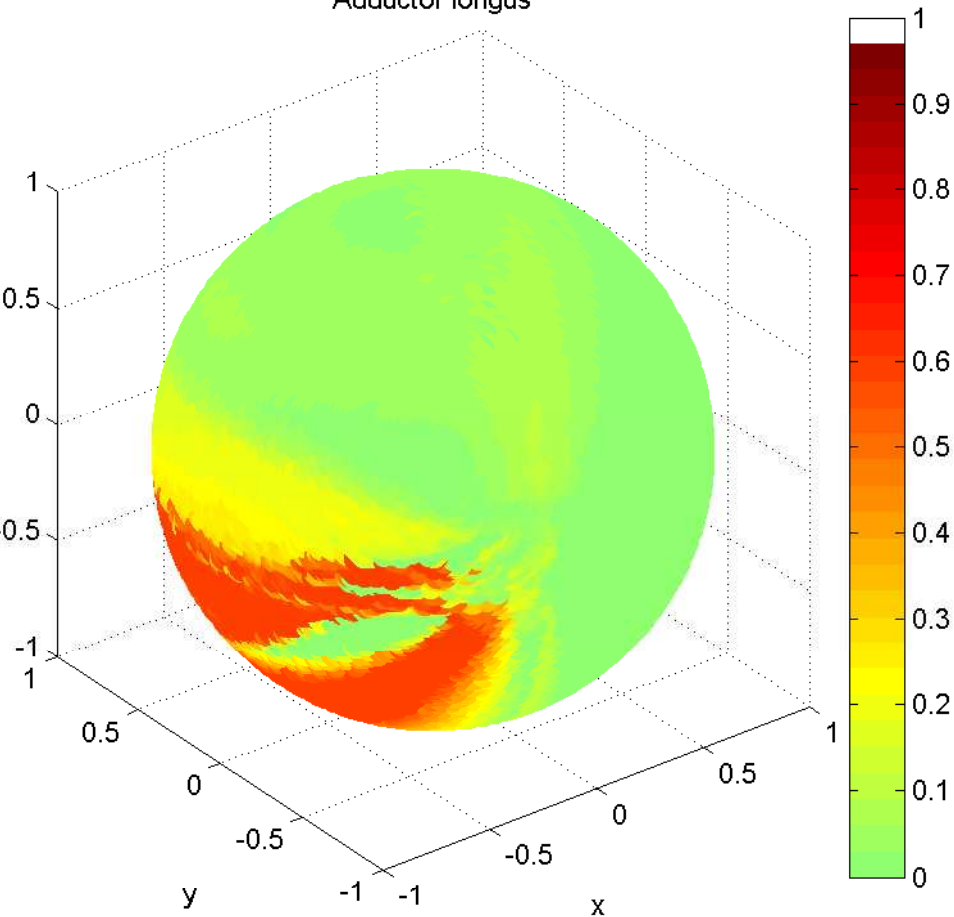

Biceps femoris anterior

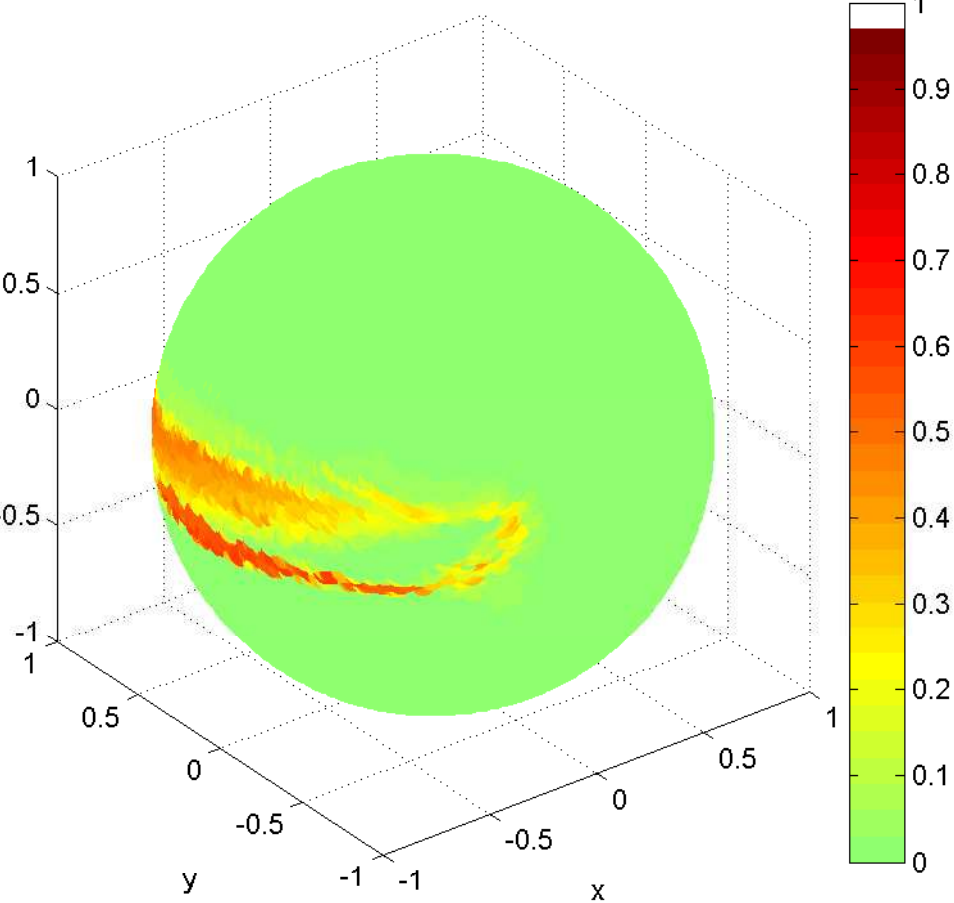

Biceps femoris posterior

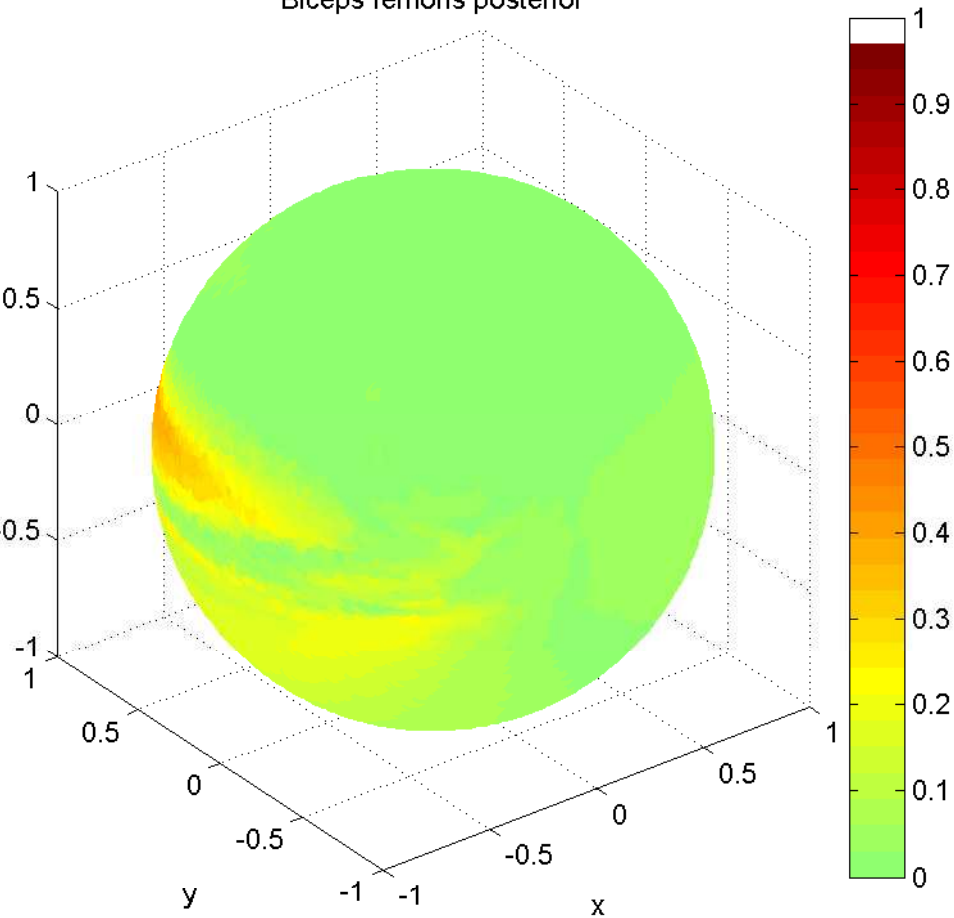

Extensor digitorum longus

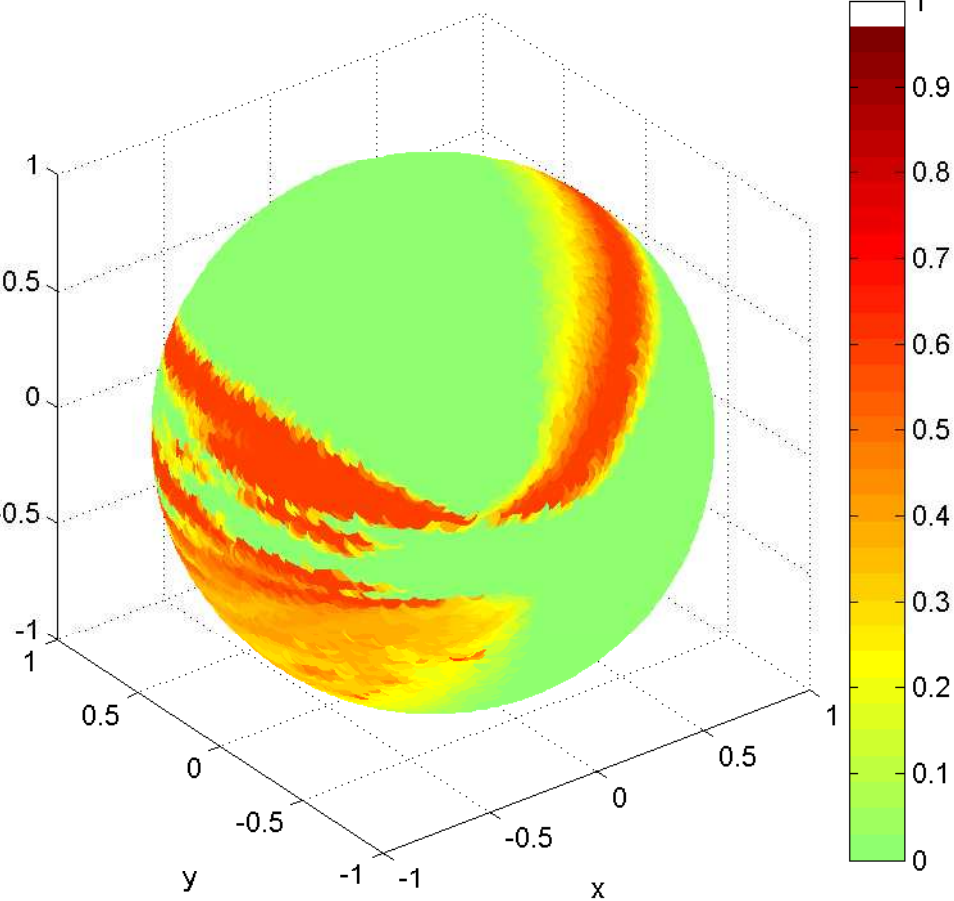

Flexor digitorum longus

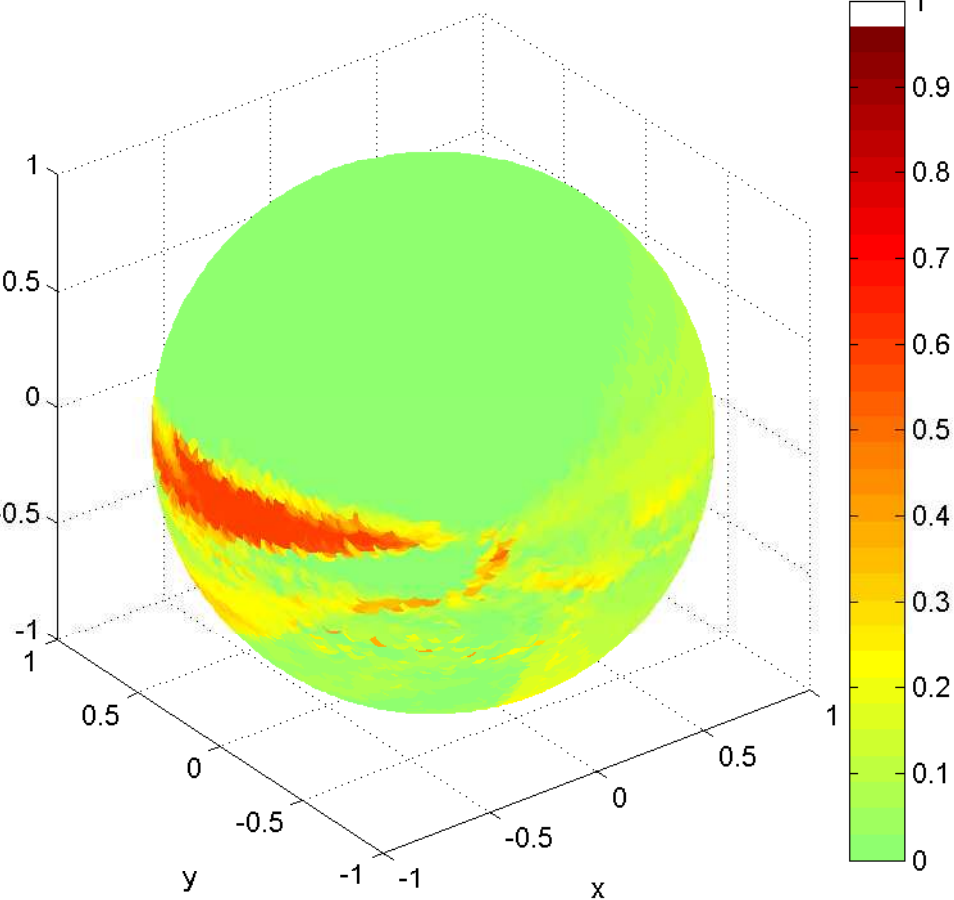

Flexor hallucis longus

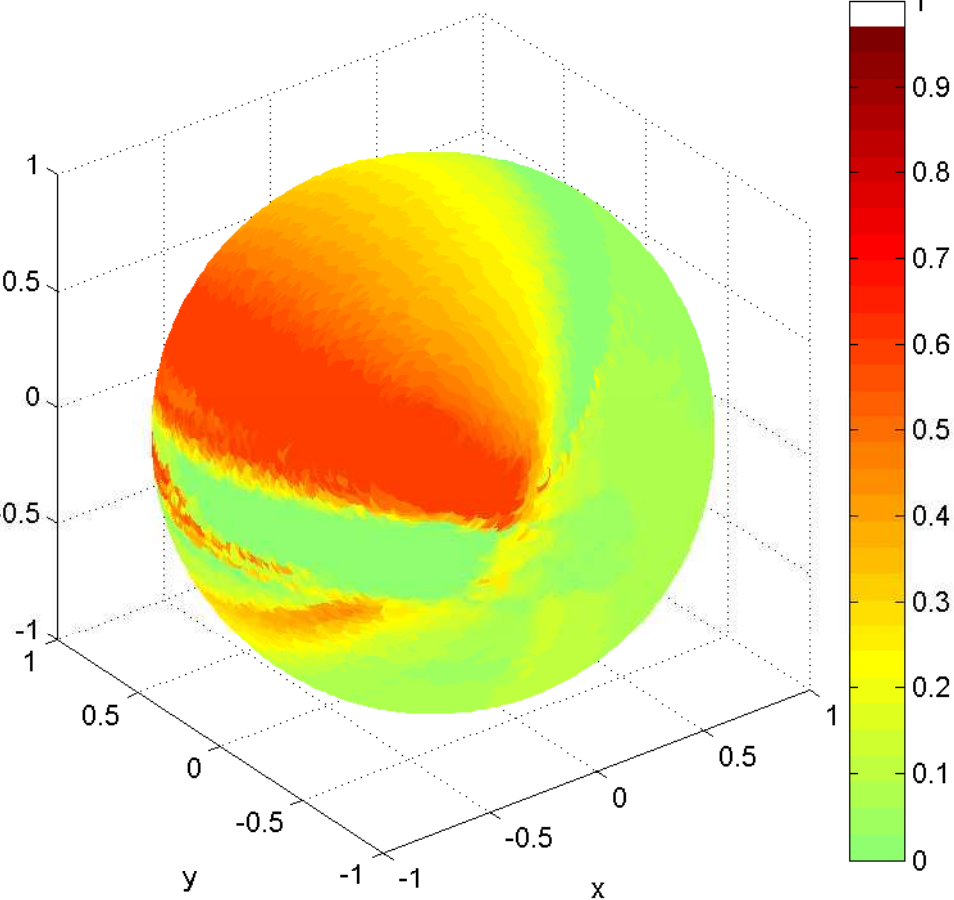

Gluteus maximus

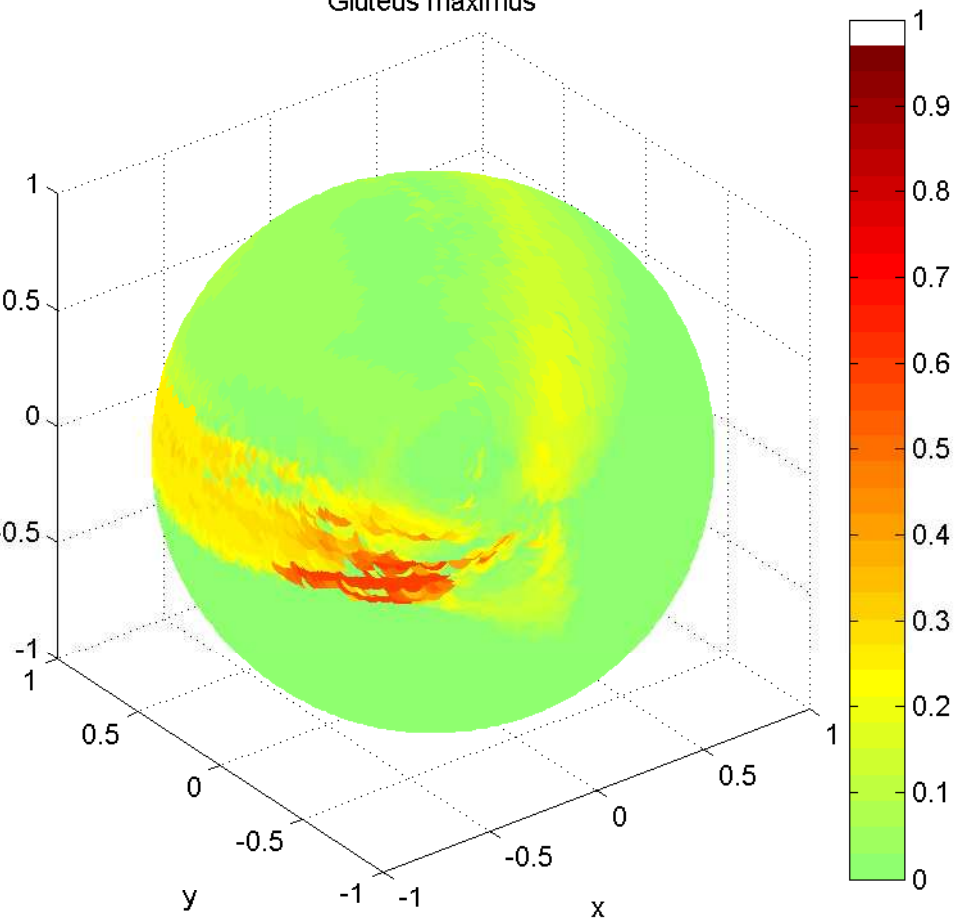



Gluteus medius

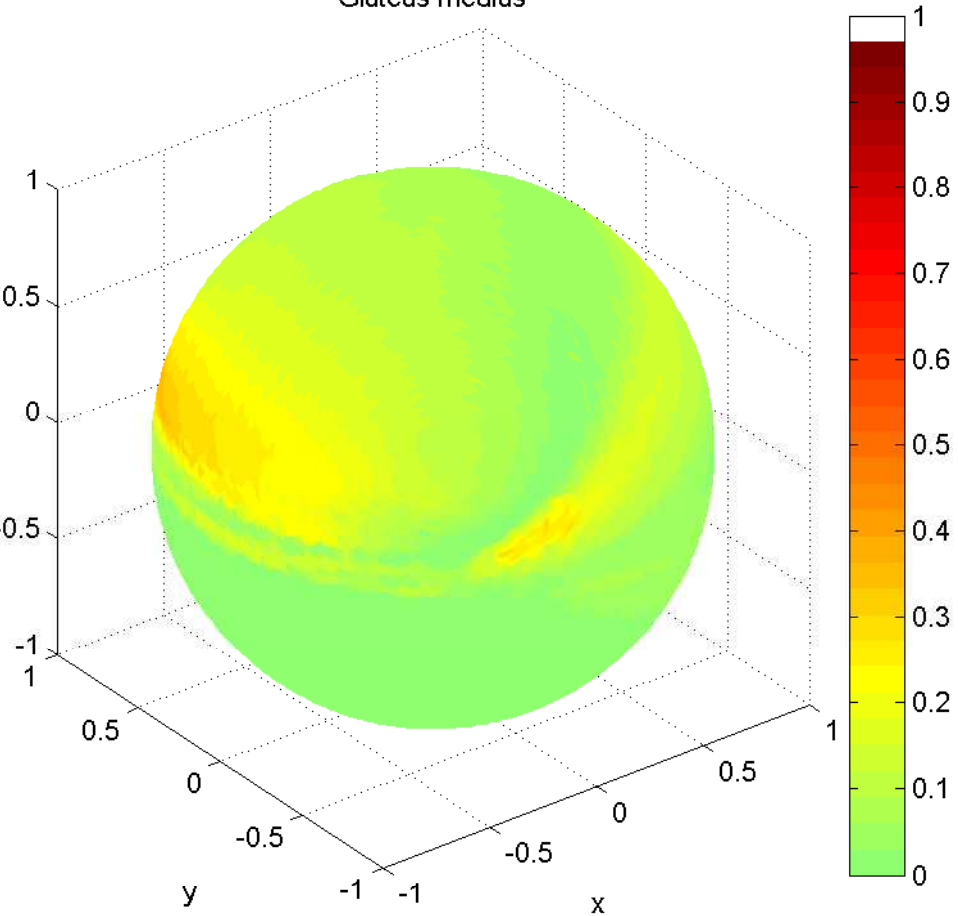

Gluteus minimus

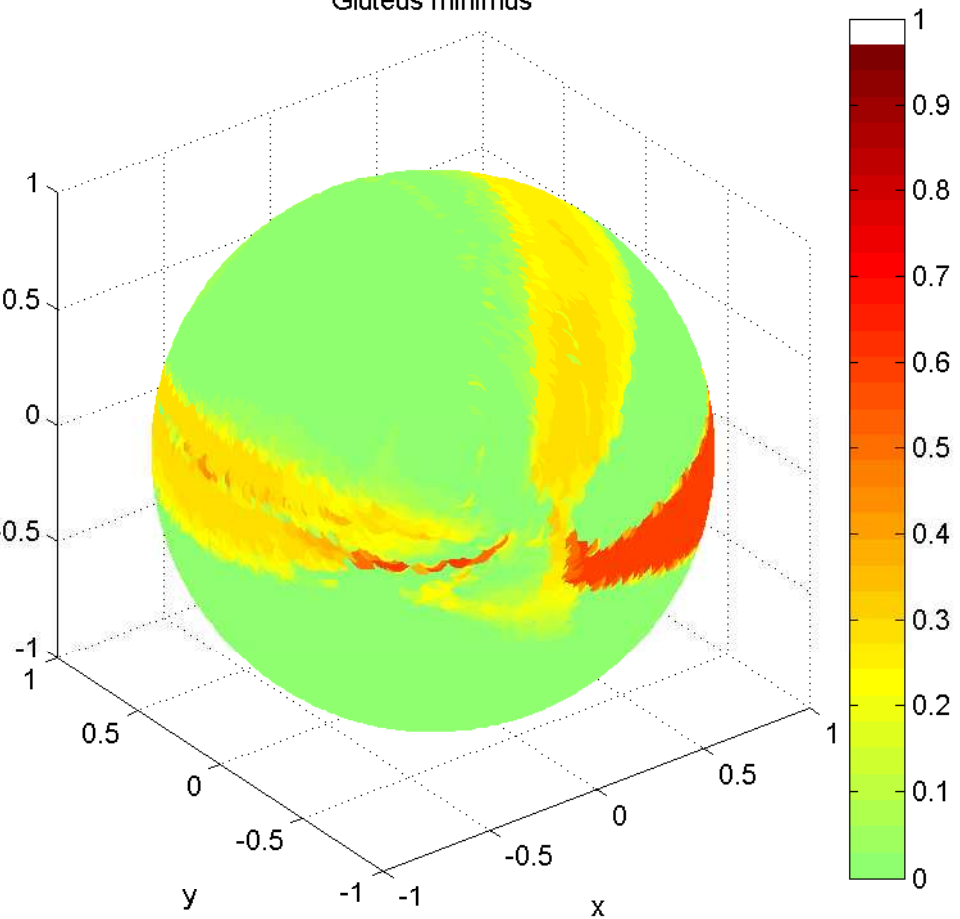

Gracilis

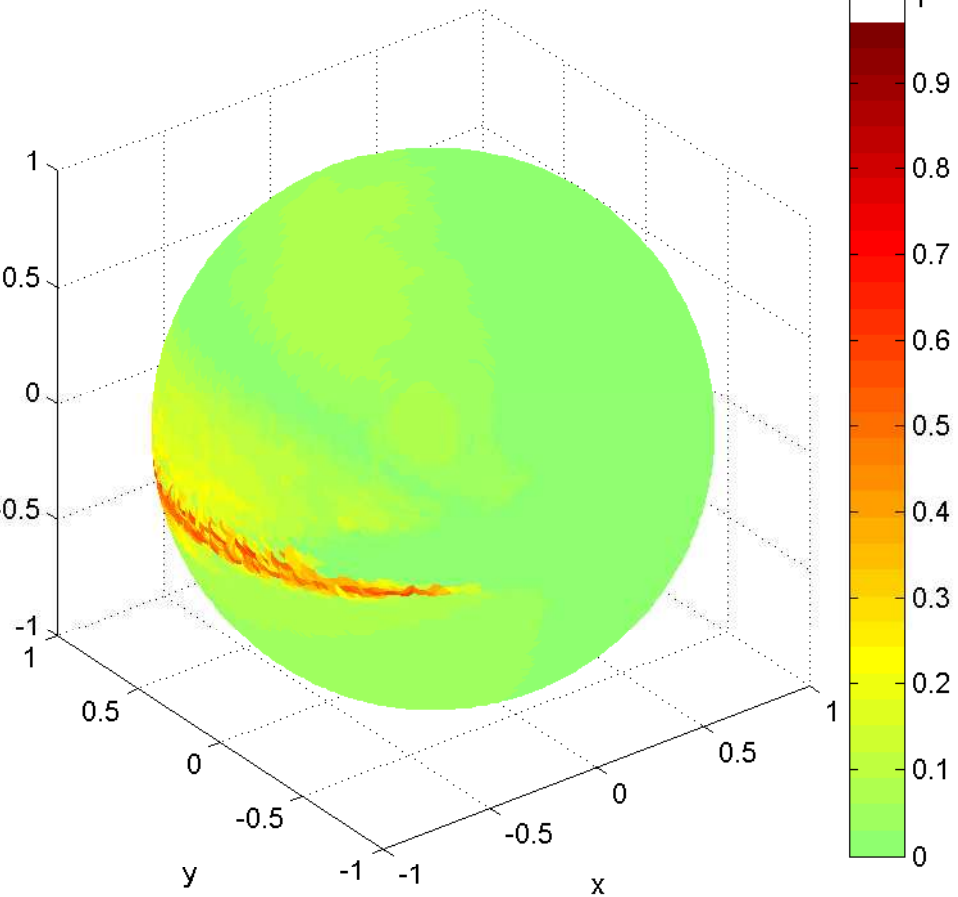

Lateral gastrocnemius

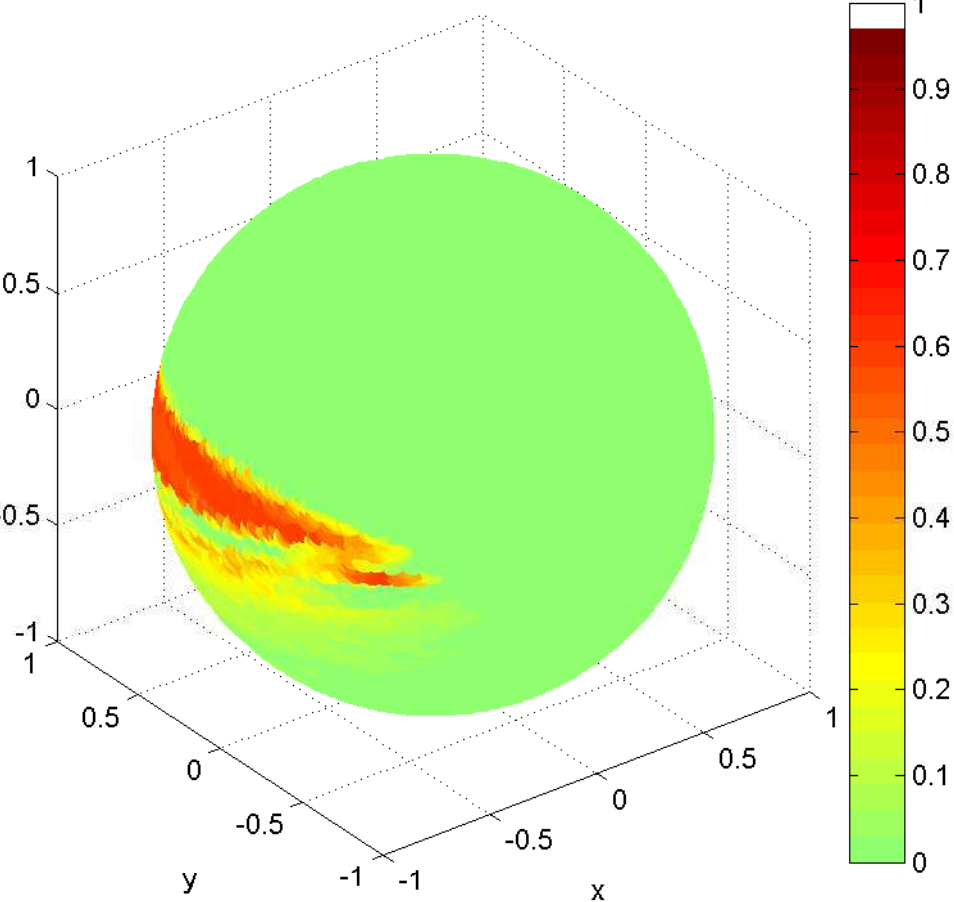

Medial gastrocnemius

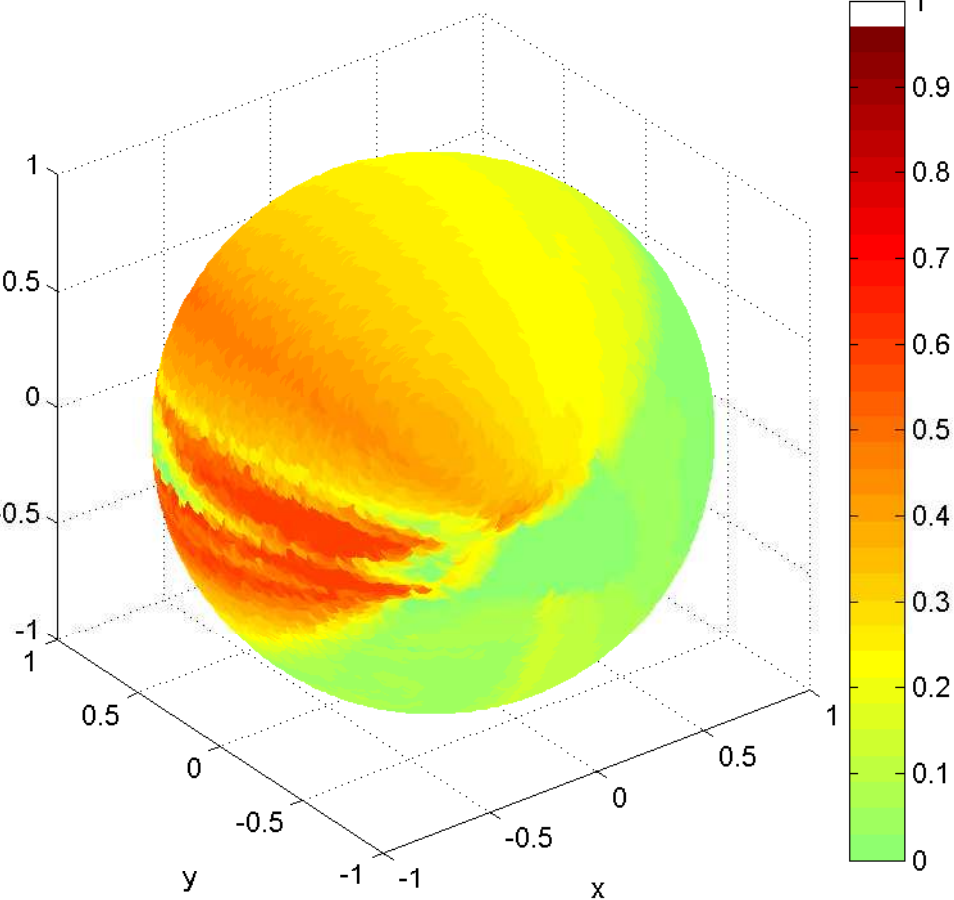

Peroneus brevis

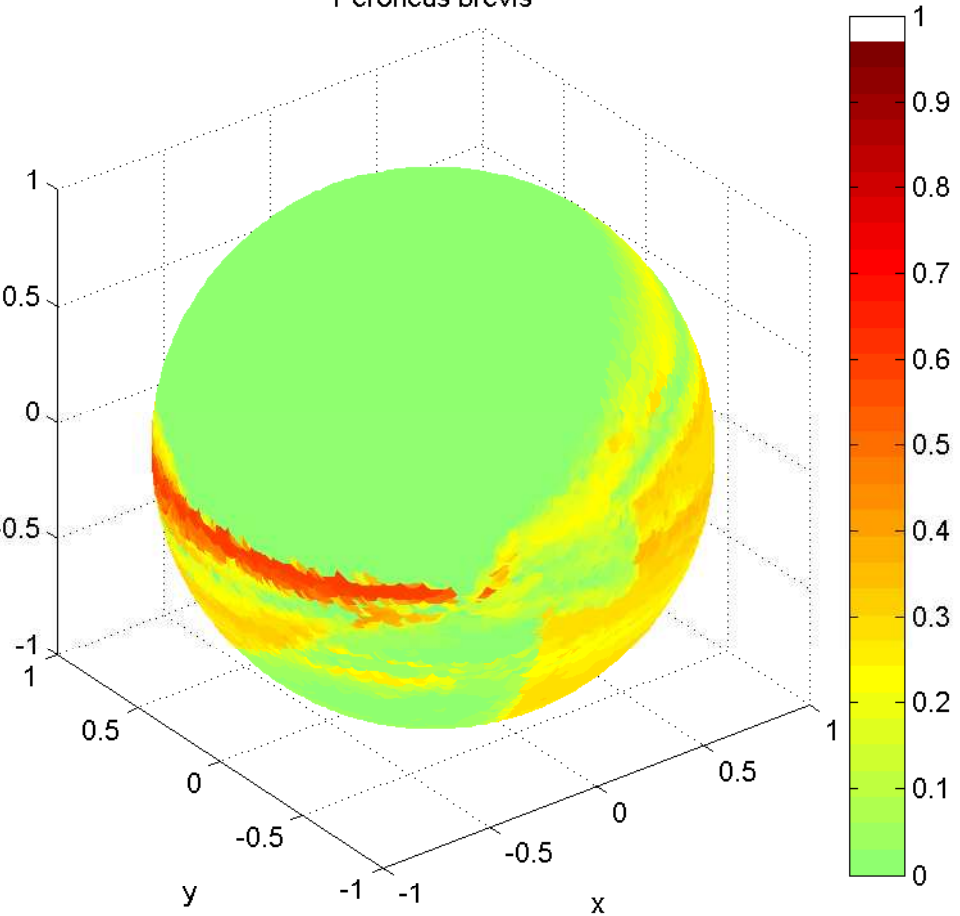

Pectineus

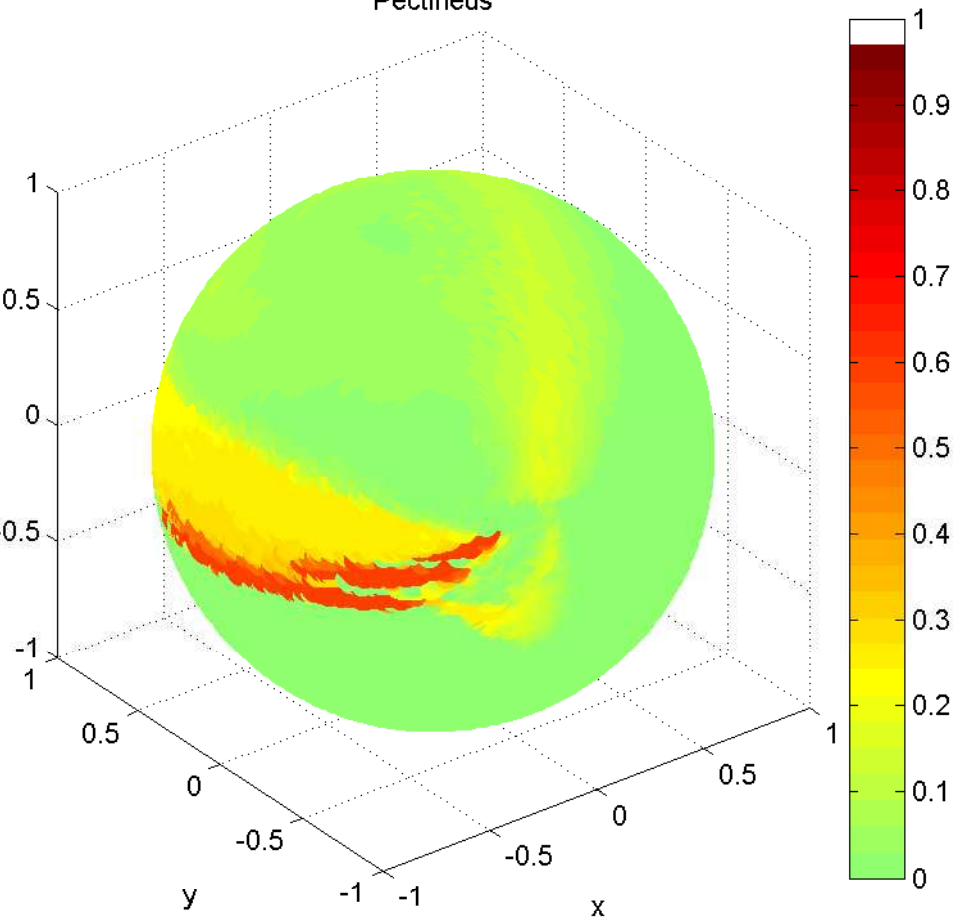

Peroneus longus

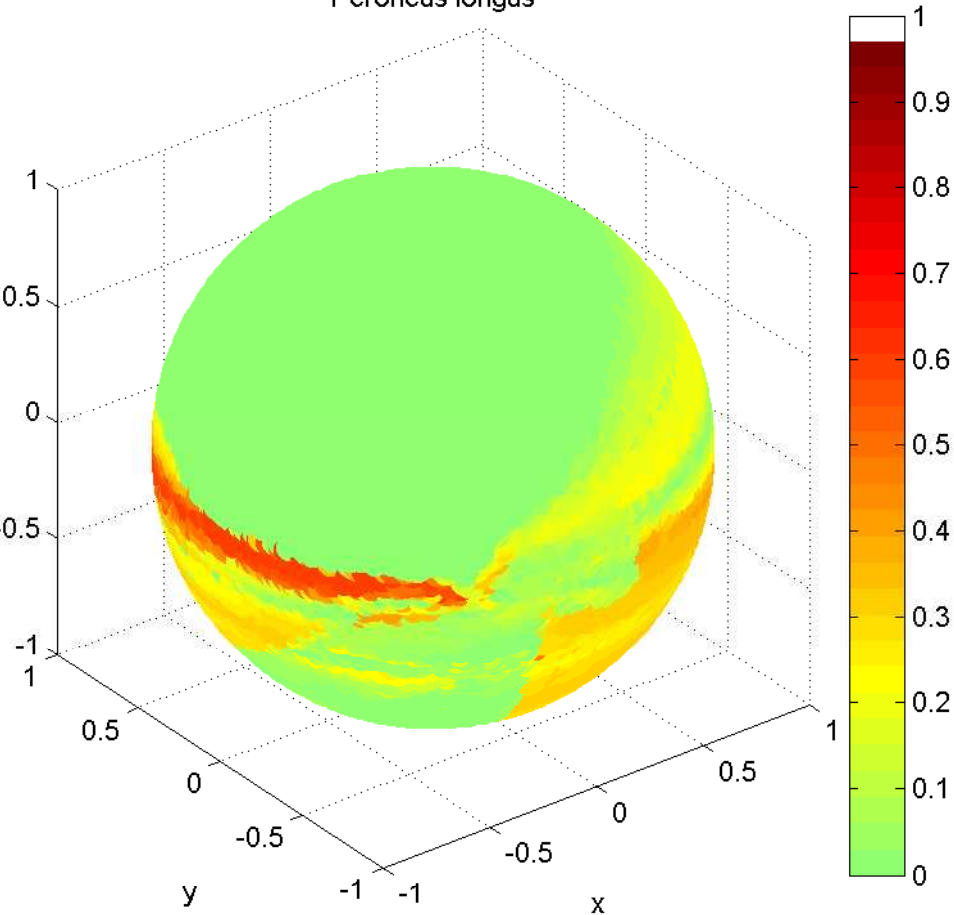



Plantaris

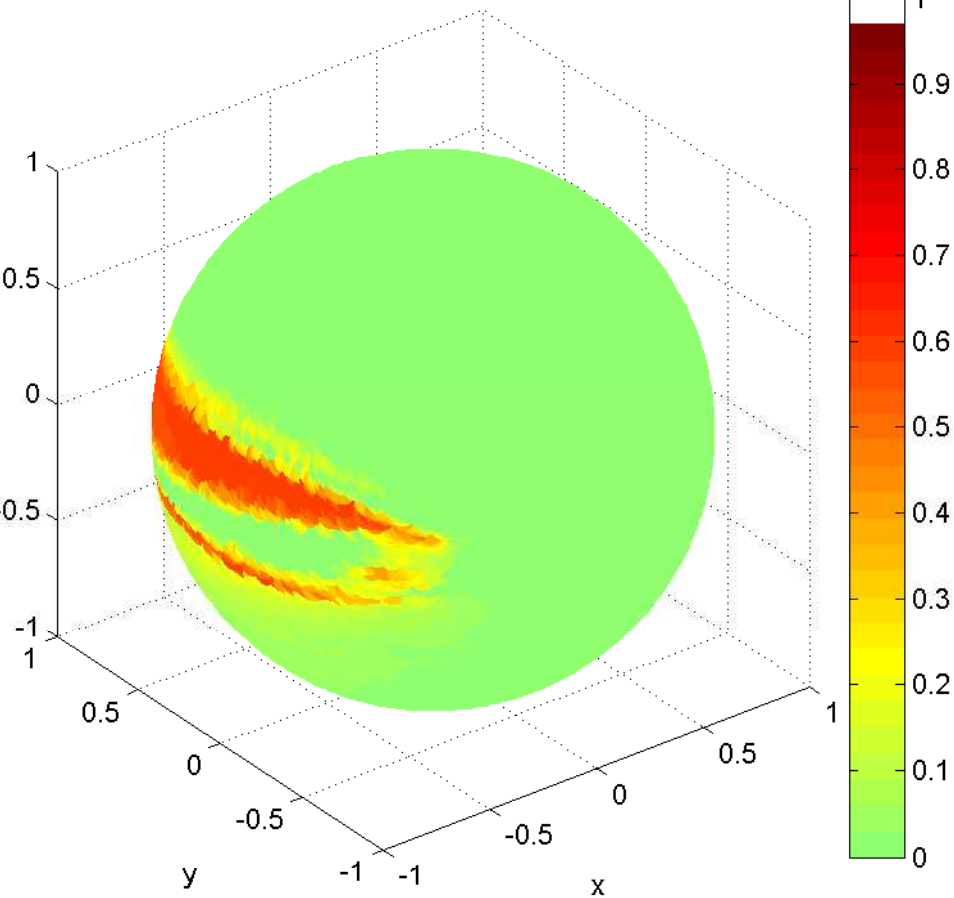

llopsoas

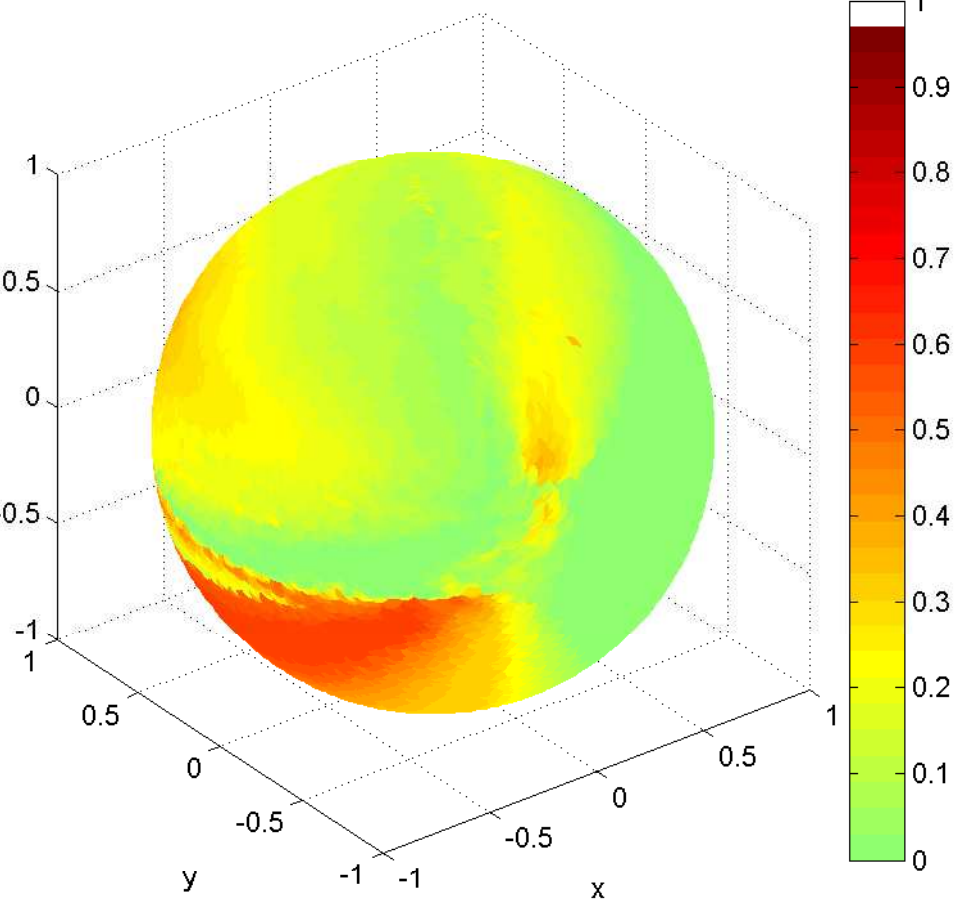

Peroneus tertius

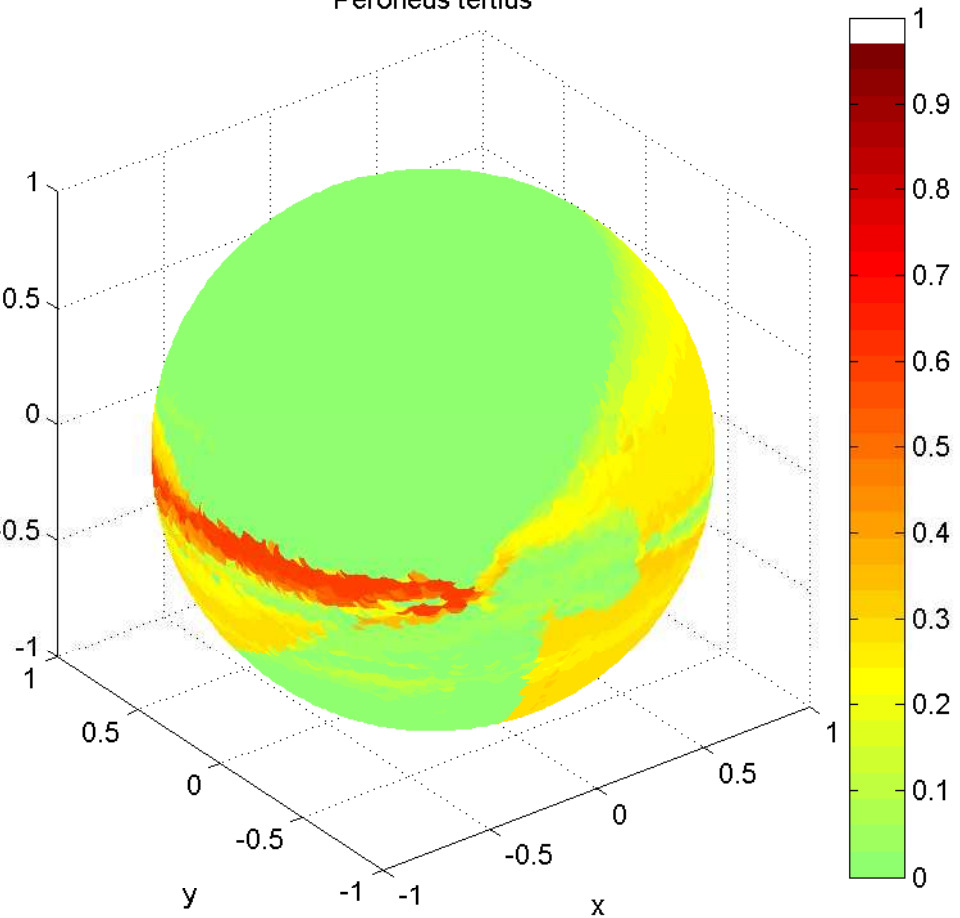

Pyriformis

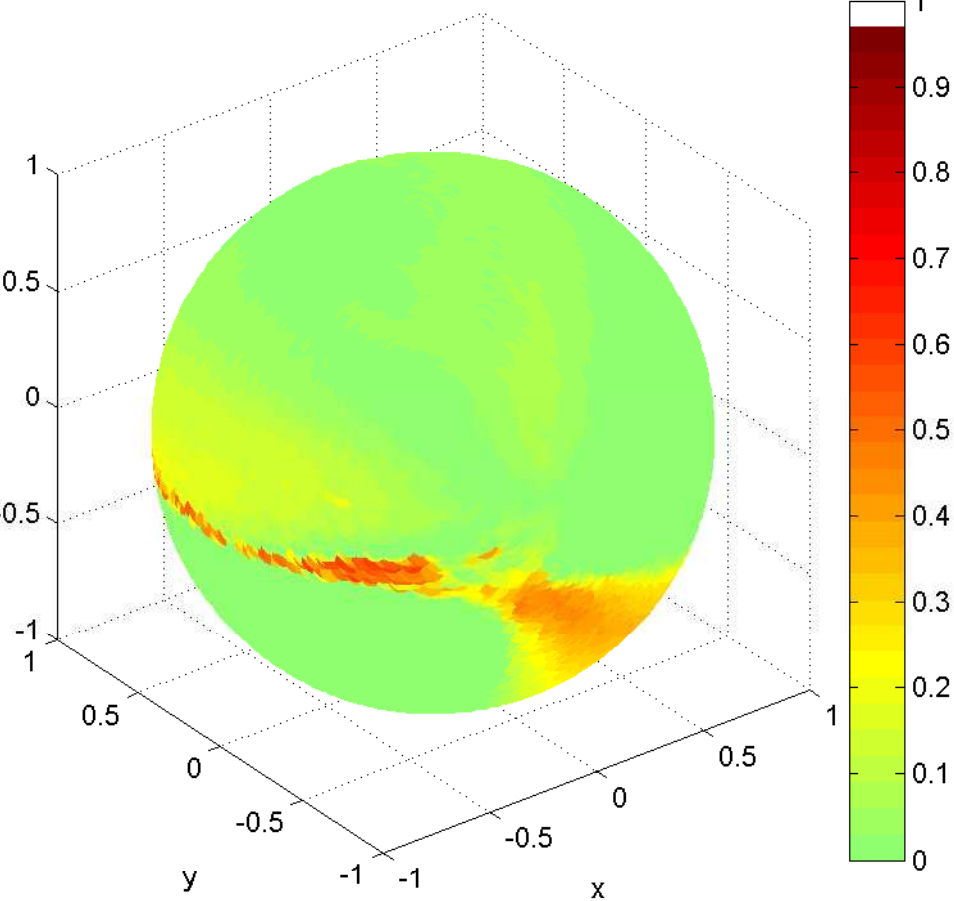

Quadratus femoris

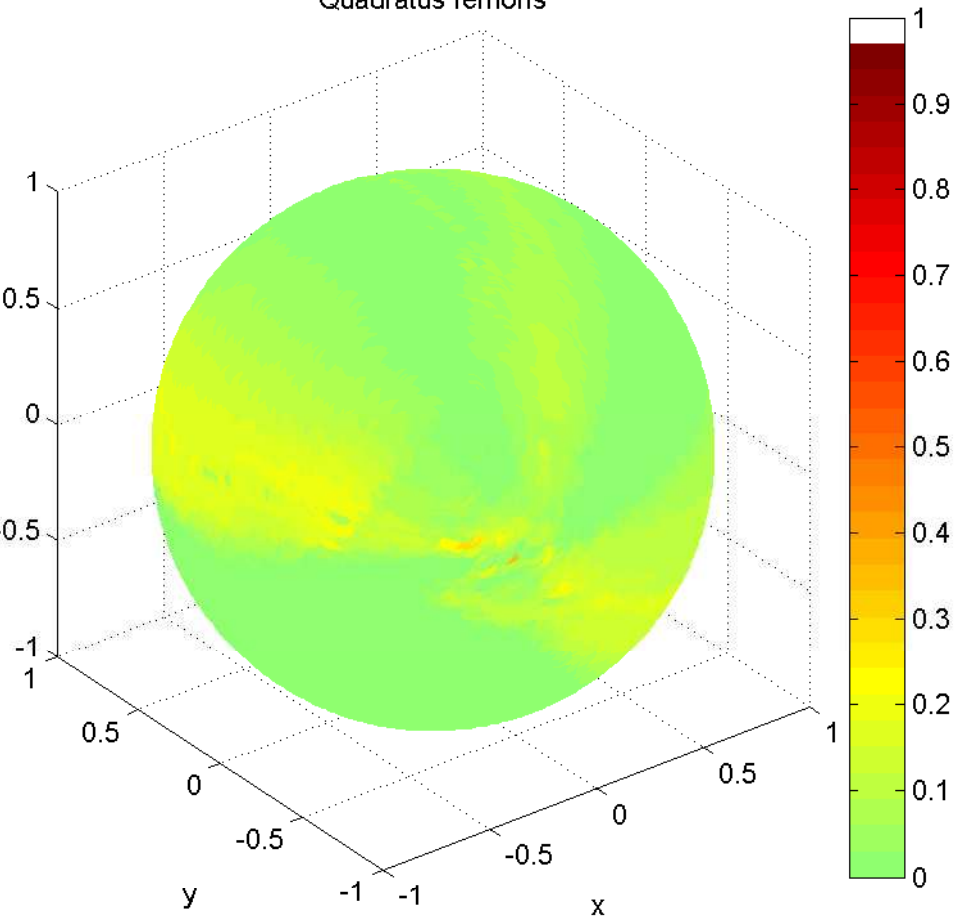

Rectus femoris

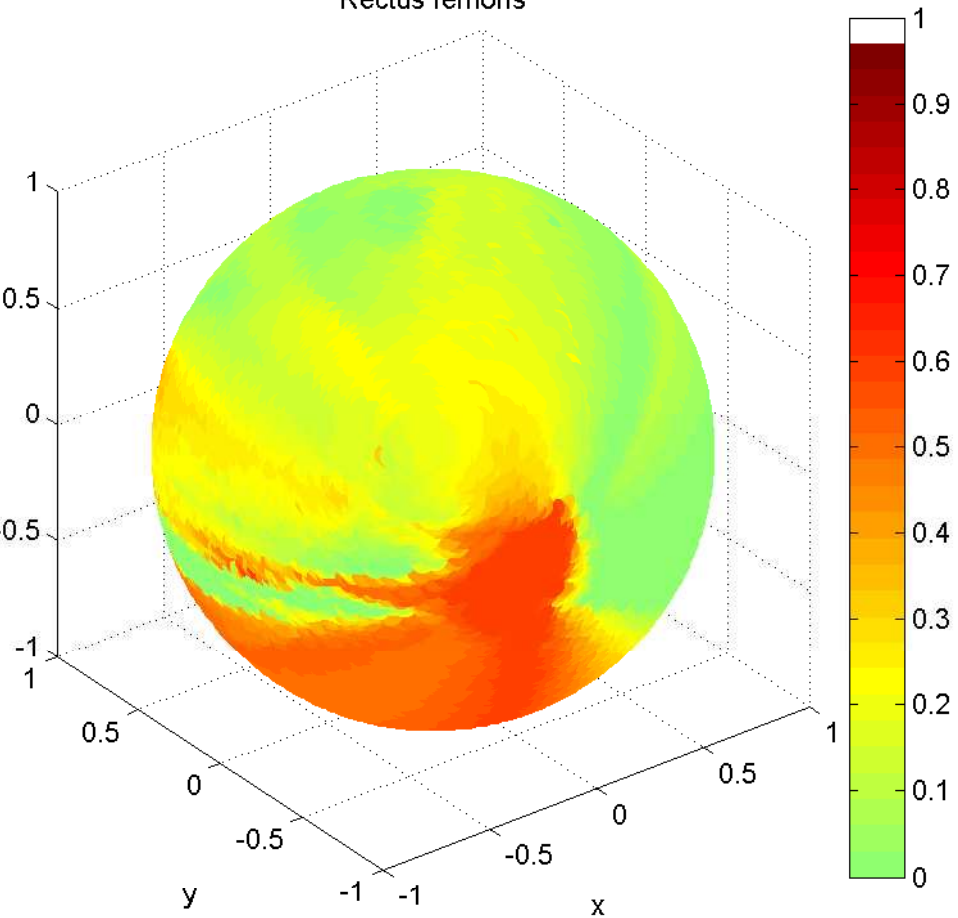

Sartorius

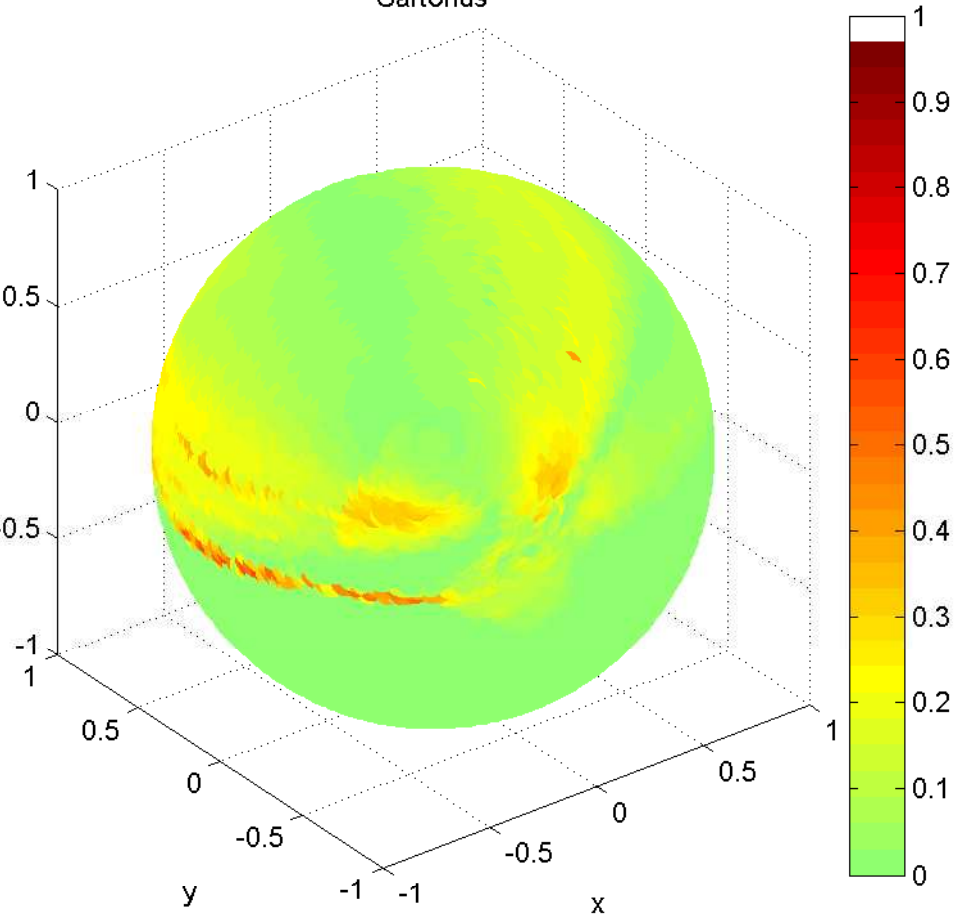

Semimembranosus

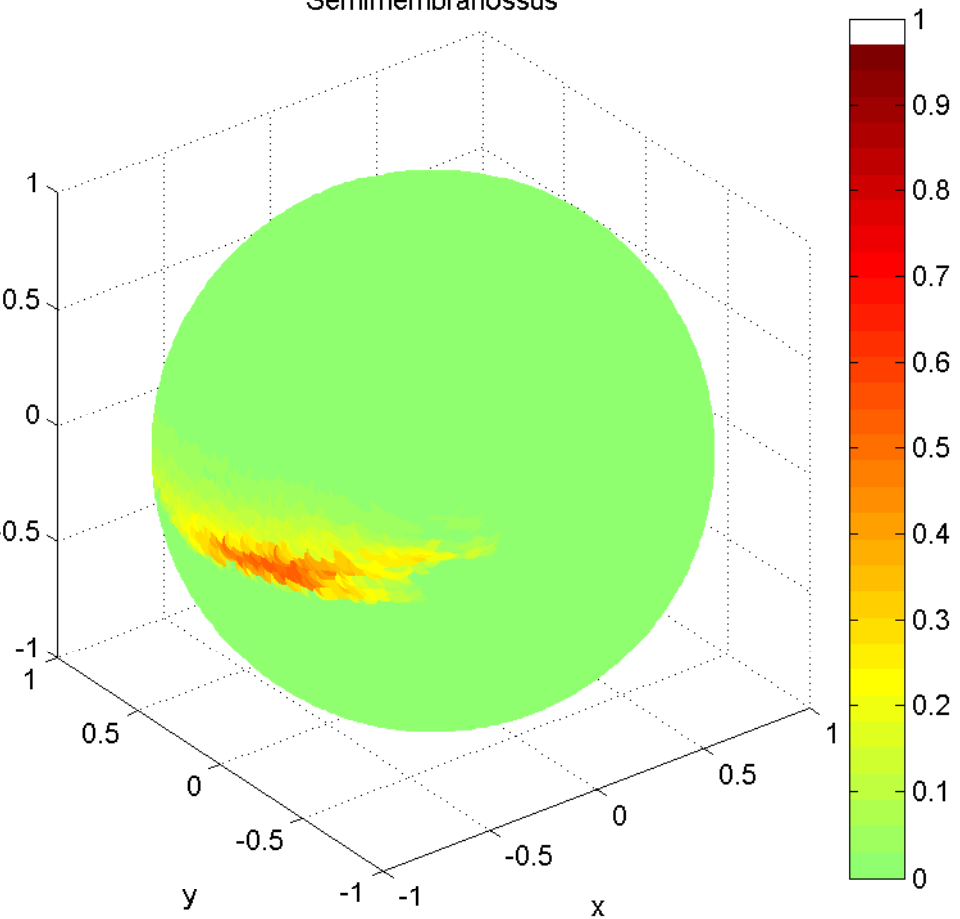



Soleus

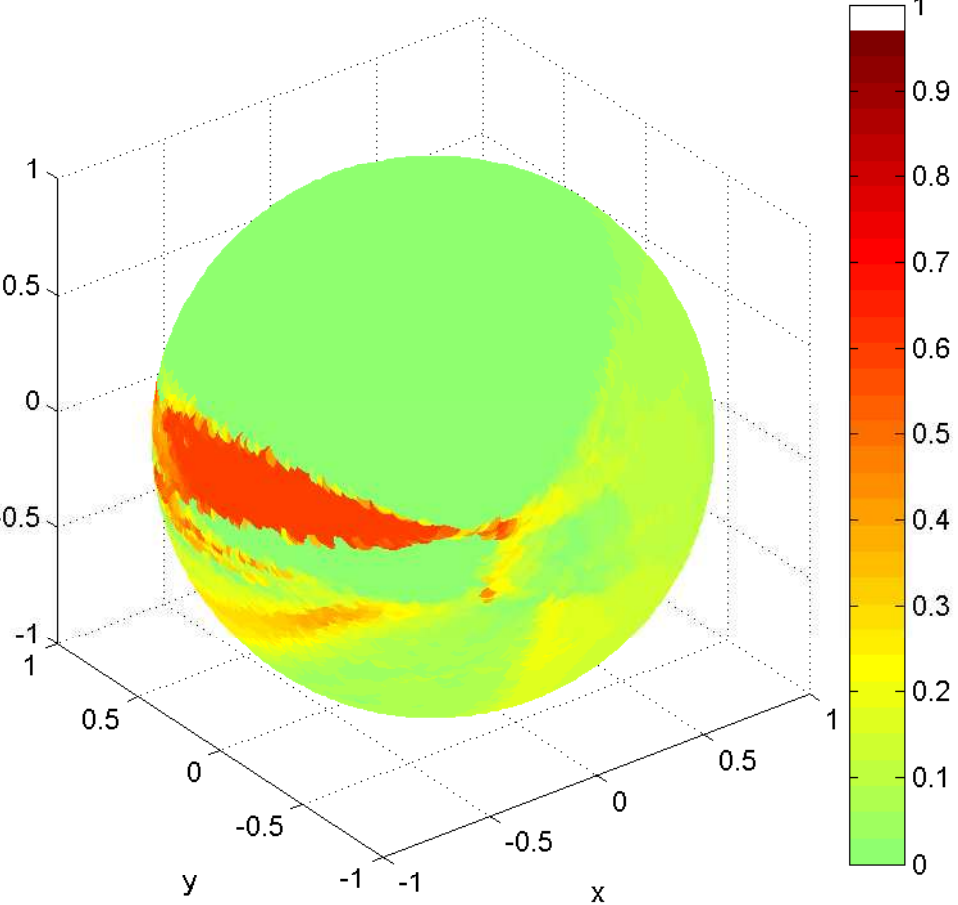

Semitendinosus

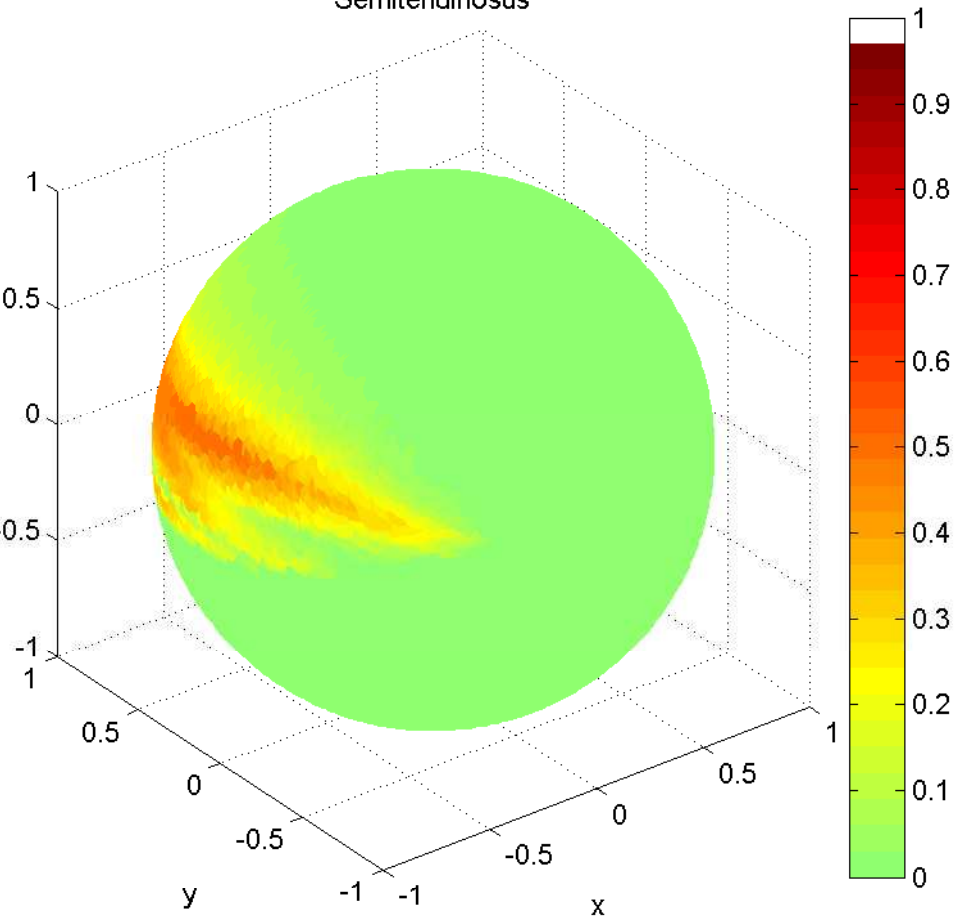

Tibialis anterior

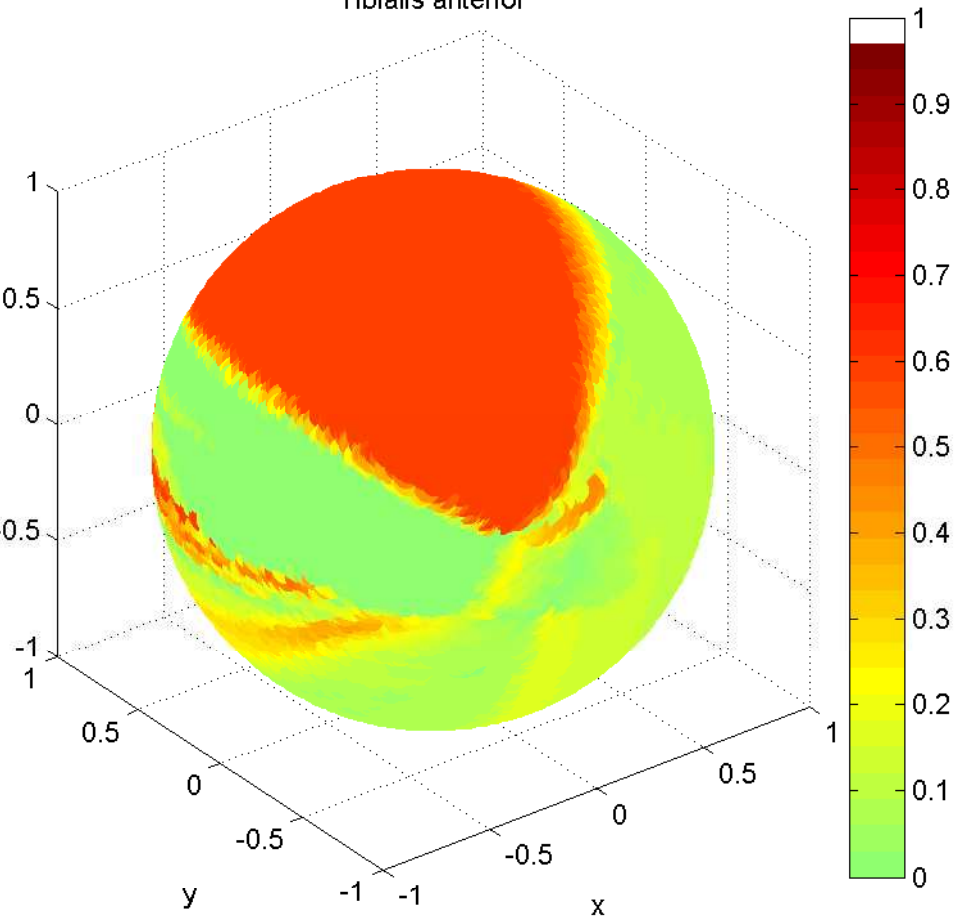

Tibialis posterior

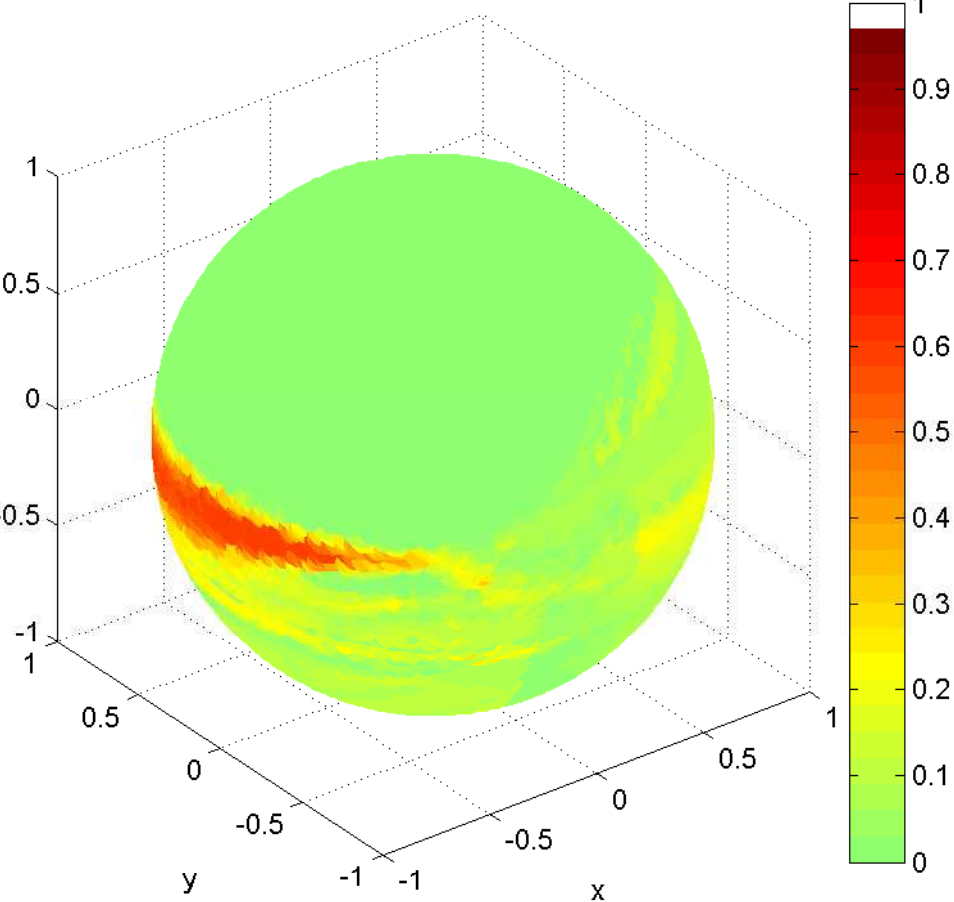

Vastus intermedius

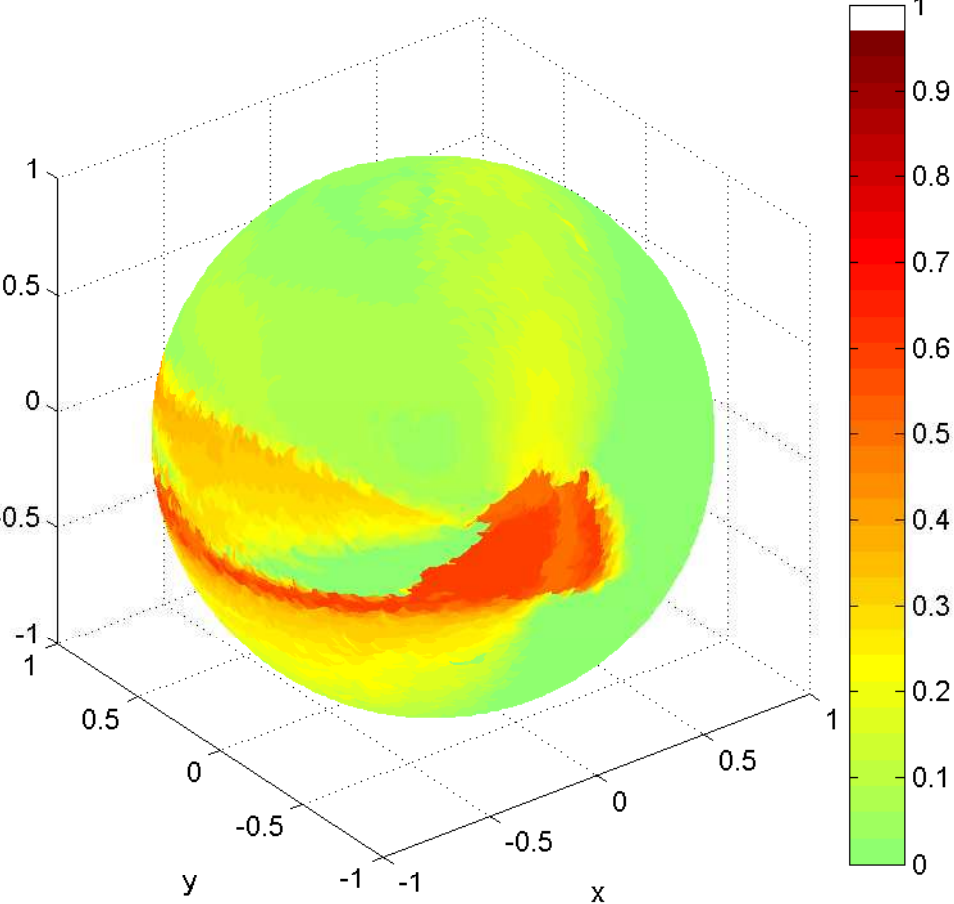

Vastus lateralis

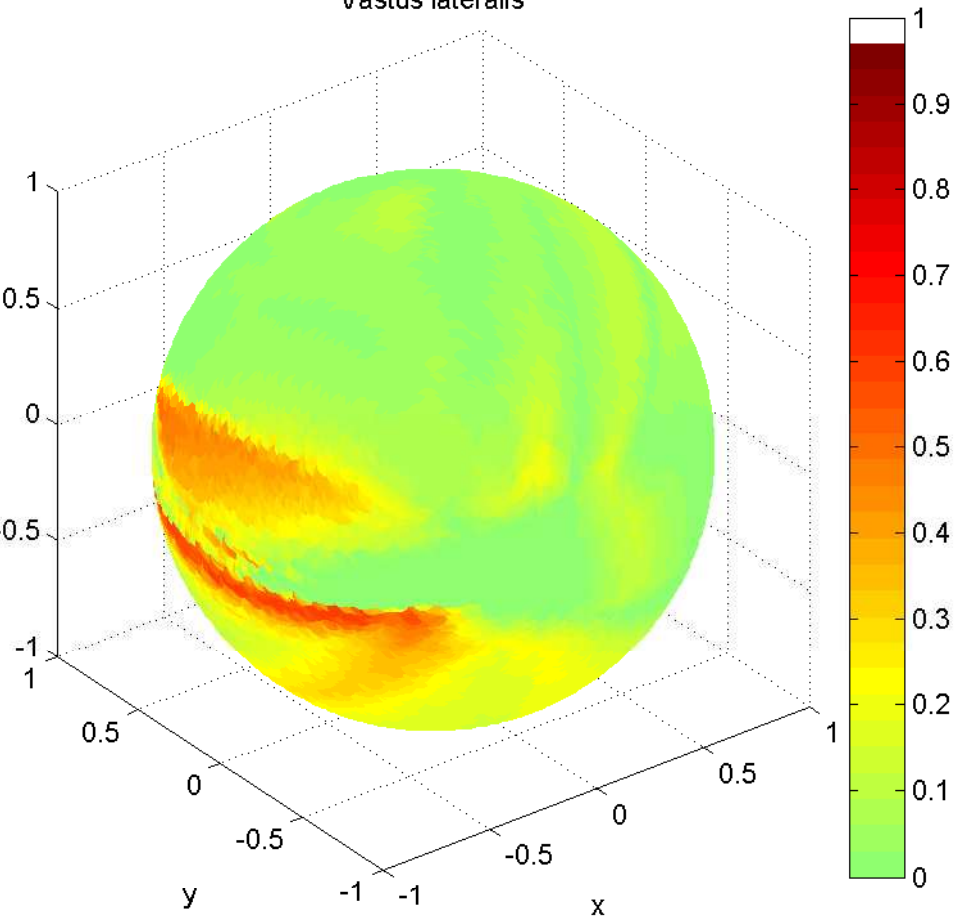

Vastus medialis

