# Example EEG traces (longitudinal bipolar montage)

## Normal background



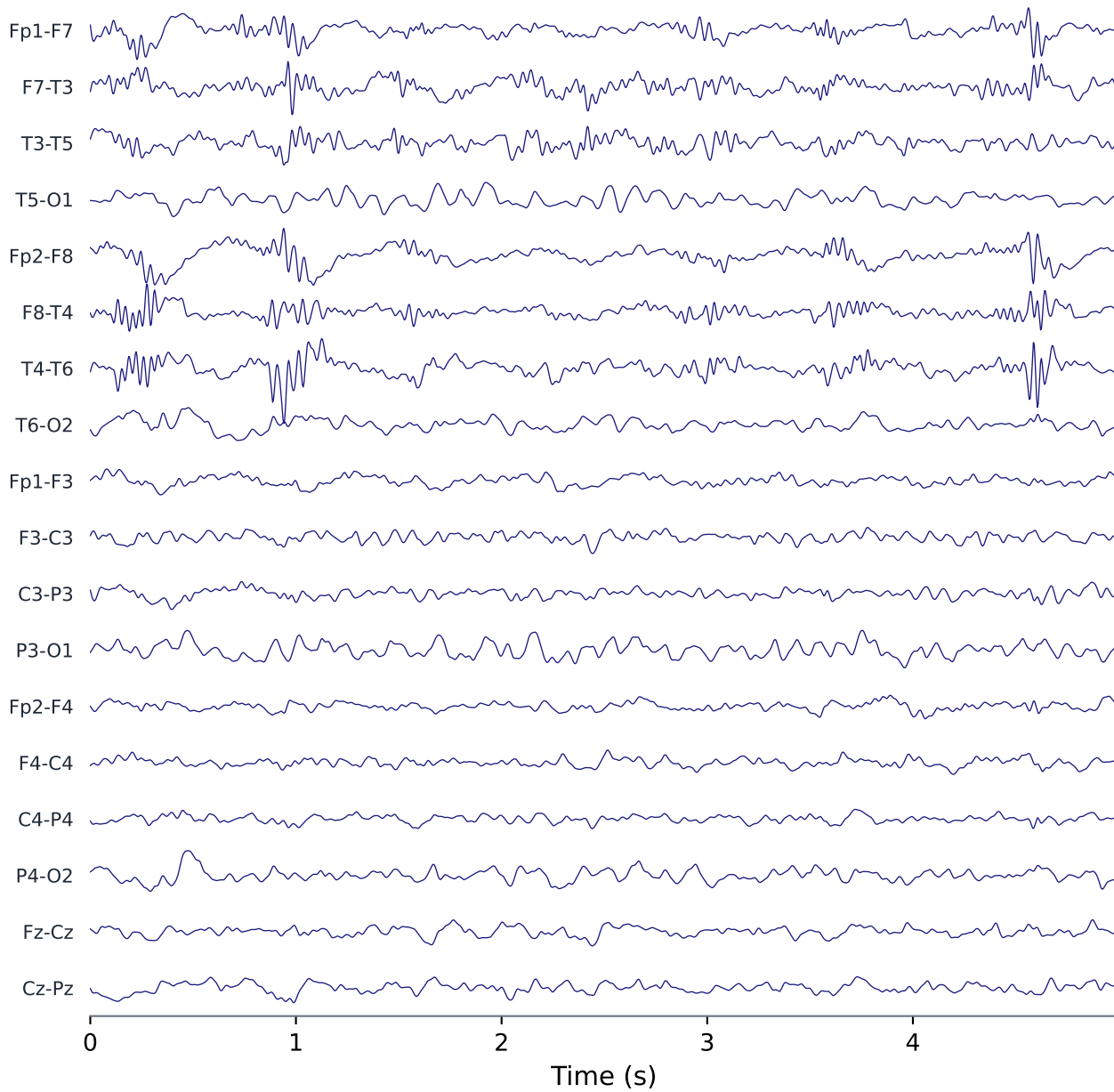

## Interictal spike

