ANATOMIYA

Osteologiya

Dars 1



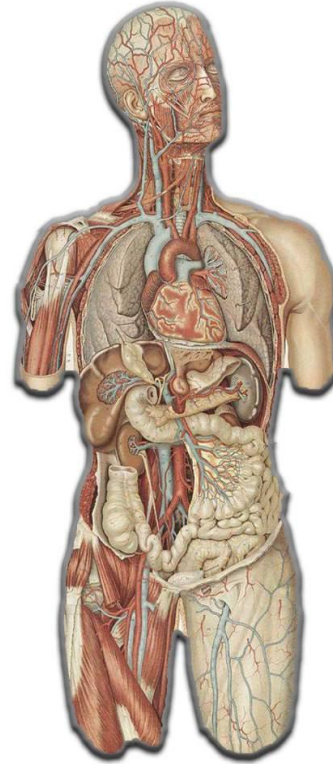

ANATOMY
WITH DOCTOR M.J.R

  @anatomy_MJR

  93 404 90 14

Columna vertebralis

1. Columna vertebralis
2. Vertebrae cervicales
3. Vertebrae thoracicae
4. Vertebrae lumbales
5. Os sacrum
6. Os coccygis



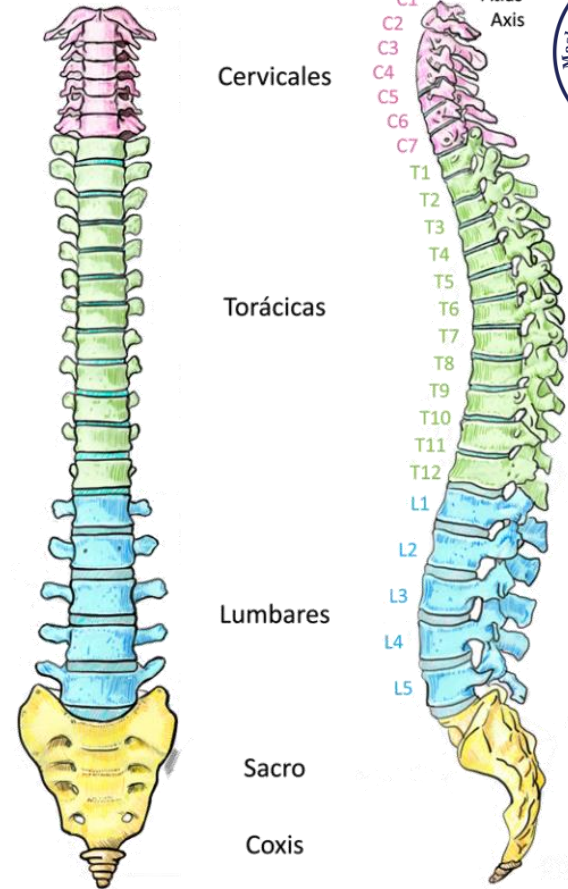

Umurtqalarning umumiy tuzilishi



1. **Corpus vertebra**
2. **Arcus vertebra**
3. **Foramen vertebra**
4. **Processus vertebra:**

Pr. Spinosus

Pr. Transversus

Pr. Articularis superior

Pr. Articularis inferior



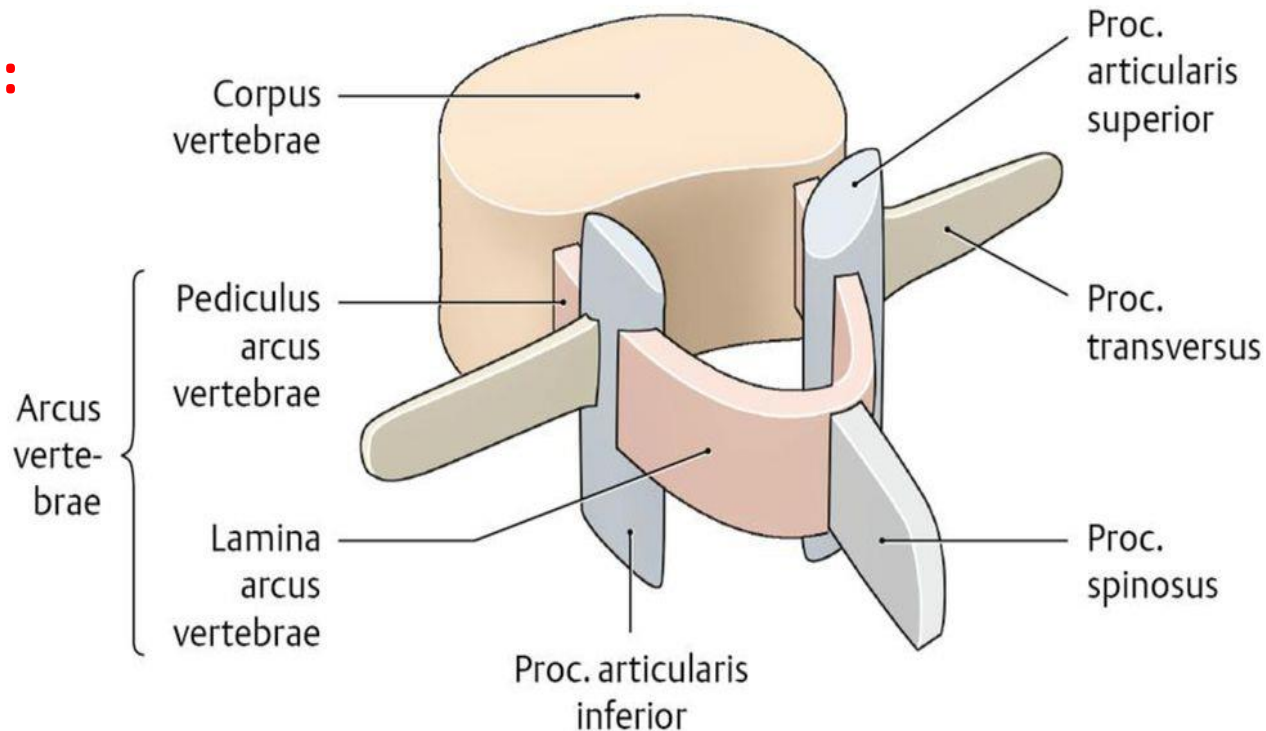

I.corpus vertebrae



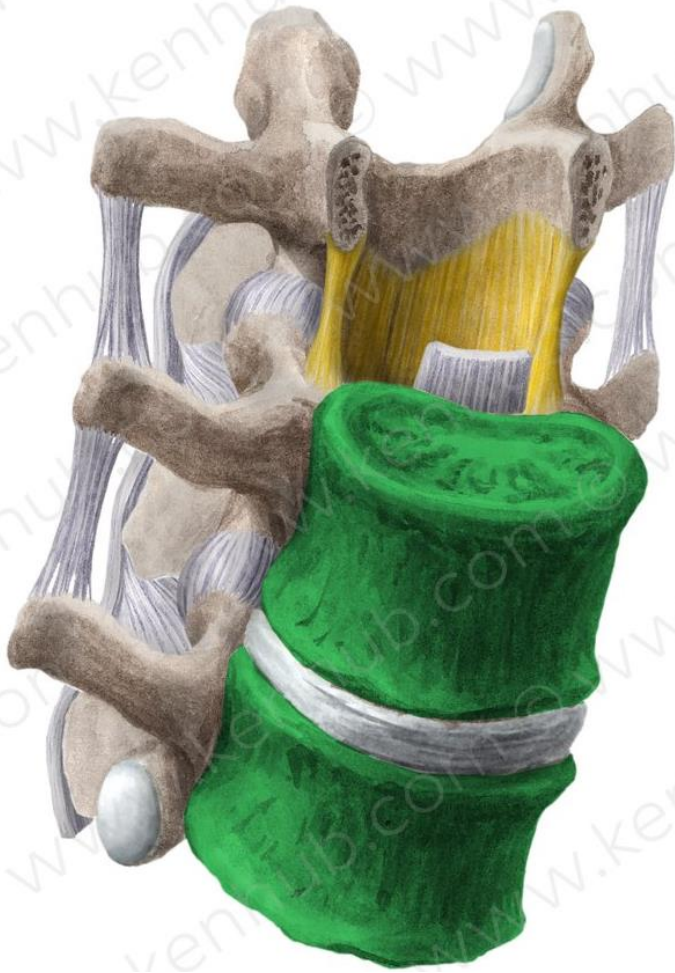

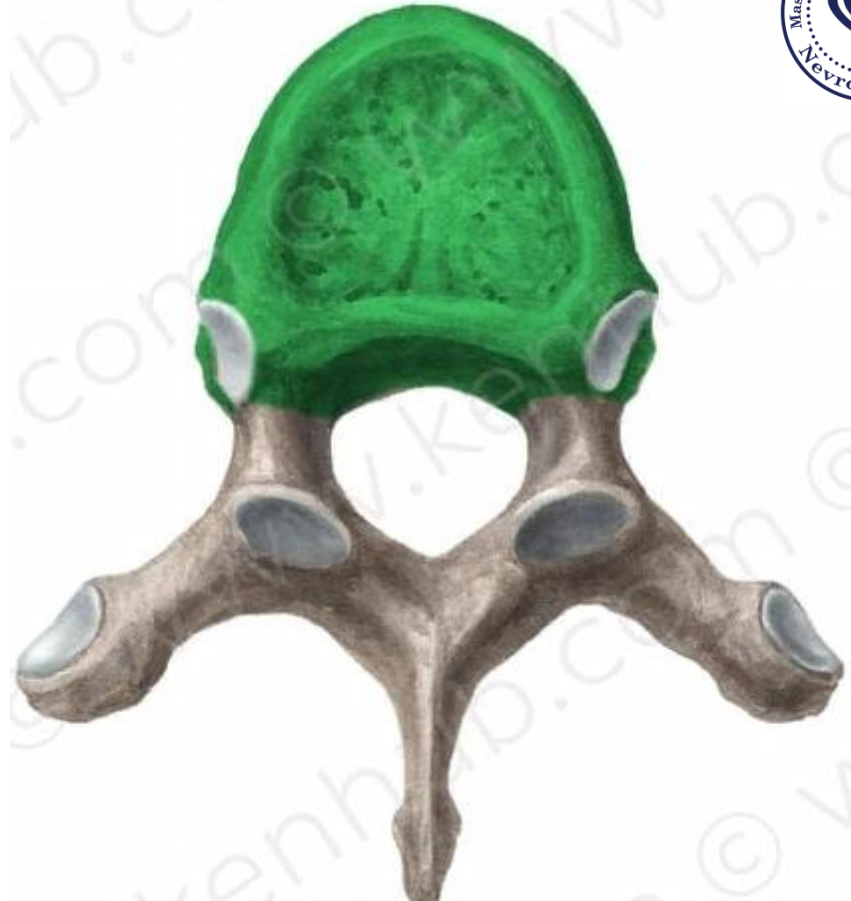

II. Arcus vertebrae

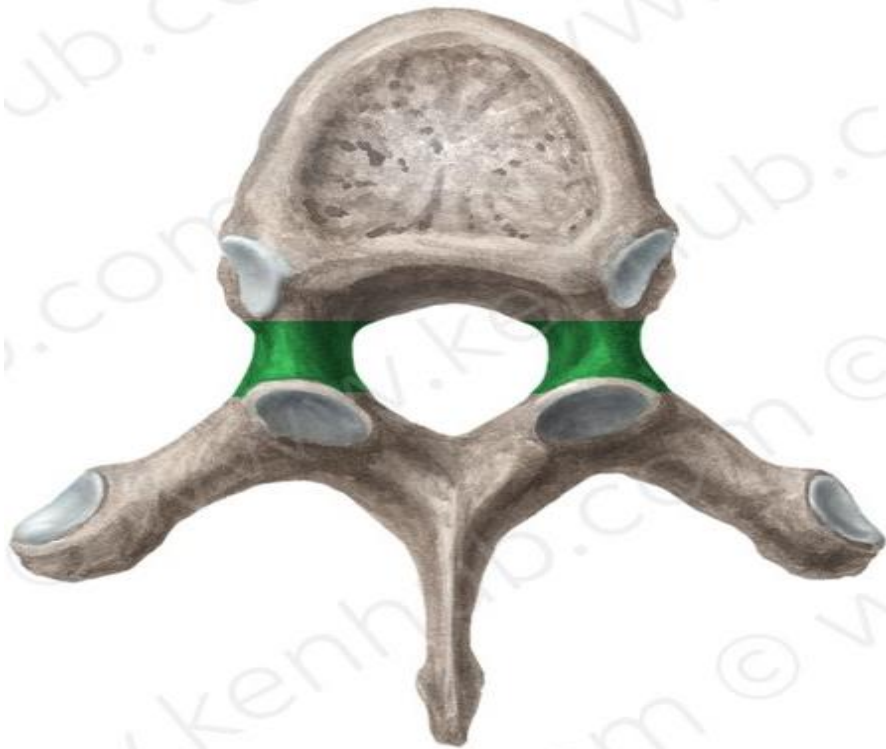

Pedunculi arcus
vertebrae

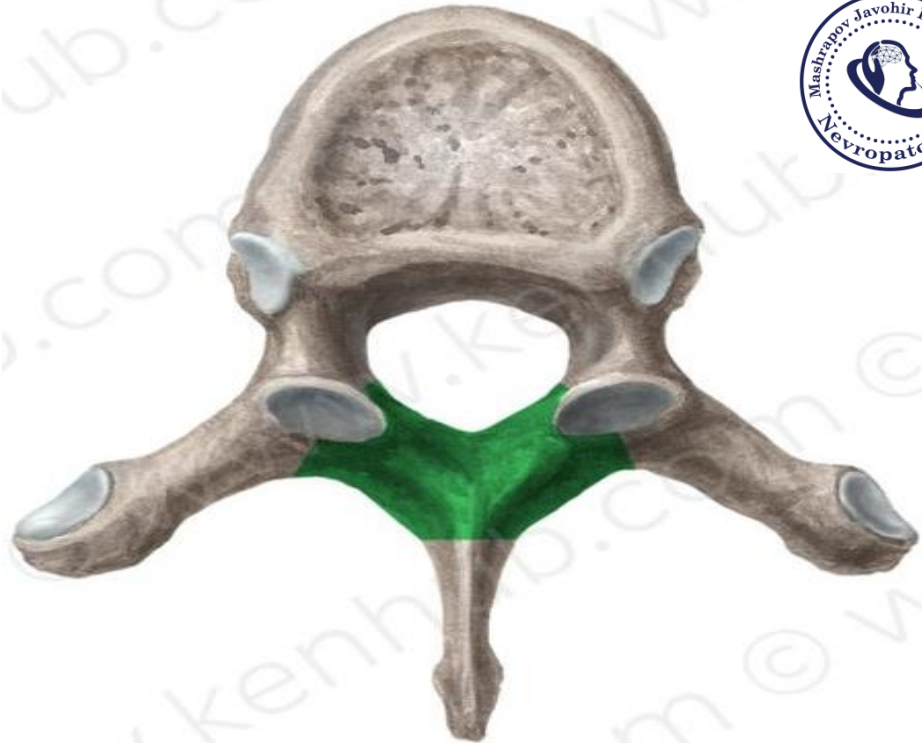

Lamina arcus
vertebrae

Foramen vertebrale



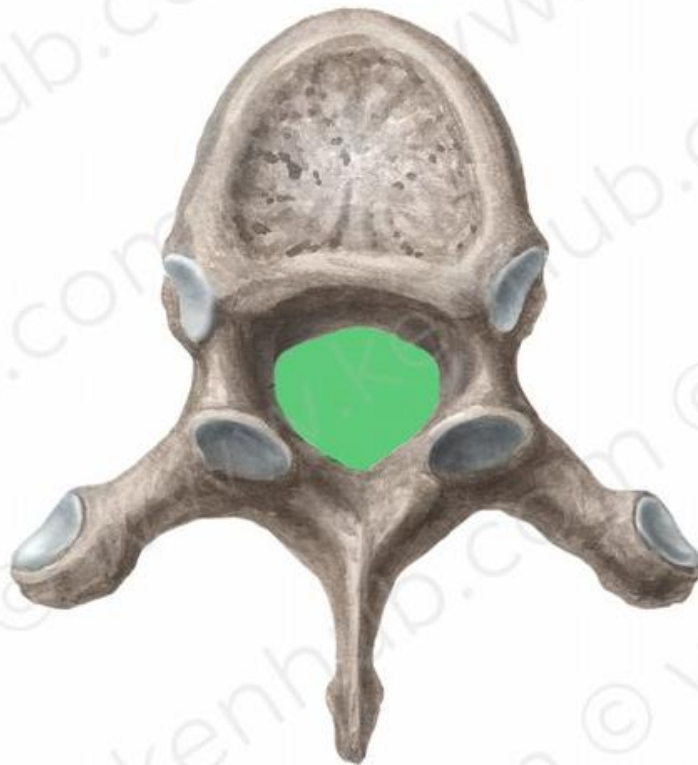

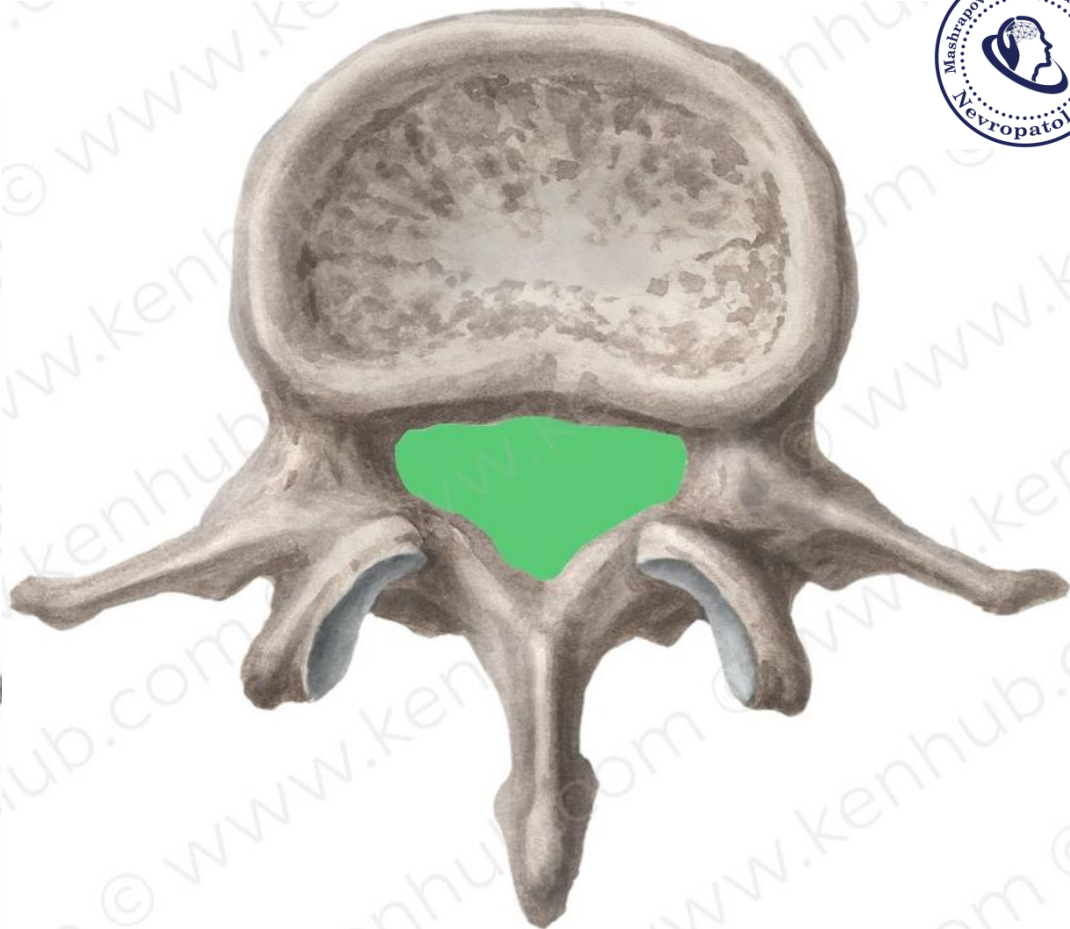

Processus spinosus



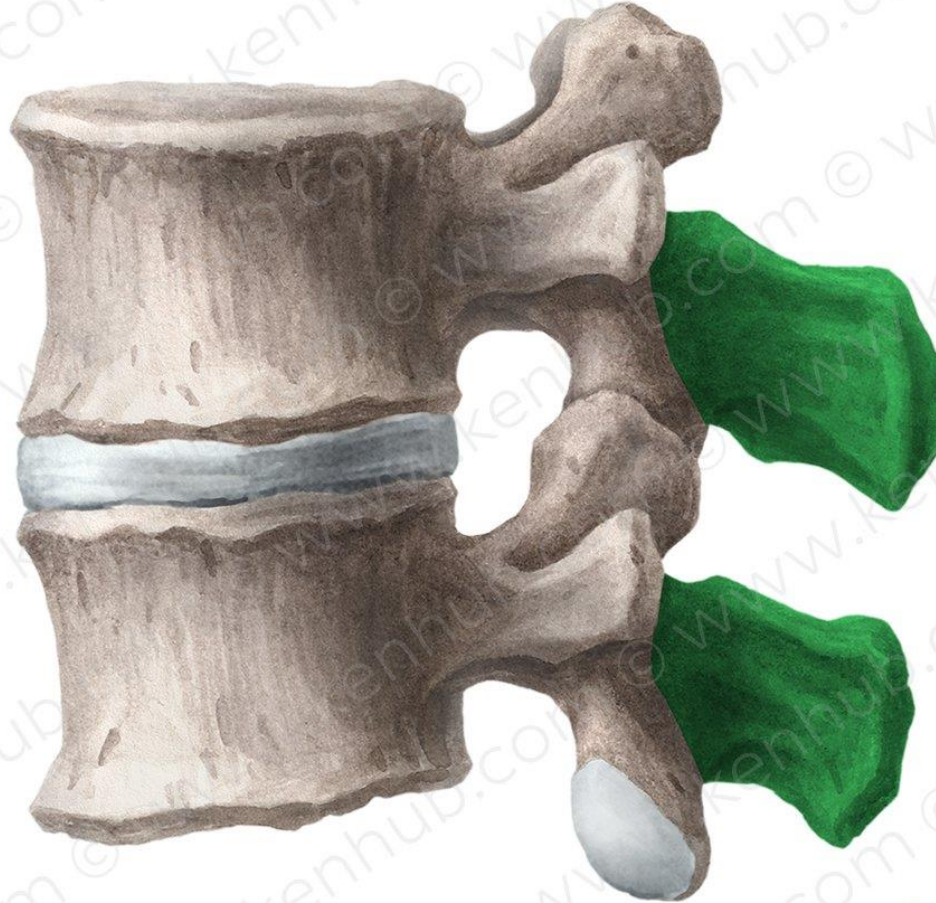

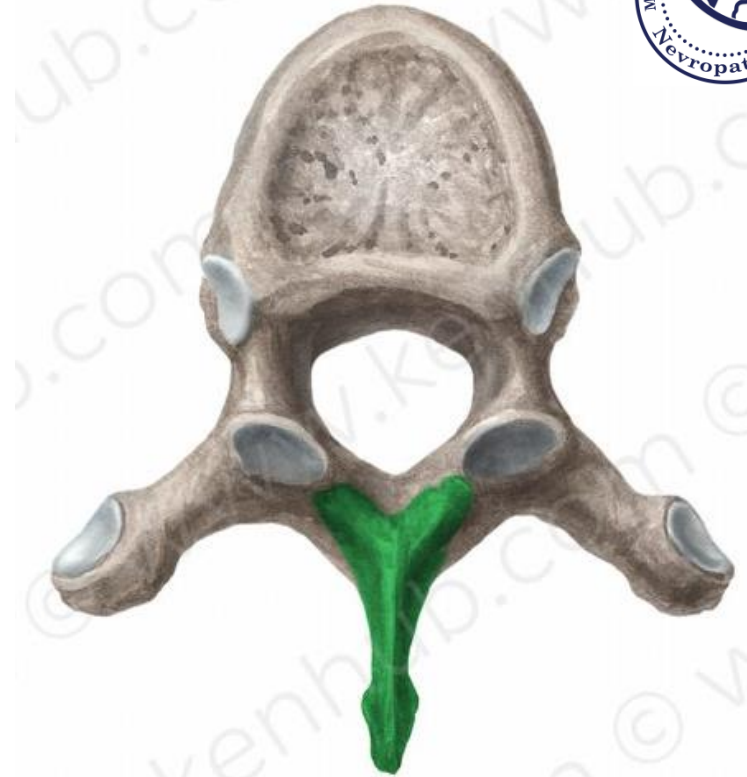

Processus transversus



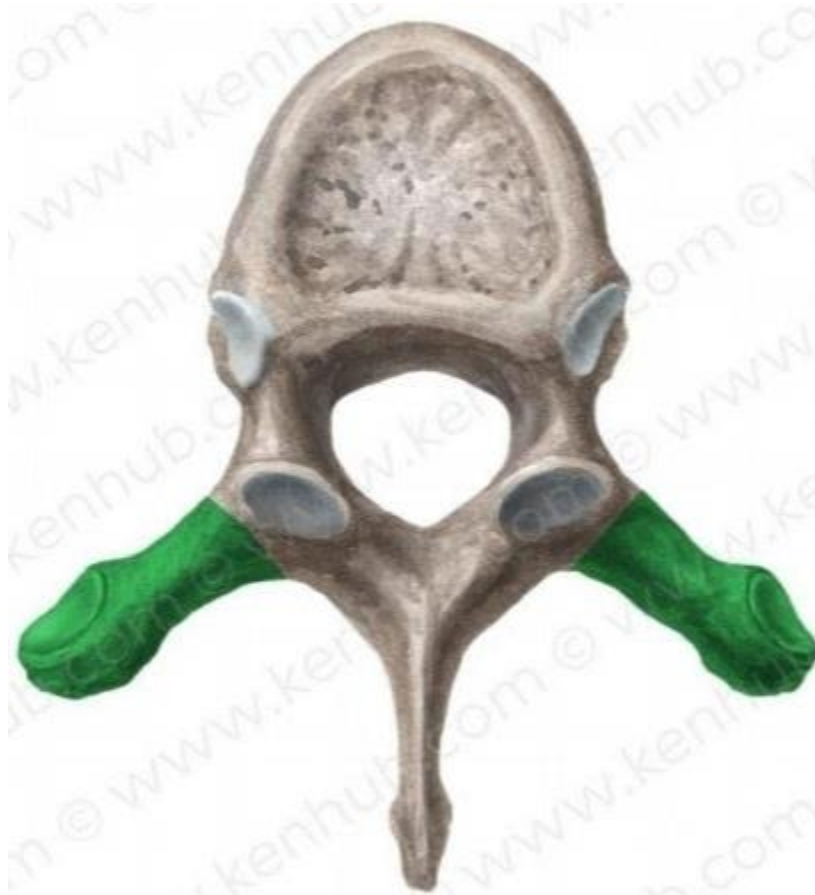

Processus articularis superior et inferioris



Processus articularis superior et inferioris



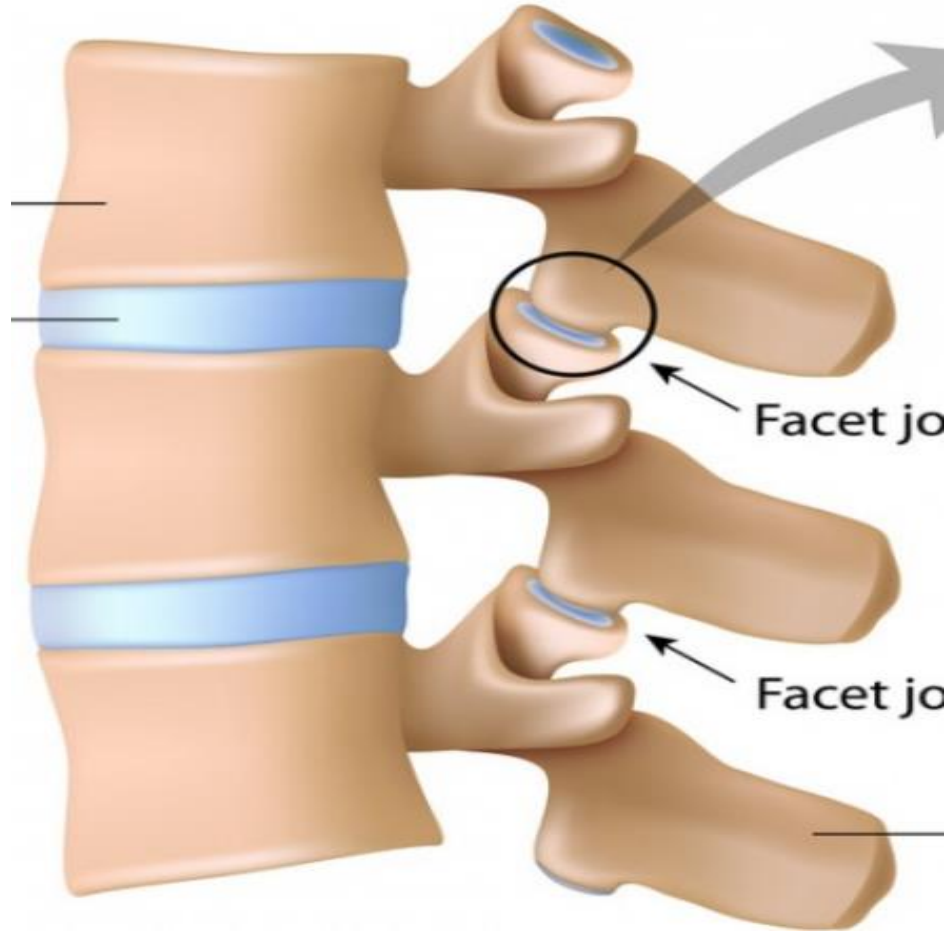

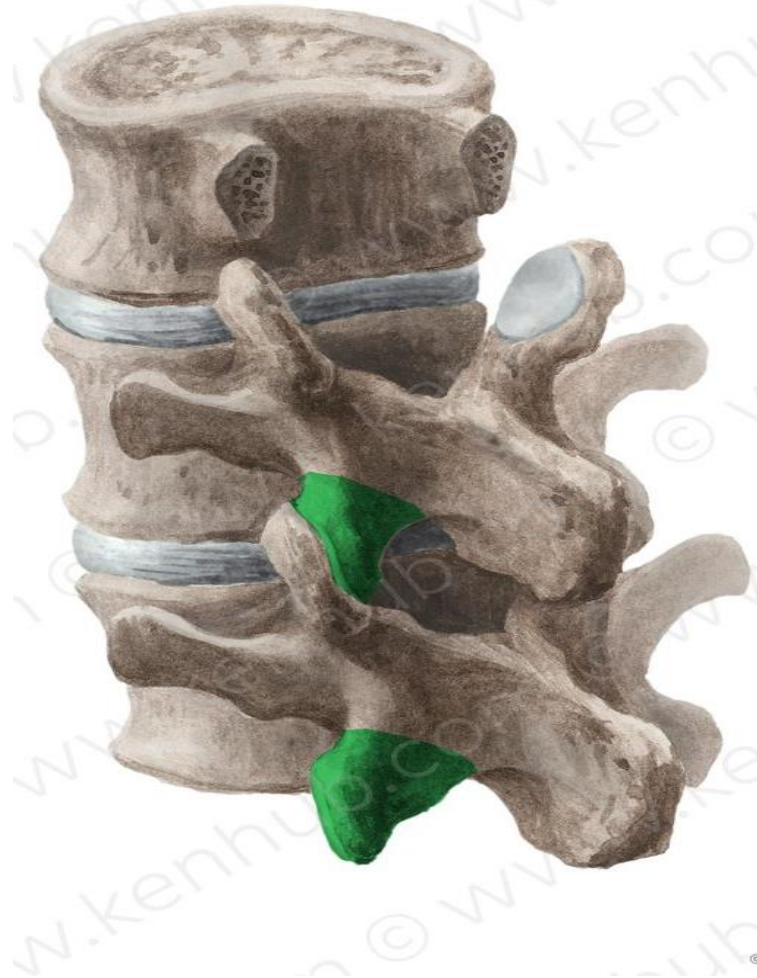

Foramen intervertebrale



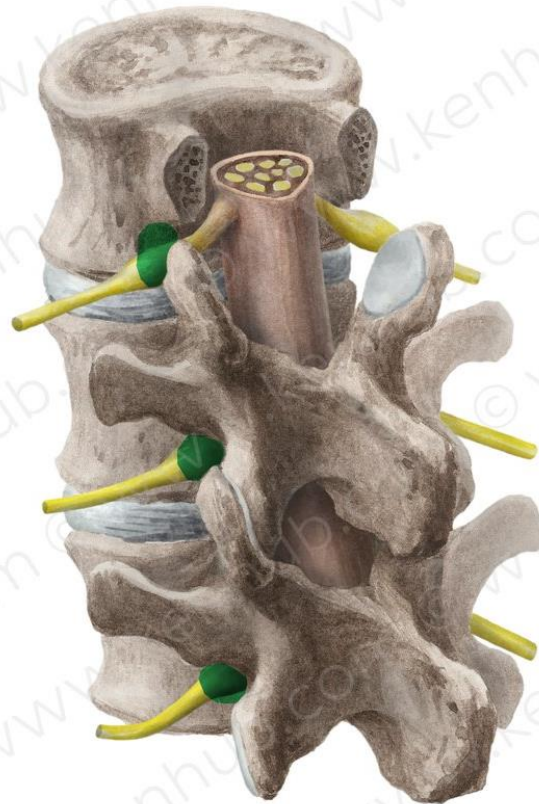

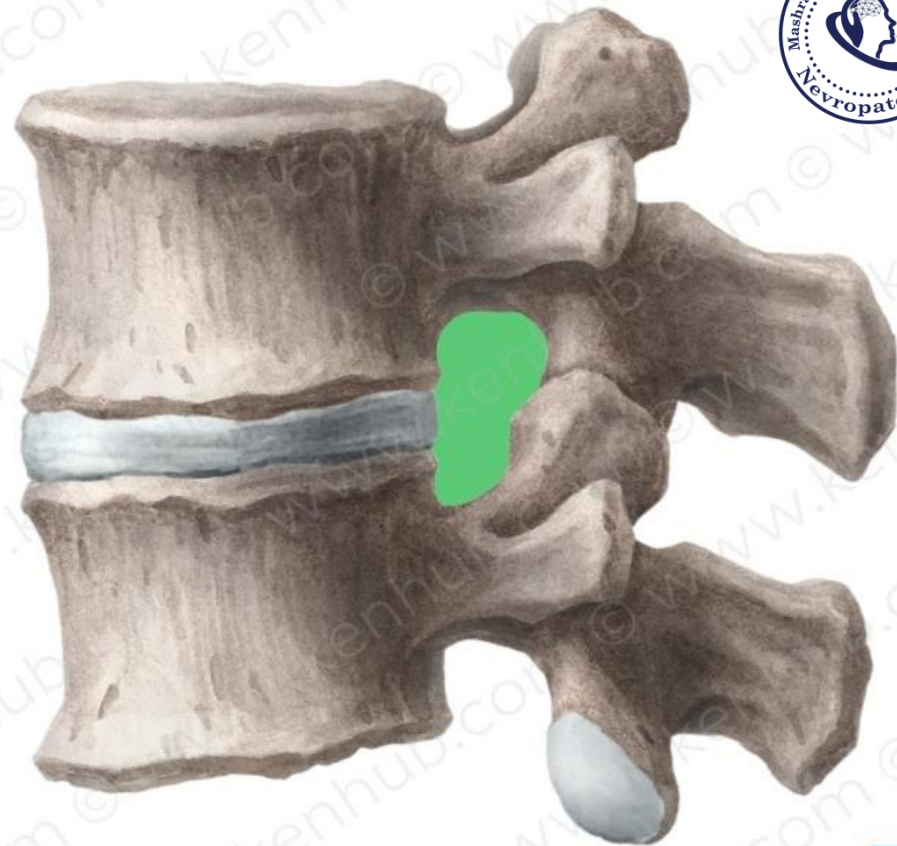

Bo'yin umurtqalari



Tuzilishiga ko'ra

tipik

atipik



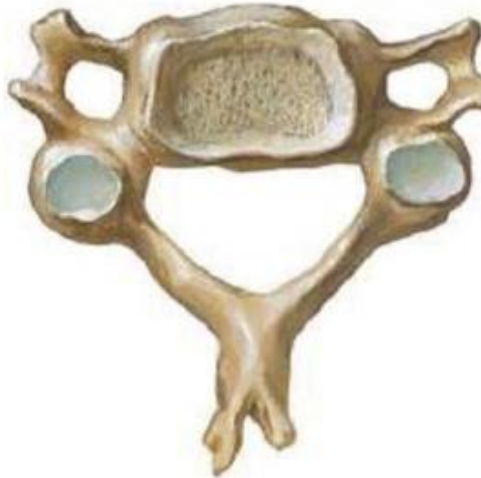

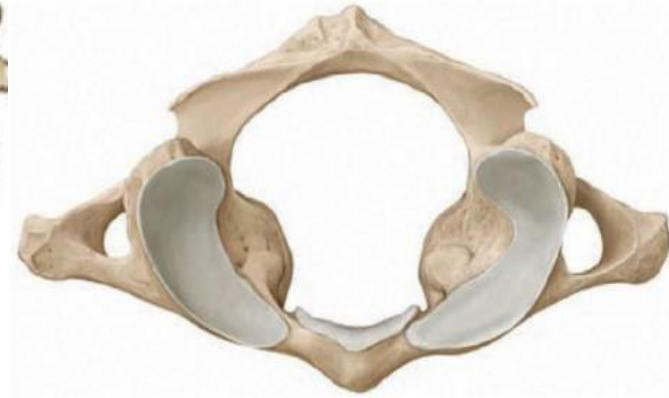

1. **Corpus vertebra**
2. **Arcus vertebra**
3. **Foramen vertebra**
4. **Processus vertebra:**

Pr. Spinosus

Pr. Transversus

Pr. Articularis superior

Pr. Articularis inferior

5. **Foramen transversarium**

Bo'yin umurtqalari



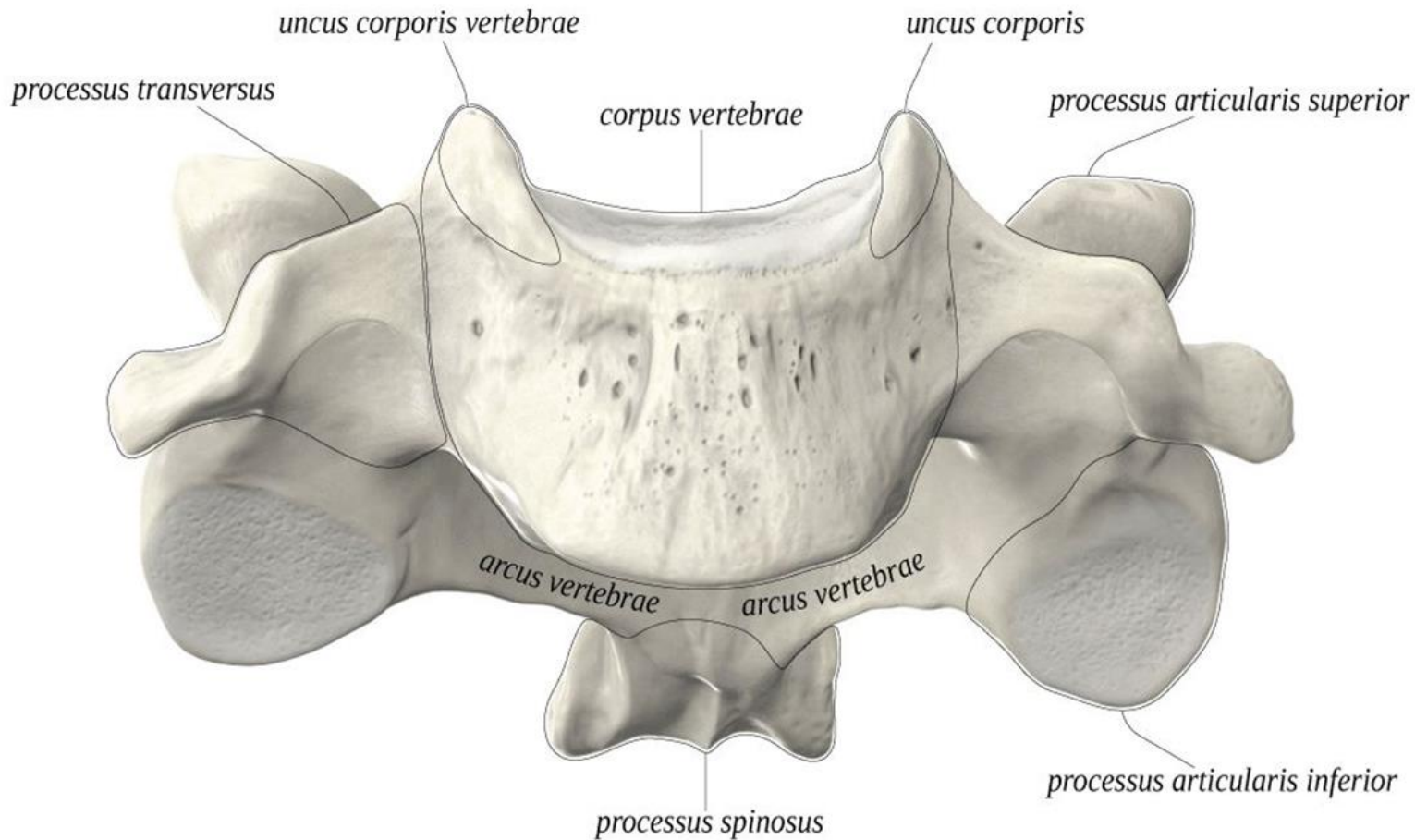

Bo'yin umurtqalari



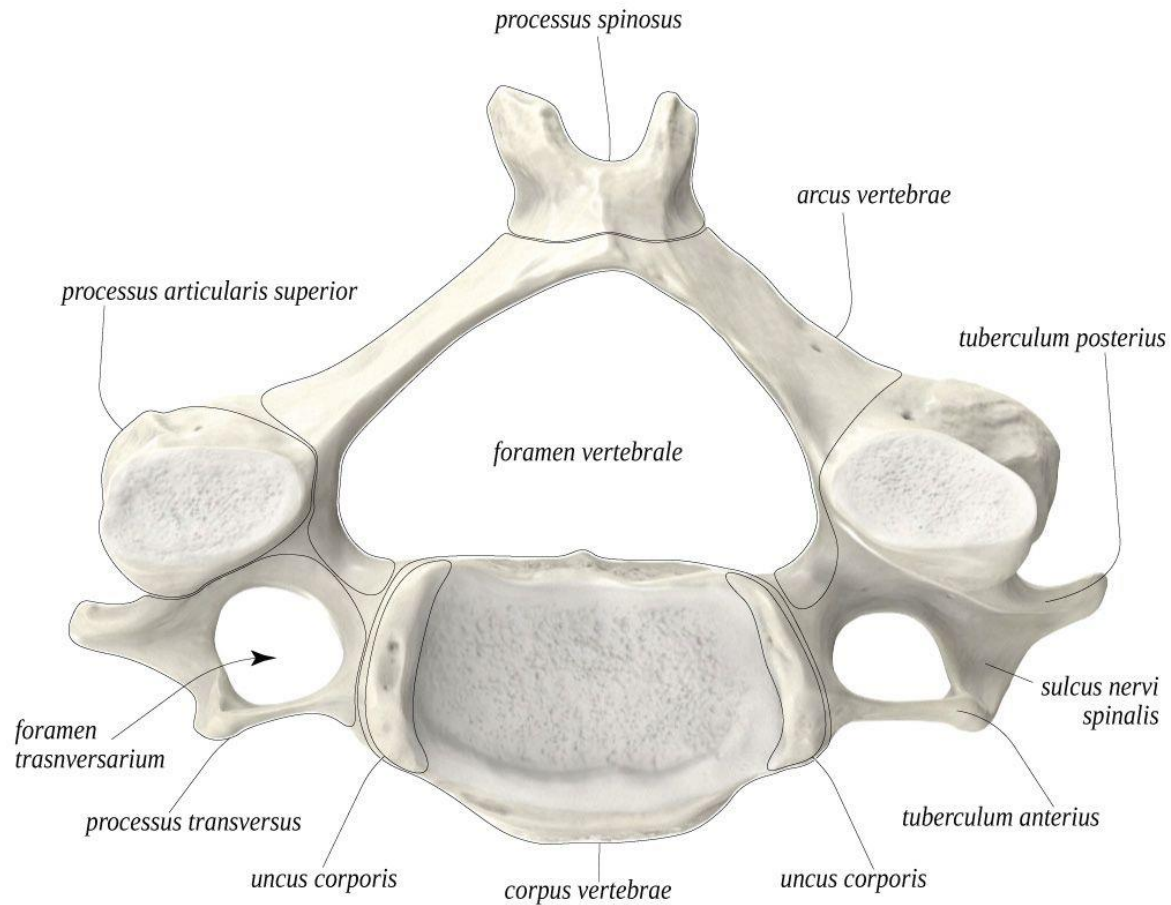

Corpus vertebrae



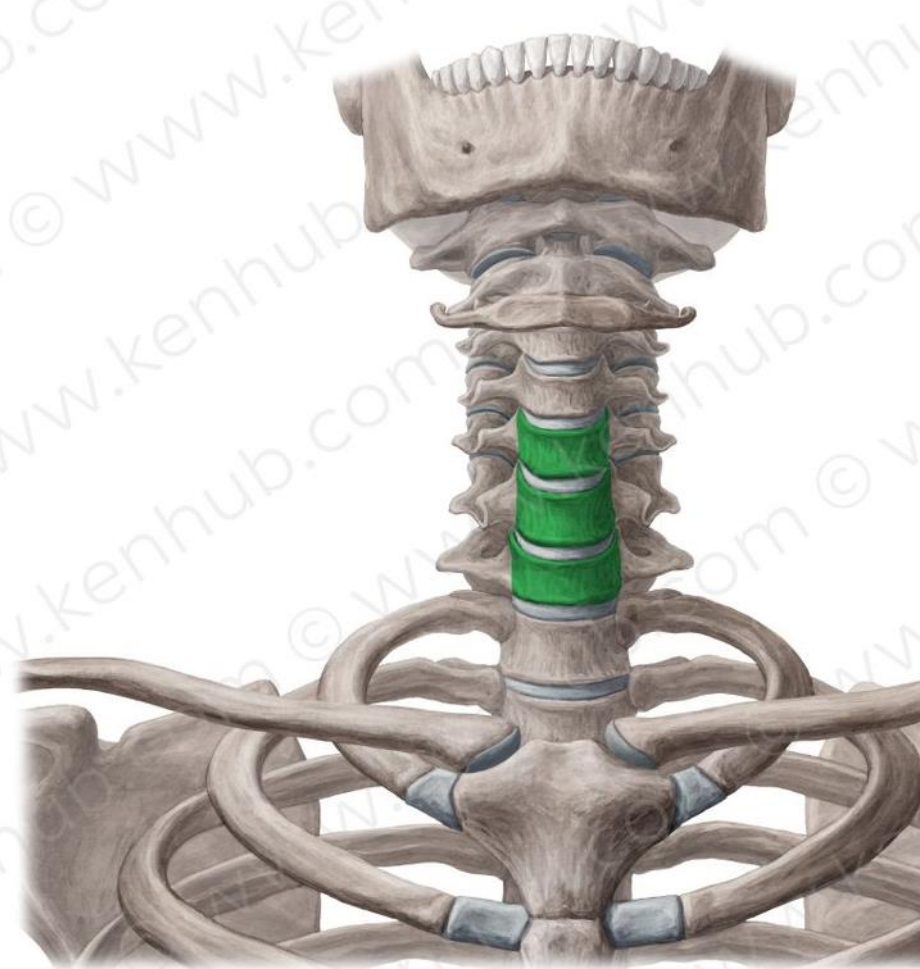

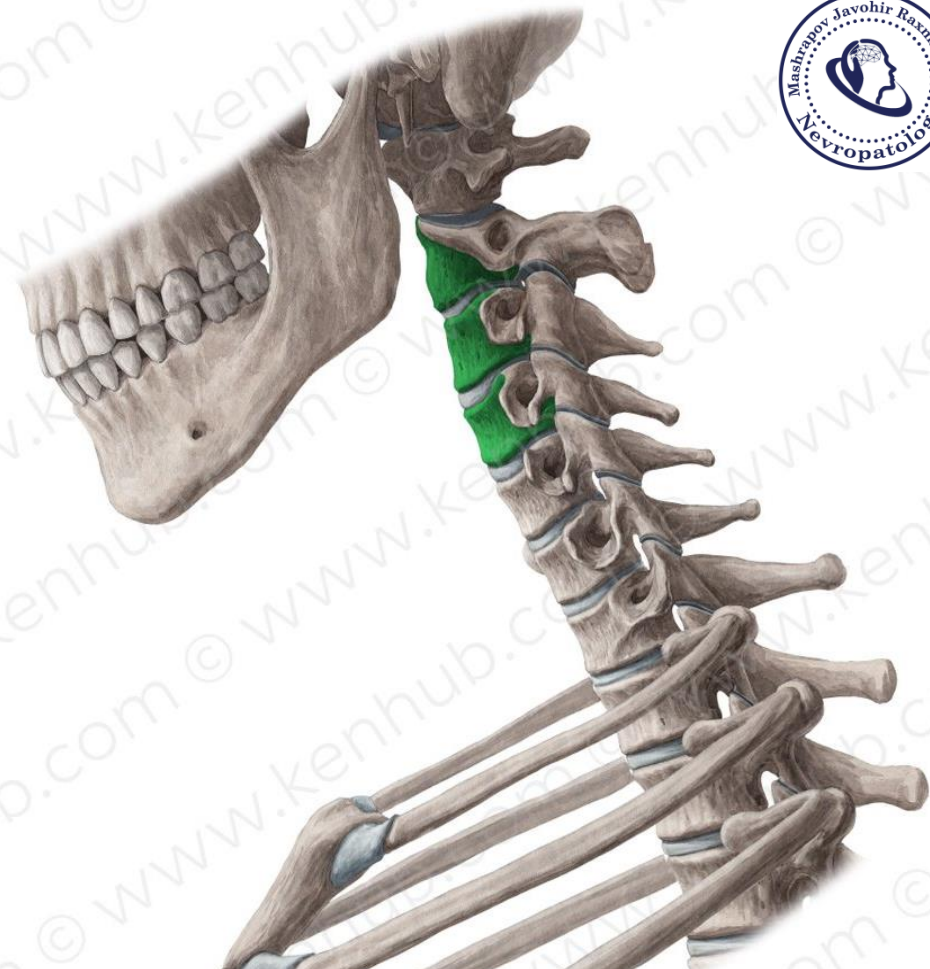

Processus transversus

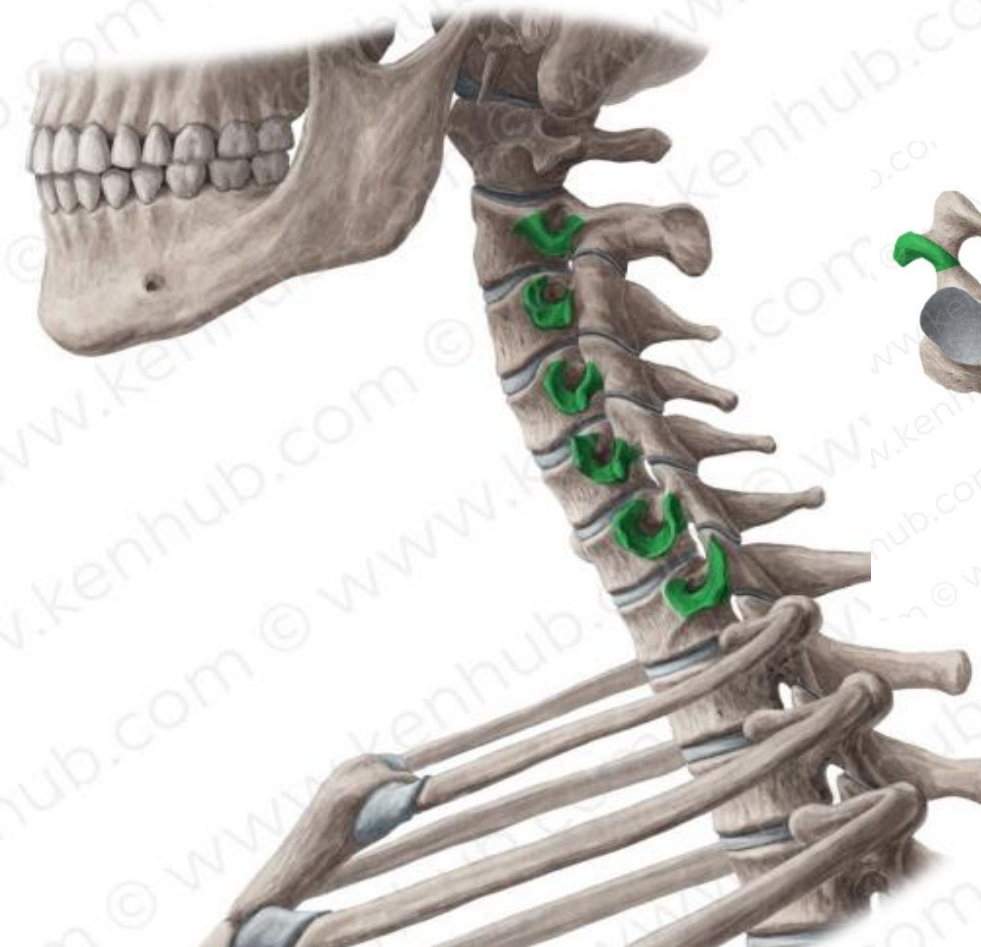

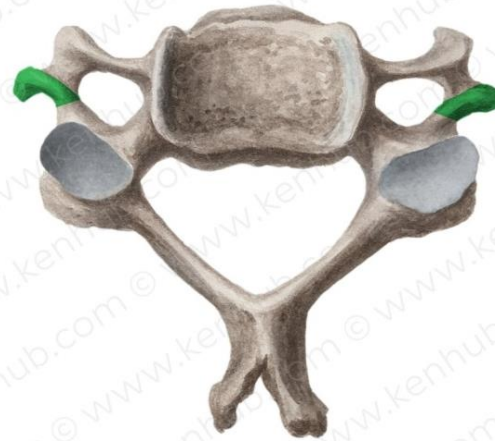

Tuberculum
anterius

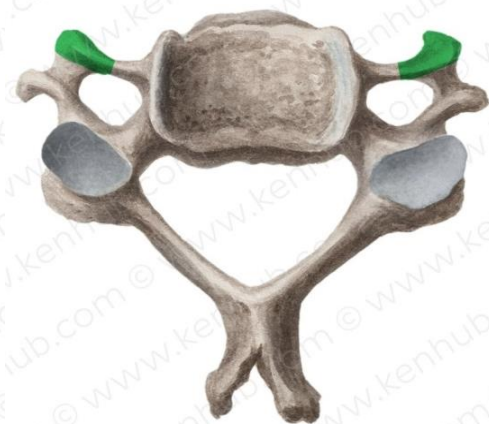

Tuberculum
posterius

Processus spinosus



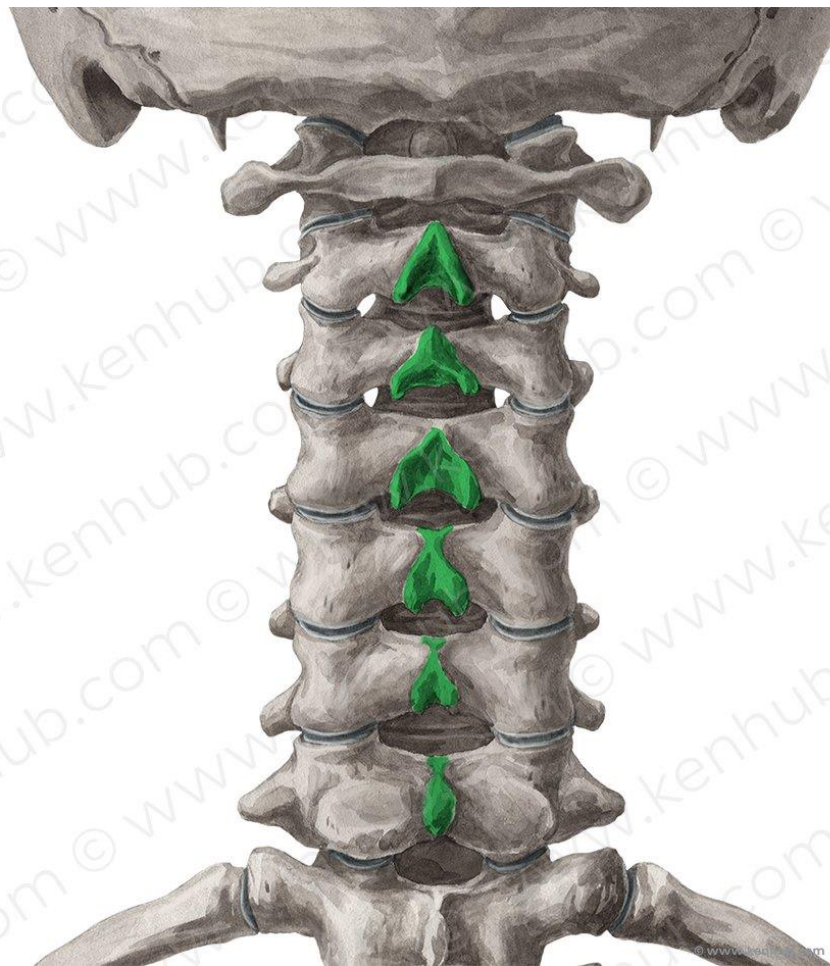

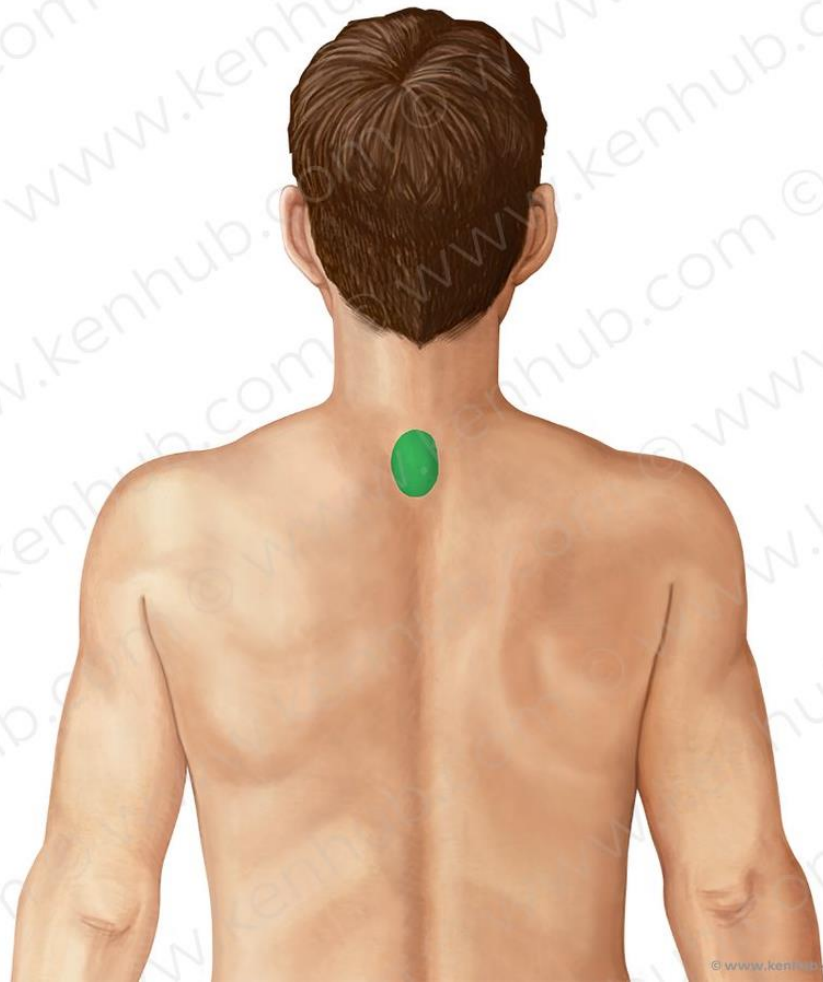

Foramen transversarium



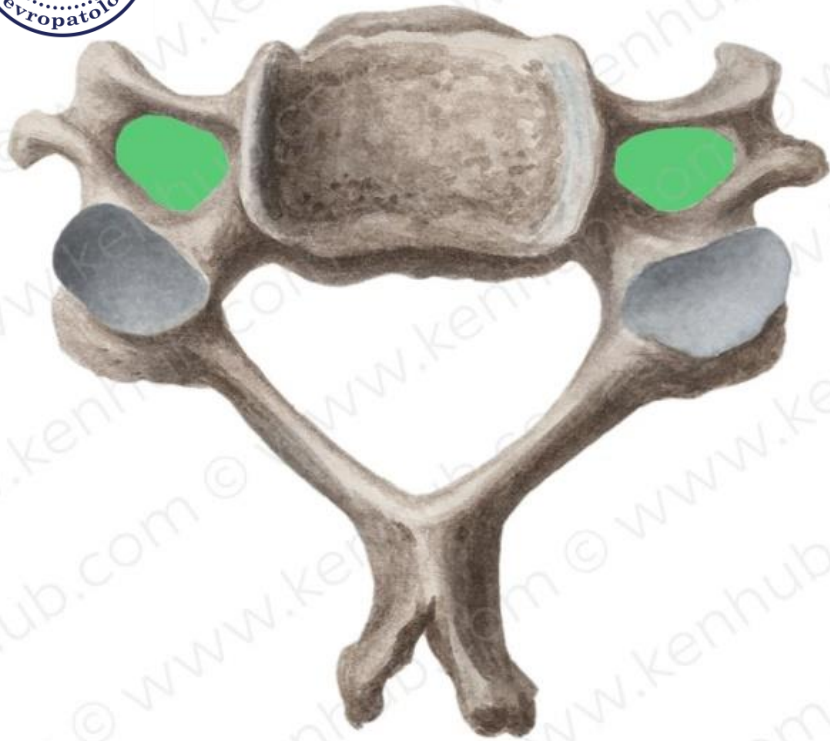

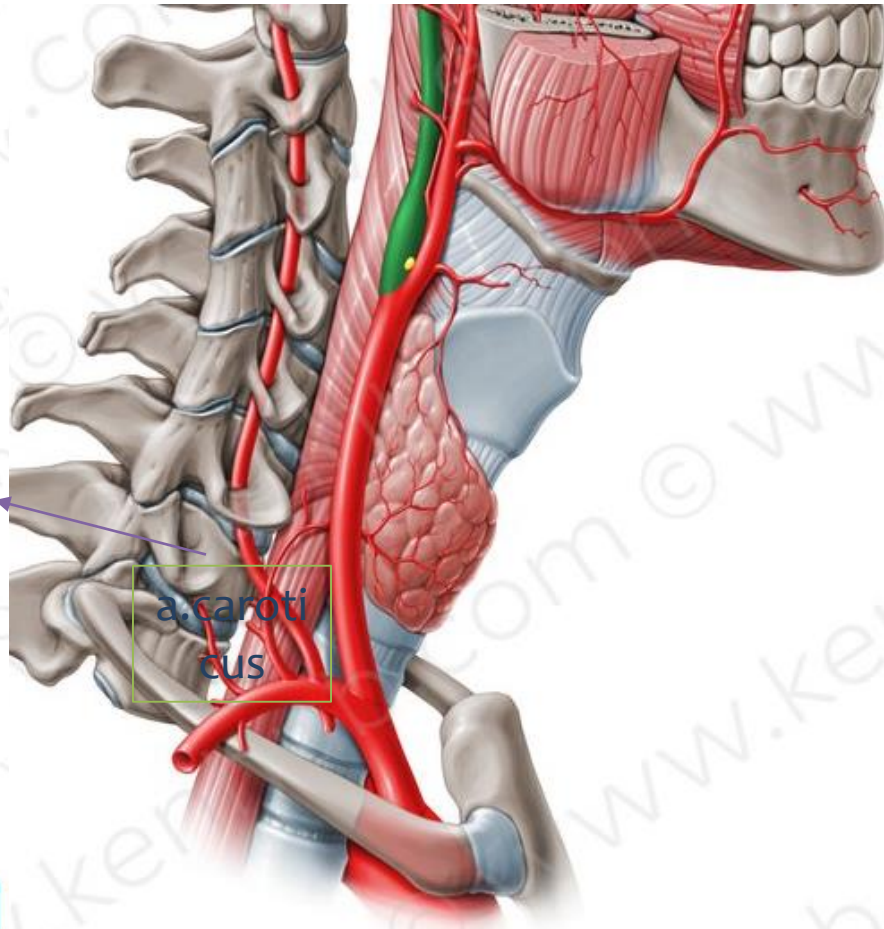

Birinchi bo'yin umurtqasi (atlas)



- **Atlantda mavjud bo'lmagan tuzilmalar:**

1. Corpus vertebra
2. Processus spinosus
3. Processus articularis

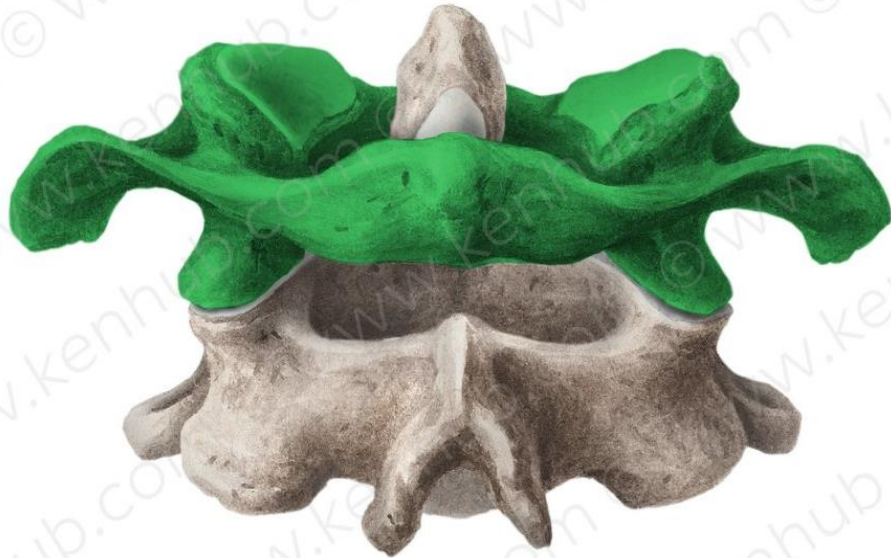

1. Arcus anterior
2. Arcus posterior
3. Massae lateralis
4. Tuberculum anterius
5. Tuberculum posterius
6. Fovea dentis
7. Fovea articularis superior
8. Fovea articularis inferior
9. Facies articularis superior
10. Facies articularis inferior
11. Sulcus arteriae vertebralis
12. Processus transversus
13. Foramen transversarium
14. Foramen vertebrale

Birinchi bo'yin umurtqasi (atlas)



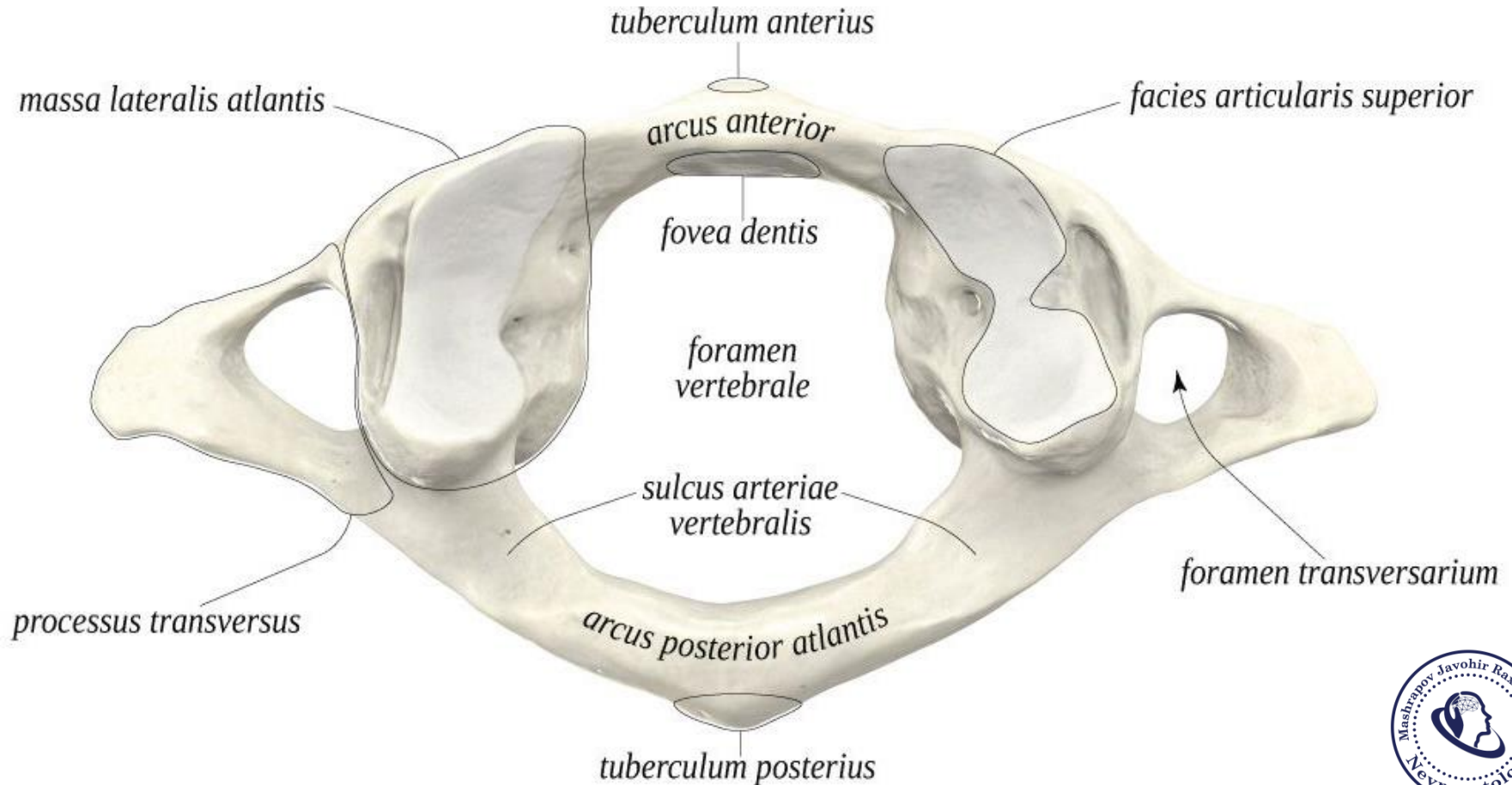

Birinchi bo'yin umurtqasi (atlas)



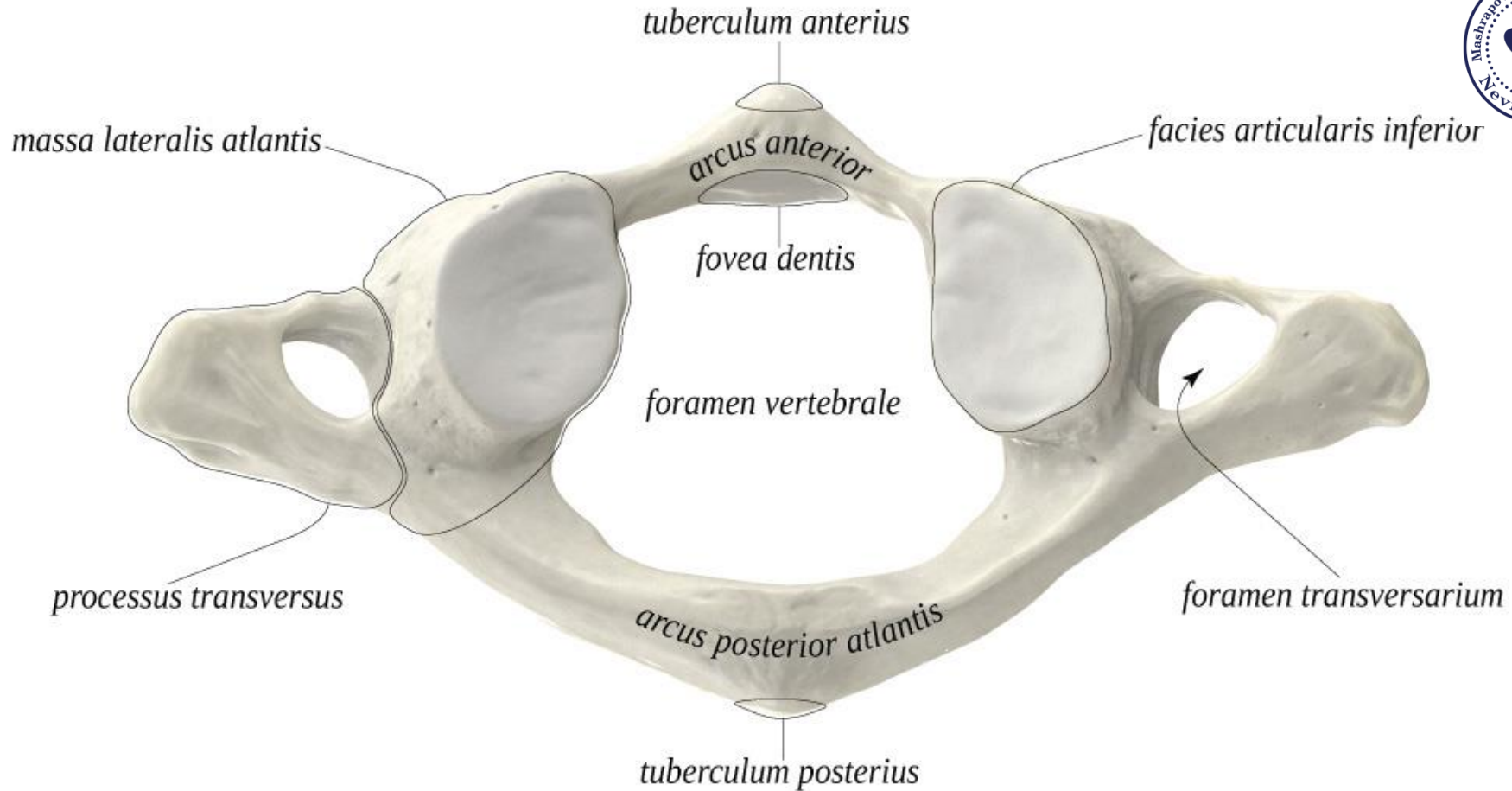

Birinchi bo'yin umurtqasi (atlas)



atlas.mp4



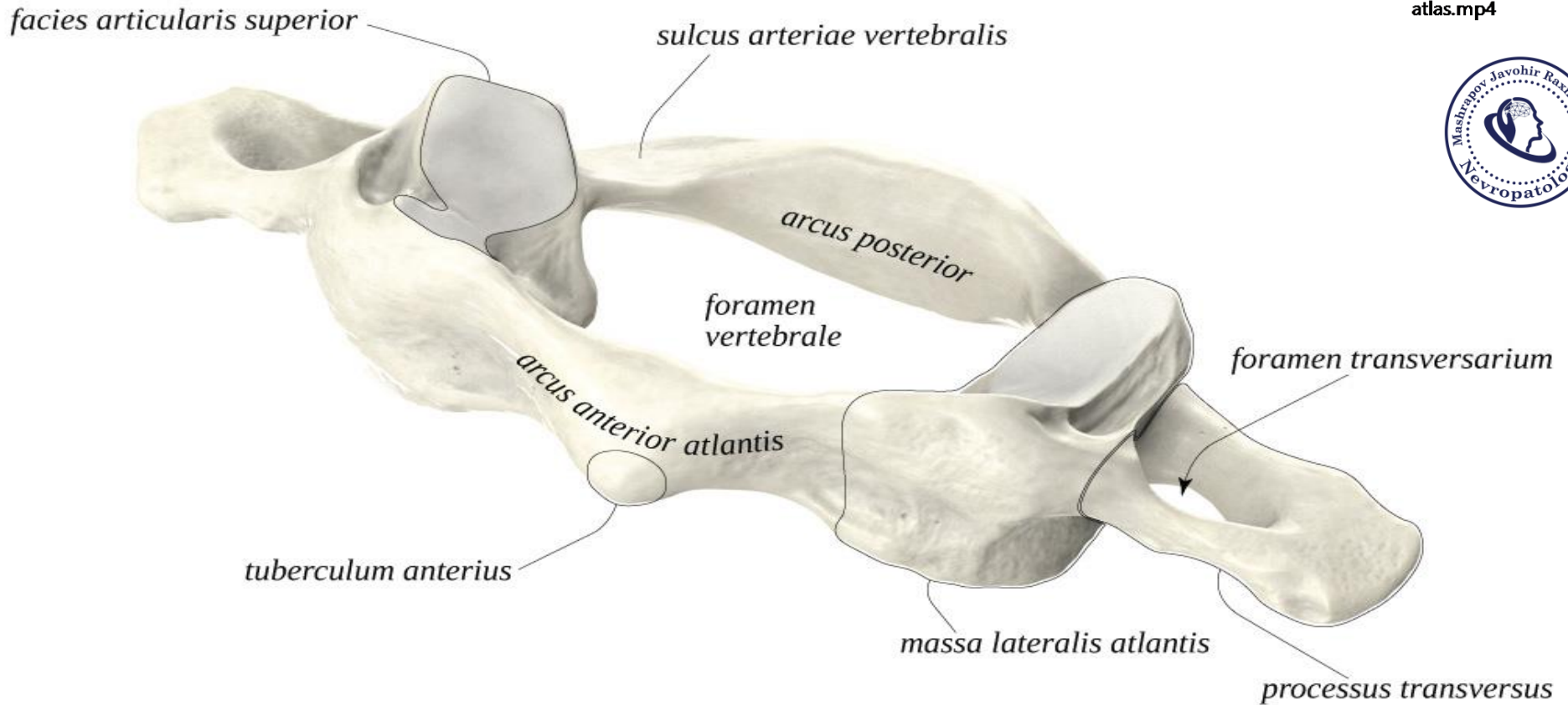

Ikkinchi bo'yin umurtqasi (Axis)



1. Dens
2. Facies articularis anterior
3. Facies articularis posterior
4. Collum dentis
5. Apex dentis
6. Facies articularis superior
7. Facies articularis inferior
8. Corpus vertebrae
9. Arcus vertebrae
10. Processus spinosus
11. Processus articularis inferior
12. Processus transversus
13. Foramen transversarium
14. Foramen vertebrale



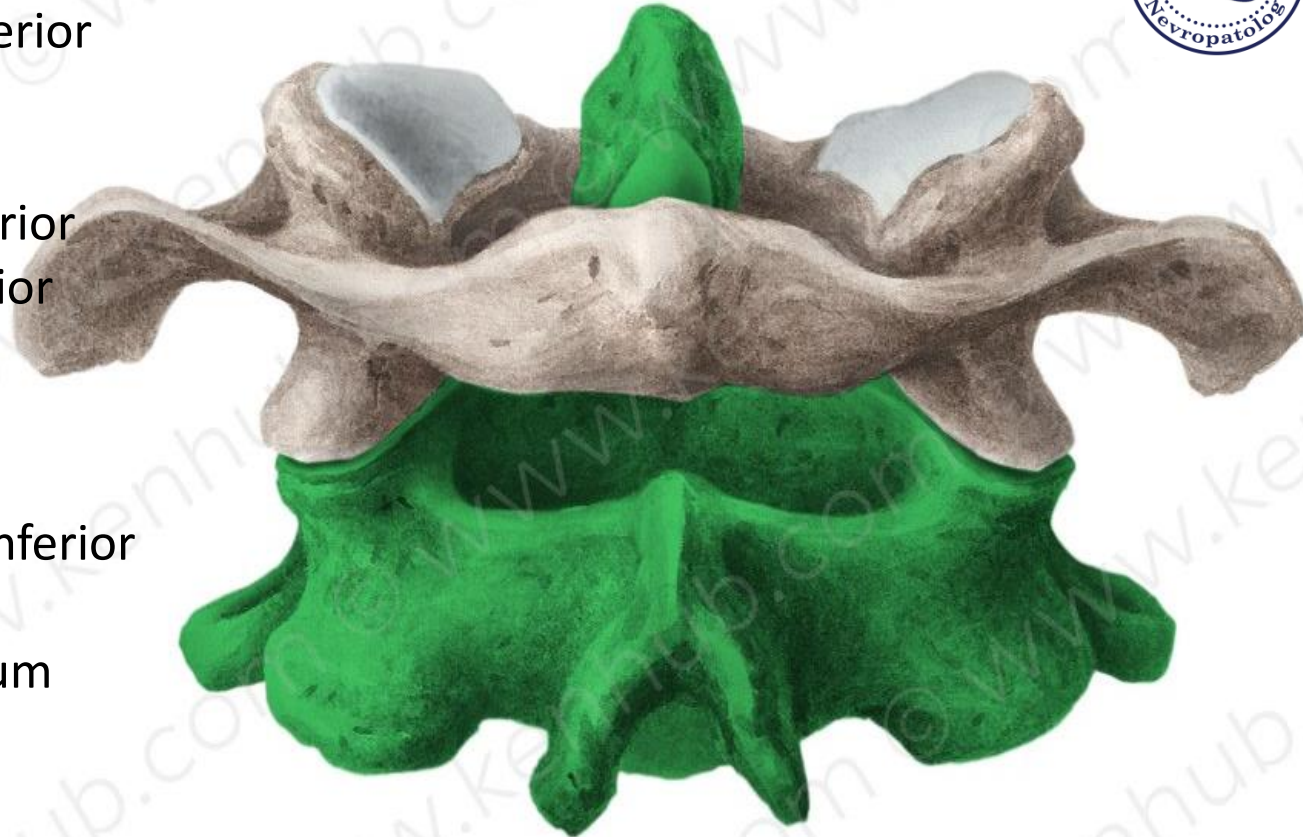

Ikkinchi bo'yin umurtqasi (Axis)



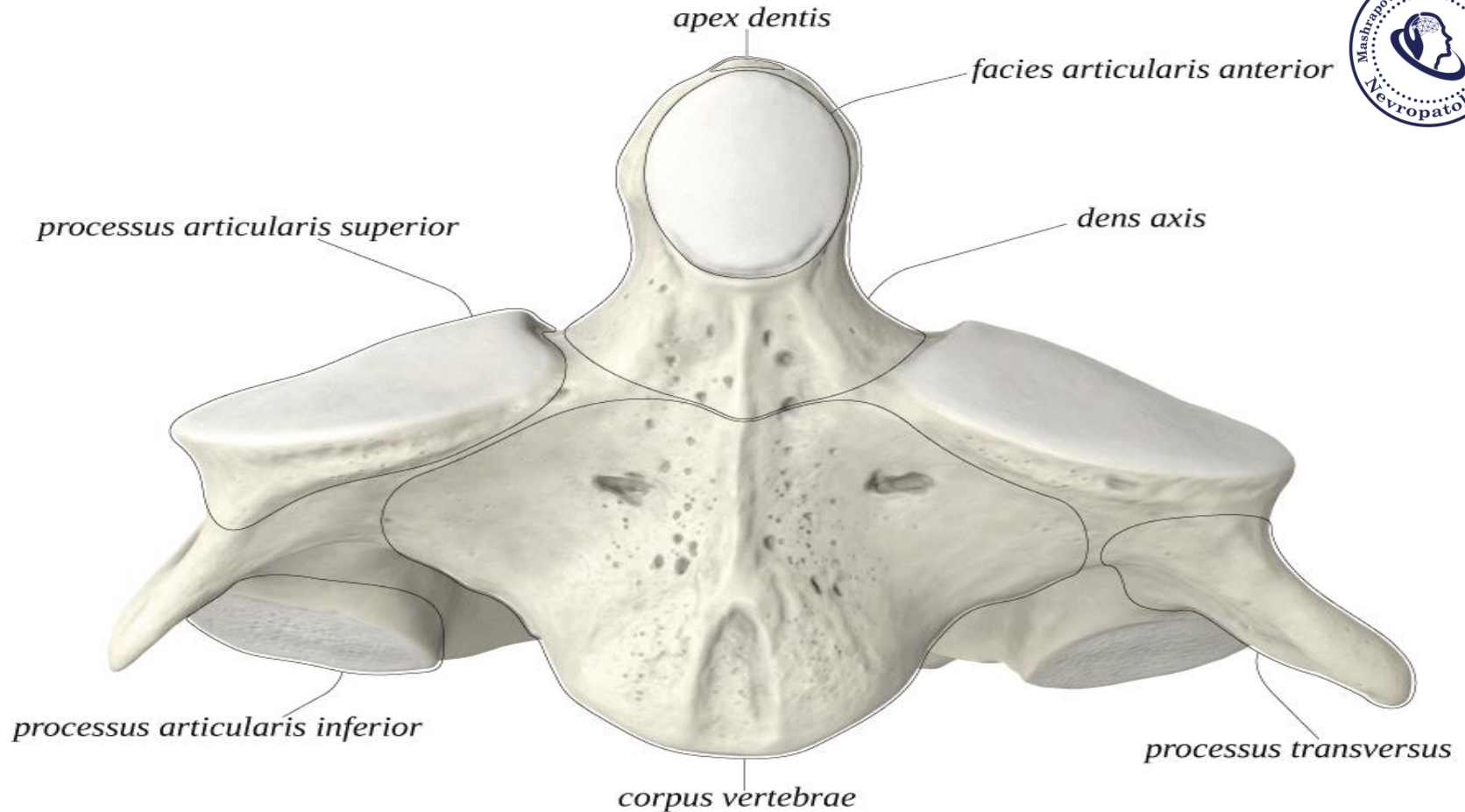

Ikkinchi bo'yin umurtqasi (Axis)



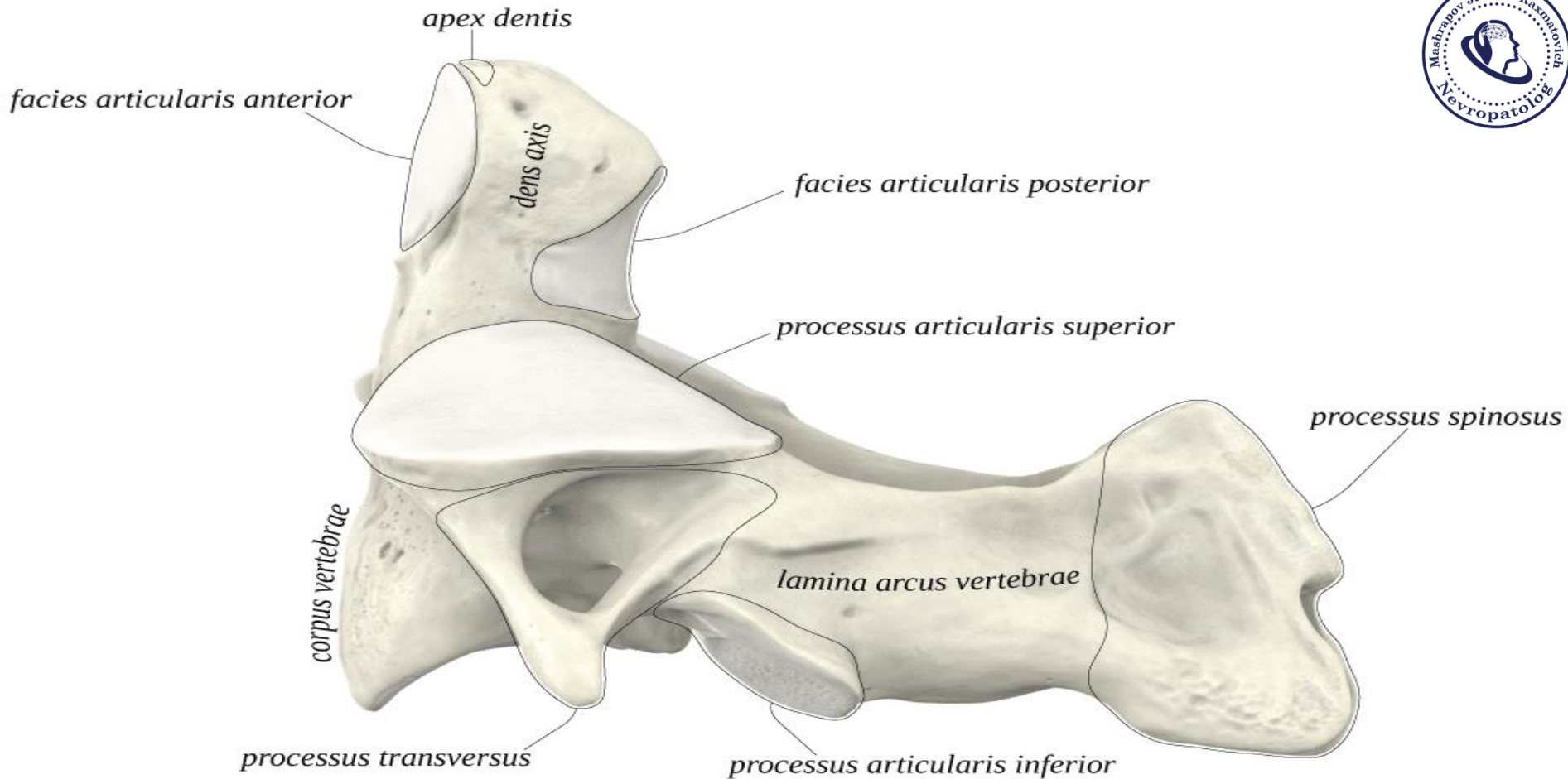

Ikkinchi bo'yin umurtqasi (Axis)



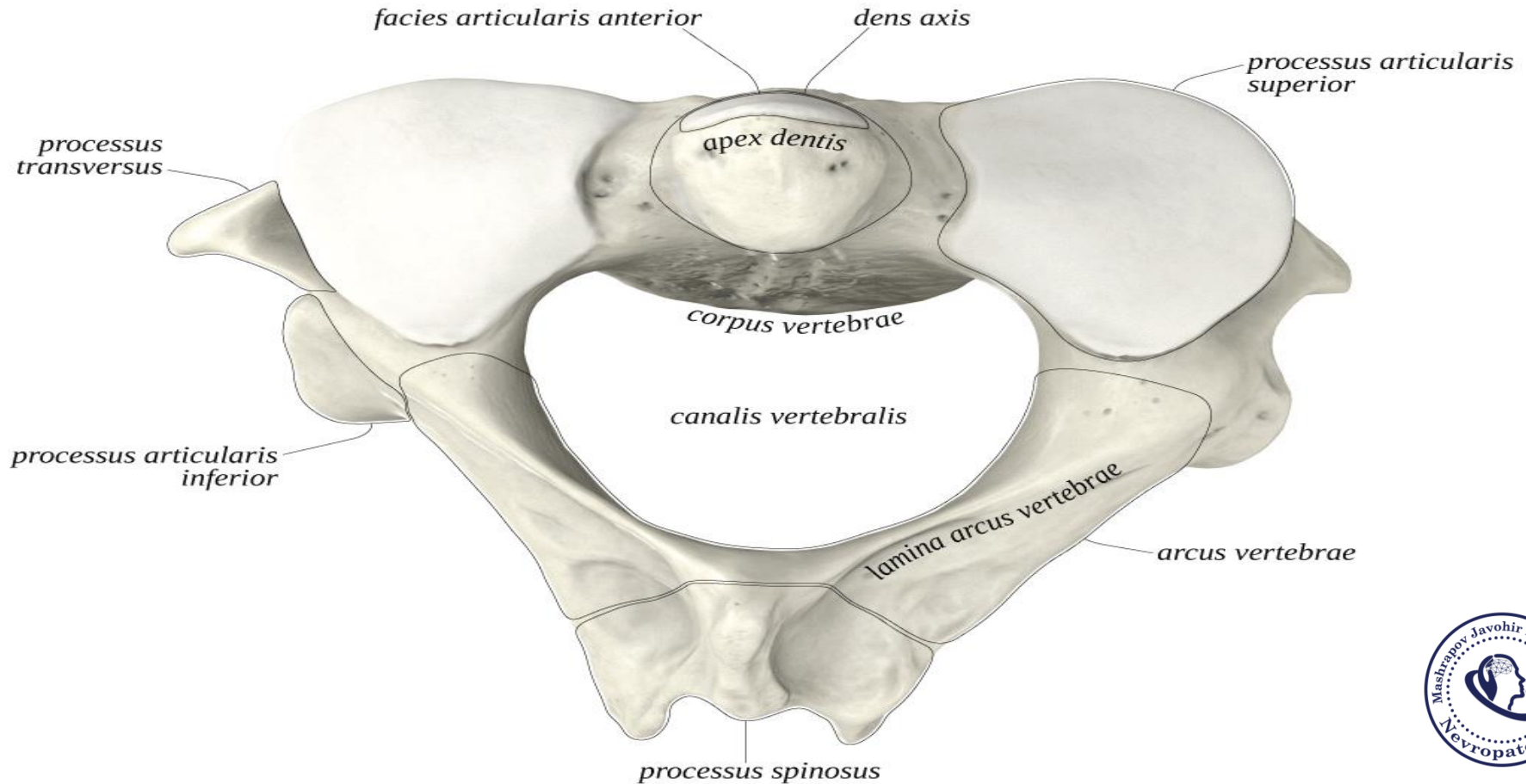

Ikkinchi bo'yin umurtqasi (Axis)

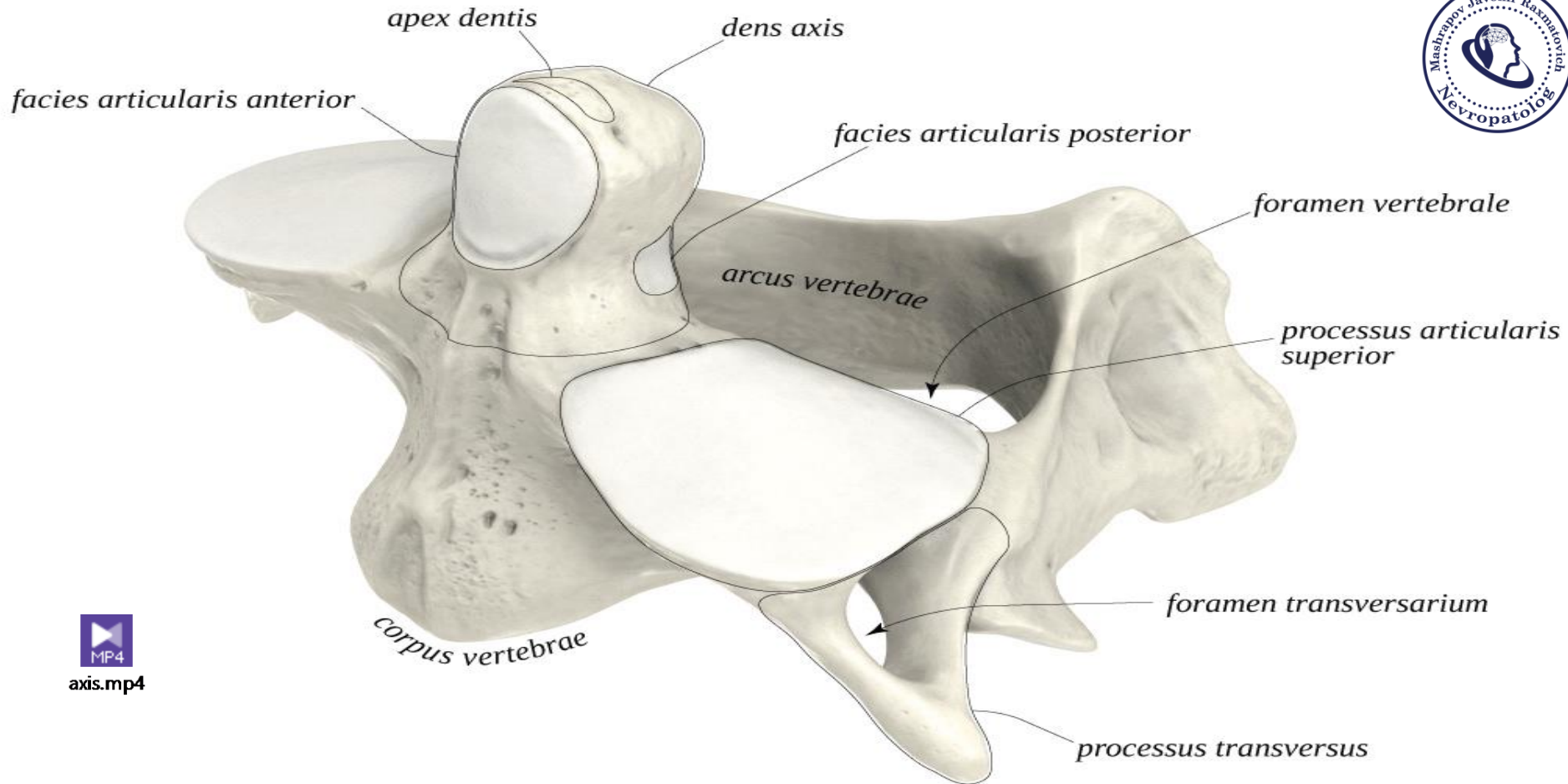

3-7 bo'yin umurtqalari

1. Corpus vertebrae
2. Arcus vertebrae
3. Foramen vertebrale
4. Processus spinosus
5. Processus transversus
6. Tuberculum anterius
7. Tuberculum posterius
8. Foramen transversarium
9. Processus articularis superior
10. Processus articularis inferior
11. Facies articularis superior
12. Facies articularis inferior
13. Tuberculum caroticum (VC6)
14. Vertebrae prominens (VC7)



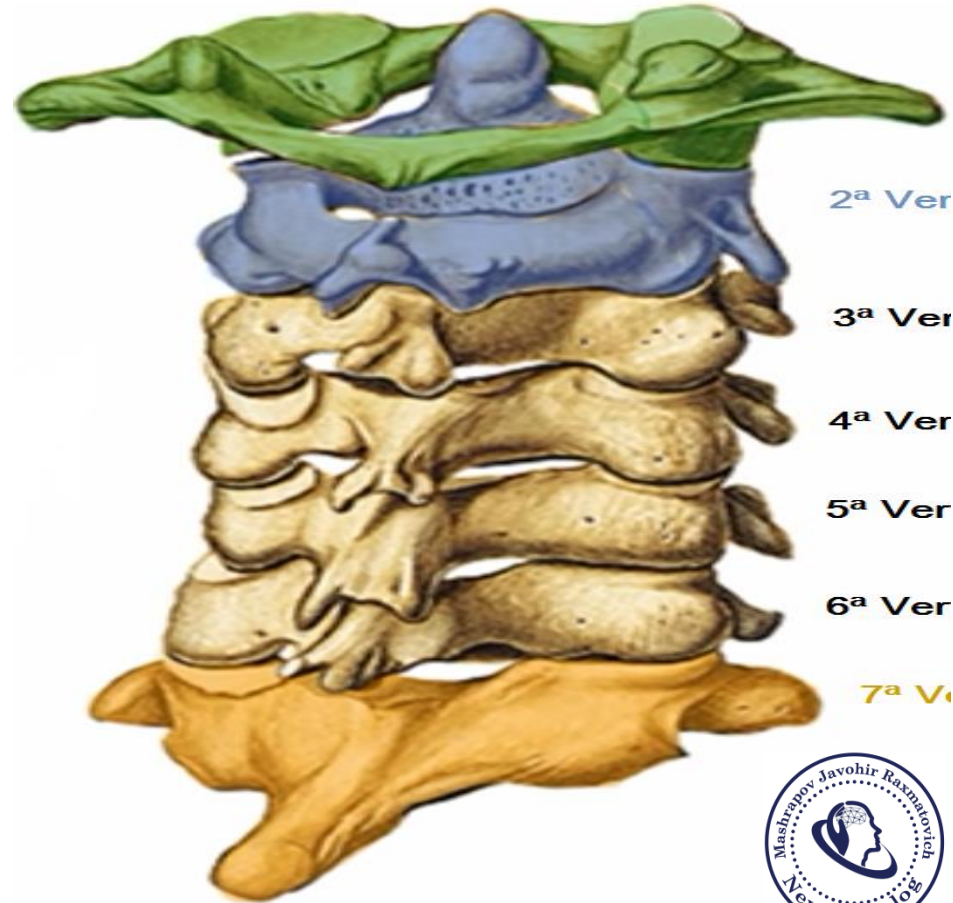

Уйқу домбоғчаси VC 6

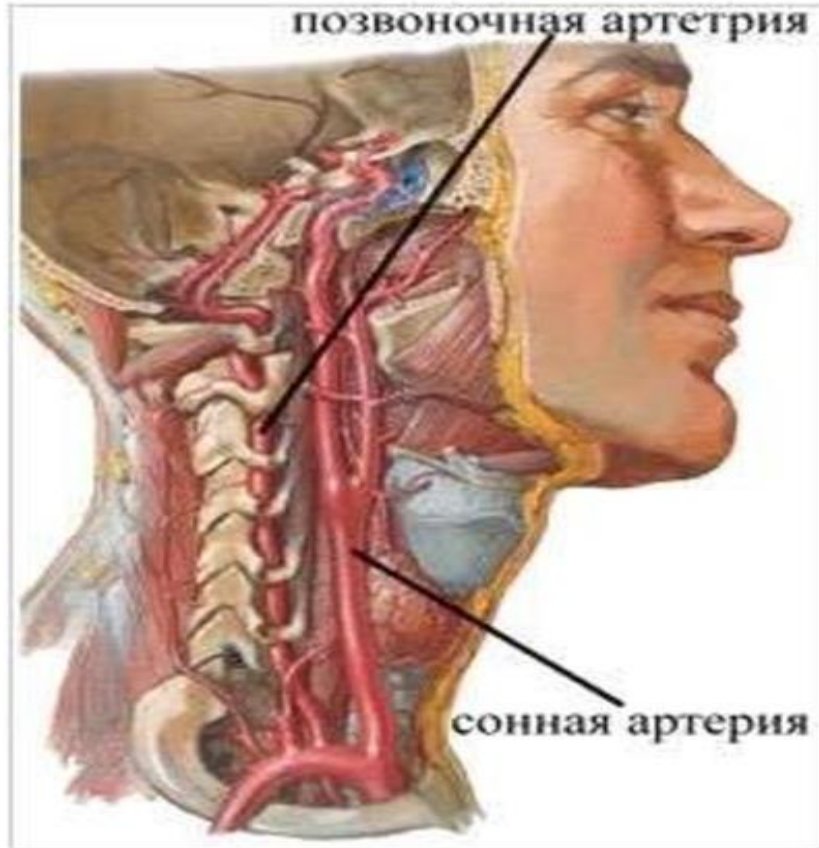

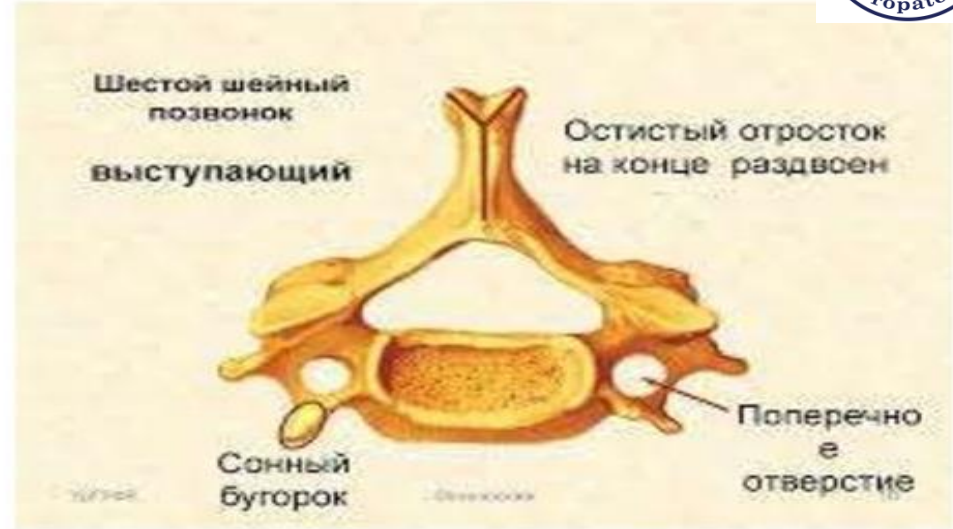

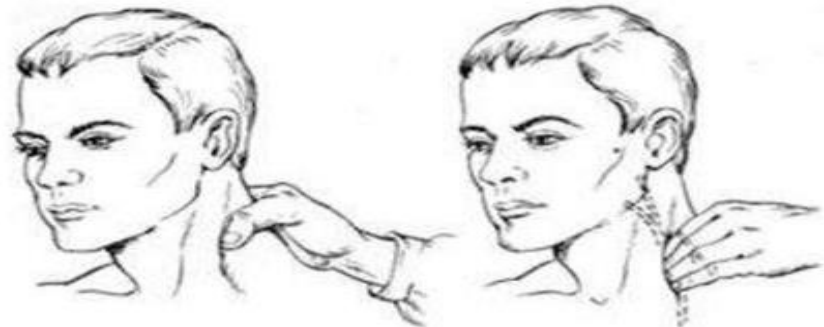

Vertebrae thoracicae

1. Fovea costalis superior
2. Fovea costalis inferior
3. Fovea costalis transversalis
4. Corpus vertebrae
5. Arcus vertebrae
6. Processus articularis superior
7. Processus articularis inferior
8. Processus transversus
9. Processus spinosus
10. Facies articularis superior
11. Facies articularis inferior
12. Incisura vertebralis superior
13. Incisura vertebralis inferior
14. Foramen vertebrae



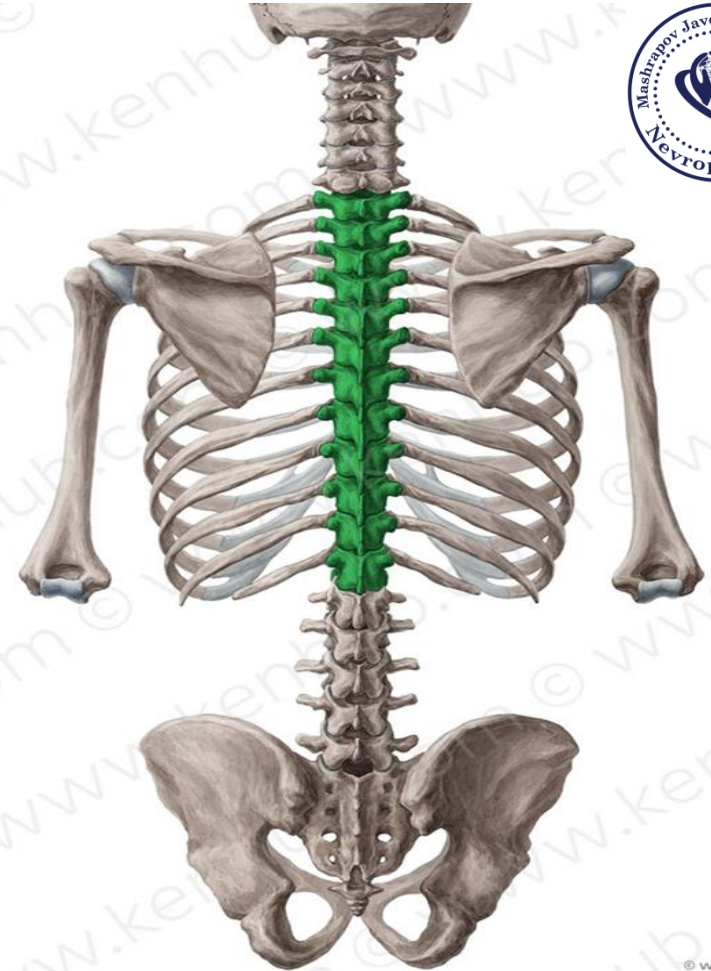

Vertebrae thoracicae



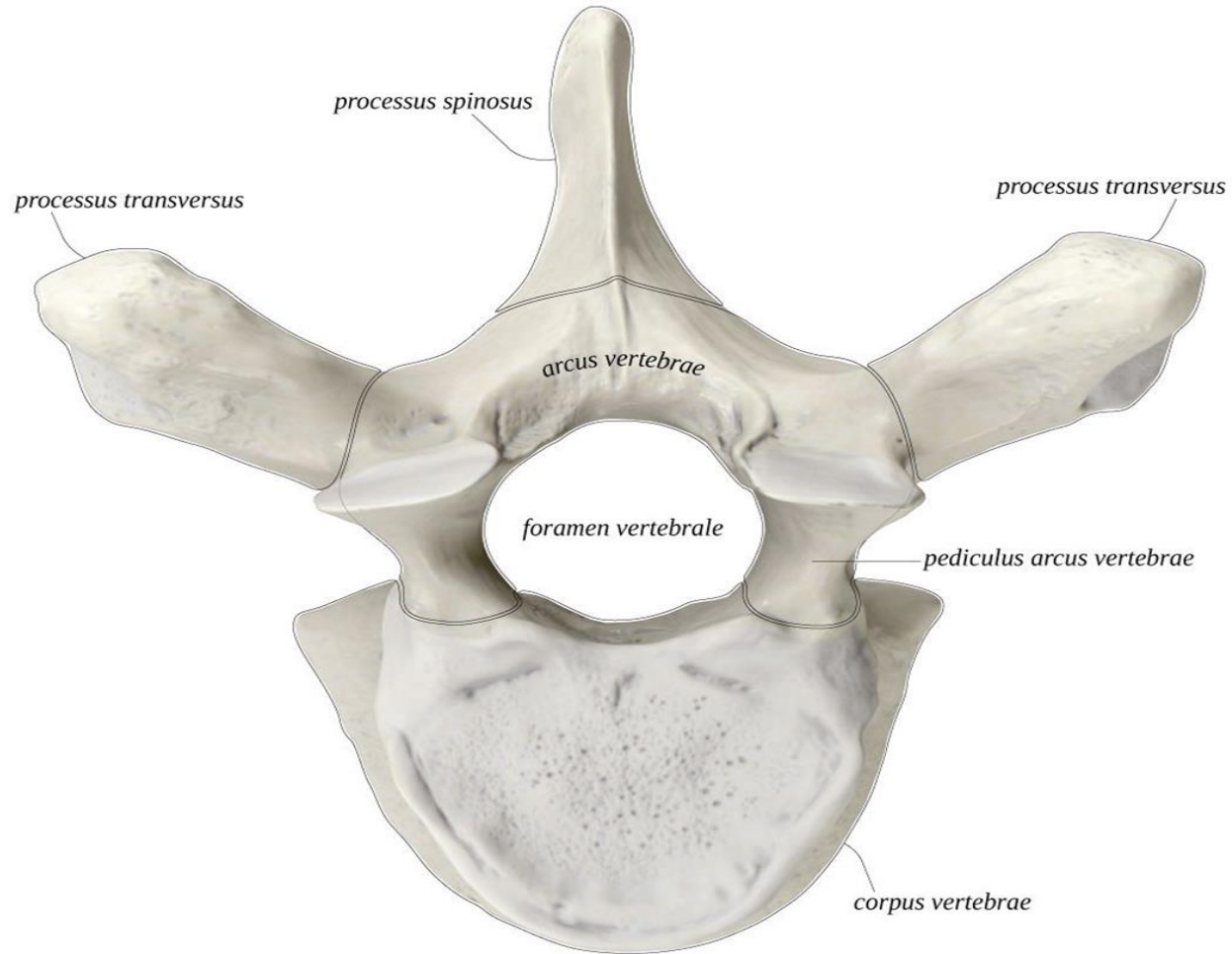

Vertebrae thoracicae



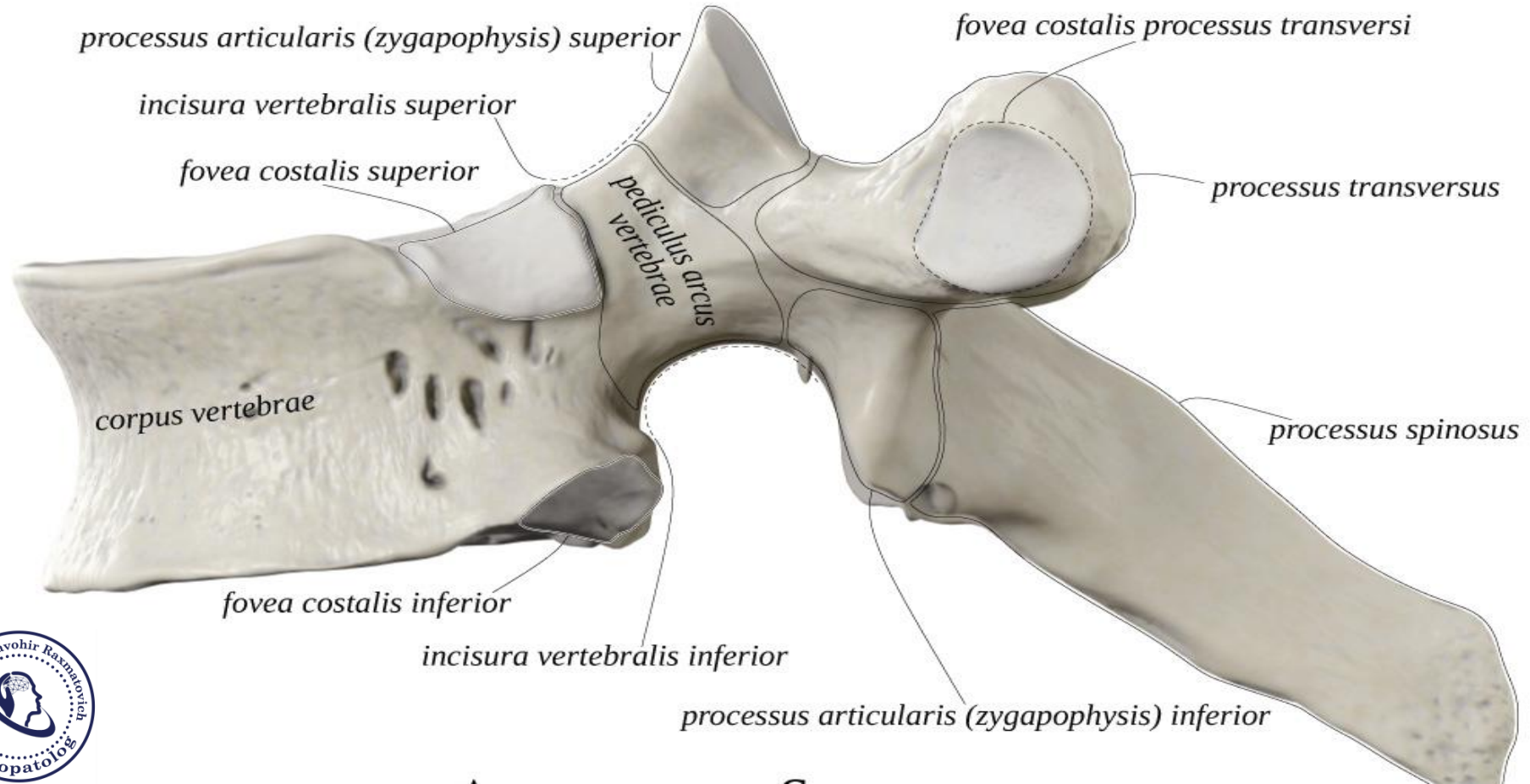

Vertebrae thoracicae



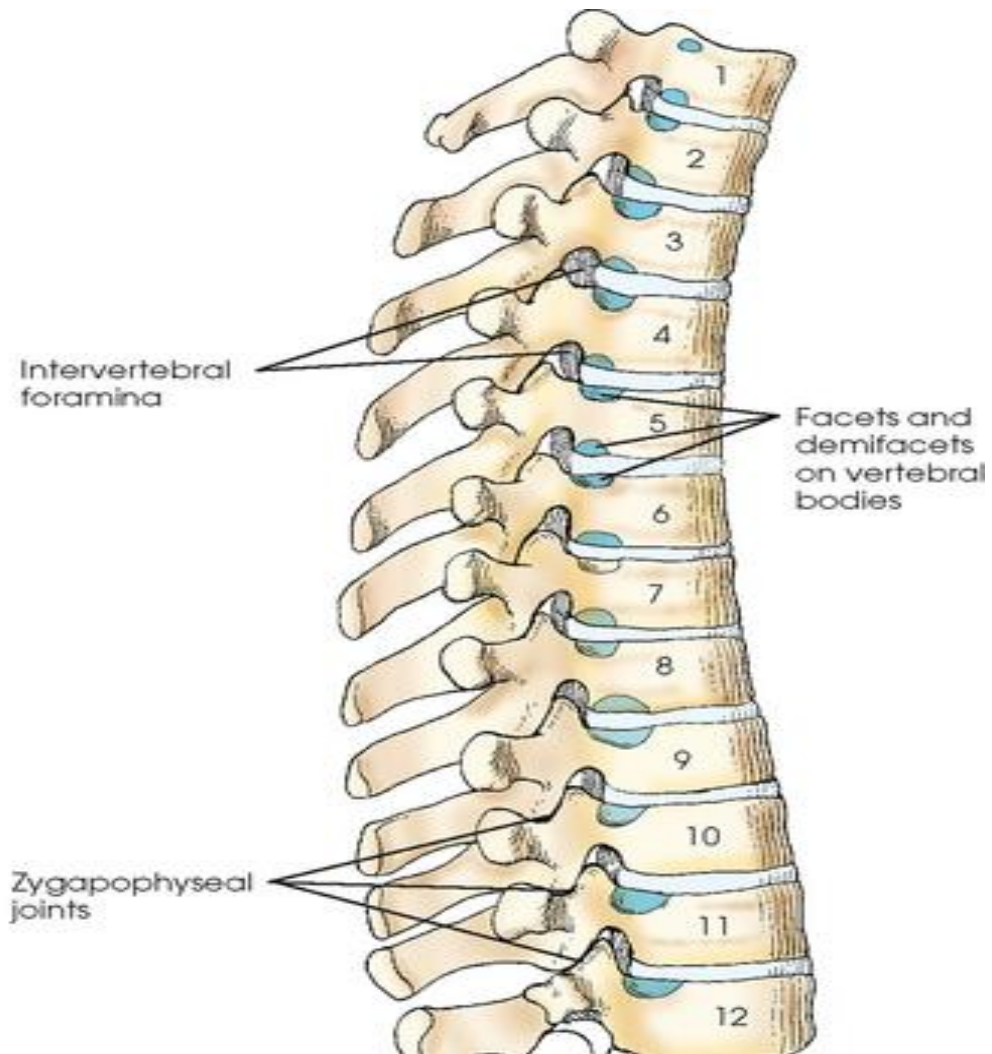

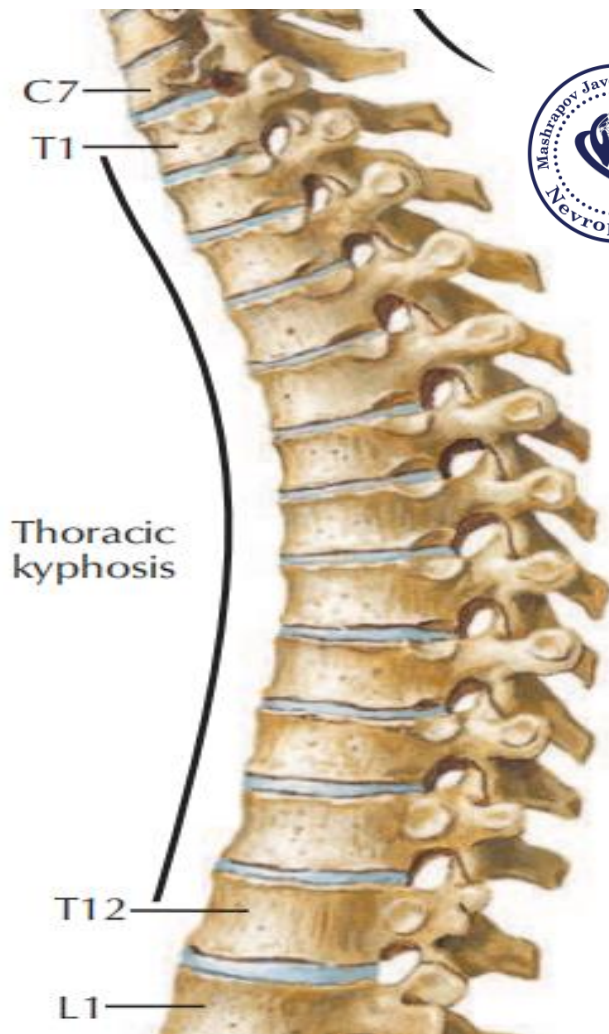

Vertebrae thoracicae



Vertebrae thoracicae.mp4



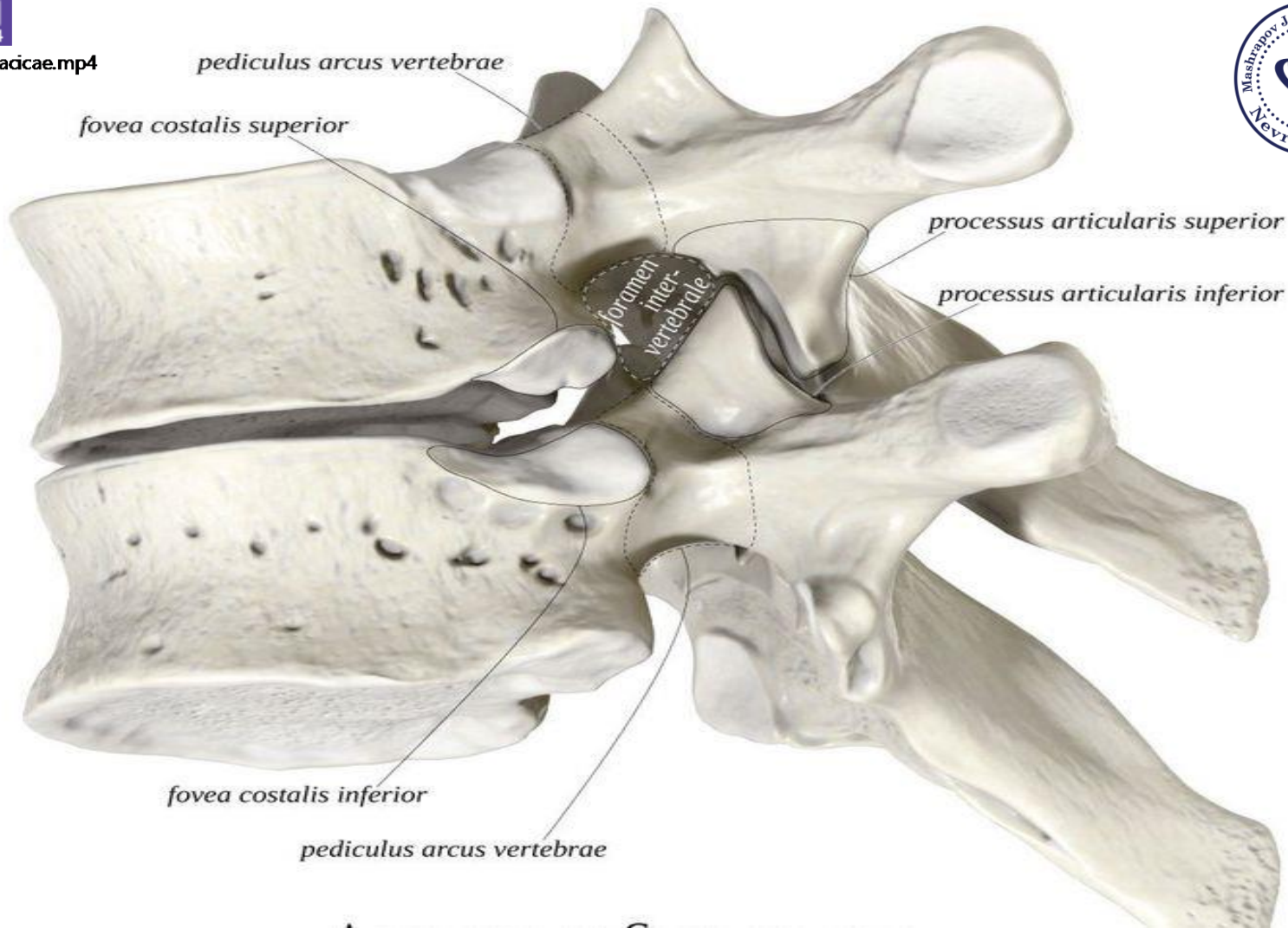

Vertebrae thoracicae



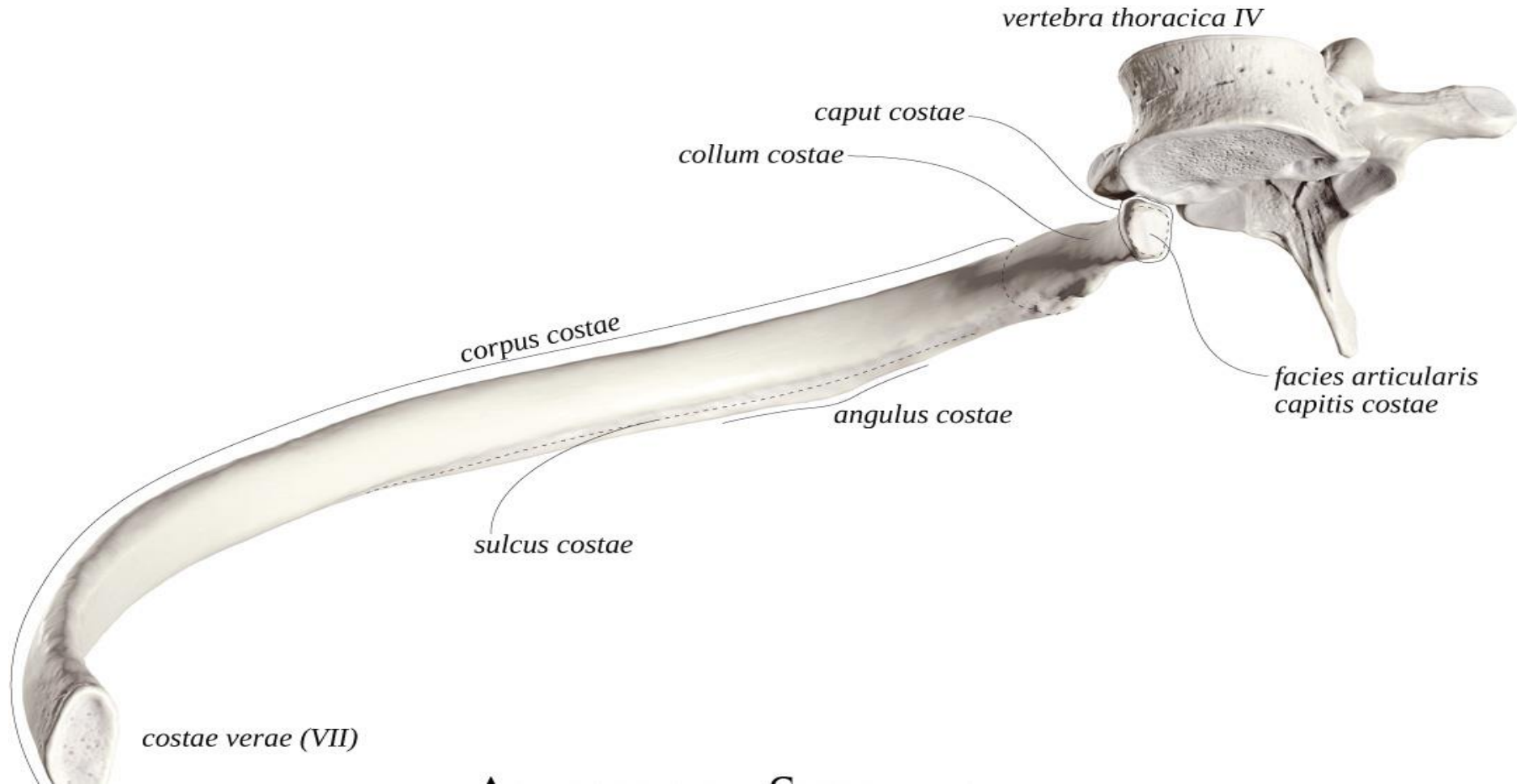

Vertebrae thoracicae

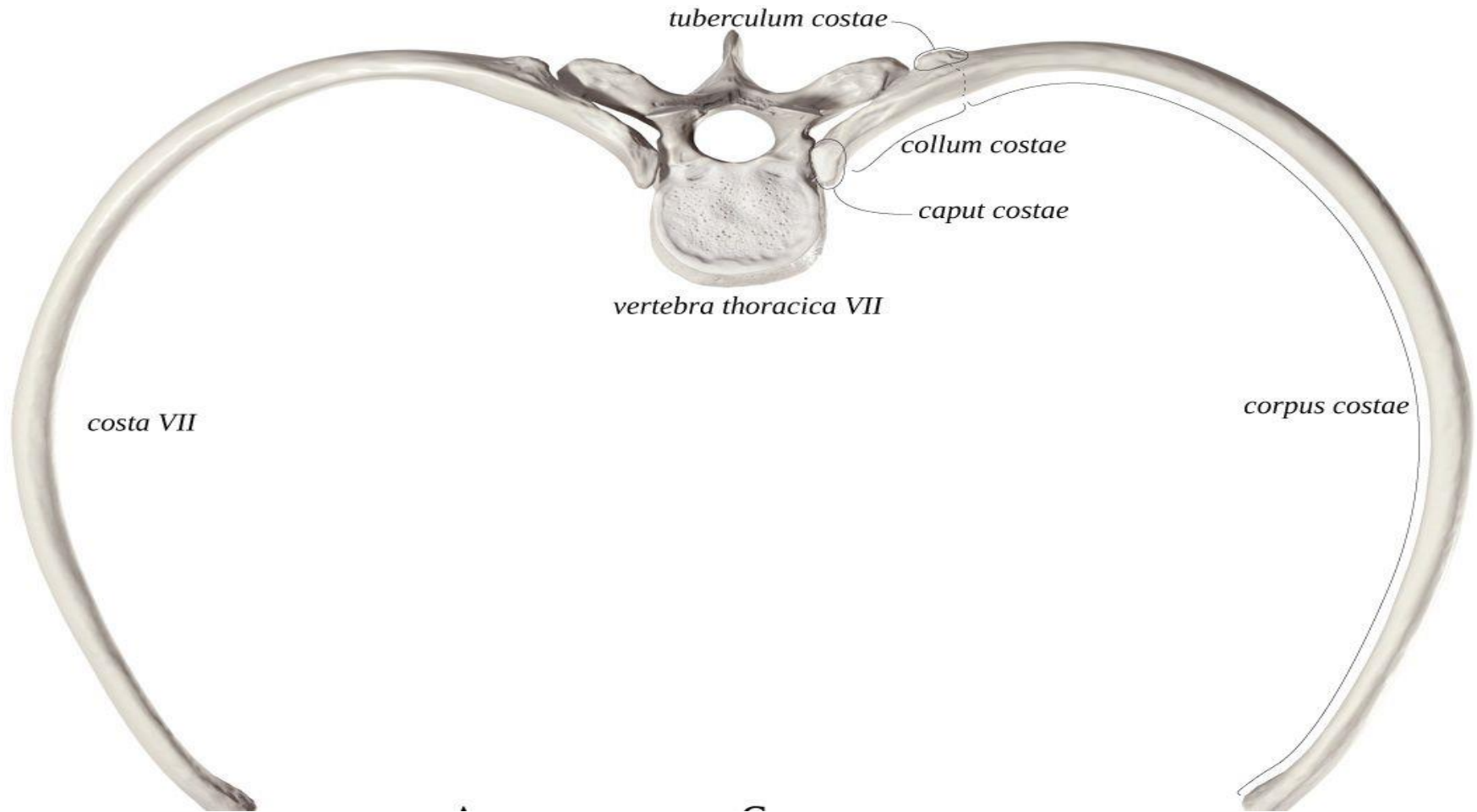

Vertebrae thoracicae

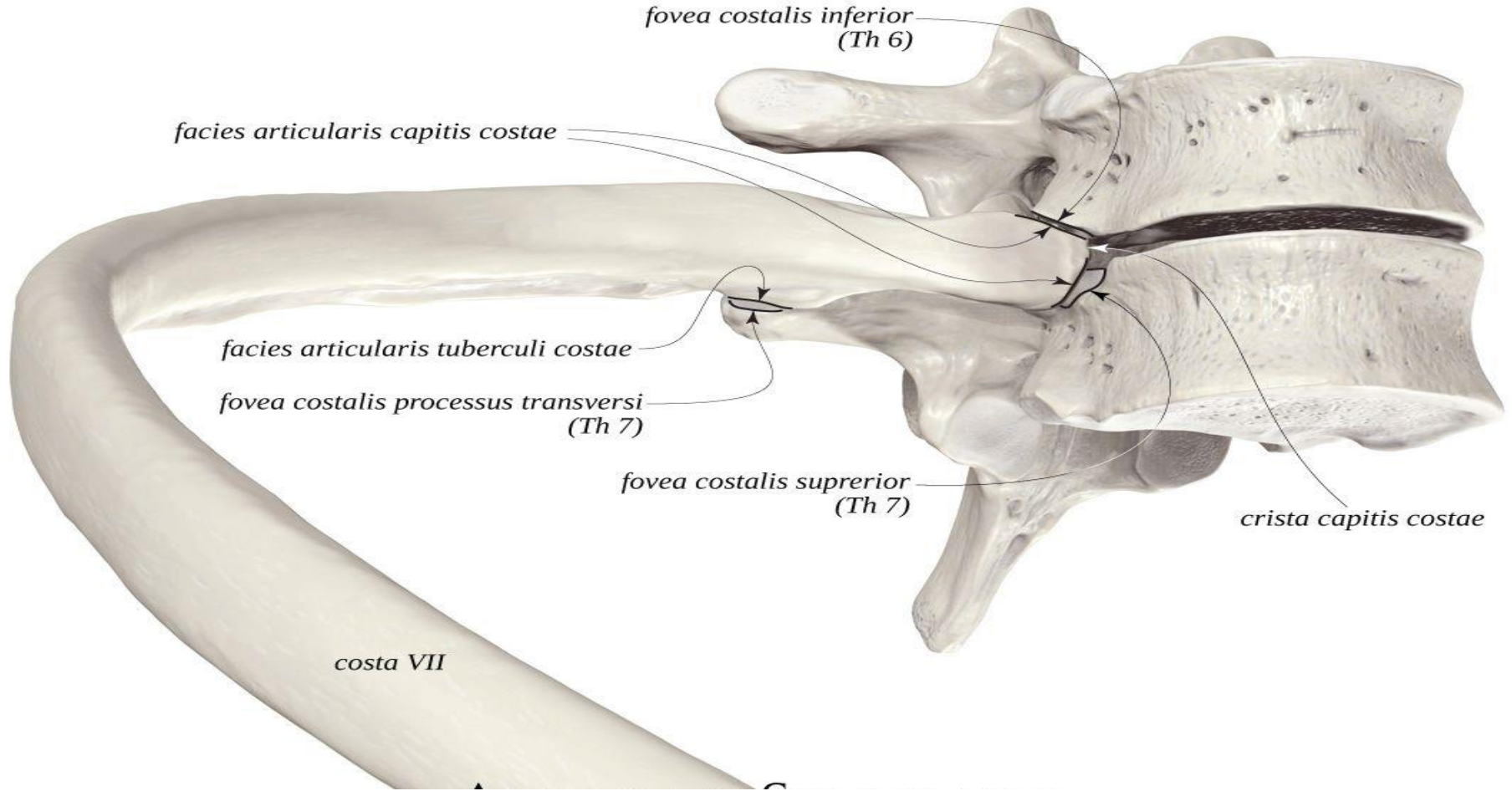

Vertebrae lumbales

1. Processus costarius
2. Processus accisorius
3. Processus mamillaris
4. Processus articularis superior
5. Processus articularis inferior
6. Facies articularis superior
7. Facies articularis inferior
8. Processus spinosus
9. Corpus vertebrae
10. Arcus vertebrae
11. Pediculus arcus vertebrae
12. Lamina arcus verteabrae
13. Foramen vertebrale



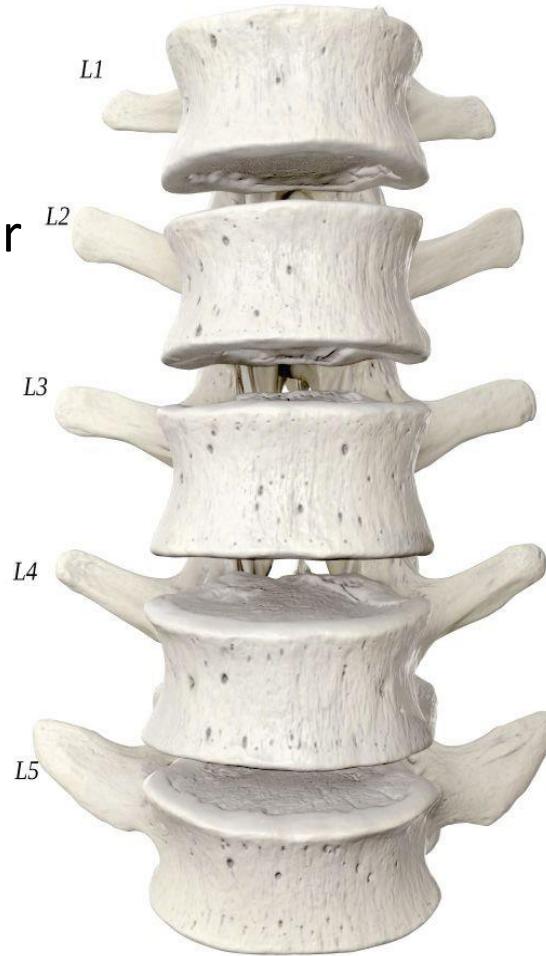

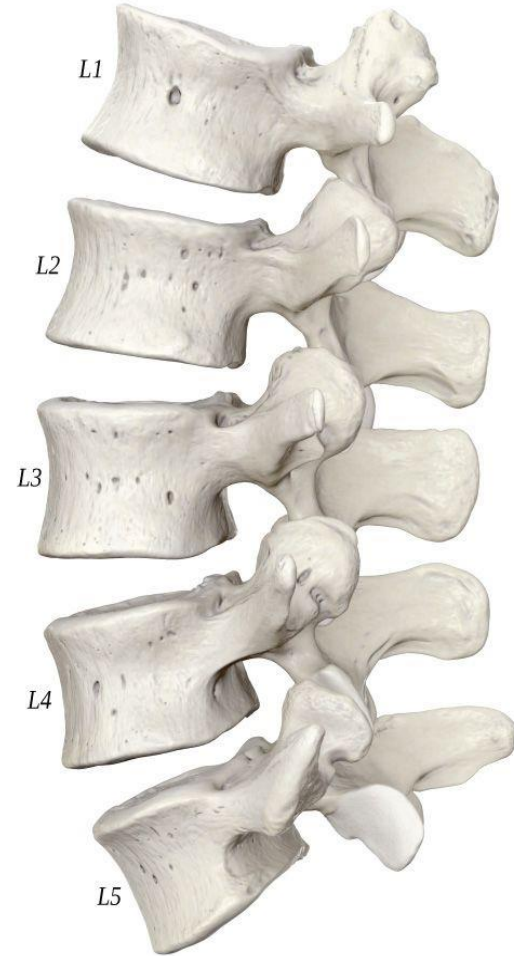

Vertebrae lumbales



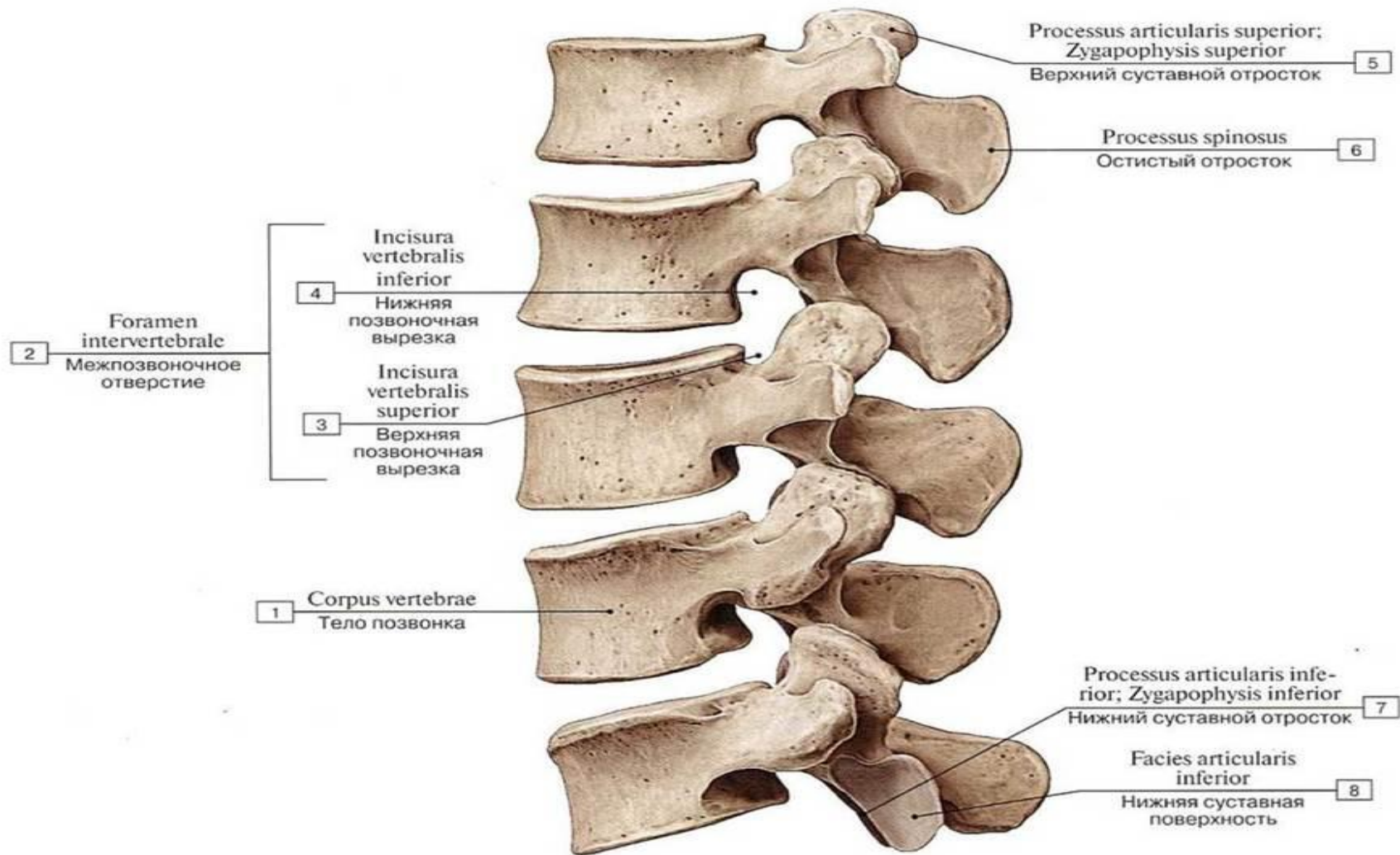

Vertebrae lumbales



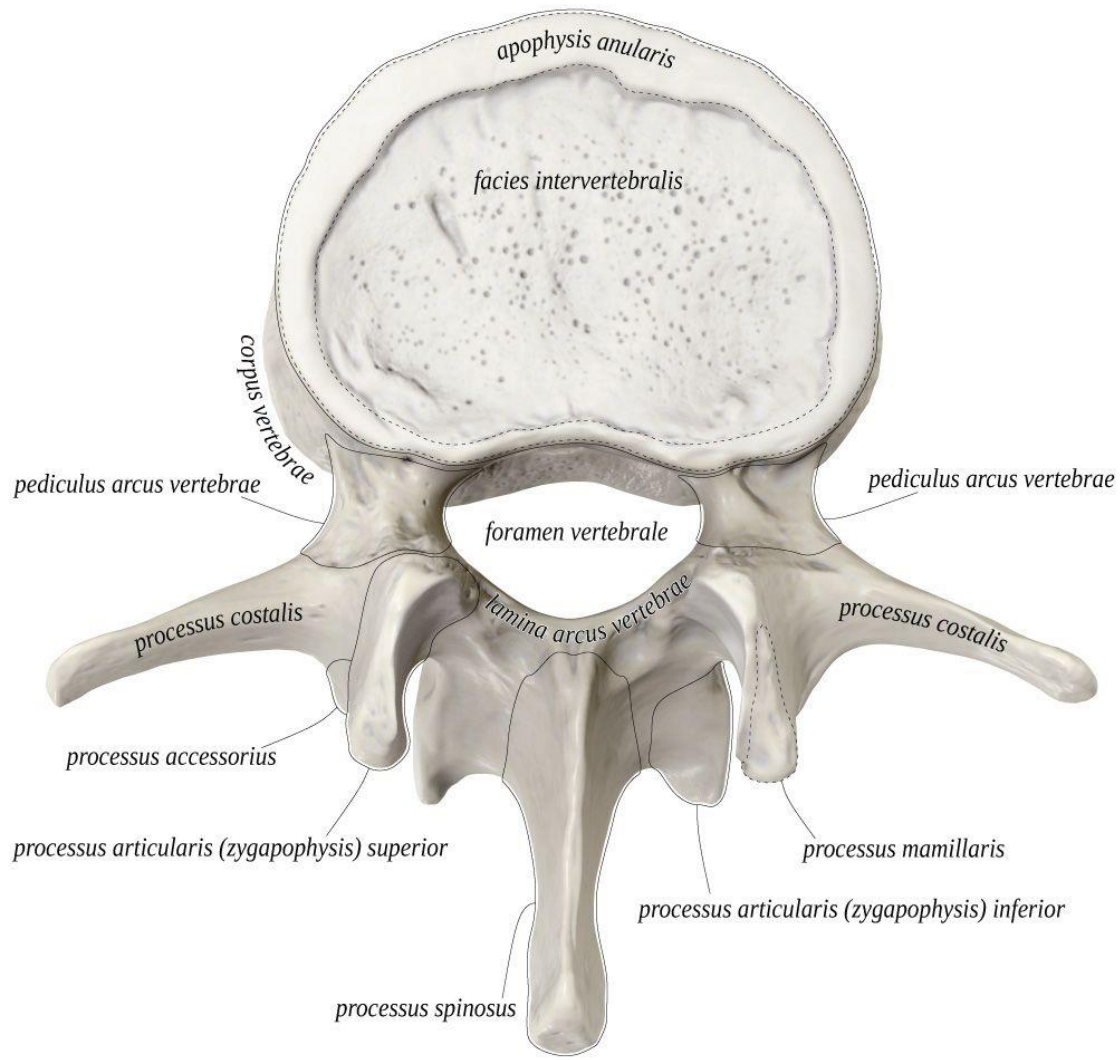

Vertebrae lumbales

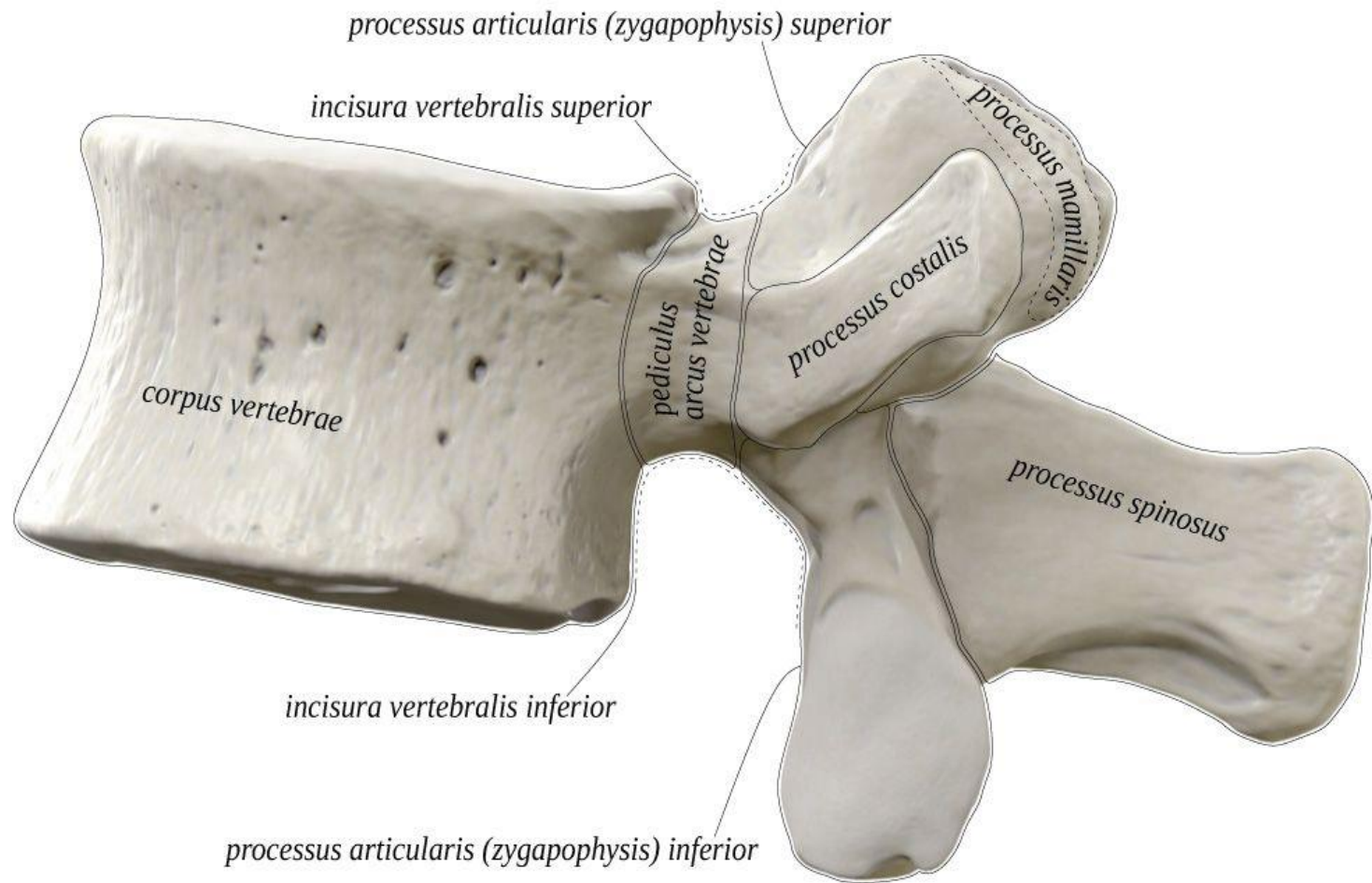

Vertebrae lumbales

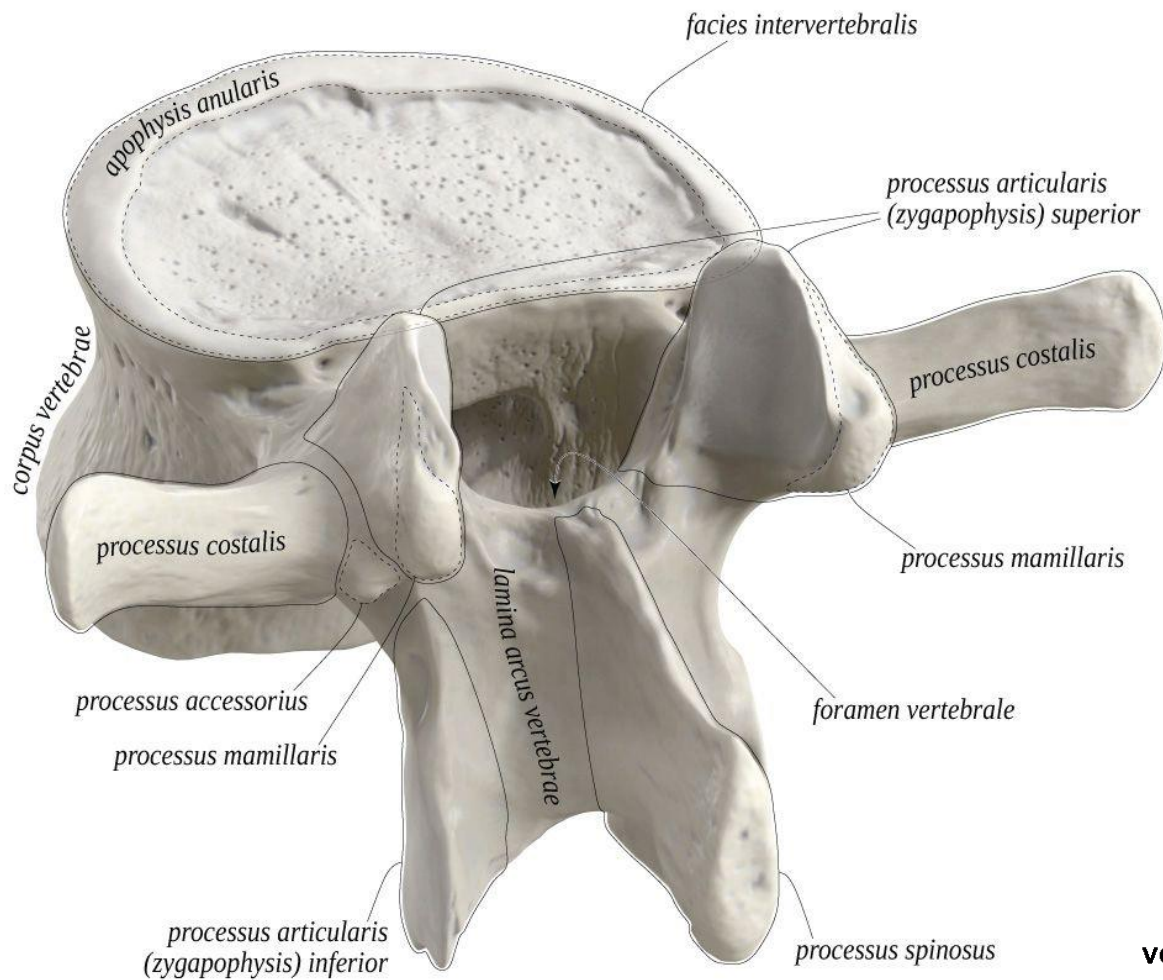

vertebra lumbalis.mp4

Vertebrae lumbales

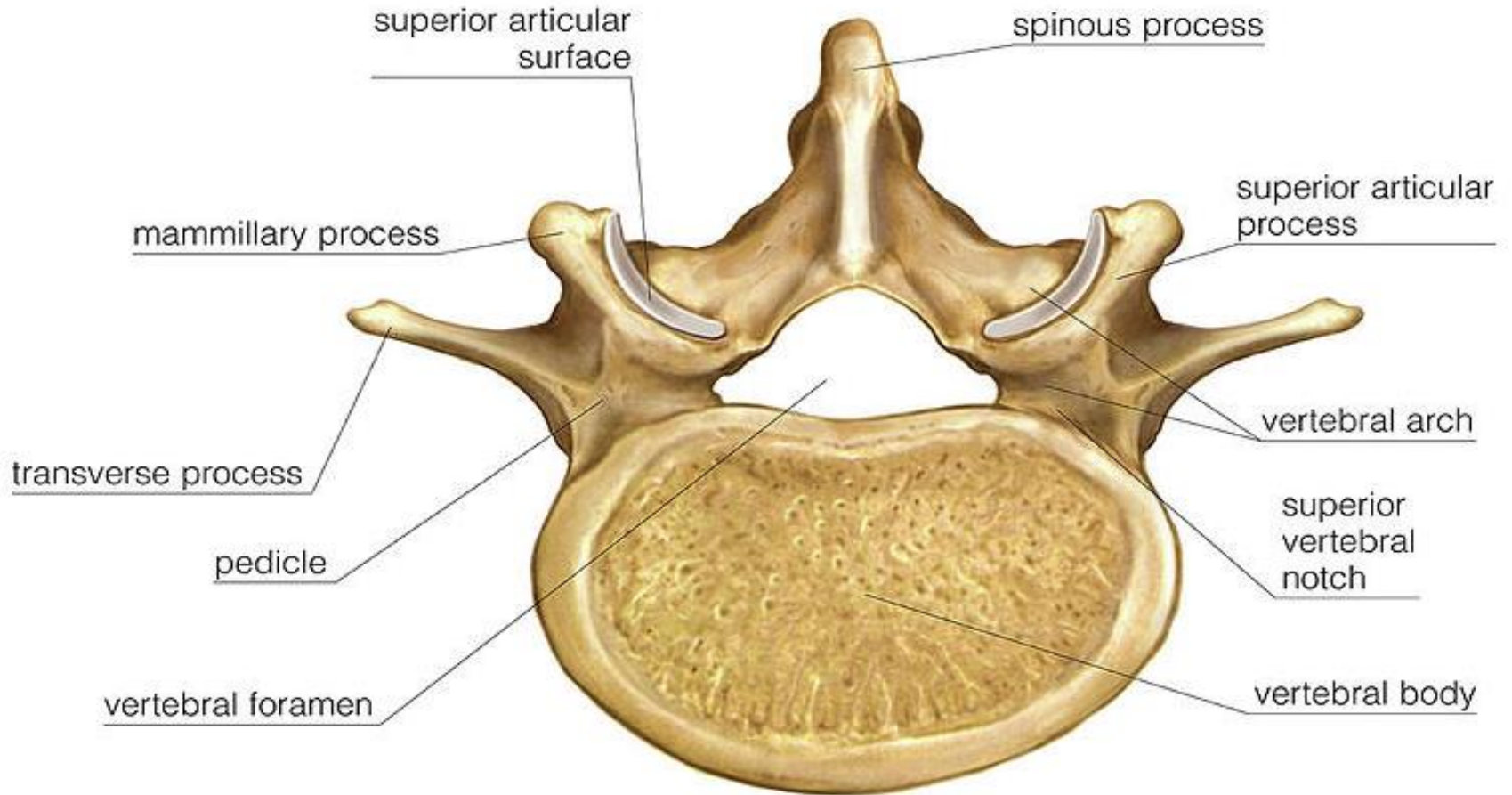

Vertebrae lumbales

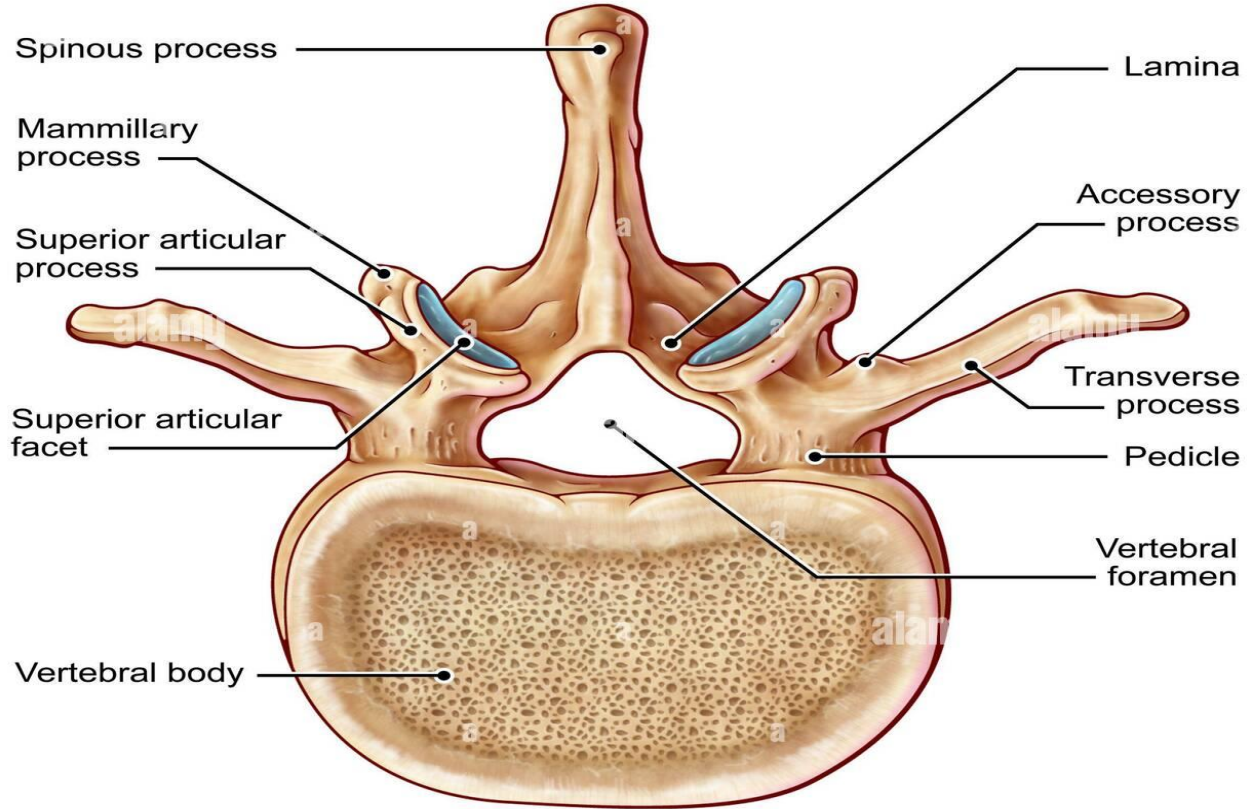

Os sacrum

1. Basis ossis sacri
2. Apex ossis sacri
3. Ala ossis sacri
4. Facies pelvina
5. Facies dorsalis
6. Linea transversae
7. Foramina sacralis pelvina
8. Crista sacralis mediana
9. Crista sacralis intermedia
10. Crista sacralis lateralis
11. Foramina sacralis dorsalis
12. Processus articularis superior
13. Cornu sacrale
14. Facies auricularis
15. Tuberositas sacralis
16. Canalis sacralis
17. Hiatus sacralis



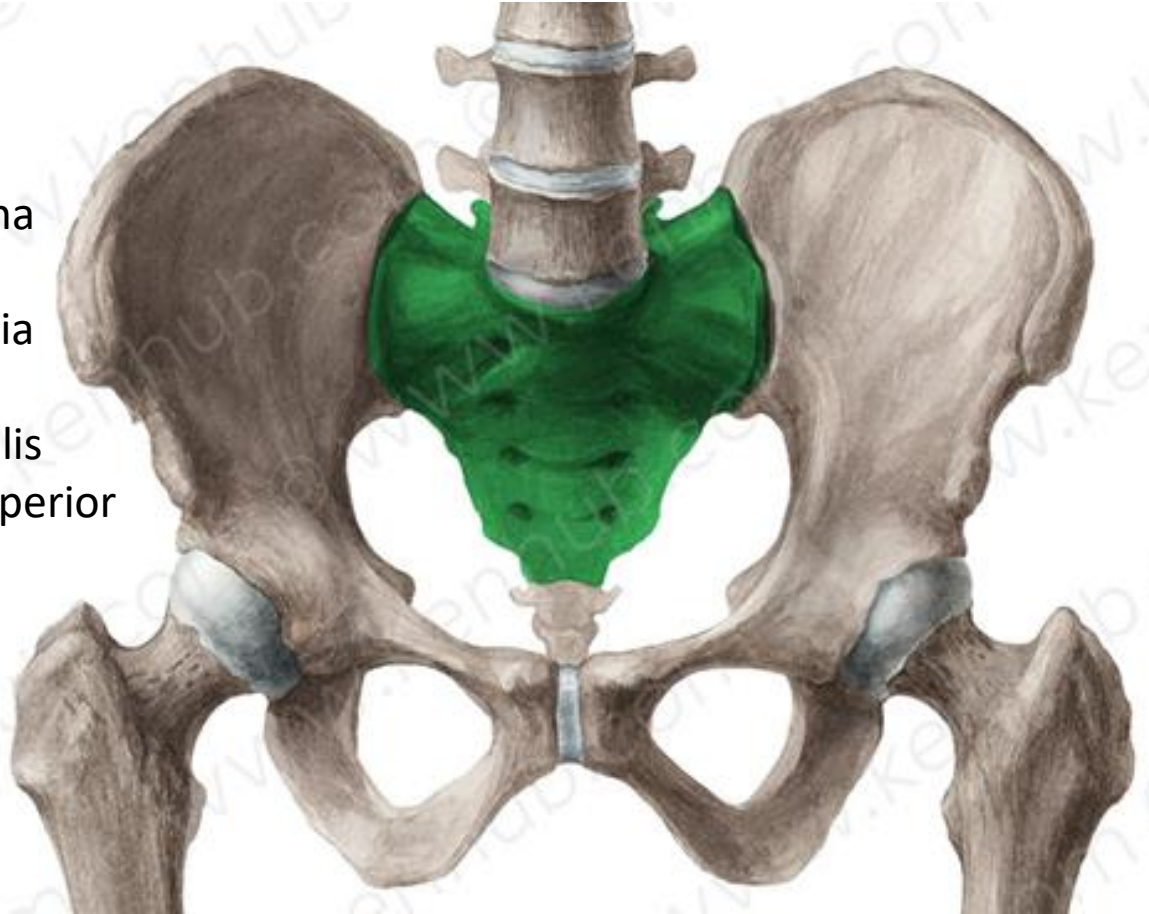

Os sacrum



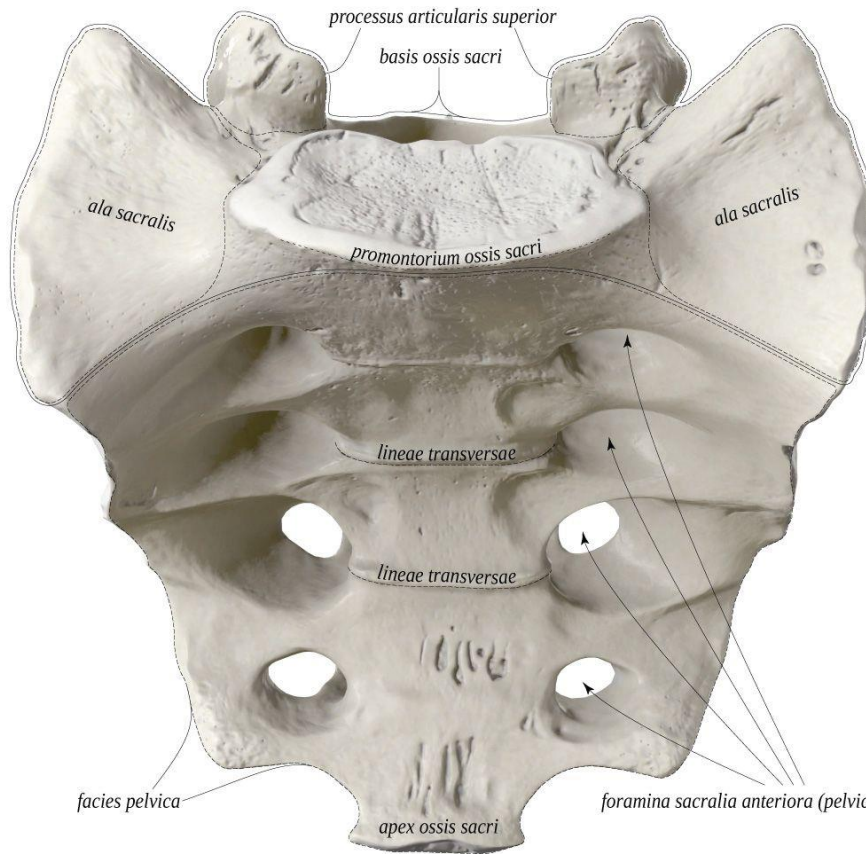

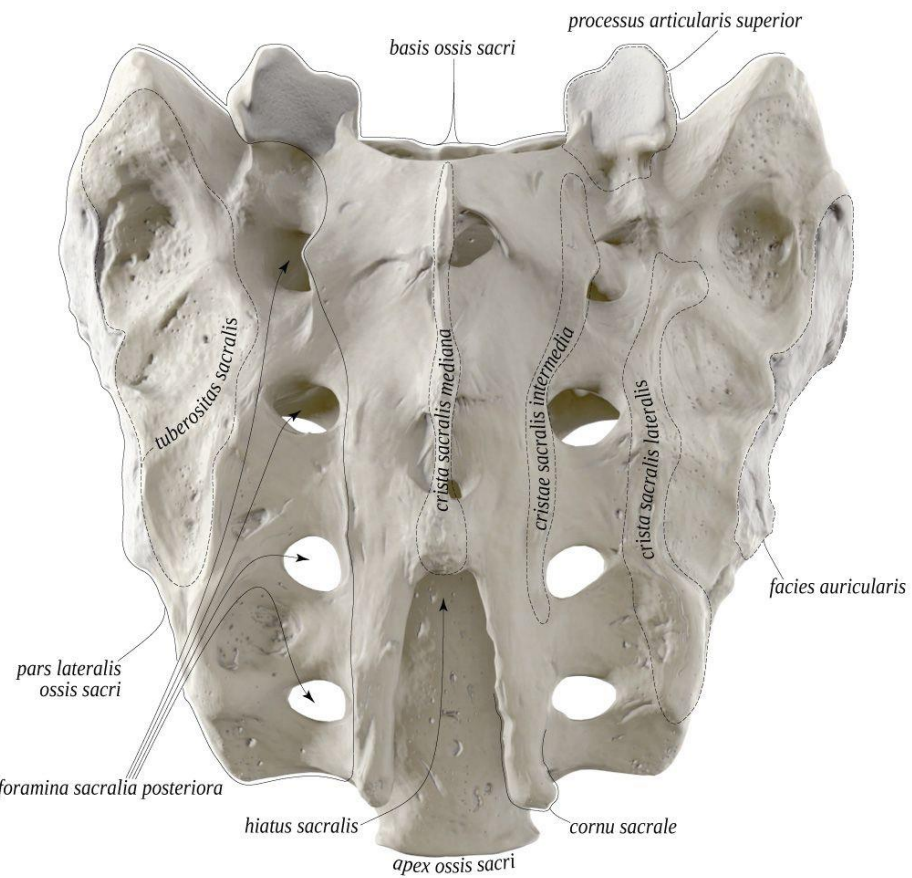

Os sacrum



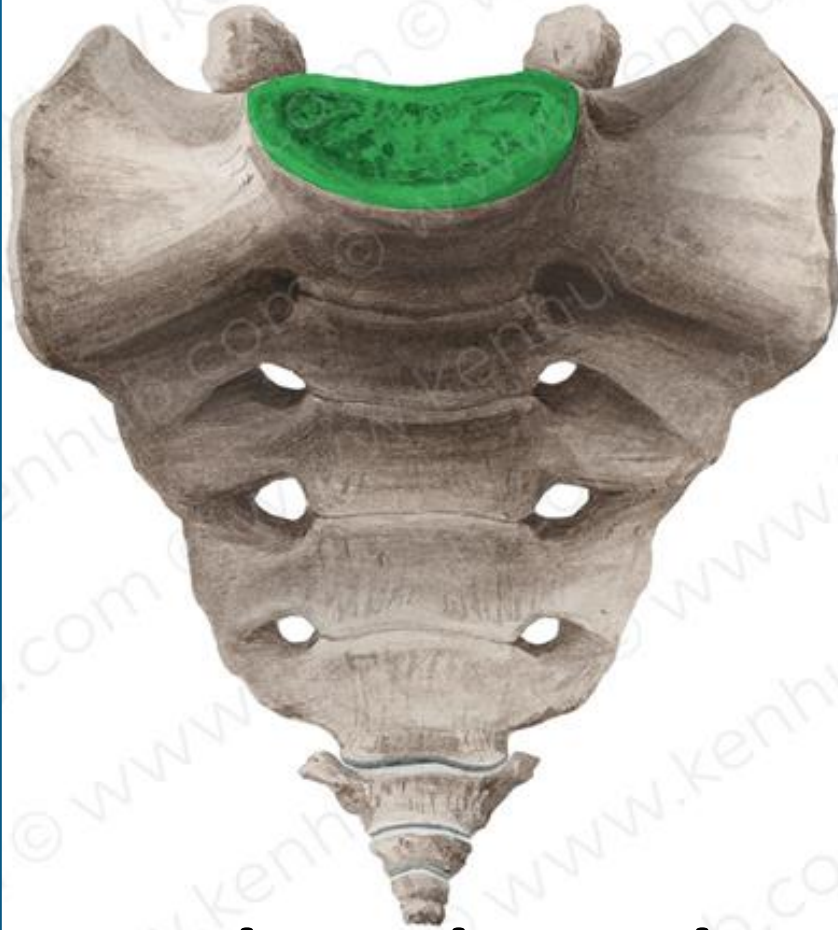

Basis ossis sacri



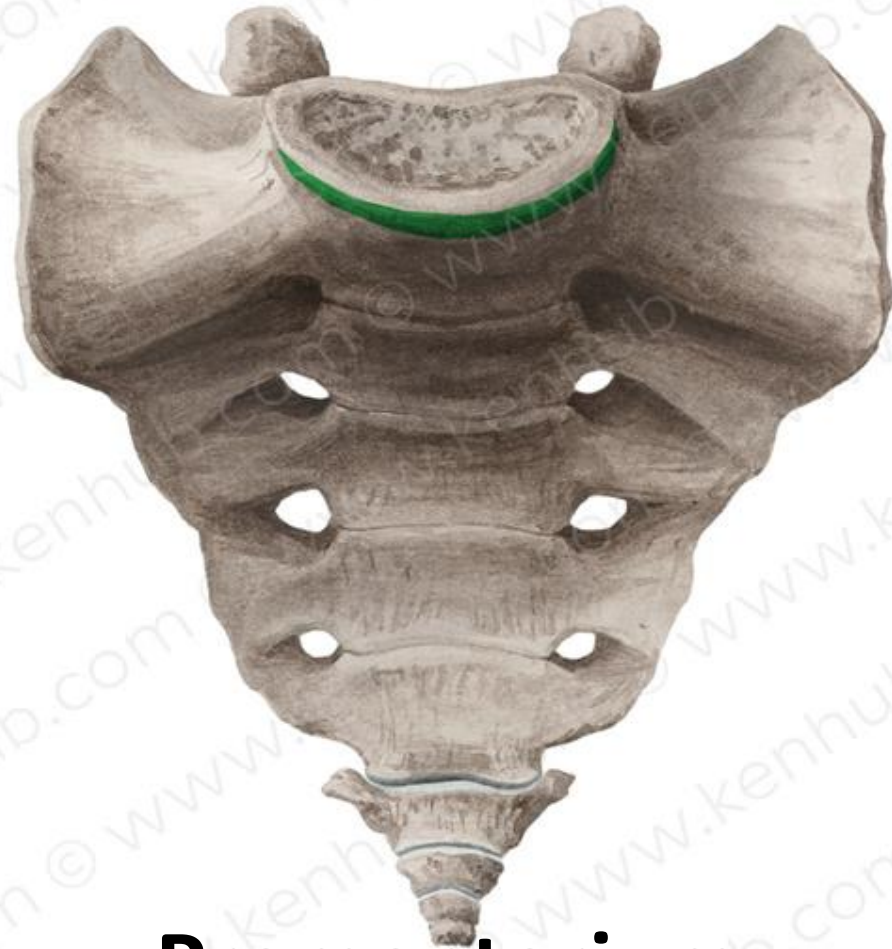

Promontorium

Pars lateralis



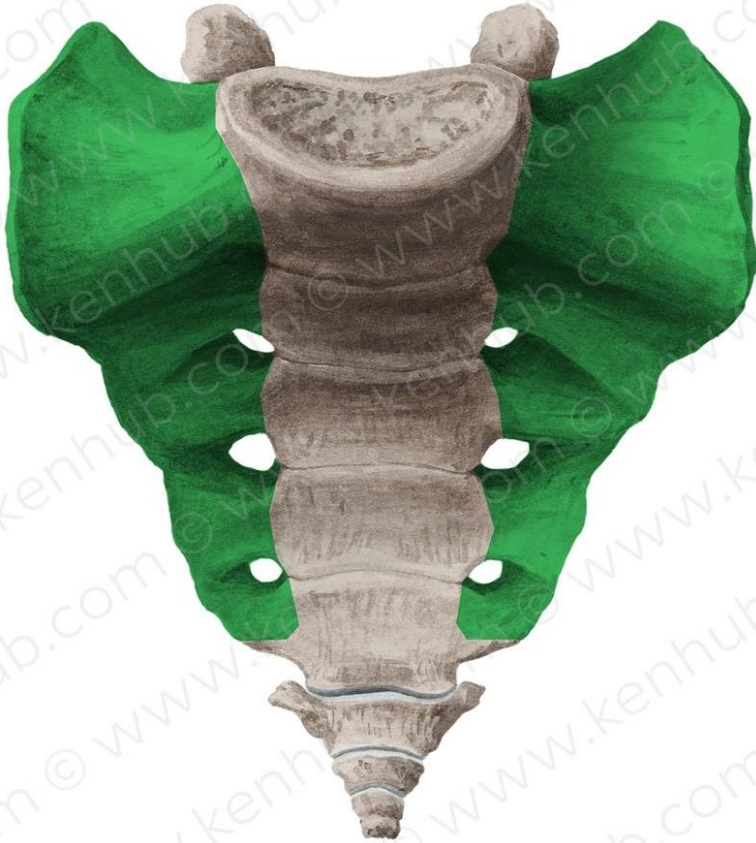

Apex ossis sacri



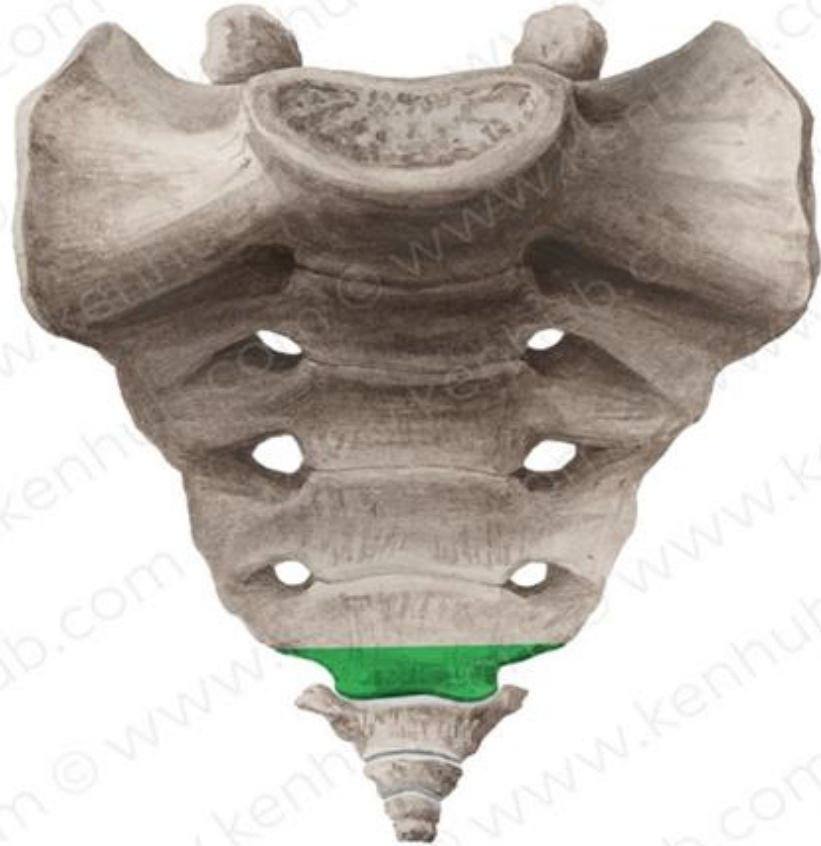

Hiatus sacralis



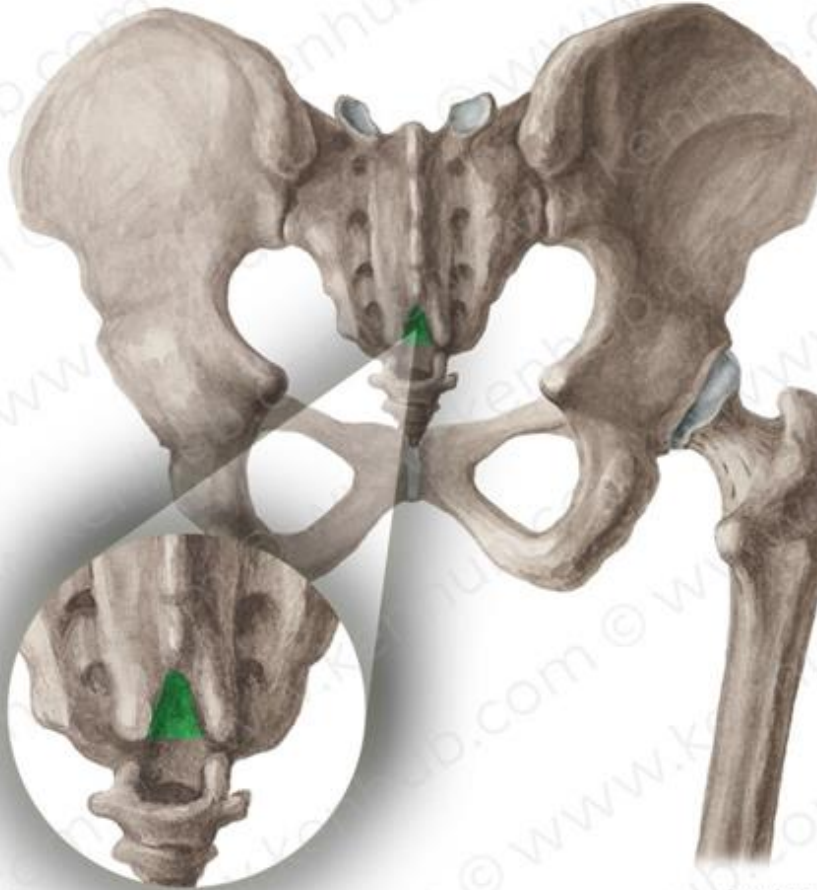

Processus articularis superior



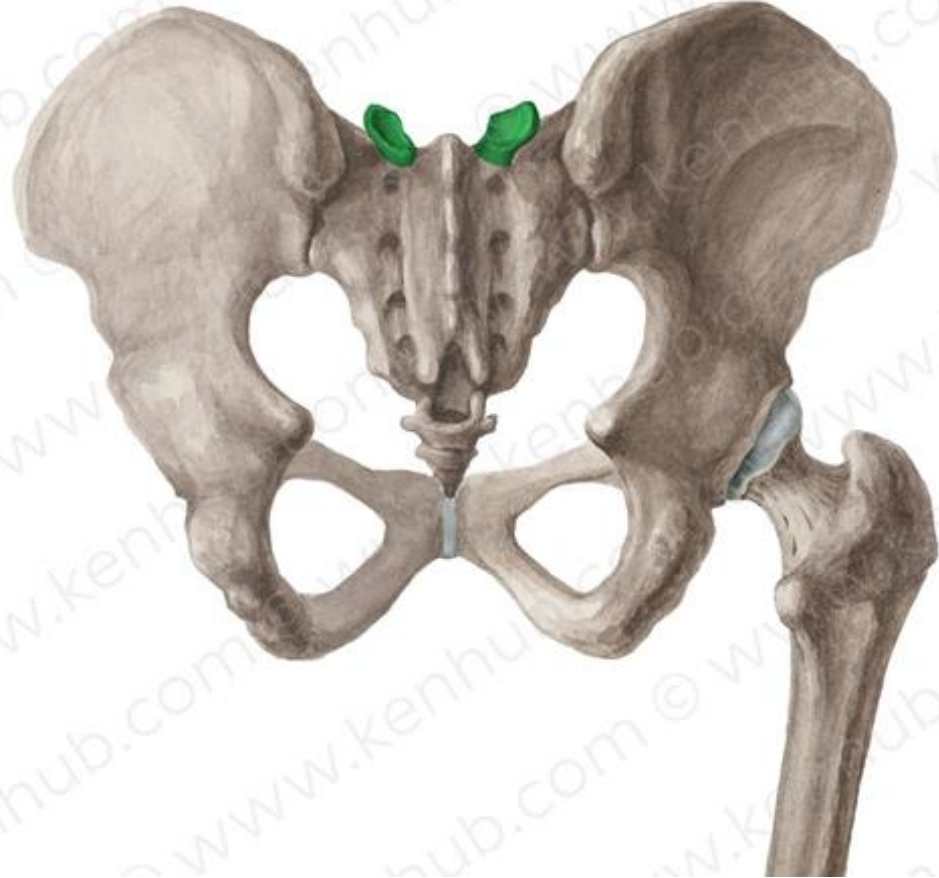

Cornua sacraia



os sacrum.mp4



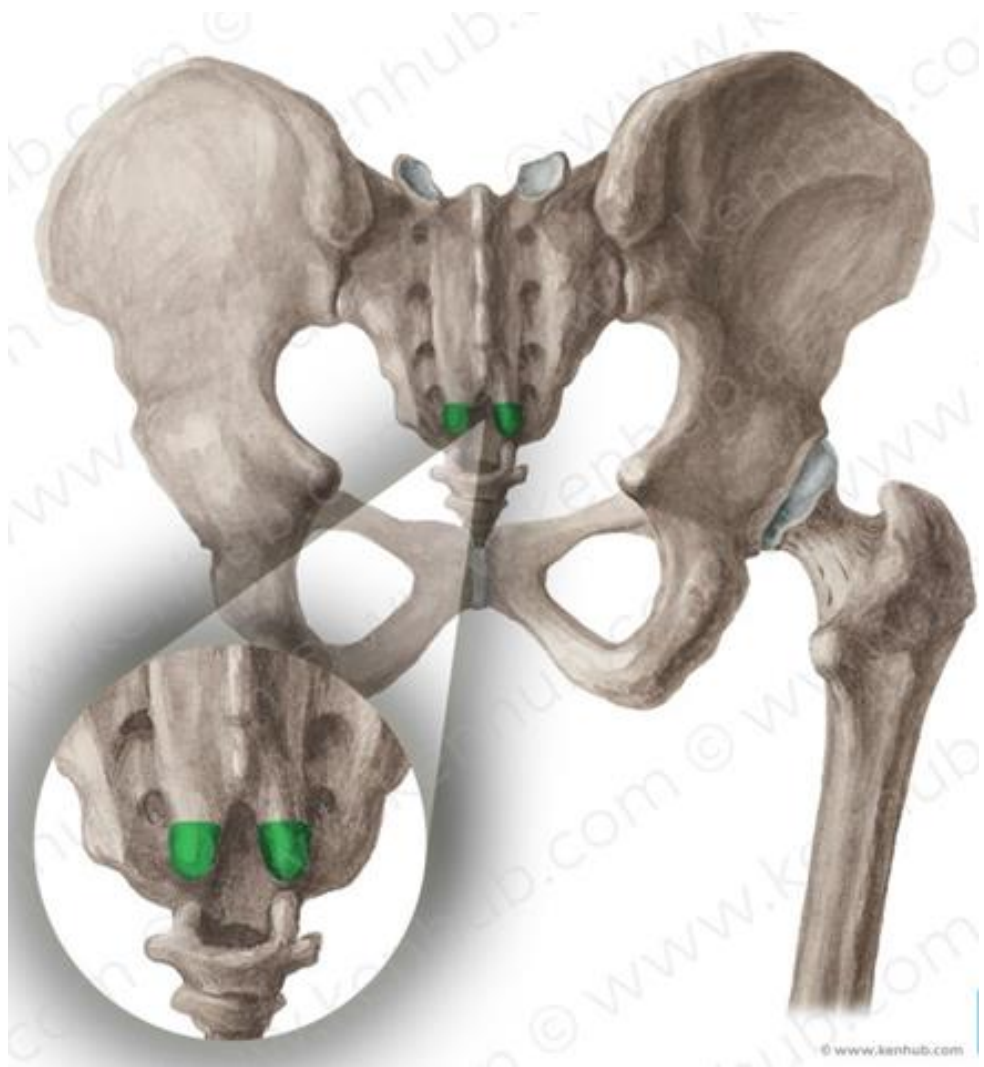

Facies dorsalis



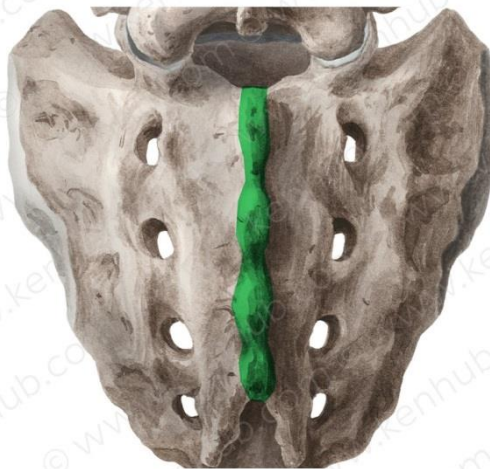

Crista sacralis
mediana

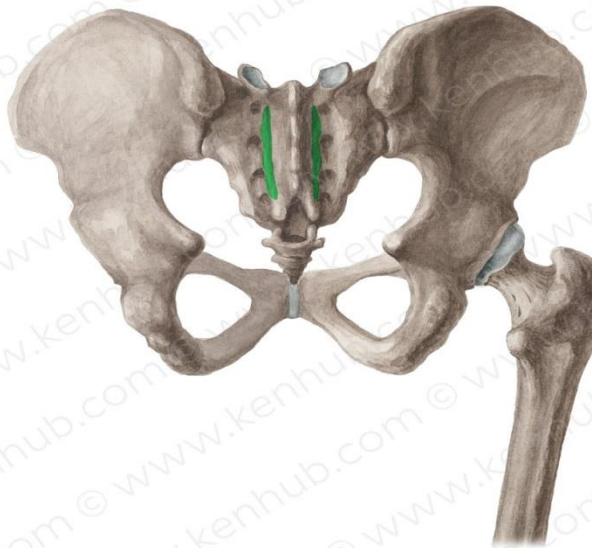

Crista sacralis
intermedia

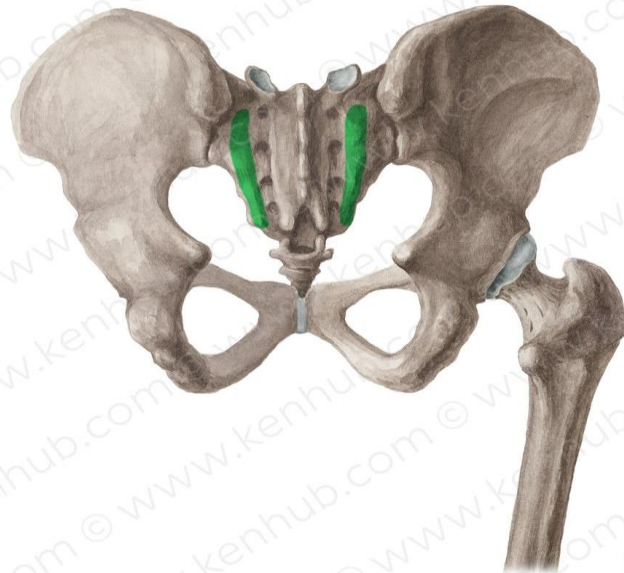

Crista sacralis
lateralis

Os sacrum



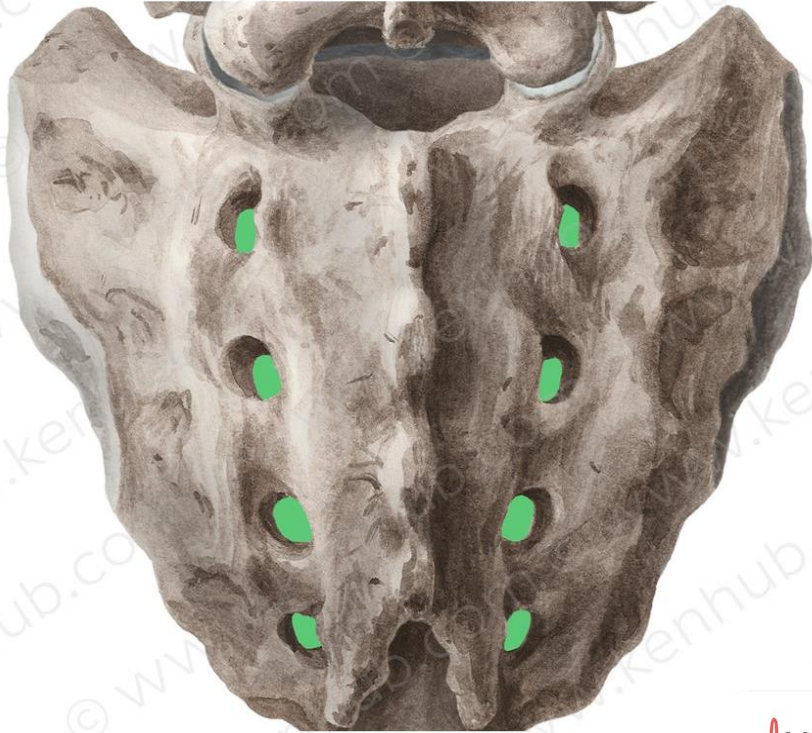

Foramina sacralia posteriora



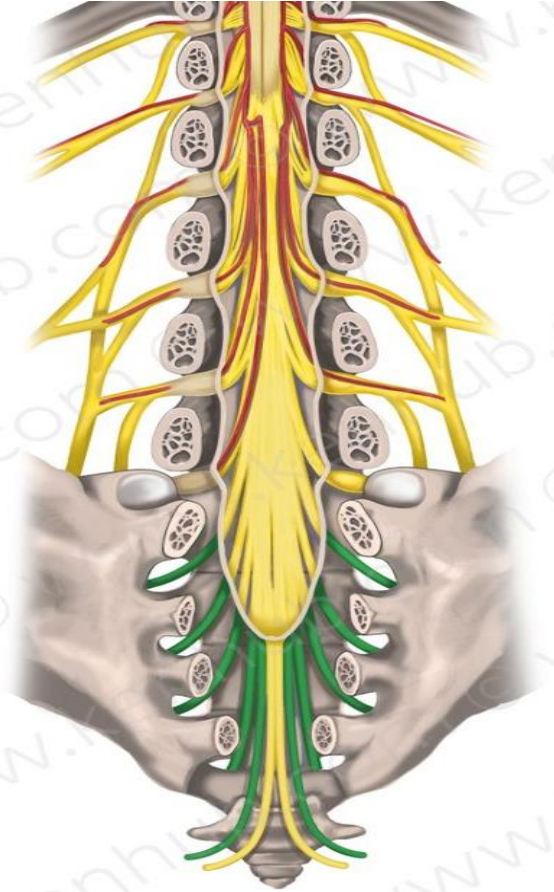

1. Processus transversi
2. Cornua coccyges
3. Corpus coccyges
4. Cornua coccygea



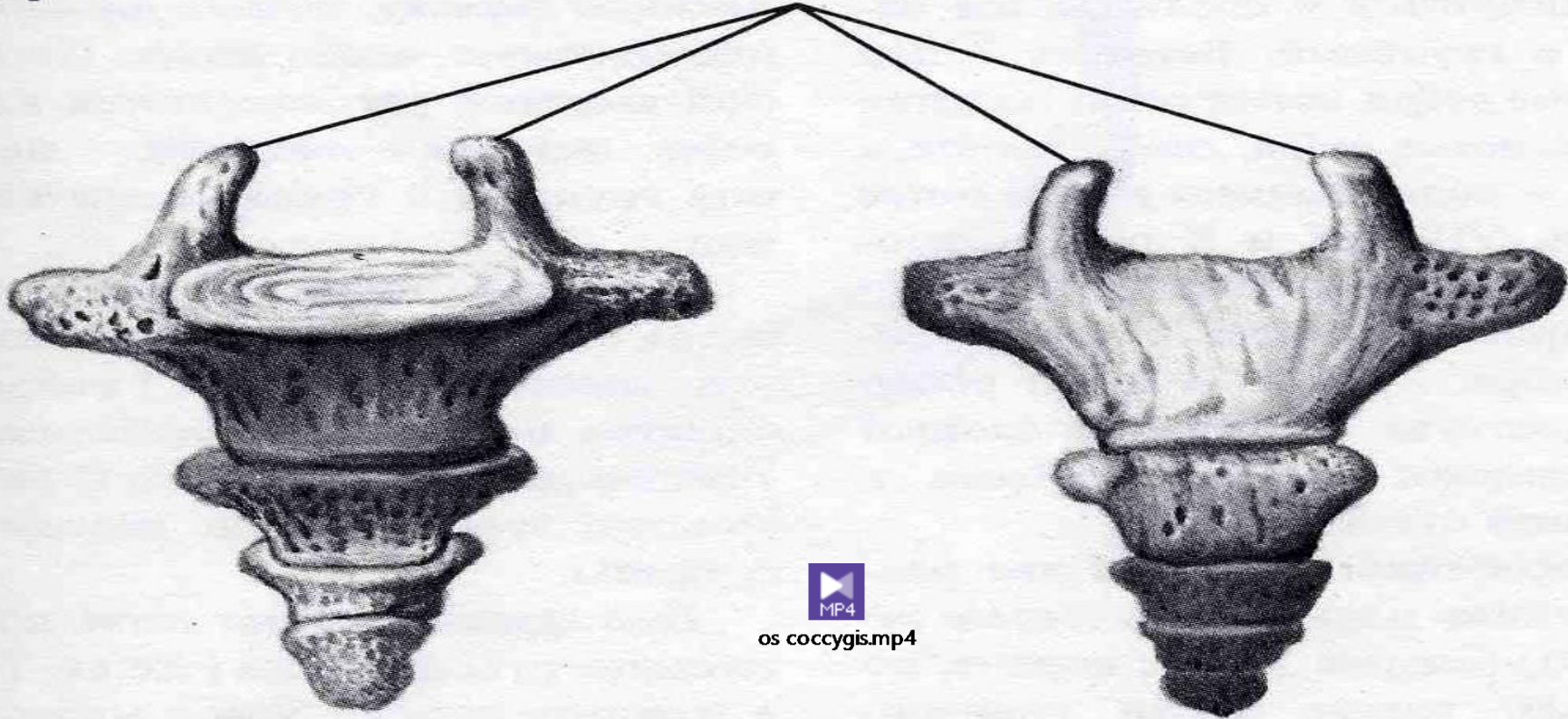

os coccygis.mp4

Os coccygis

