

KALLISTO POLYA NONE

A

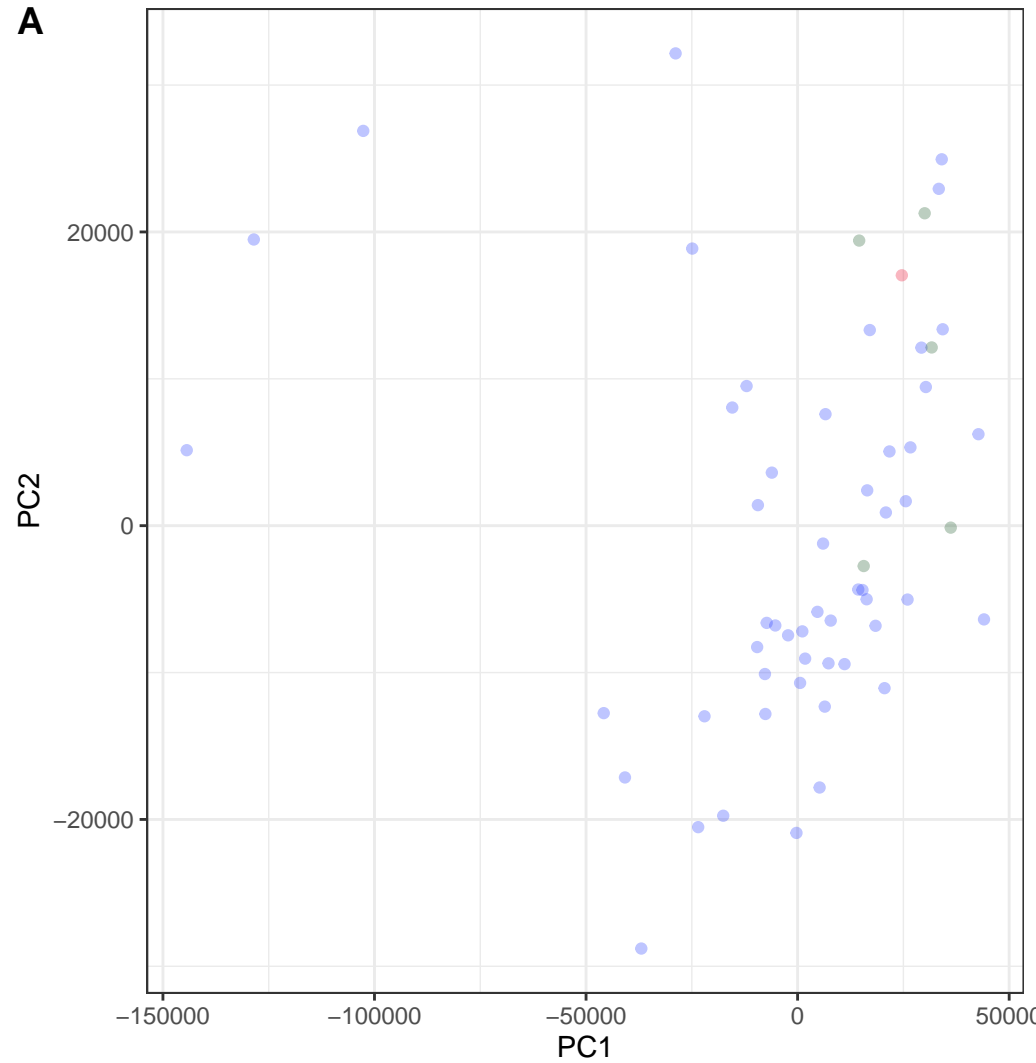

B

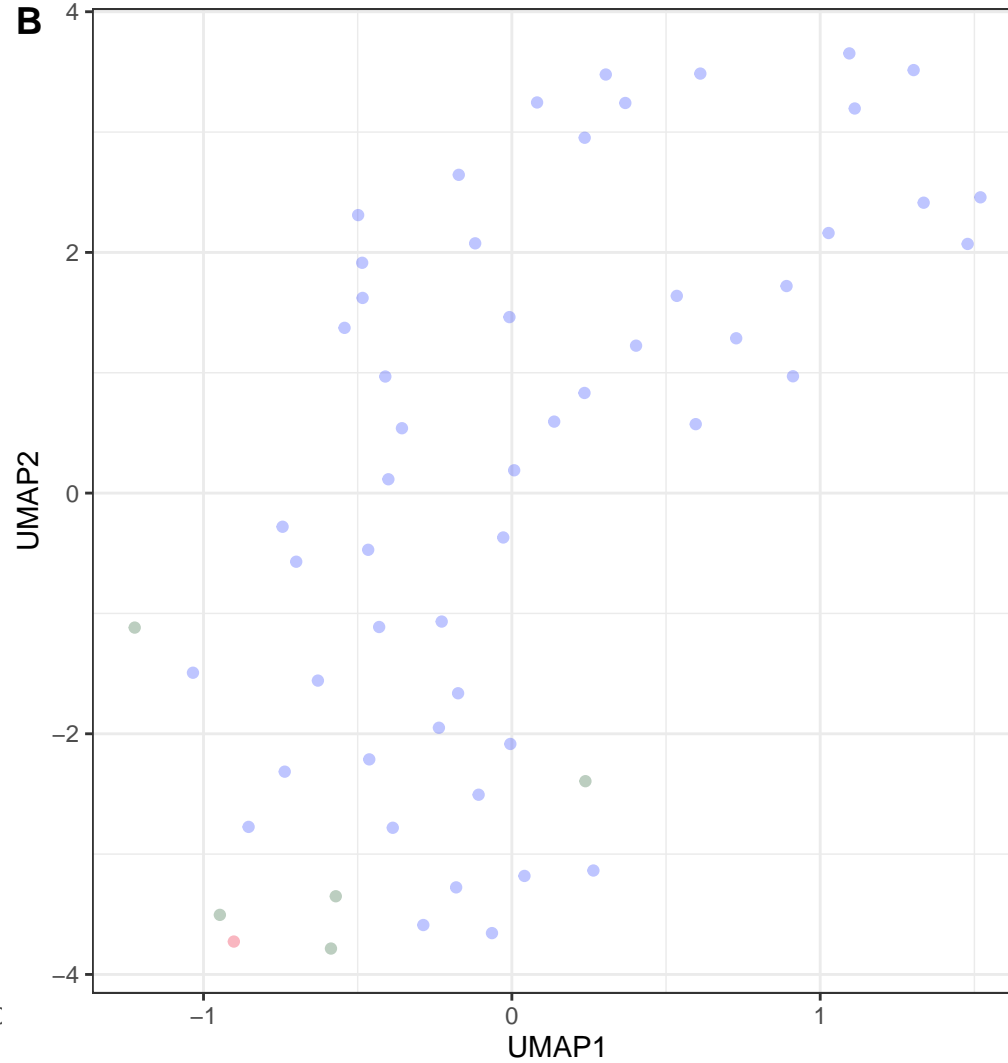

C

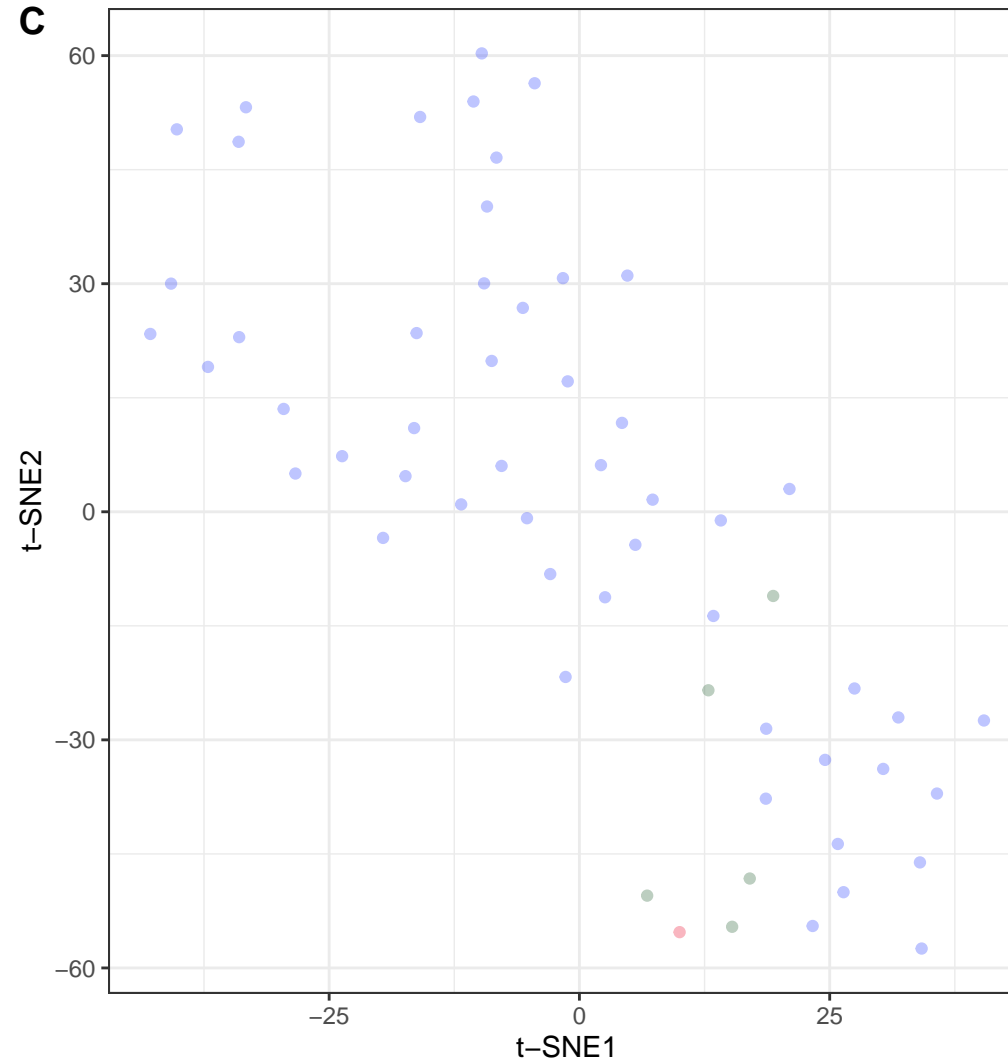

broad_histology

- Diffuse astrocytic and oligodendroglial tumor
- Embryonal tumor
- NOS Embryonal tumor