Región femoral



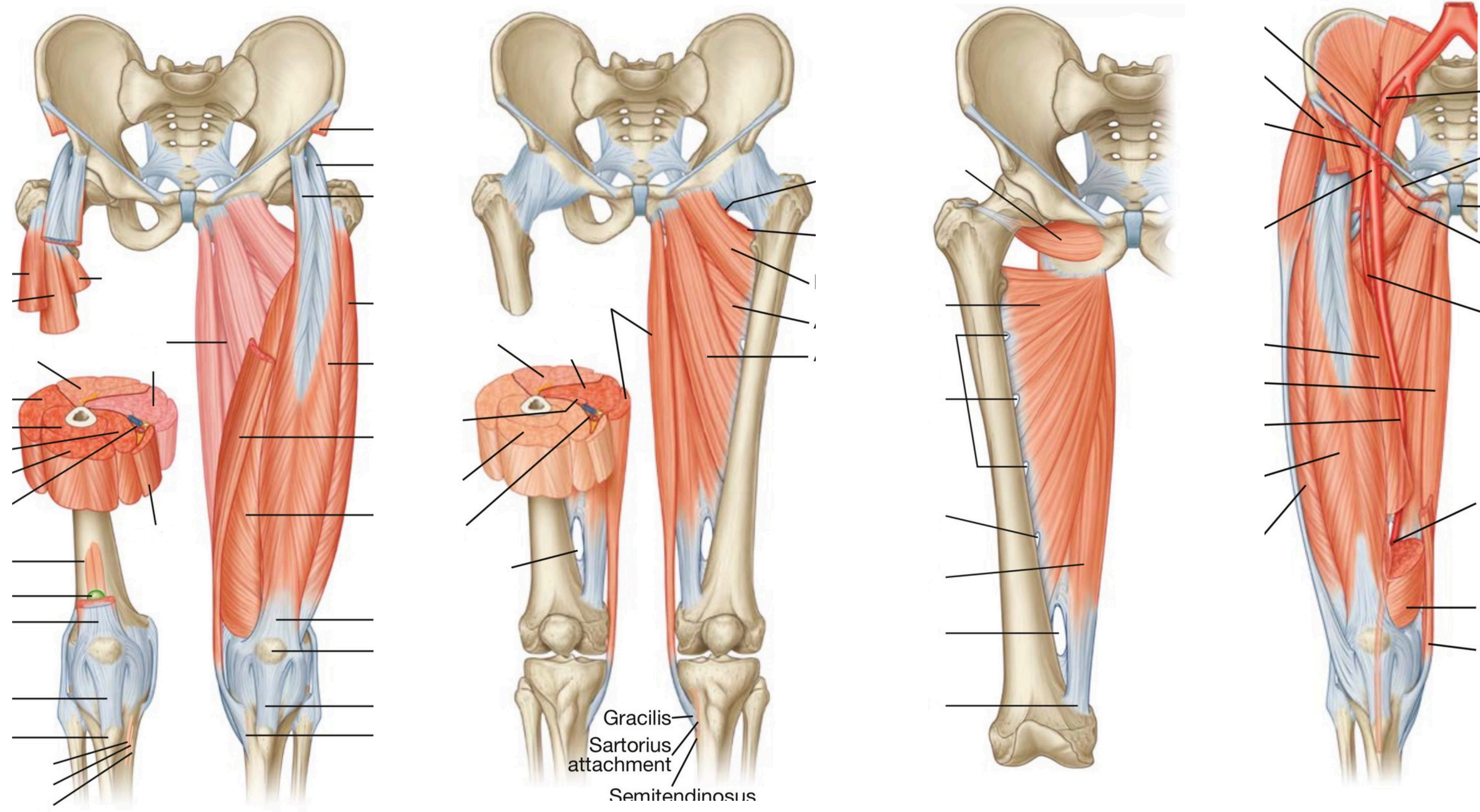

Región femoral

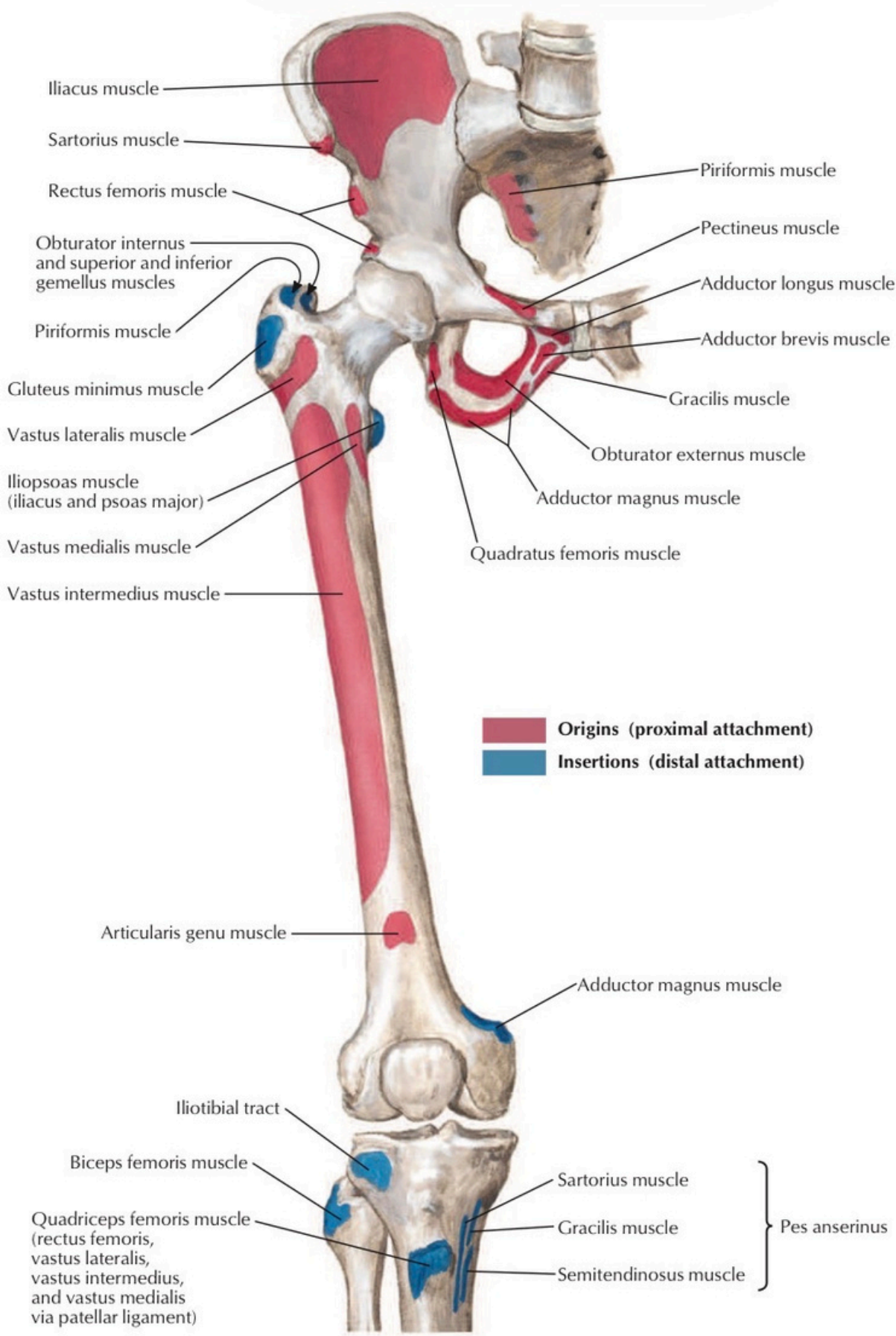

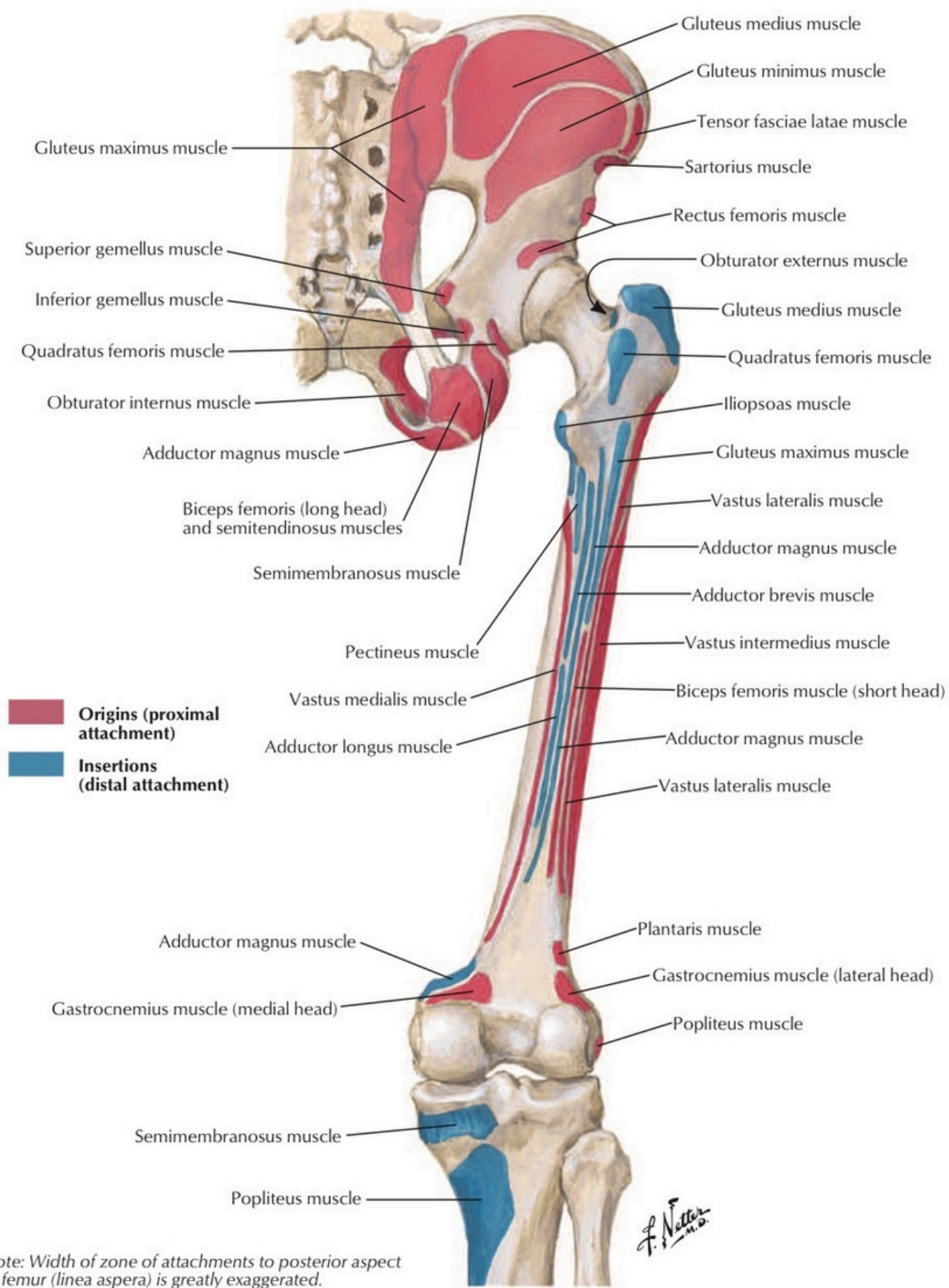

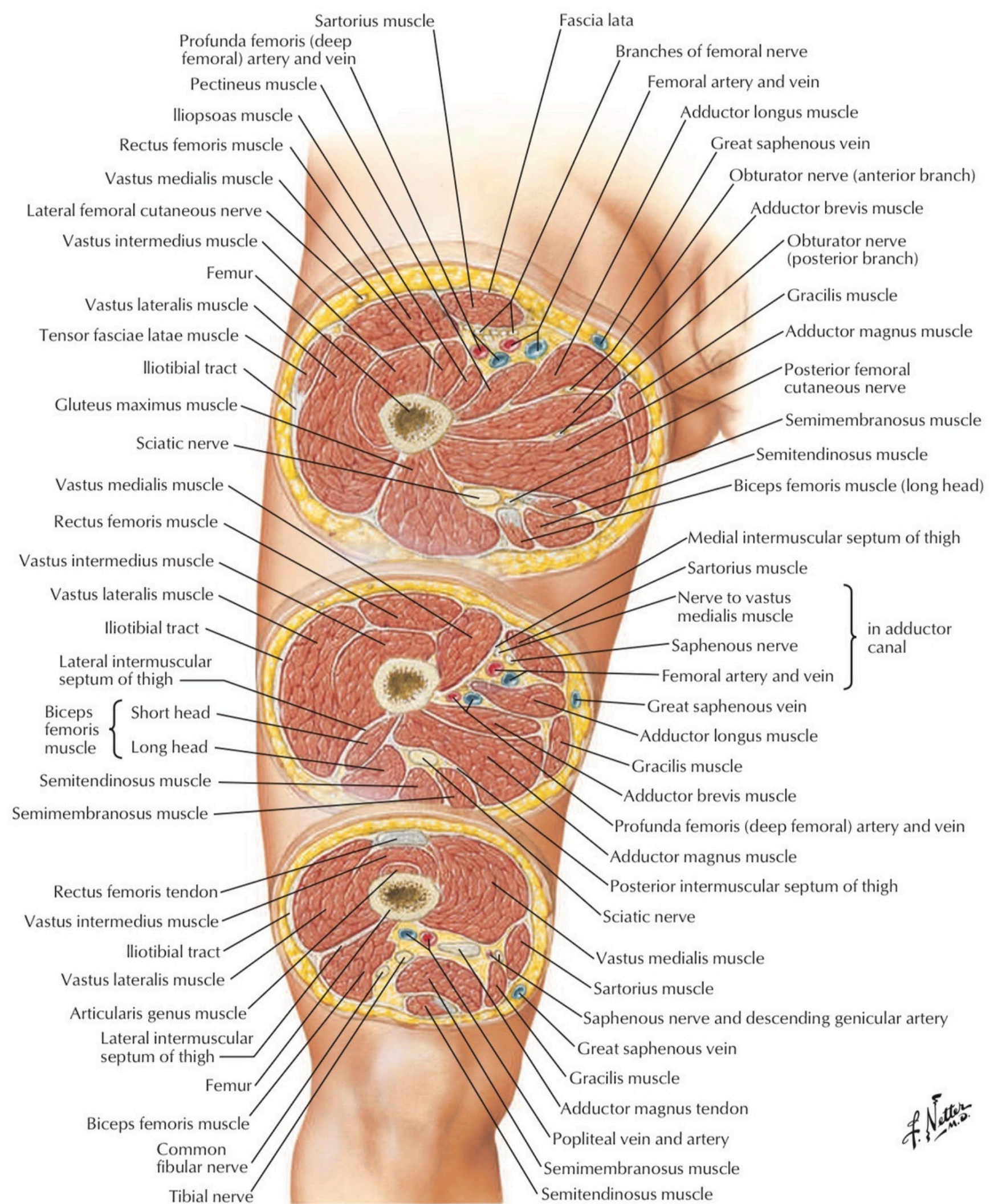

Muslo

F. Netter M.D.

Región crural



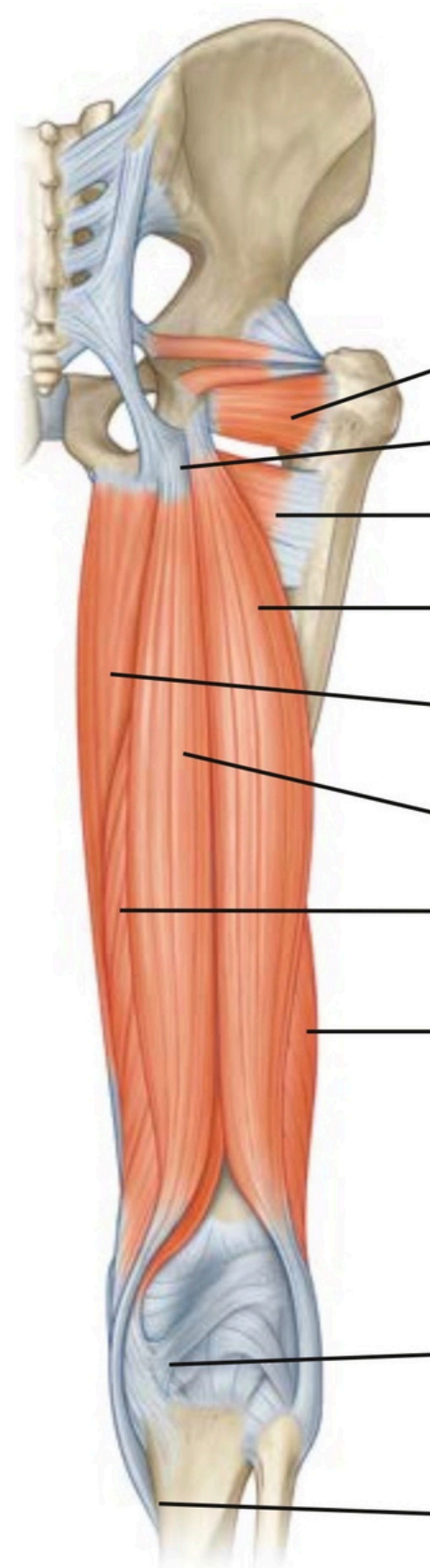

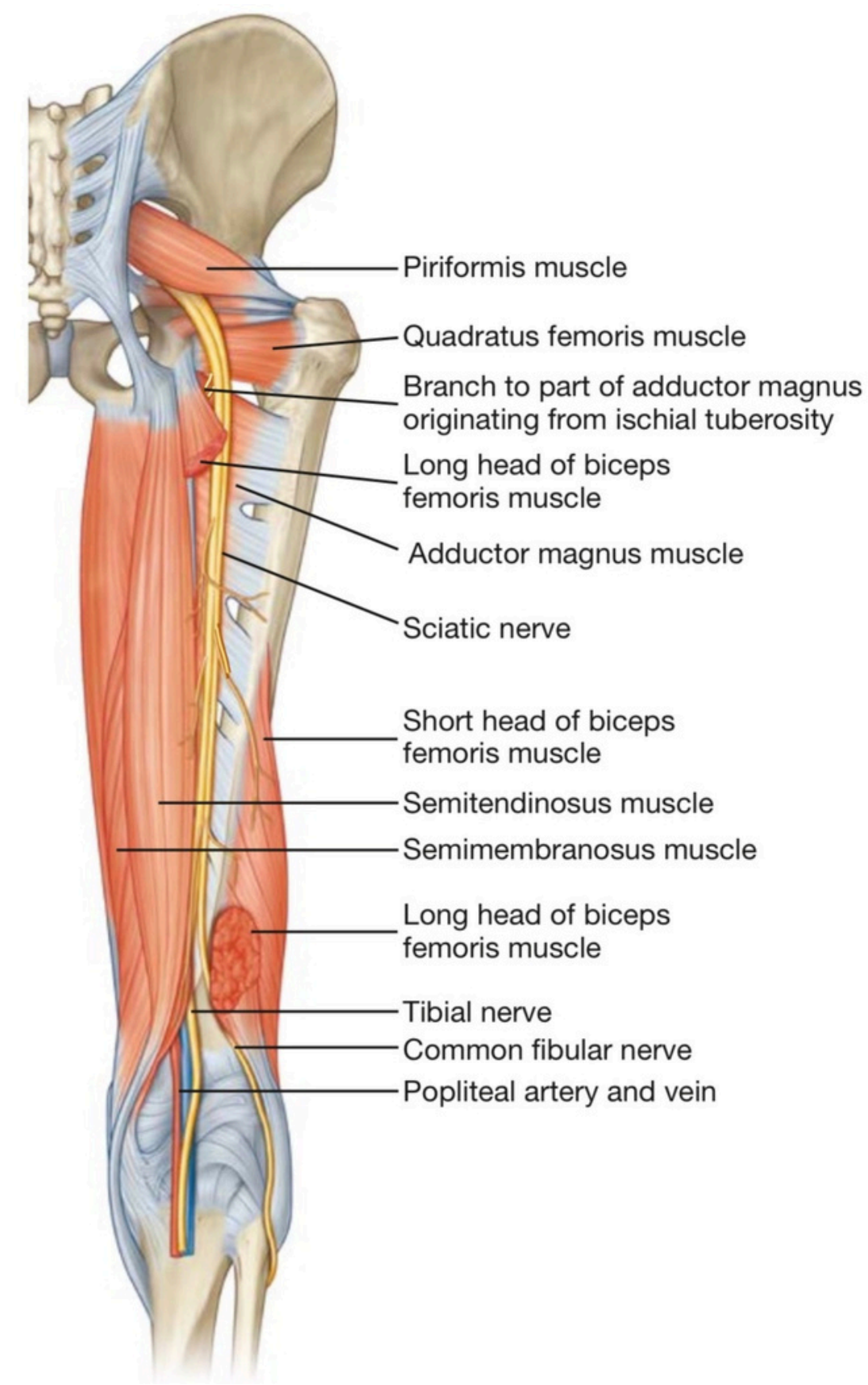

Región poplítea y rótula



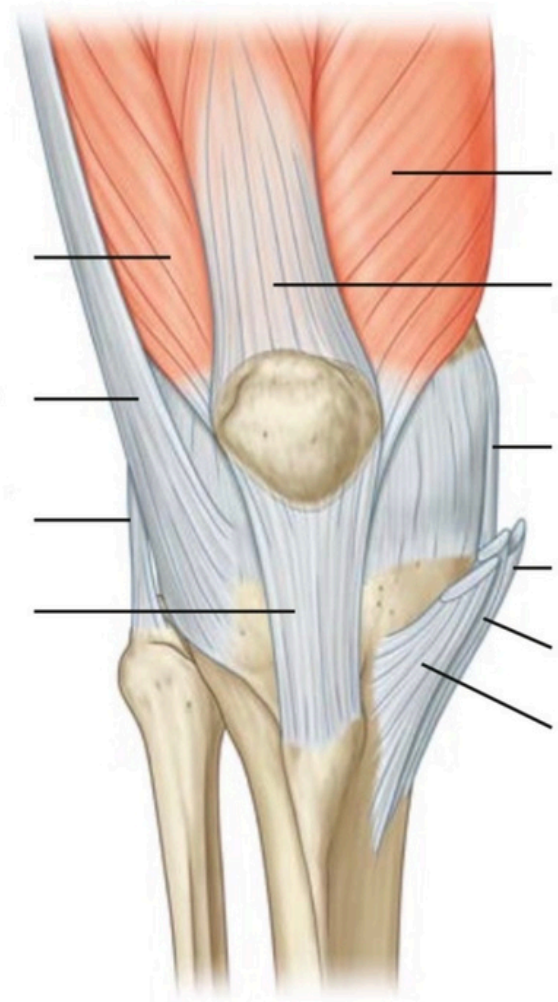

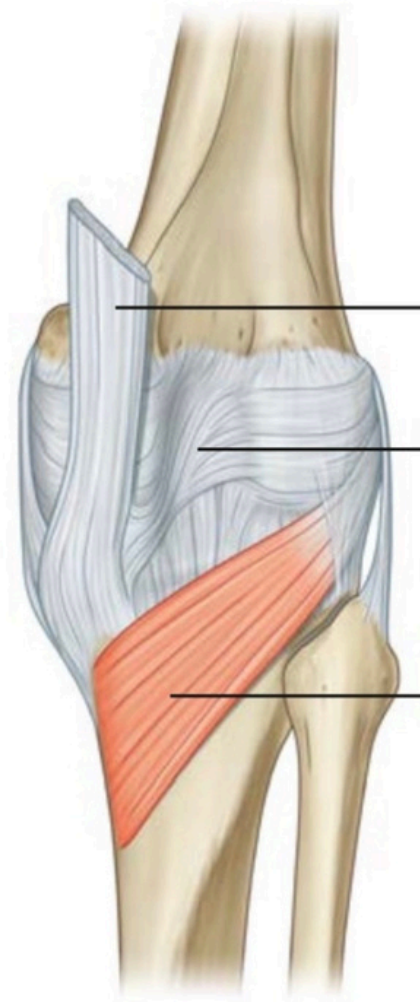

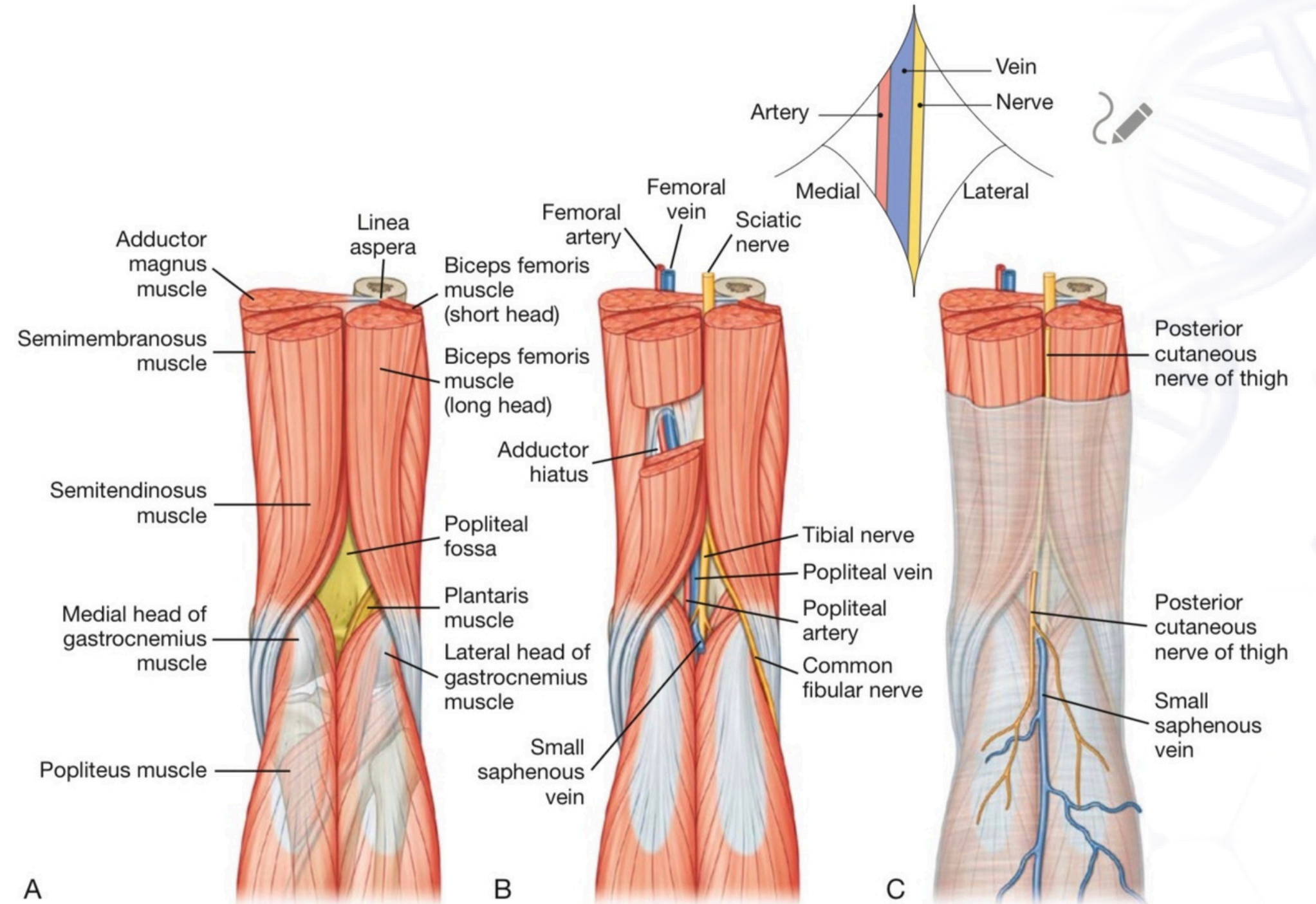

Pierna



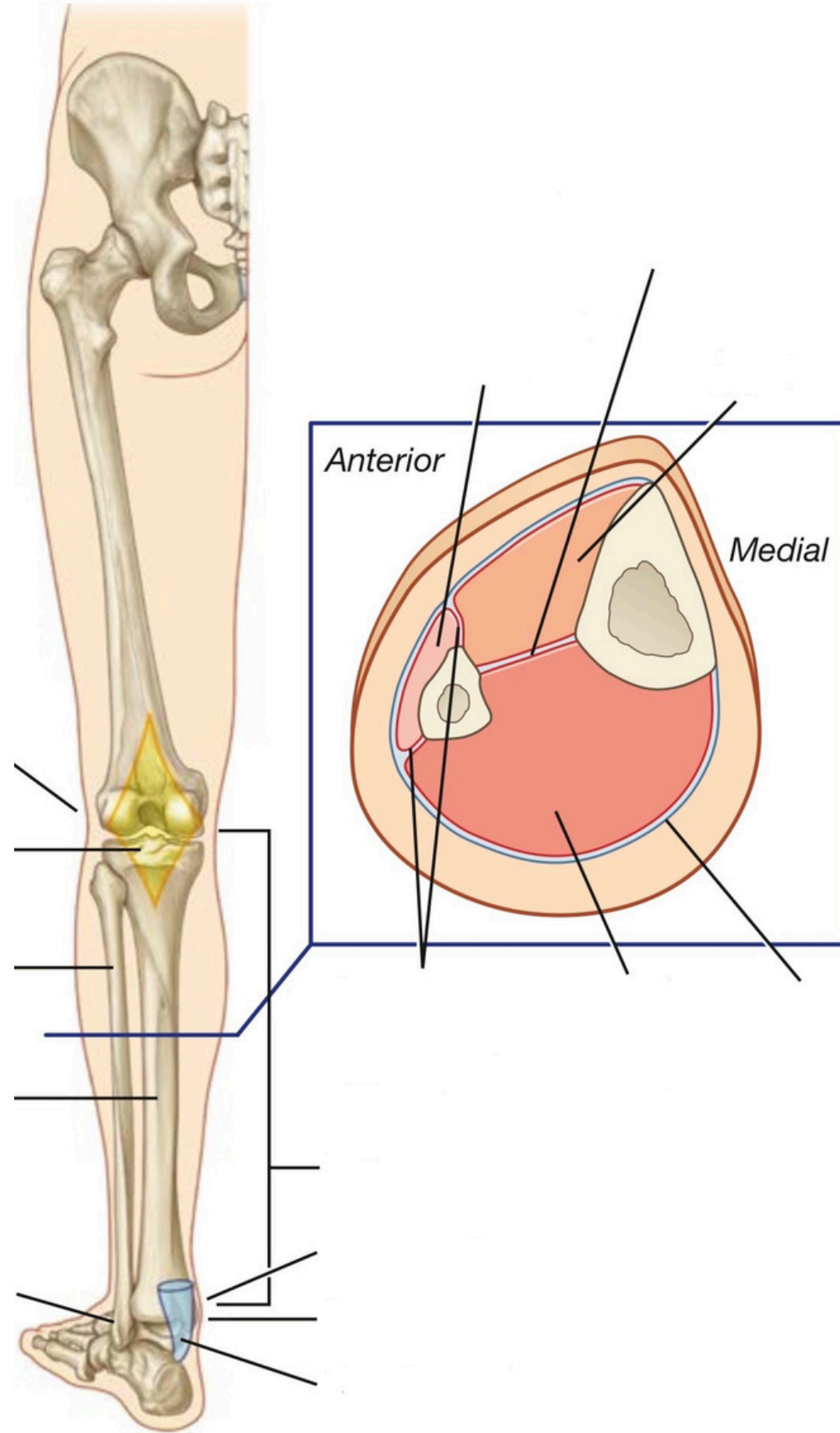

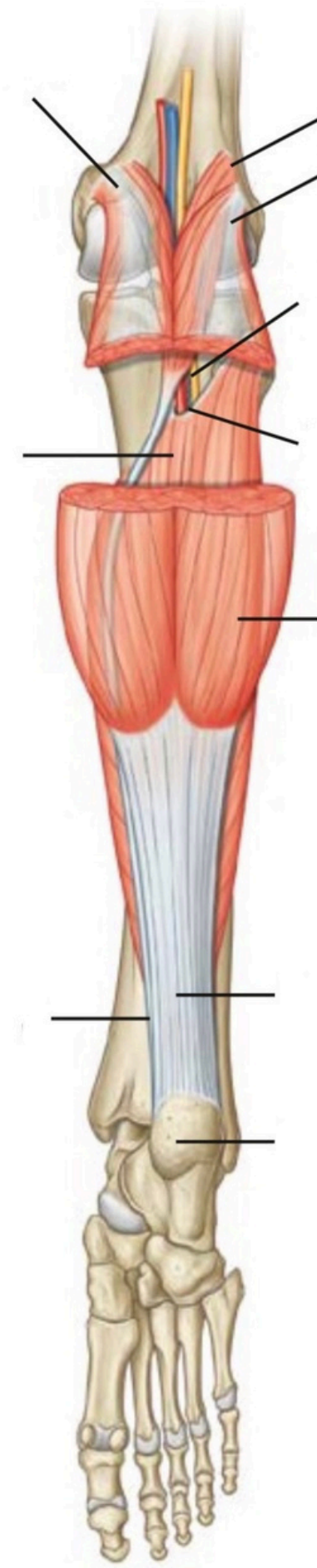

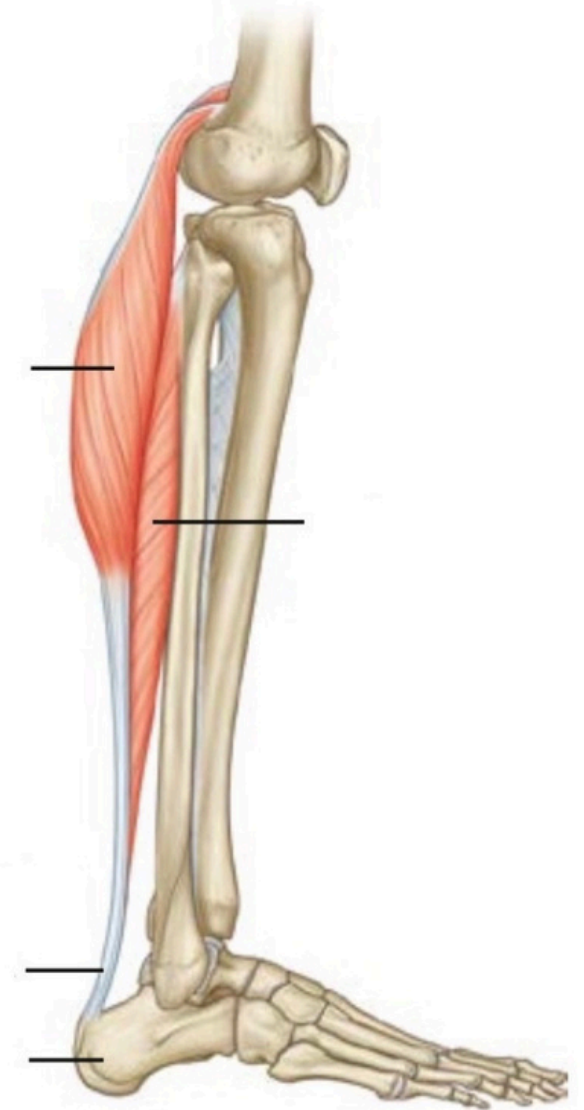

Pierna



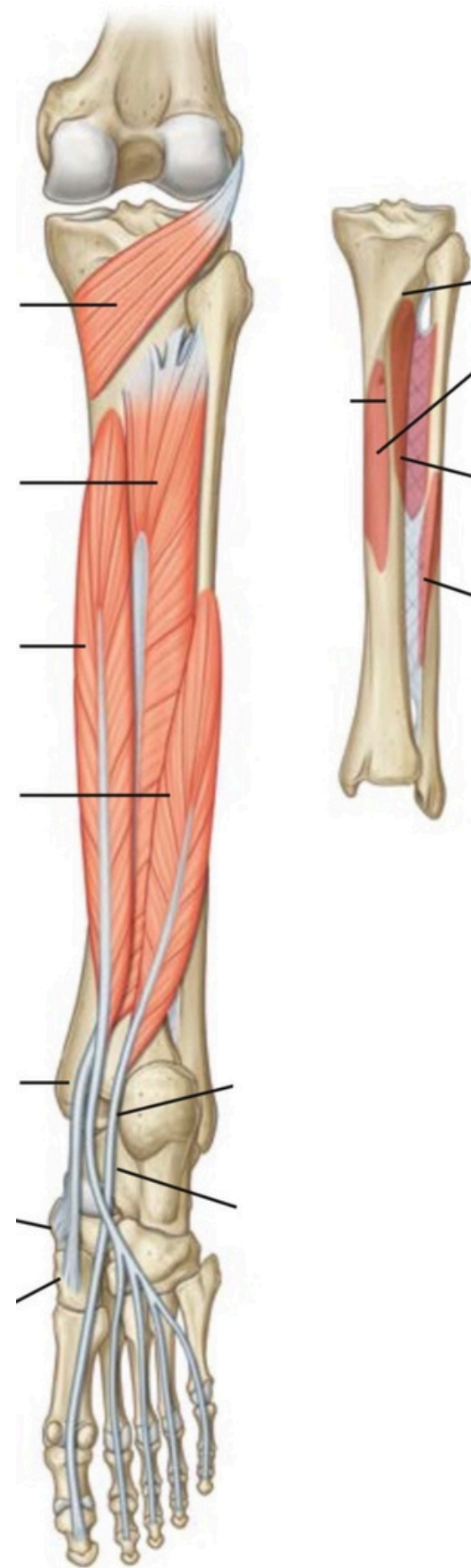

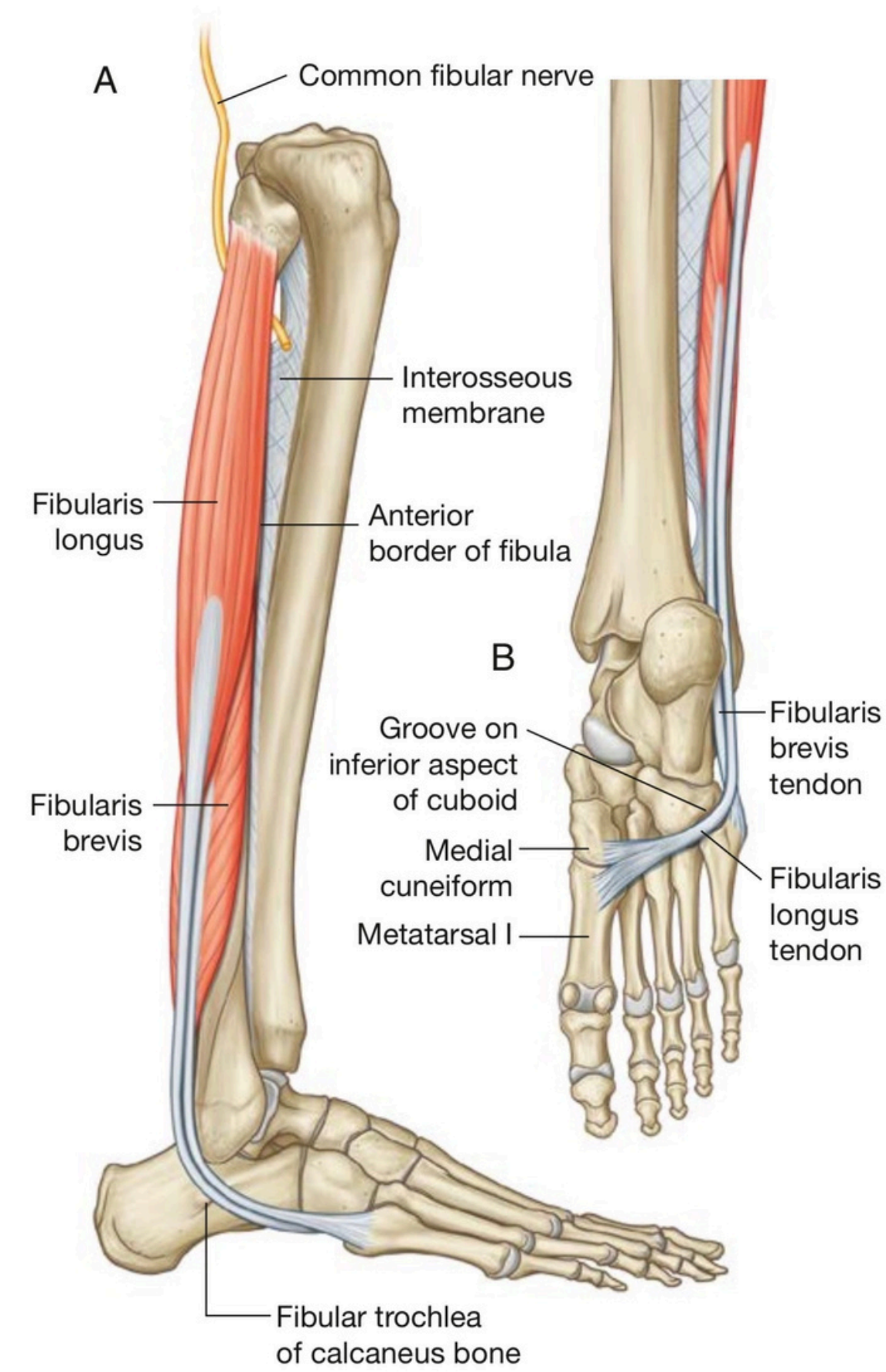

Pierna

