after a block that raised: still rotated
back on the page it started on



after an osteoplastic closed craniotomy, if open
two opacities left open, the later innermost



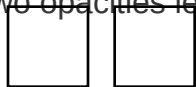

T
after the block on its last page