Ascending LOH



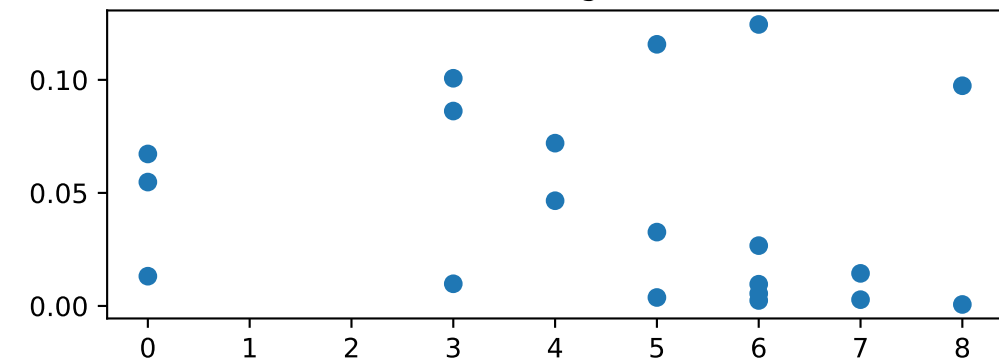

Endo



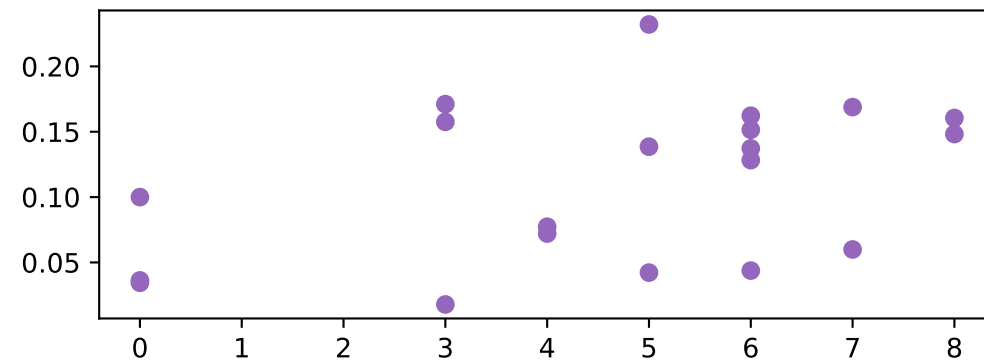

Principal



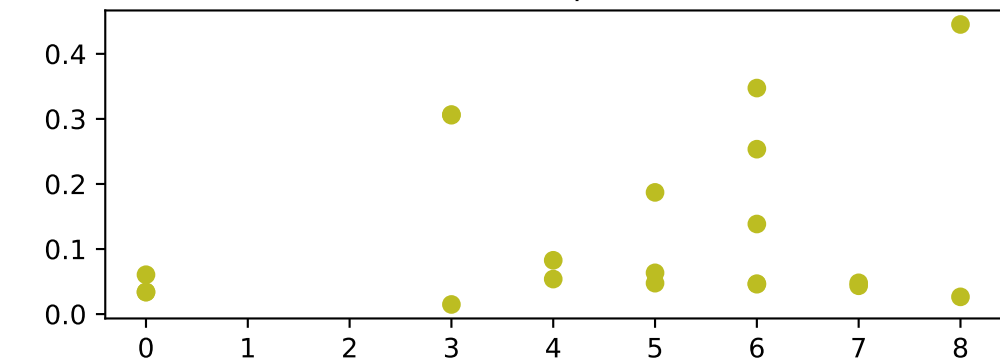

Connecting tubule



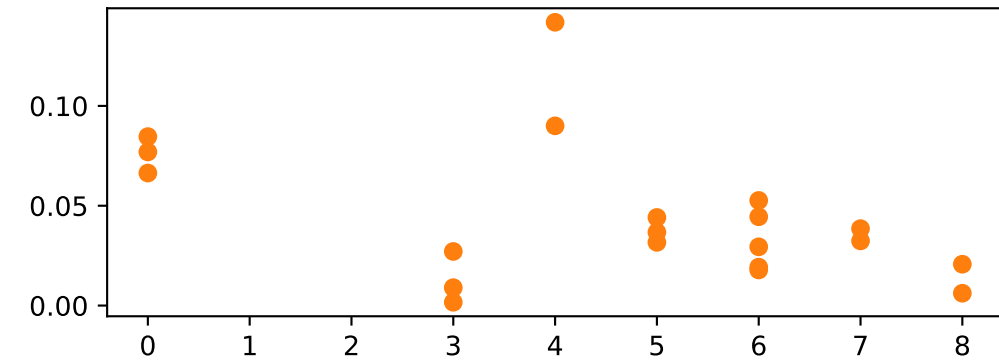

Intercalated



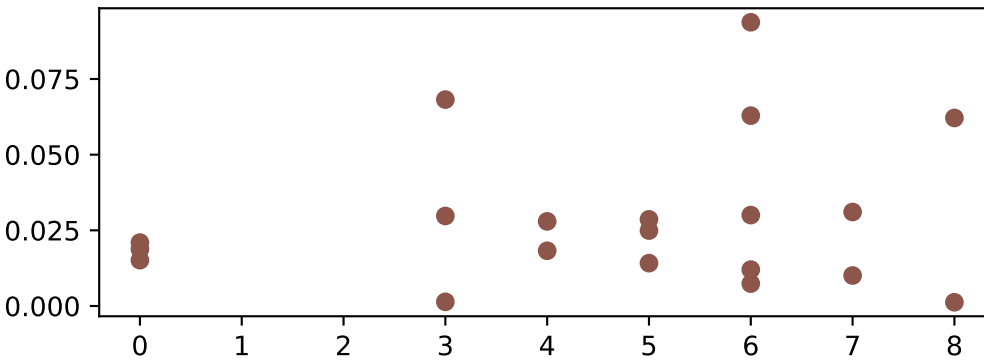

Principal like



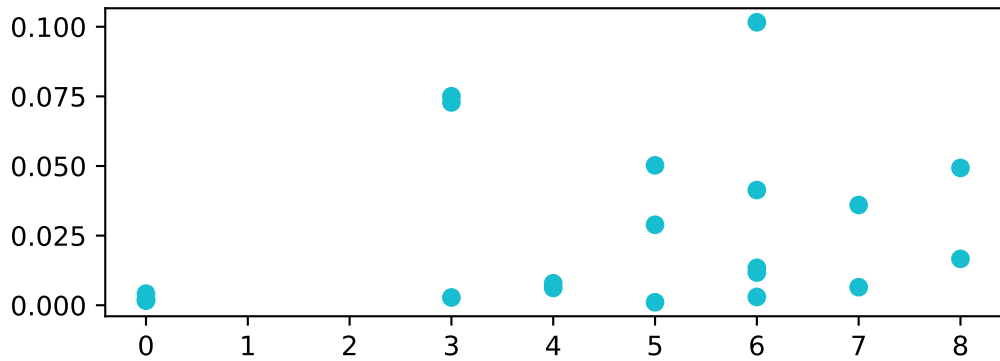

Descending LOH



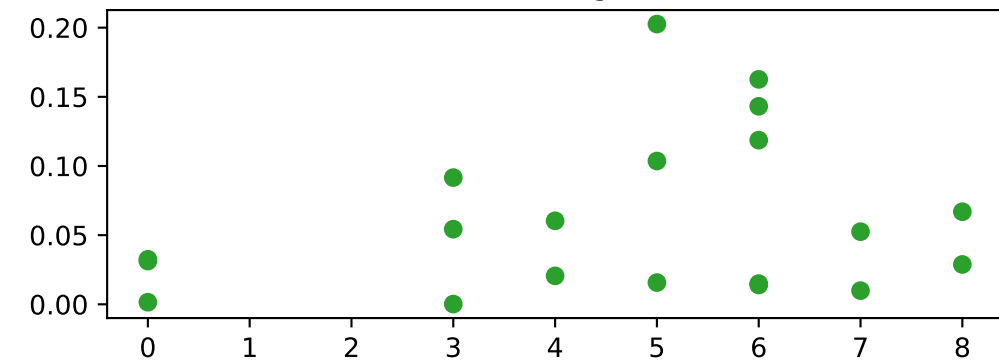

Myofibro



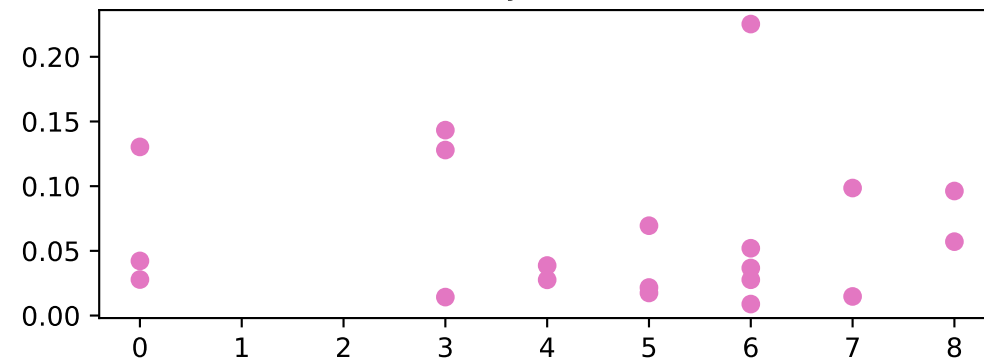

Proximal tubule S1



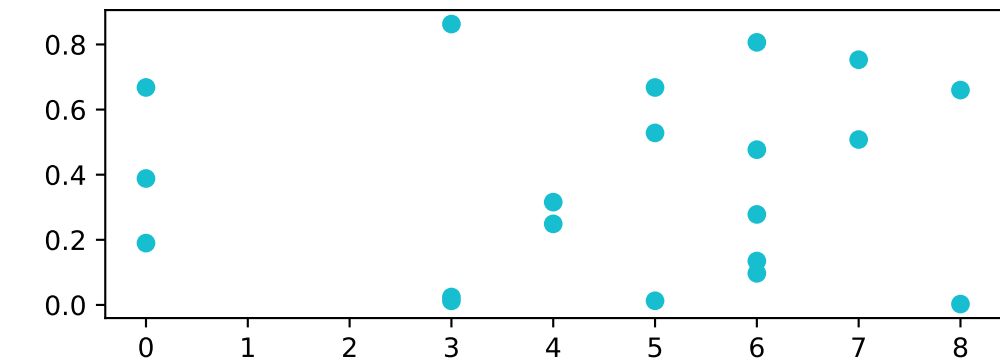

Distal convoluted tubule



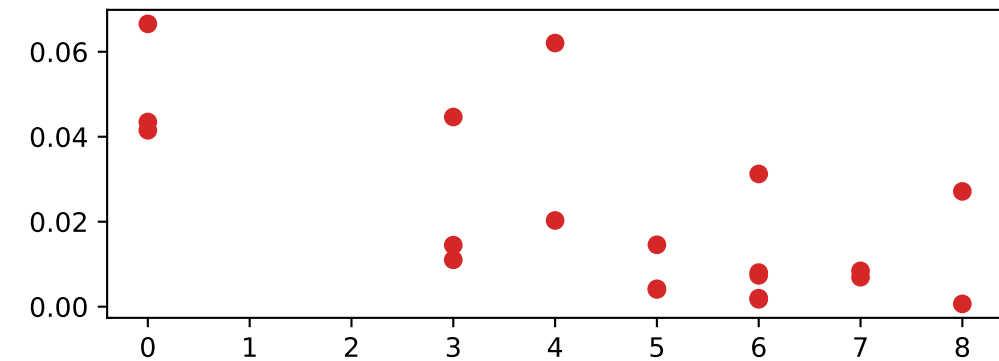

Podocyte



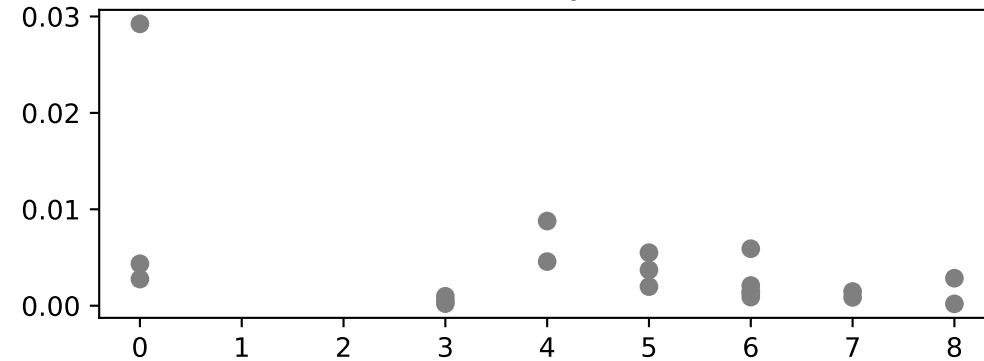

Proximal tubule S3

