

Ascending LOH

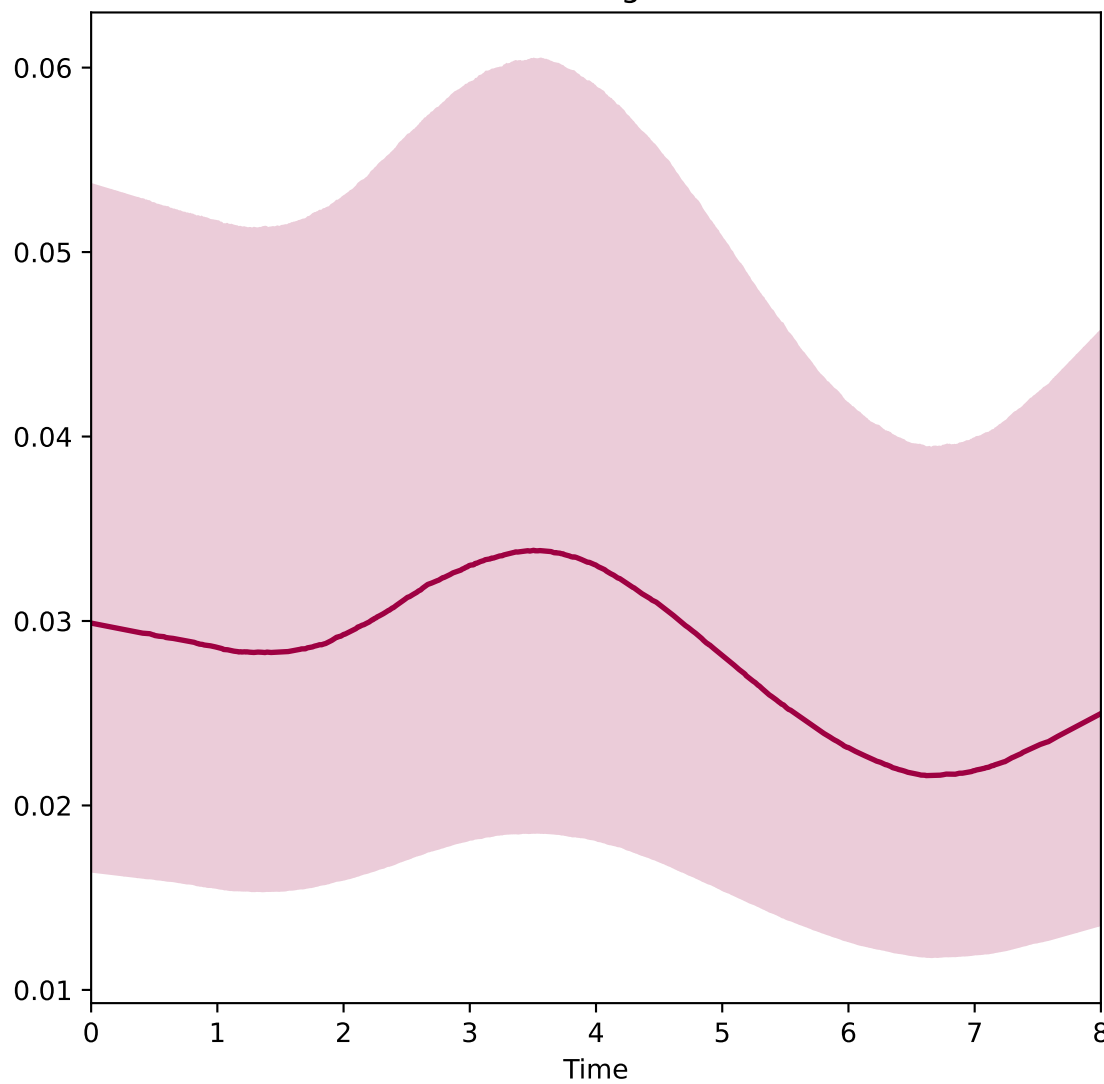

Connecting tubule

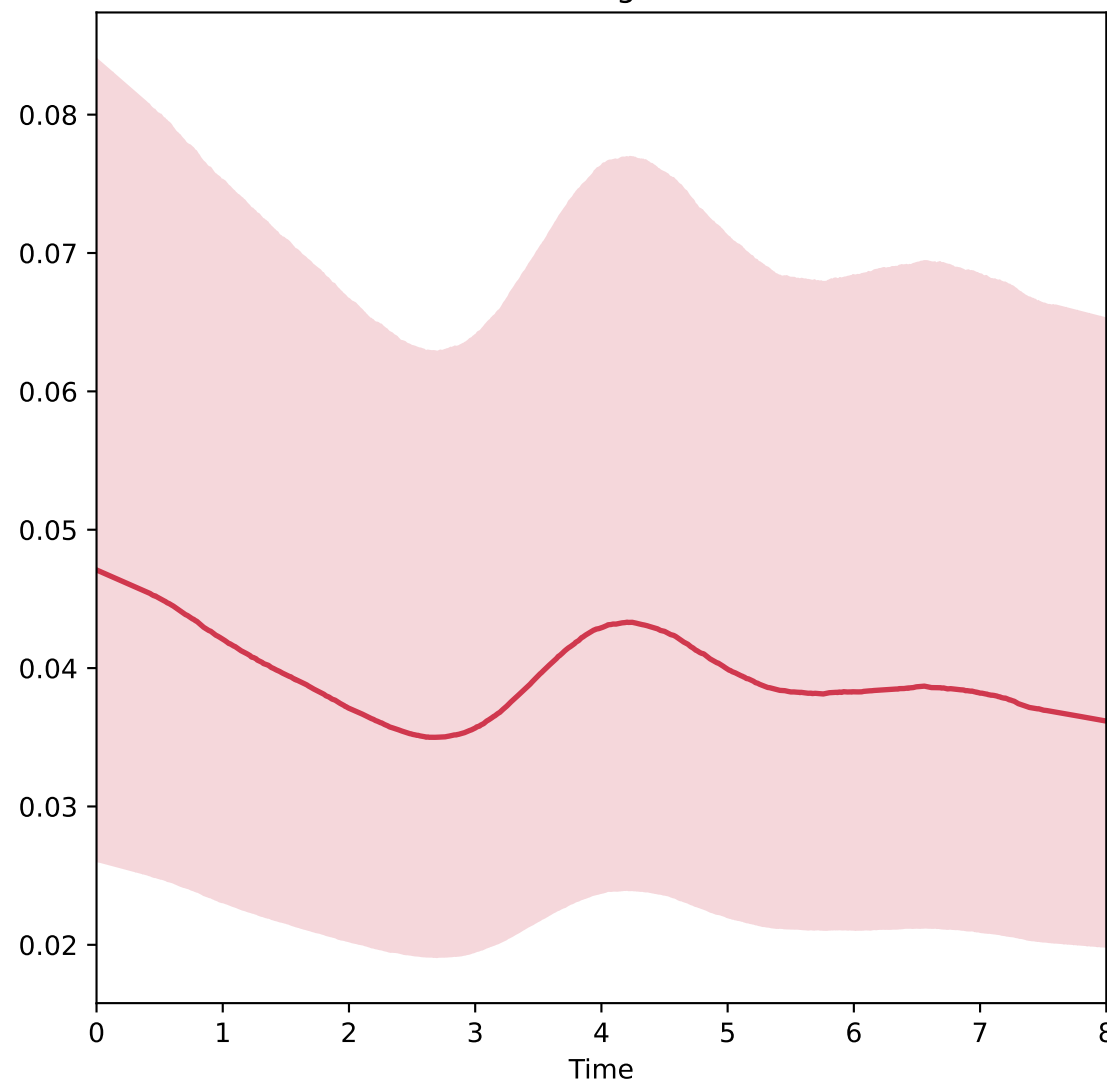

Descending LOH

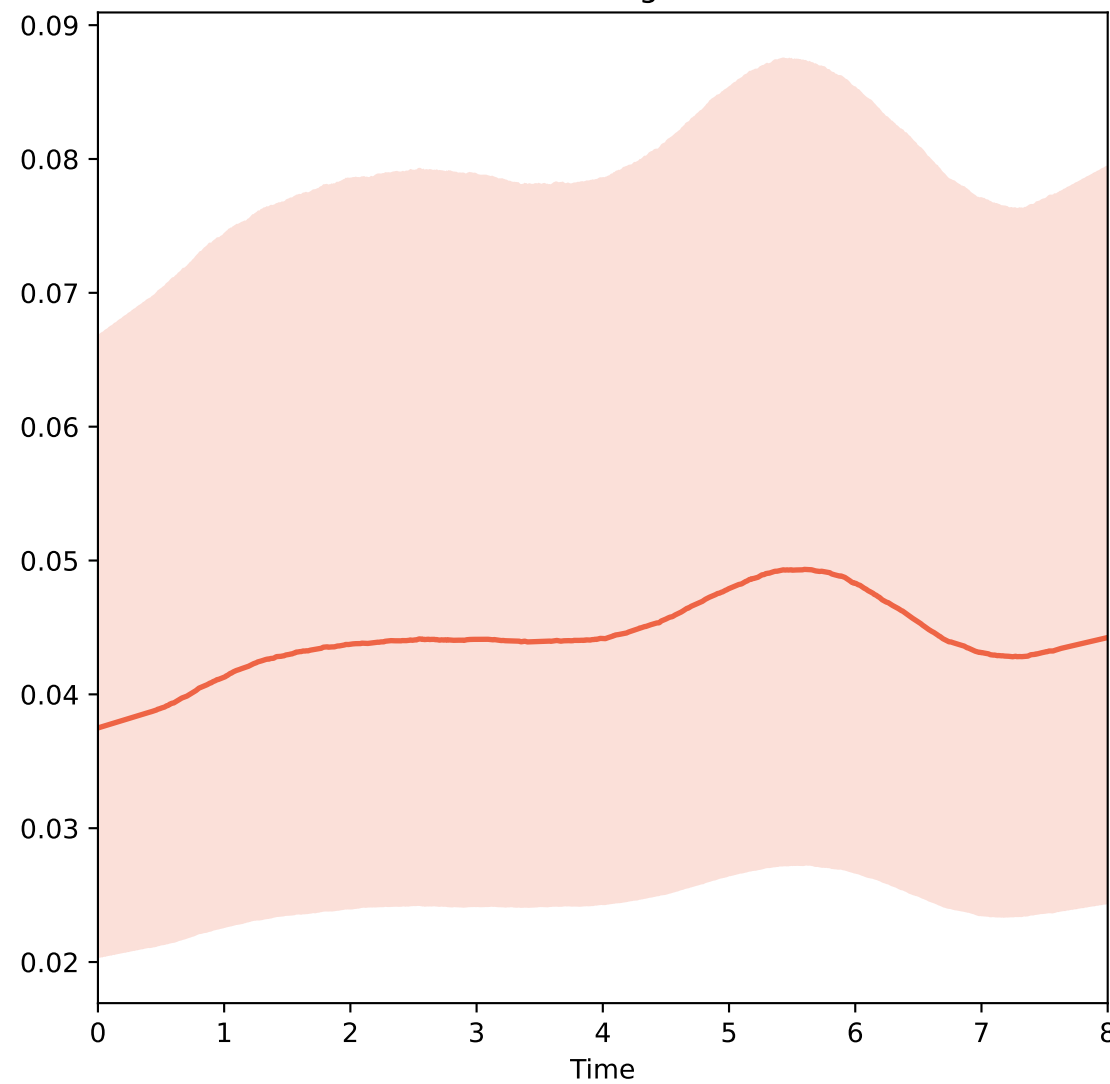

Distal convoluted tubule

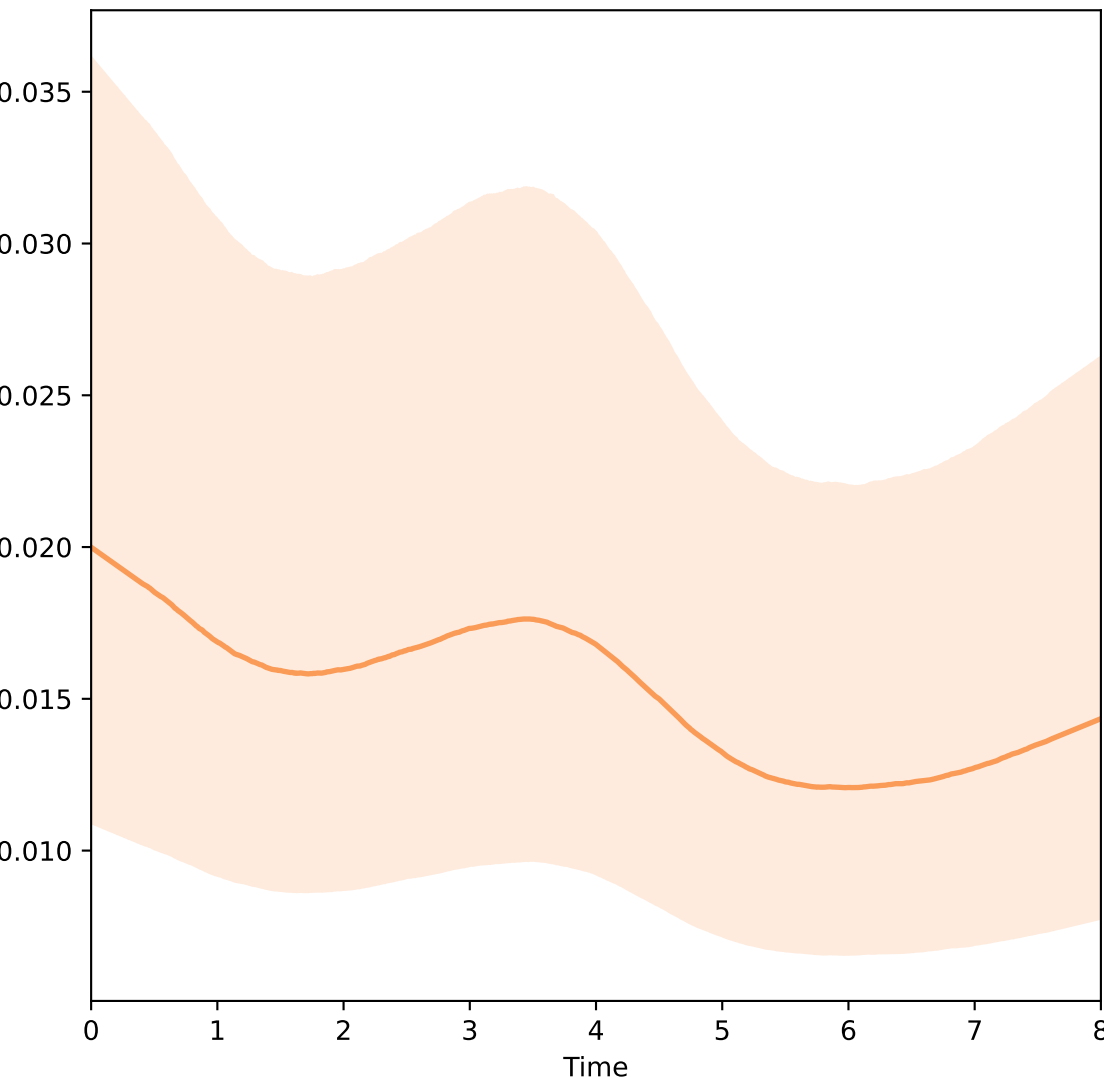

Endo

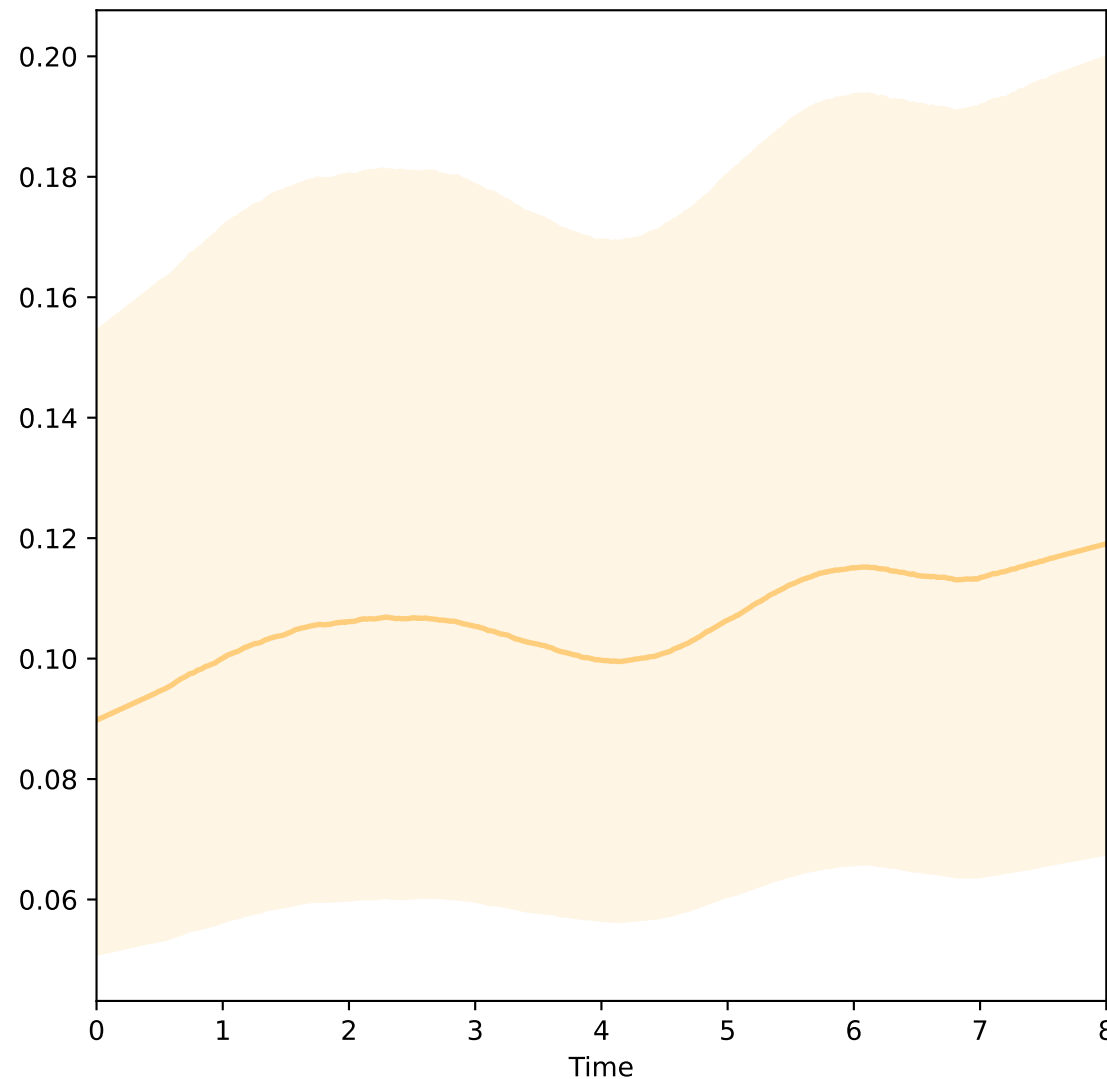

Intercalated

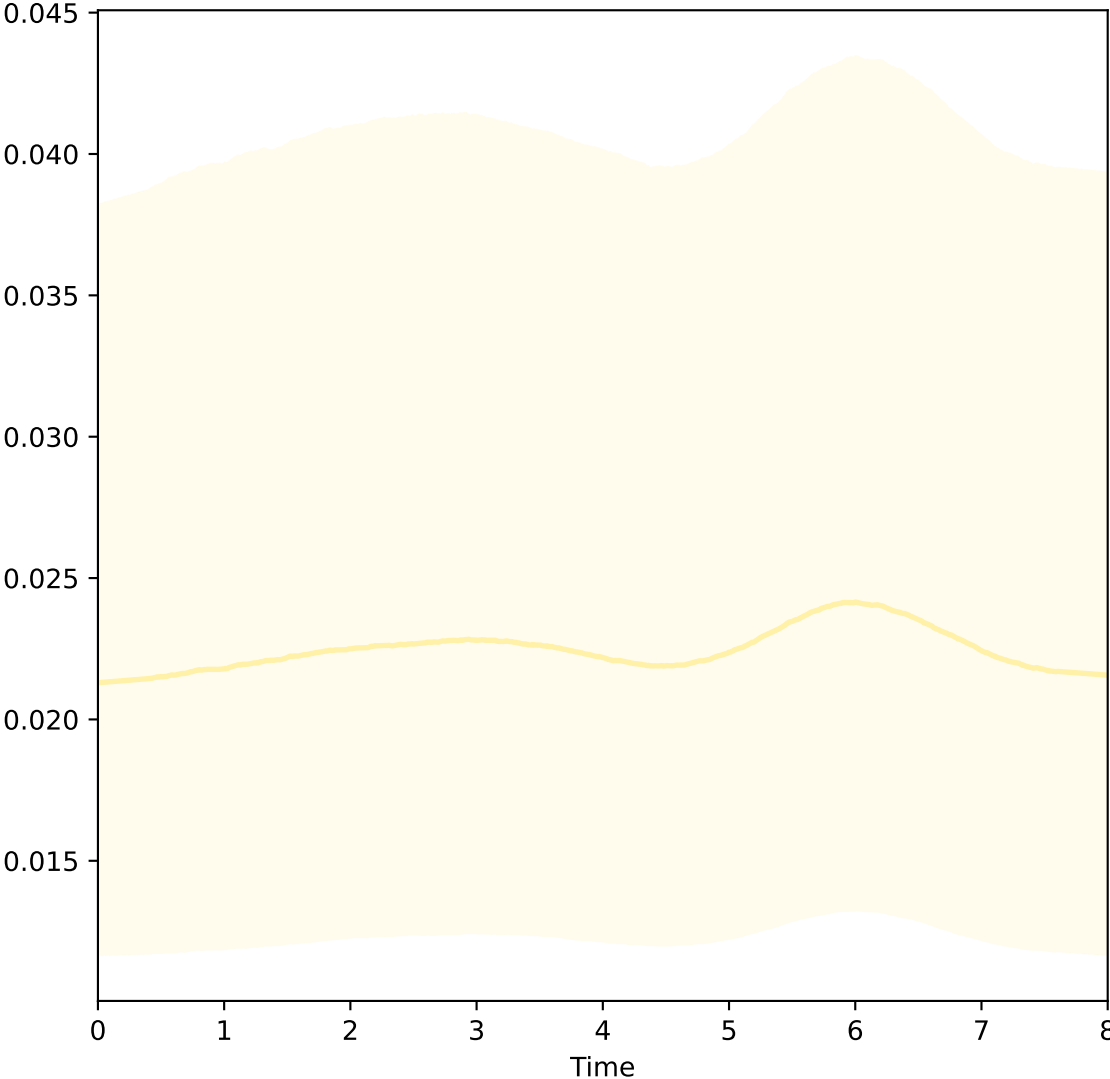

Myofibro

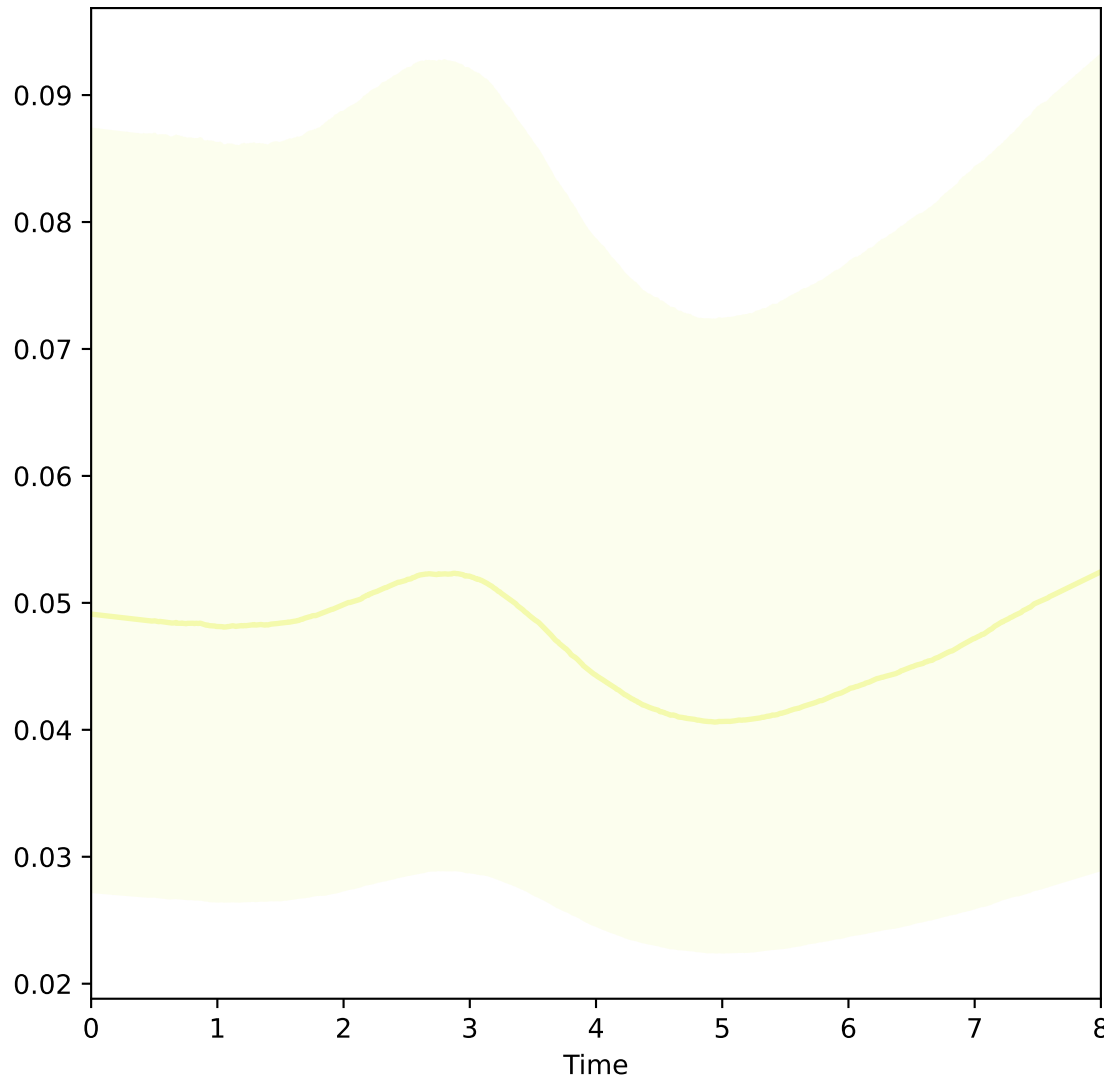

Podocyte

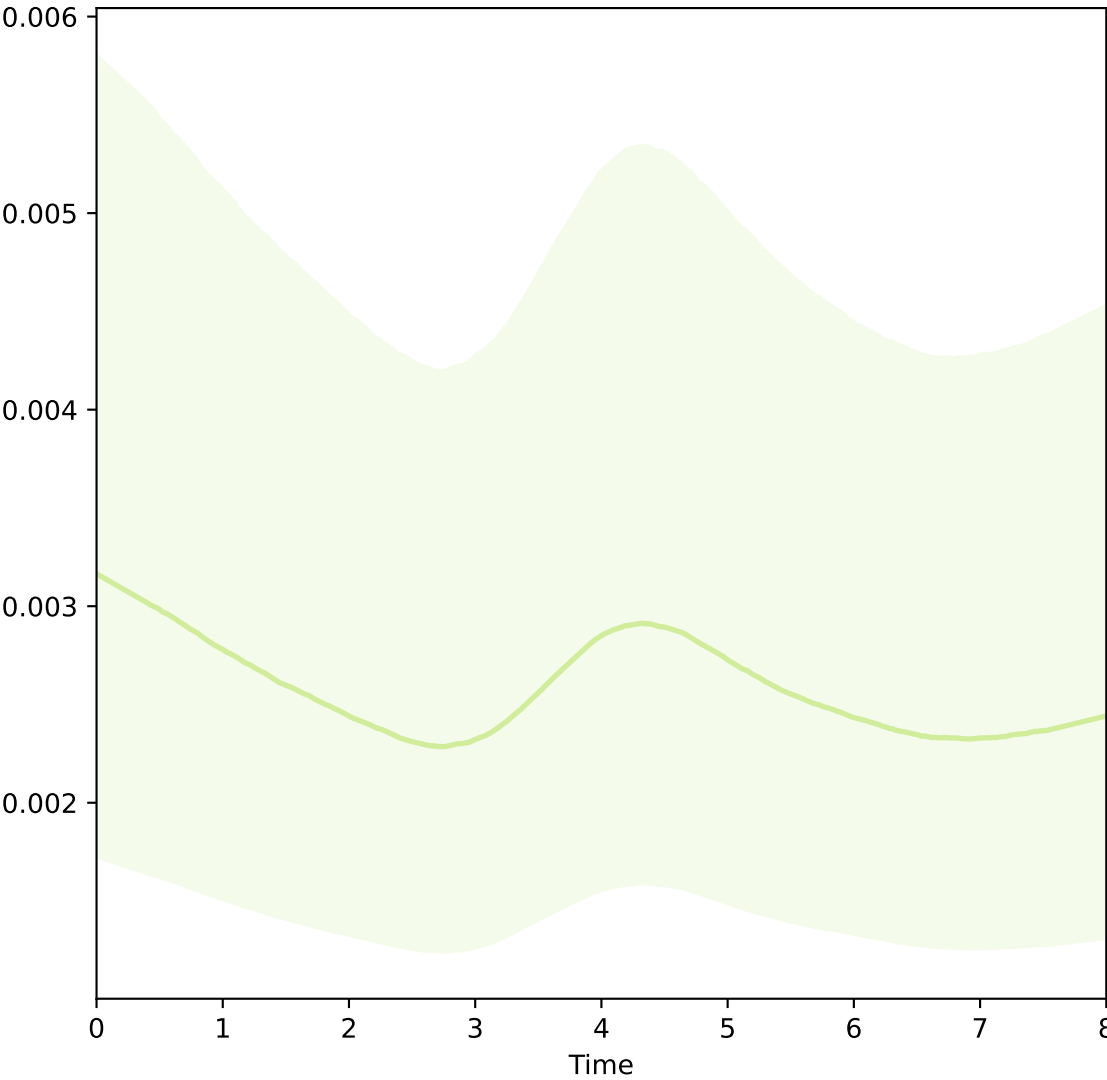

Principal

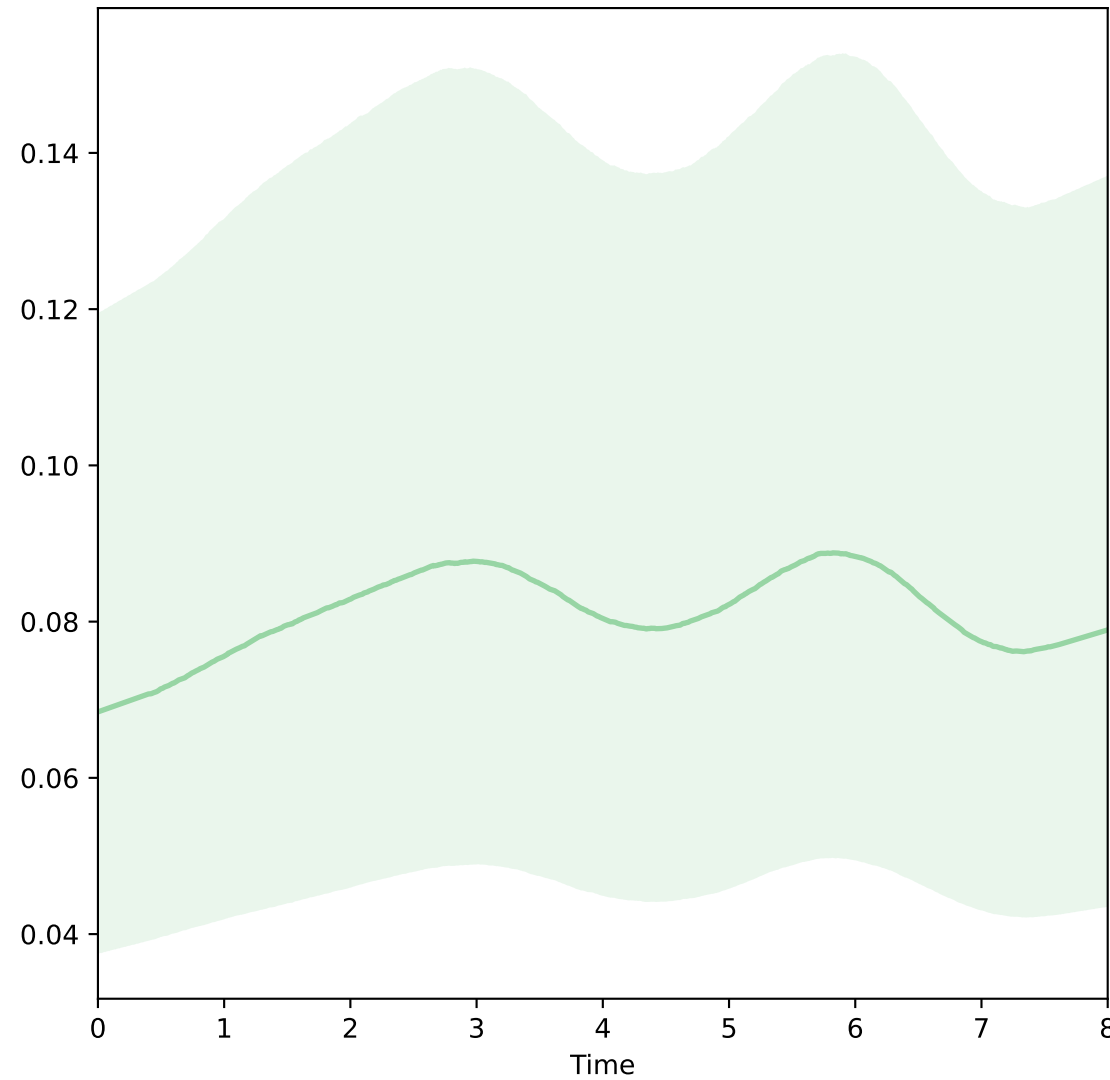

Principal like

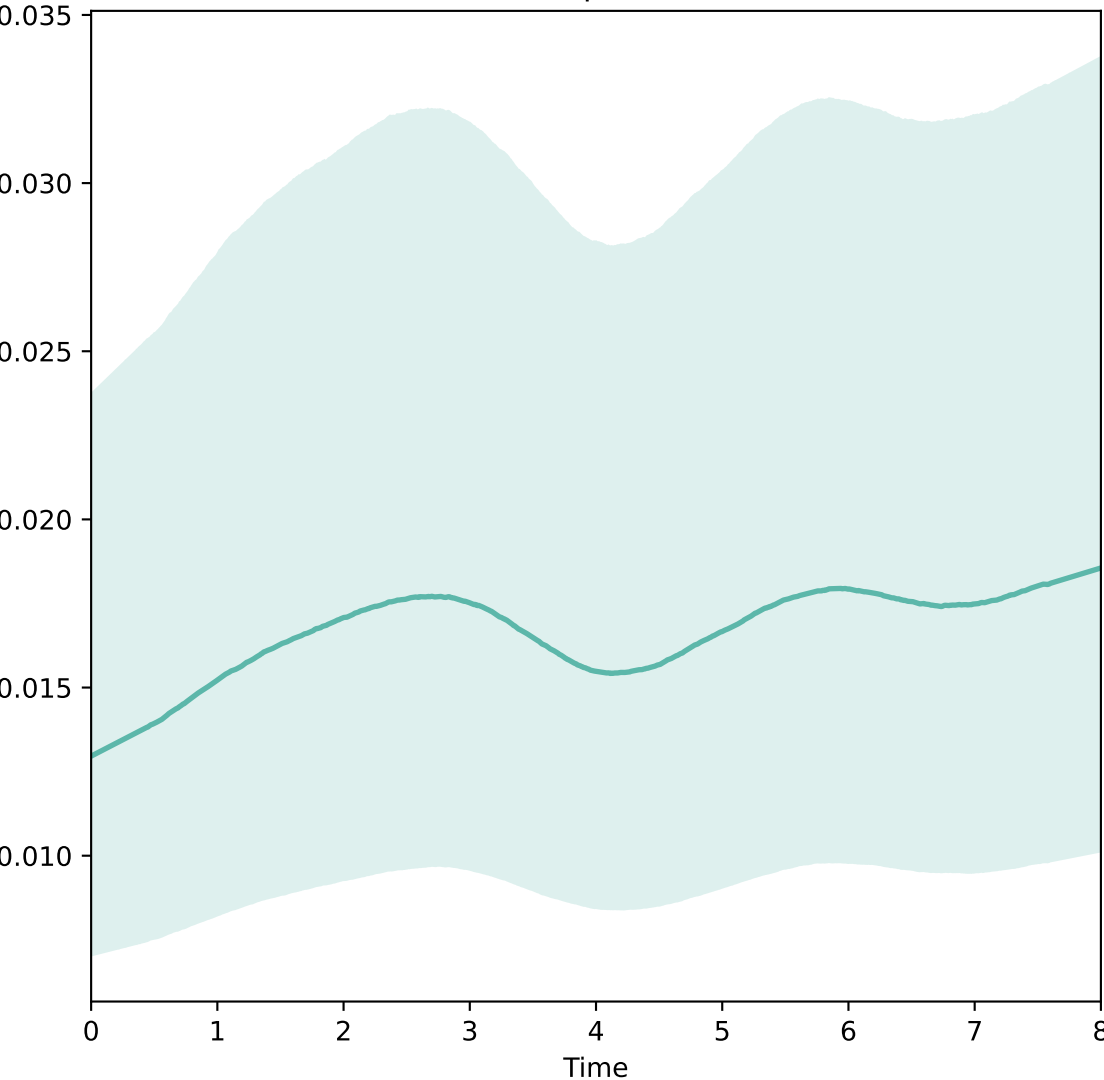

Proximal tubule S1

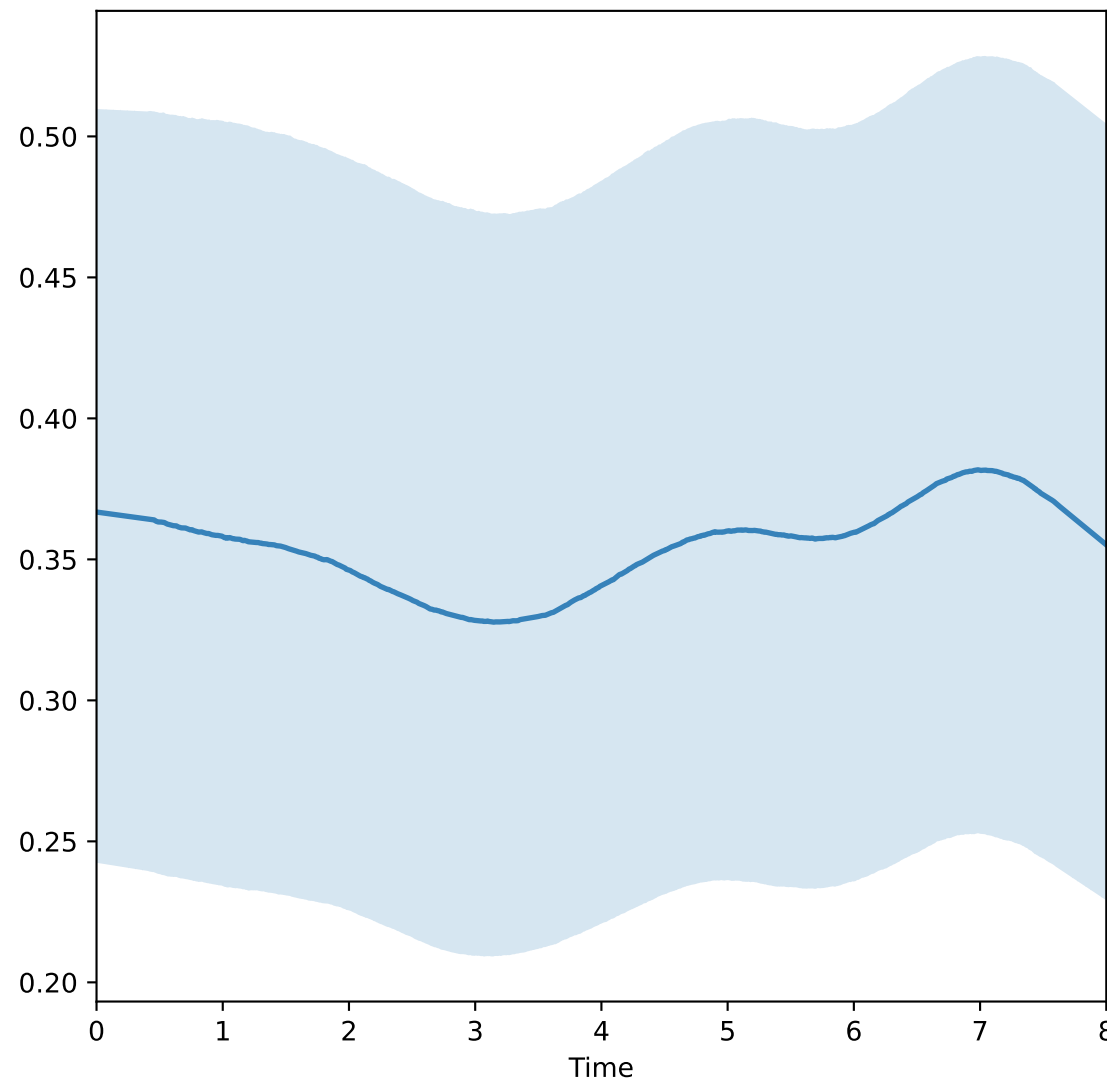

Proximal tubule S3

