AT1



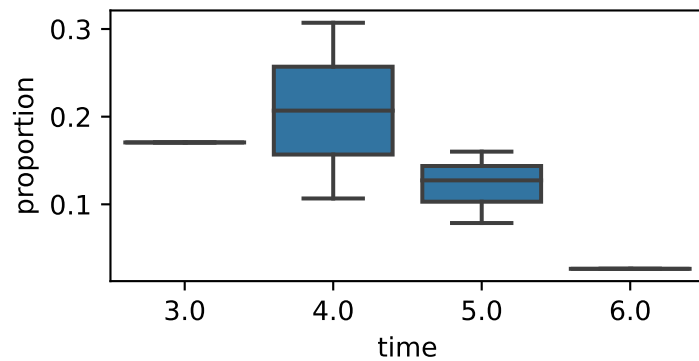

Ciliated



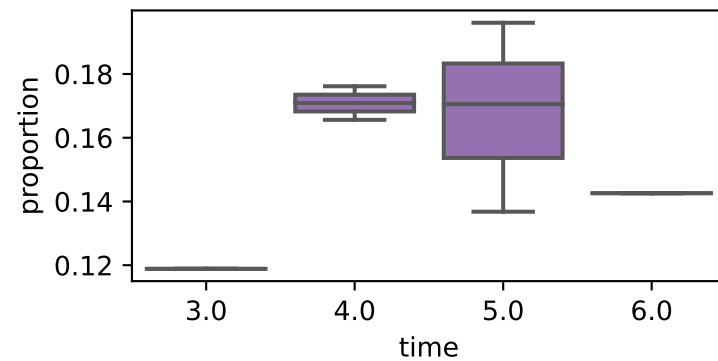

Macro



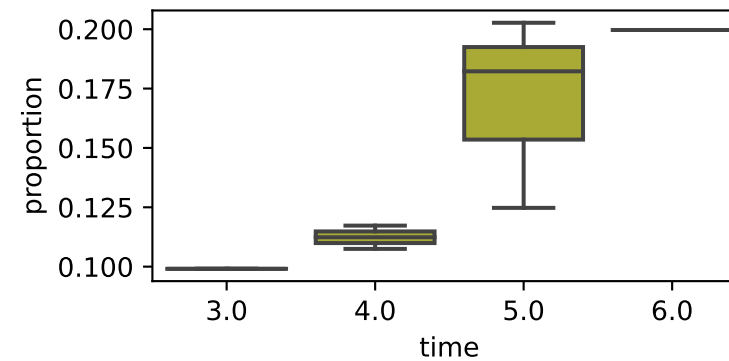

Venous endo



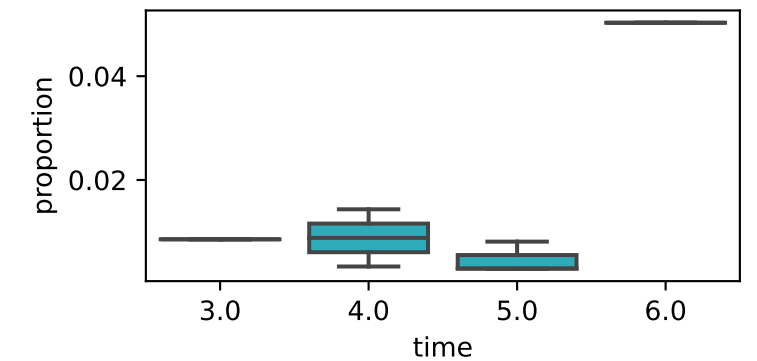

AT2



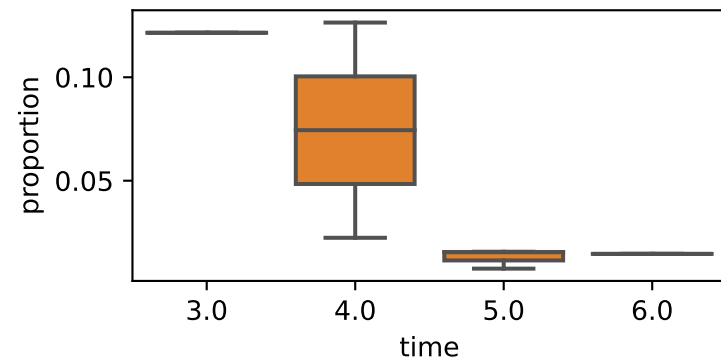

Club



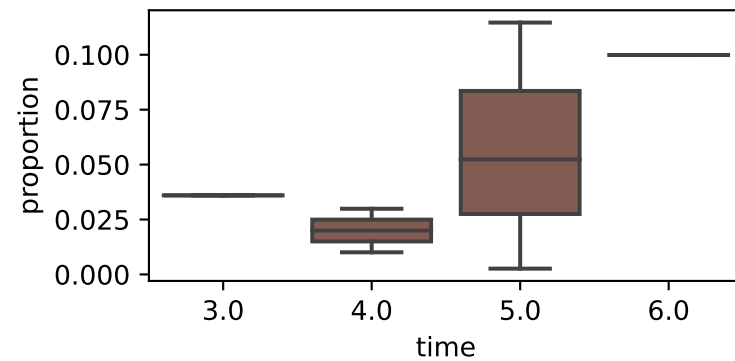

Meso



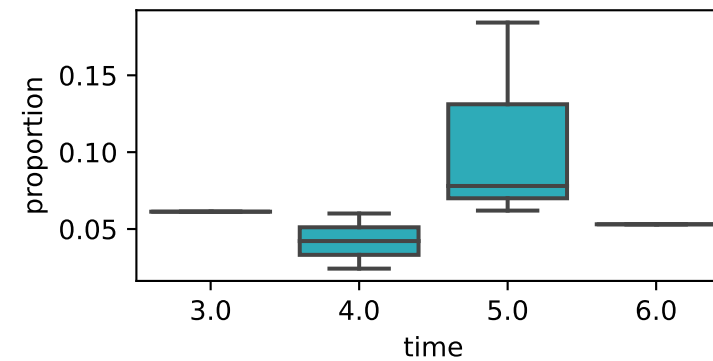

Arterial endo



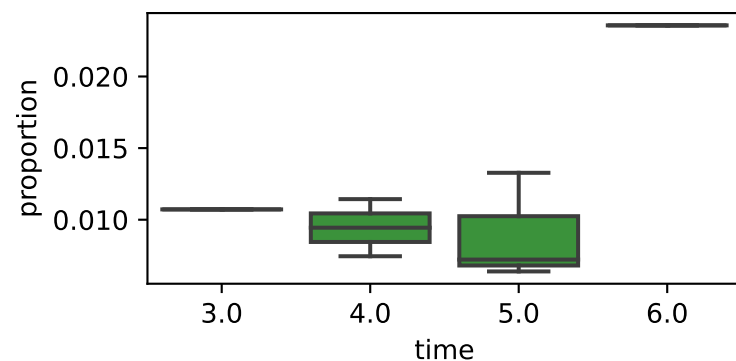

DC



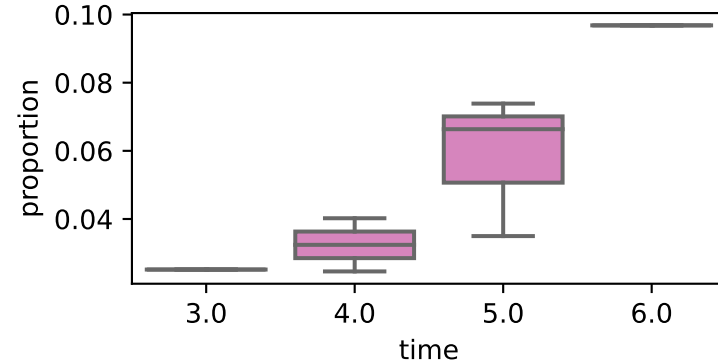

Myofibro



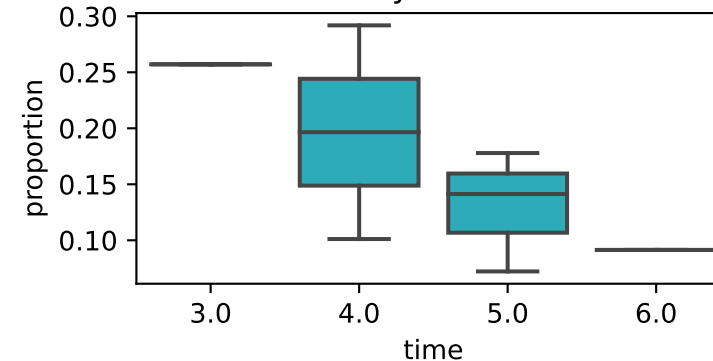

Capillary endo



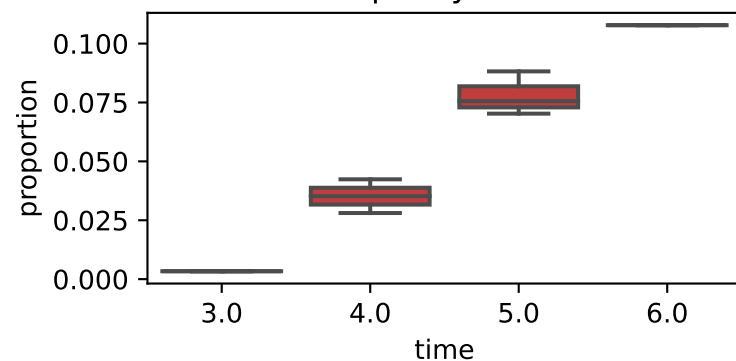

Endo



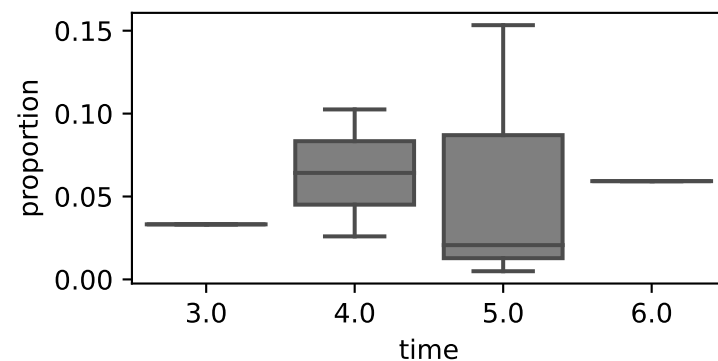

Peribronchial endo

