right cardiac atrium



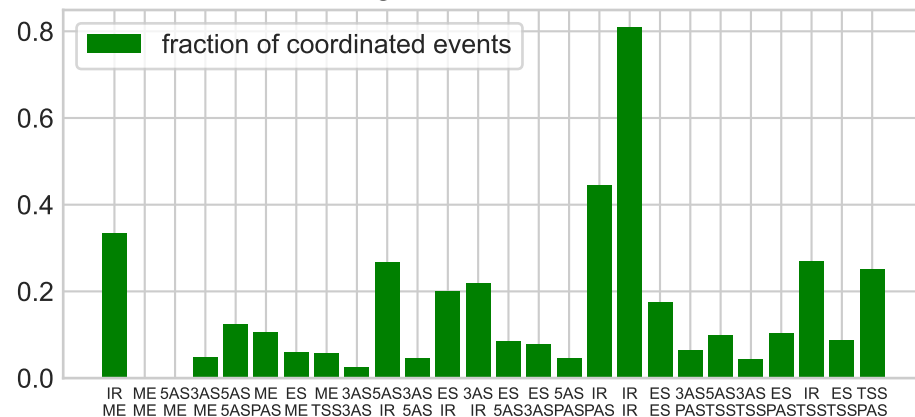

heart left ventricle



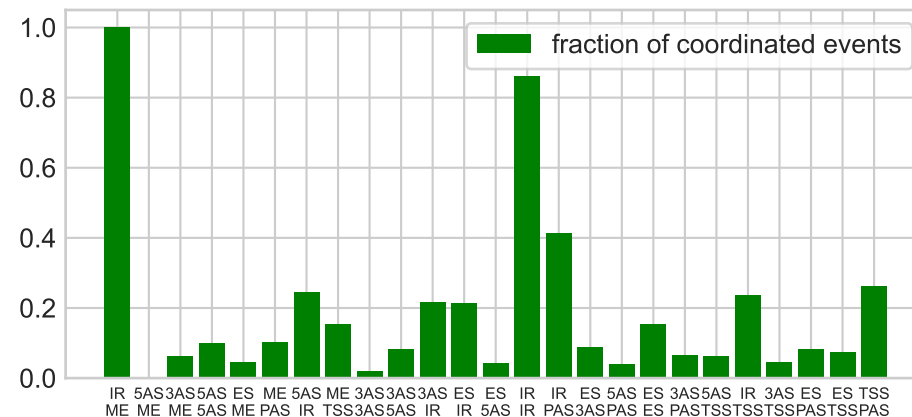

left ventricle myocardium superior



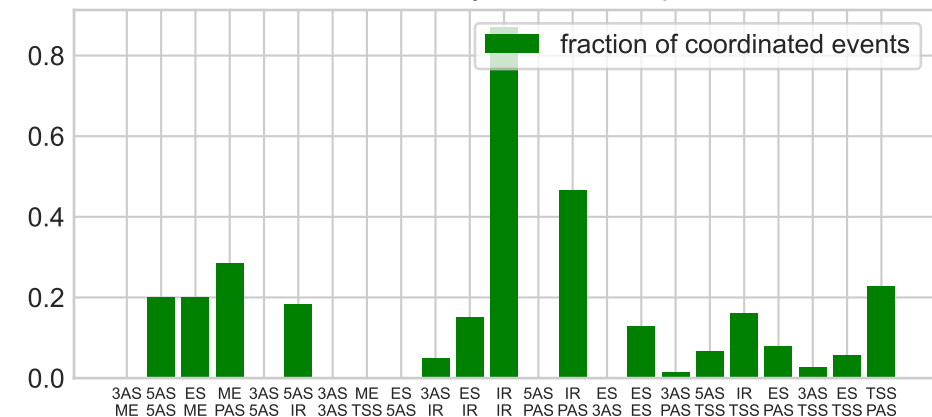

left cardiac atrium



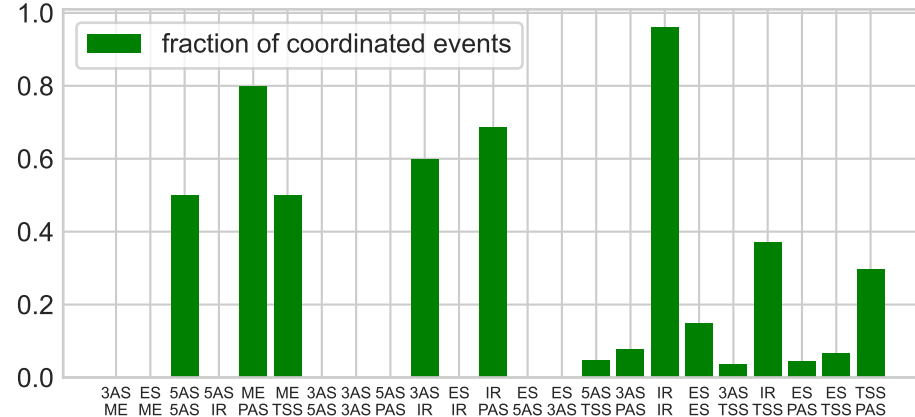

heart right ventricle



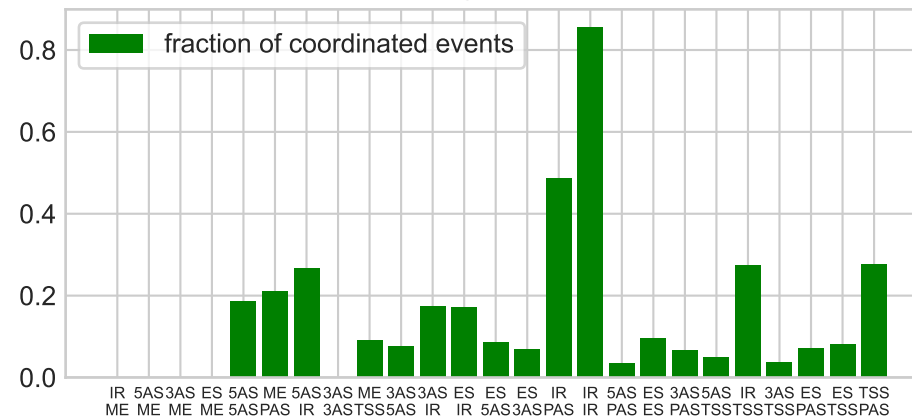

Right ventricle myocardium superior



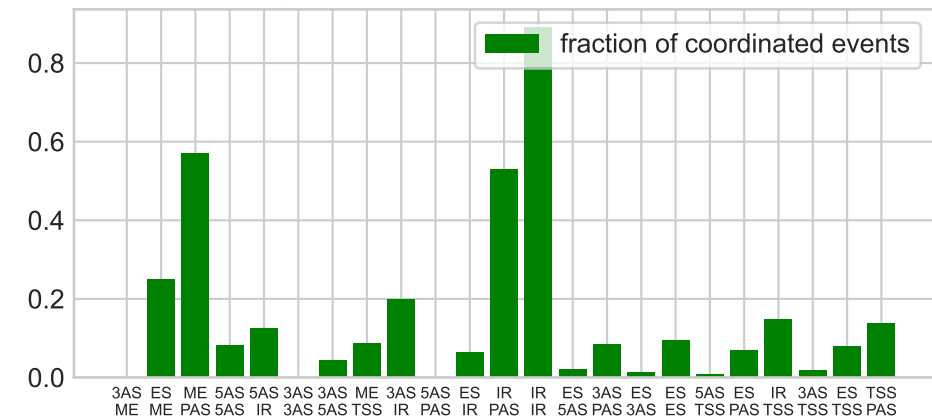

left ventricle myocardium inferior



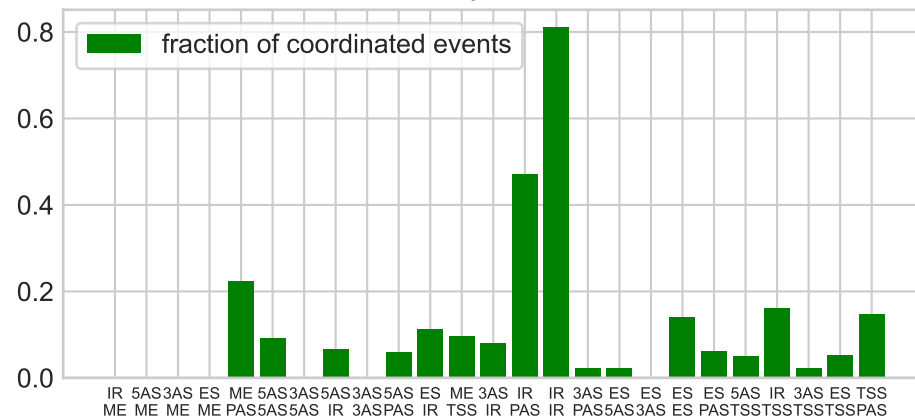

Right ventricle myocardium inferior



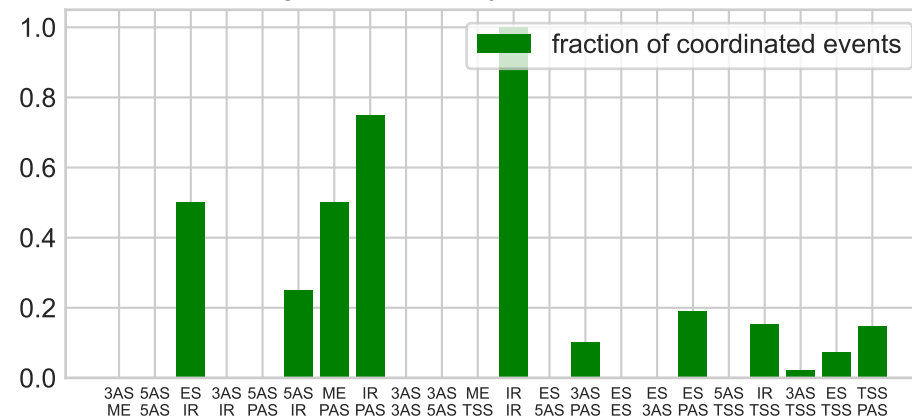

cardiac septum

