

mesenteric fat pad

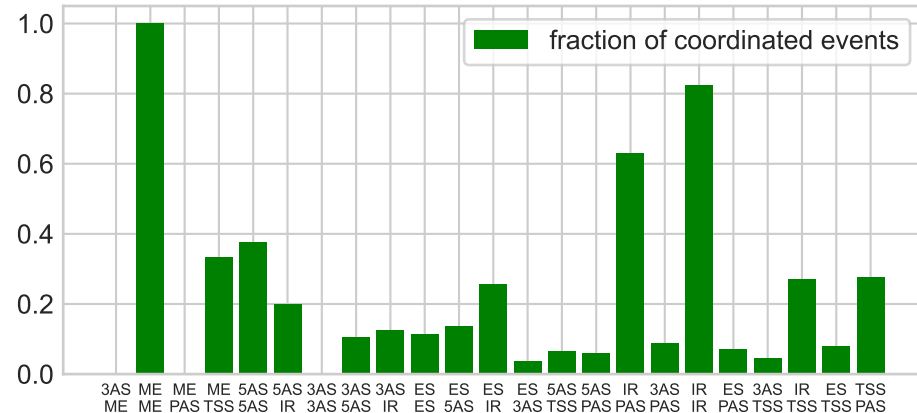

left colon

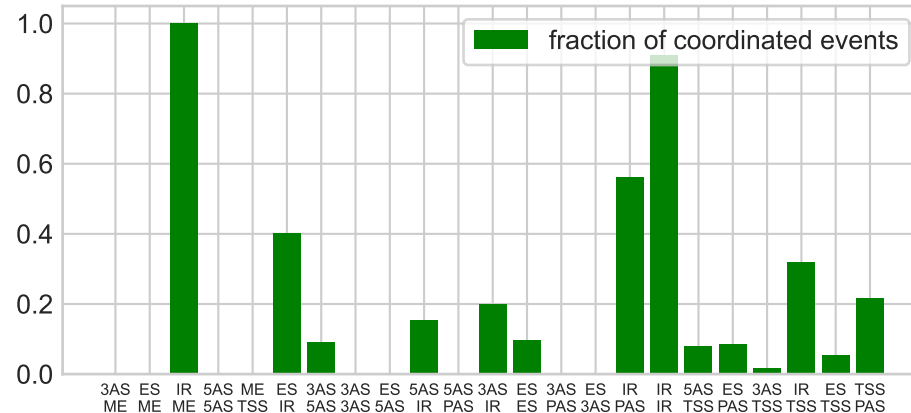

ovary

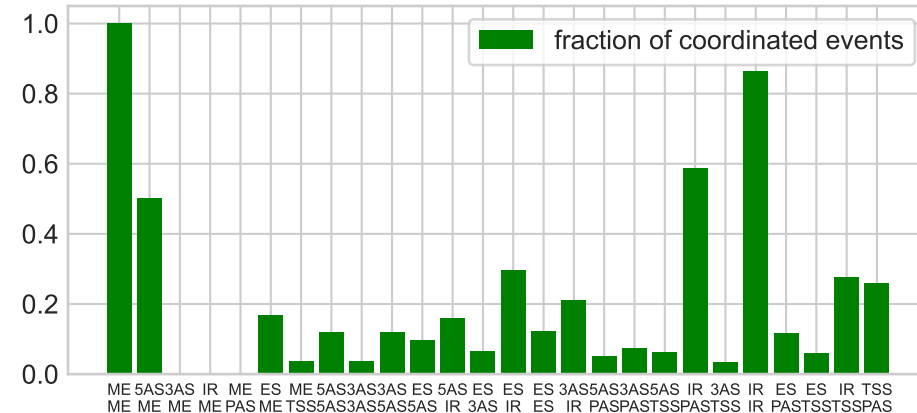

psoas muscle

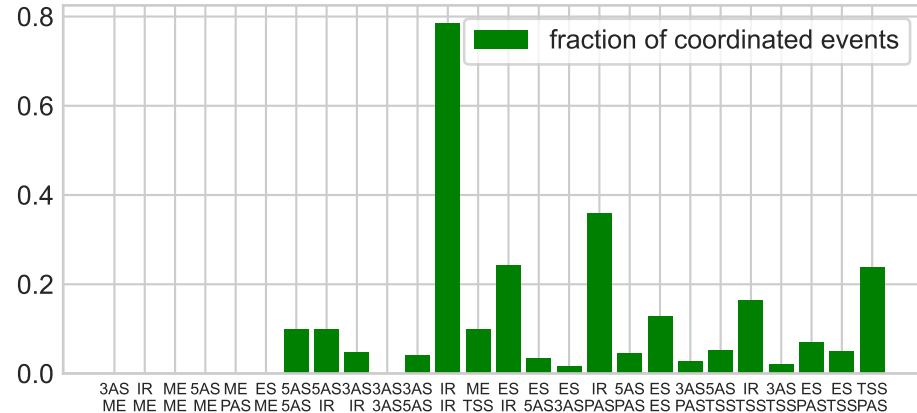

adrenal gland

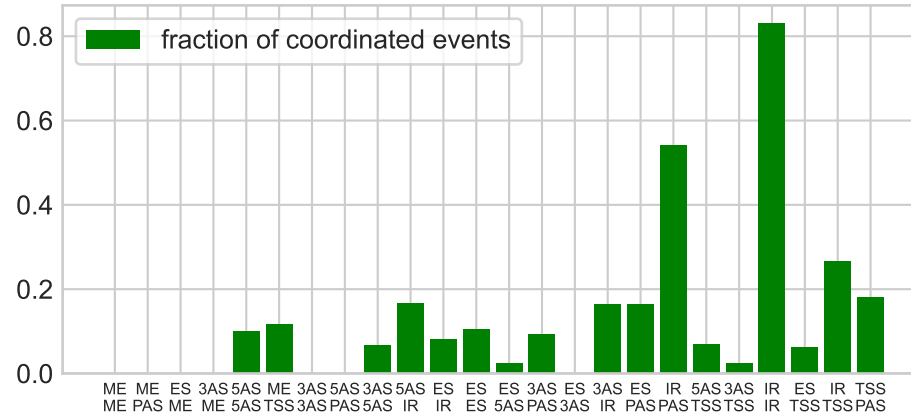

mucosa of descending colon

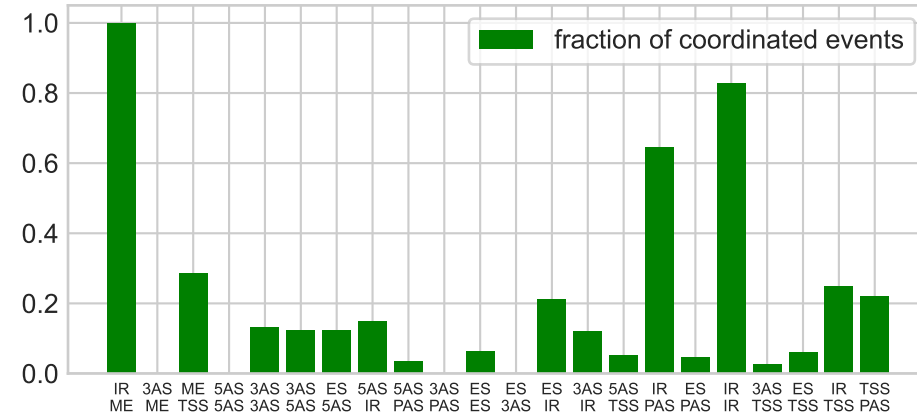

kidney

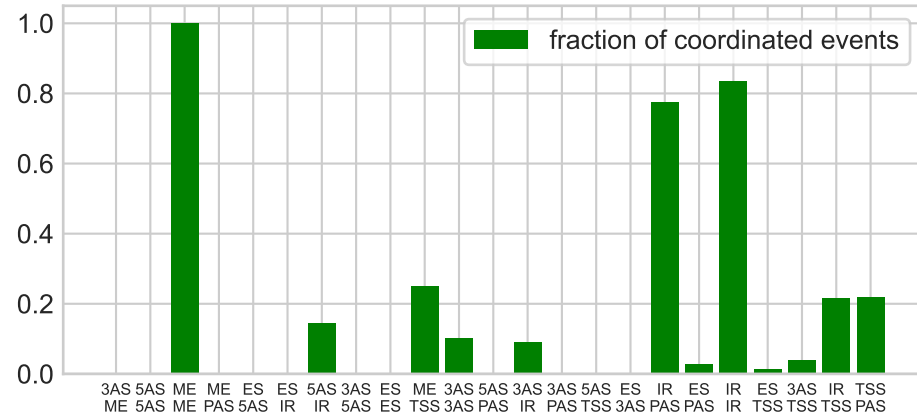

posterior vena cava

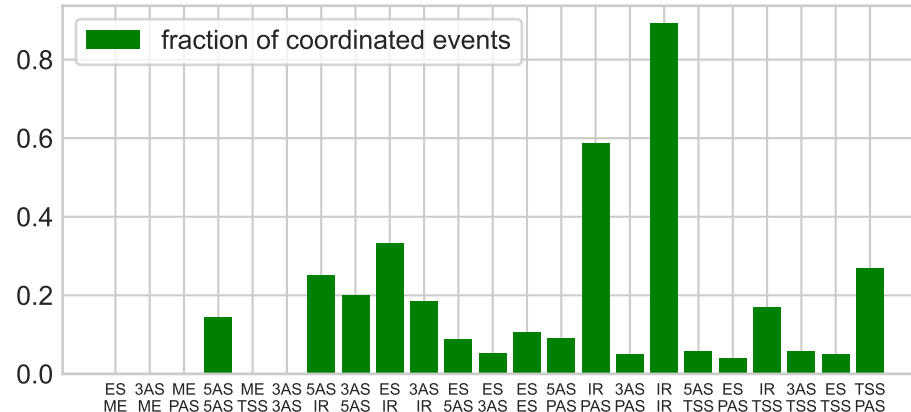

aorta

