mesenteric fat pad



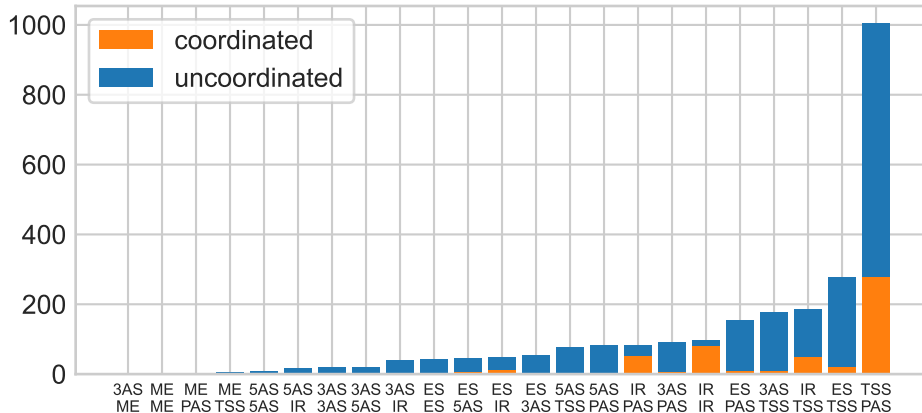

left colon



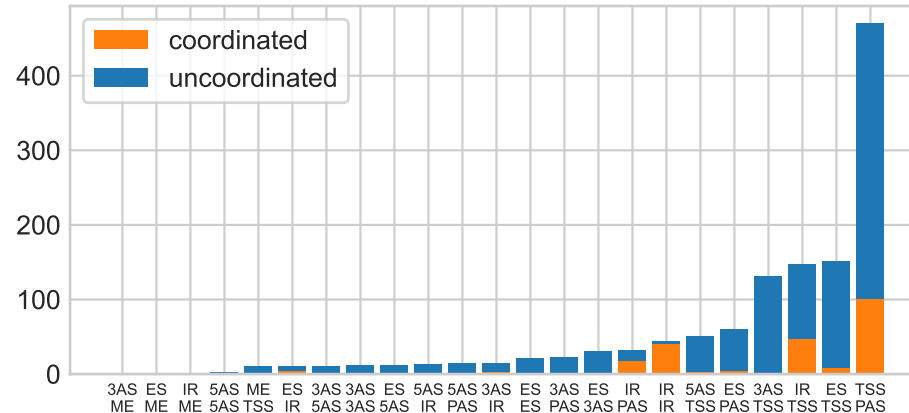

ovary



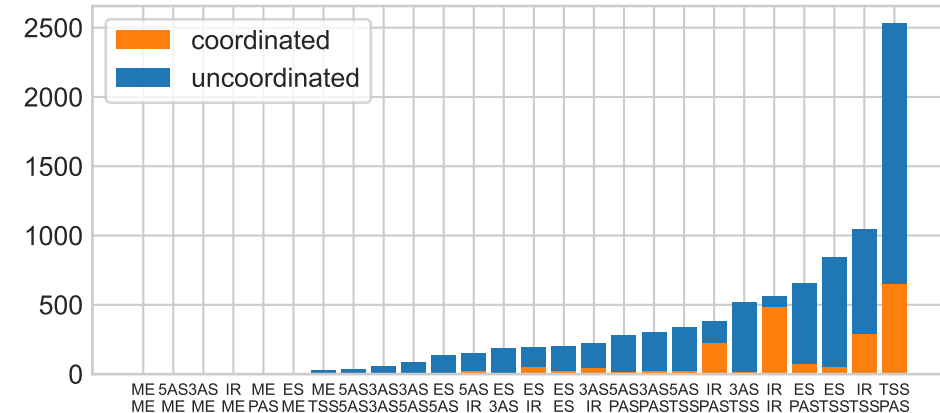

psoas muscle



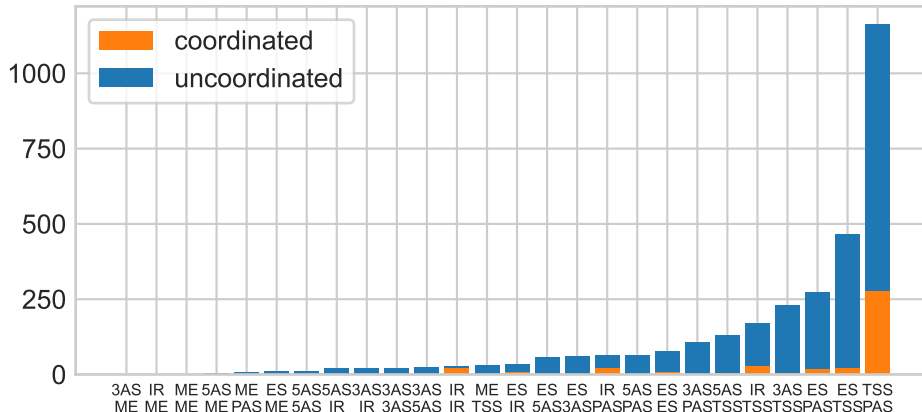

adrenal gland



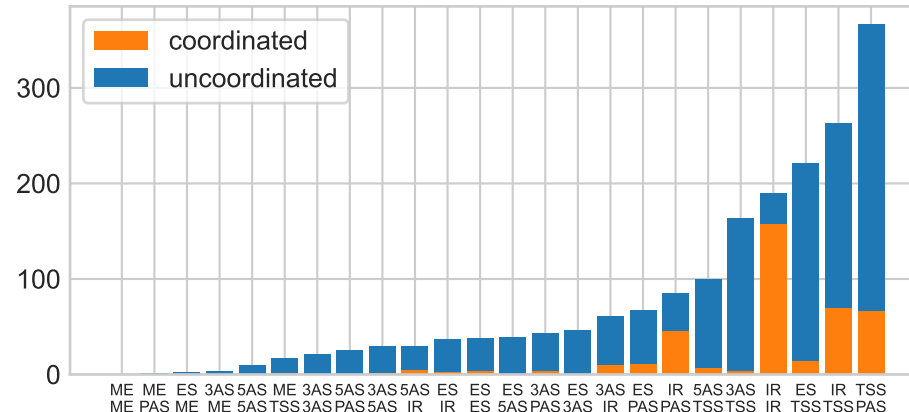

mucosa of descending colon



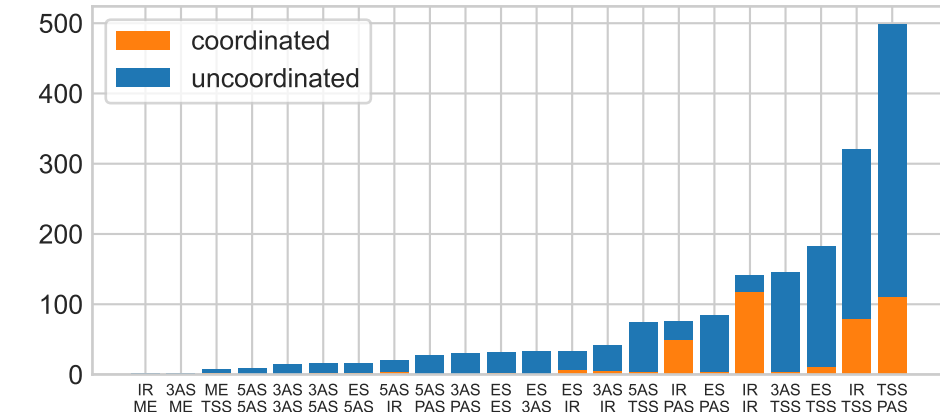

kidney



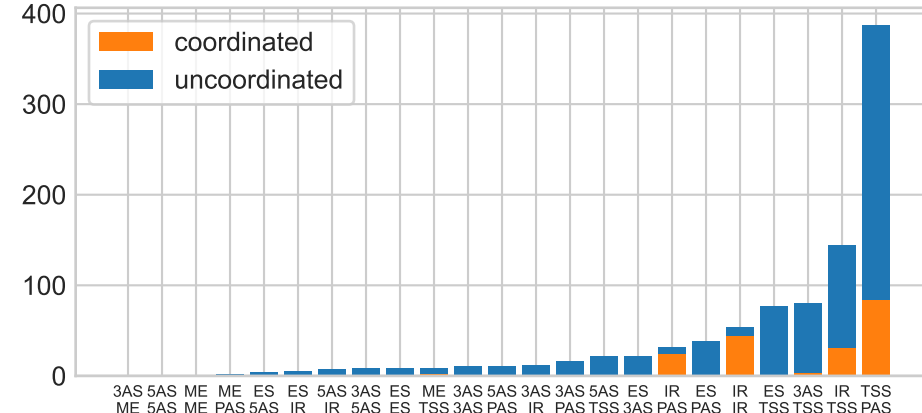

posterior vena cava



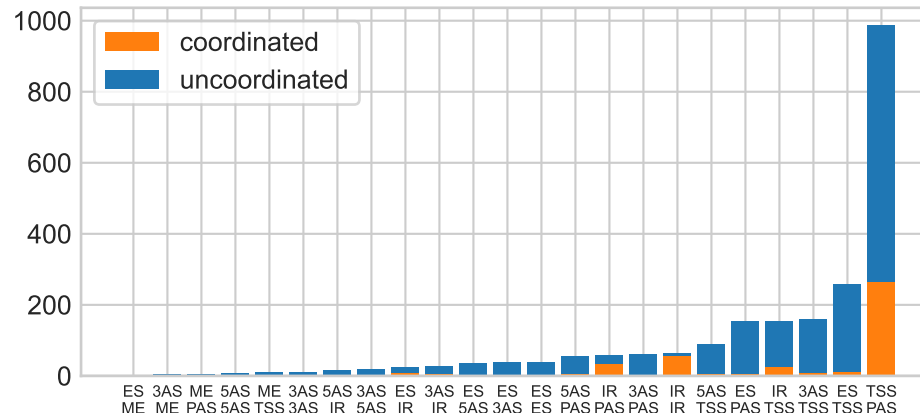

aorta

