

MEDVISION AI DIAGNOSTIC REPORT

Generated on: 2026-06-19 12:24:58

Patient & Scan Profile

Patient Name:	Rahul Mishra	Patient ID:	MED-685304
Date of Birth:	2000-01-01	Gender:	Male
Scan Type:	CHEST	Uploader:	MedVision System Administrator

Diagnostic Analysis Findings

Predicted Condition:	Lung Abnormality
Confidence Score:	95%
Severity Level:	MEDIUM
AI Explanation:	Well-defined solitary pulmonary nodule observed in the upper left lung quadrant. No active infiltrations or pleural effusions.
Doctor Notes:	No notes added.

Visual Attention Overlay (Grad-CAM)



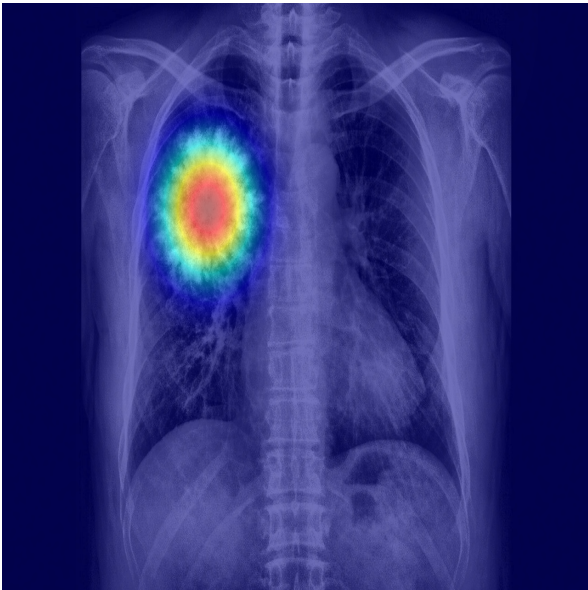

Attending Physician Signature

Reviewing Radiologist Signature