# Patient A CT Scan

## Liver Cancer Study (Lung and bone metastasis)



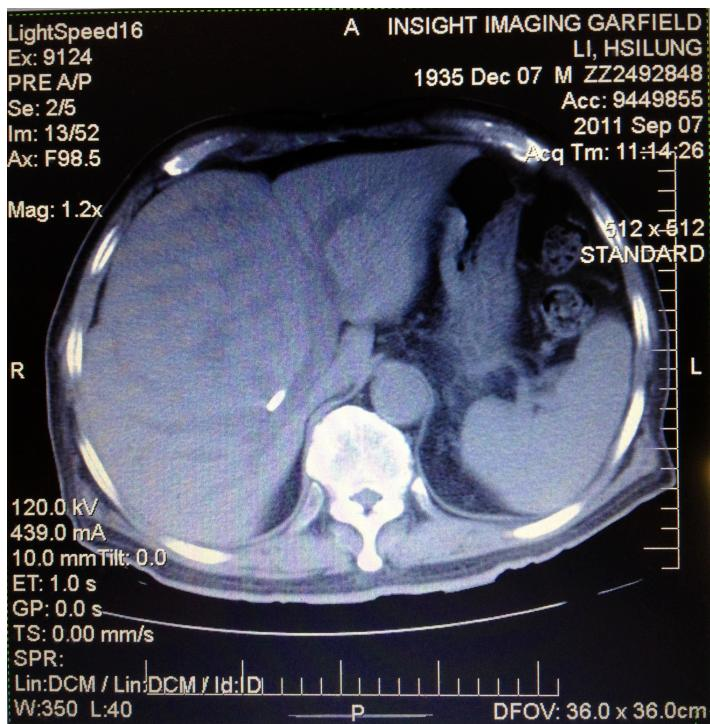

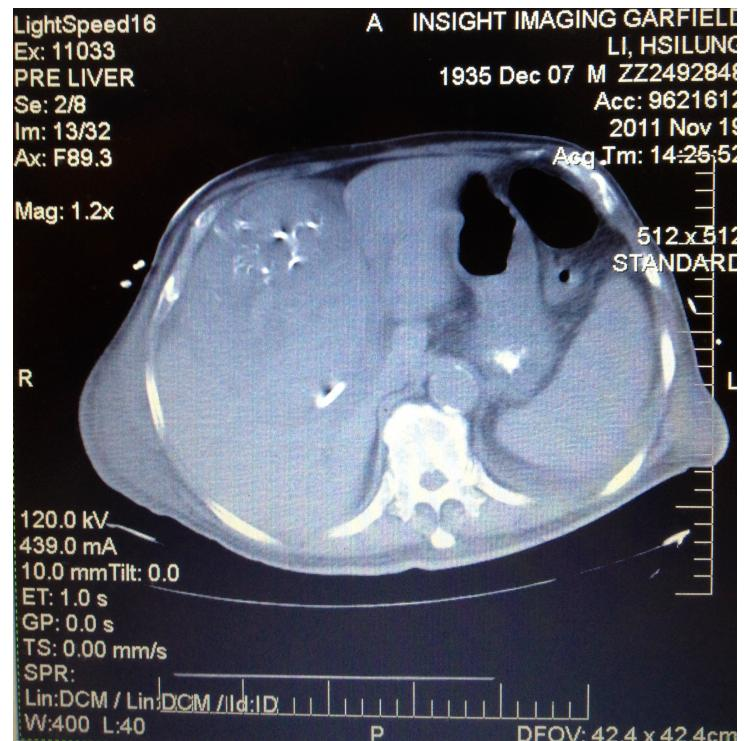

Before Treatment

tumor size 15 x 10 x 15 cm



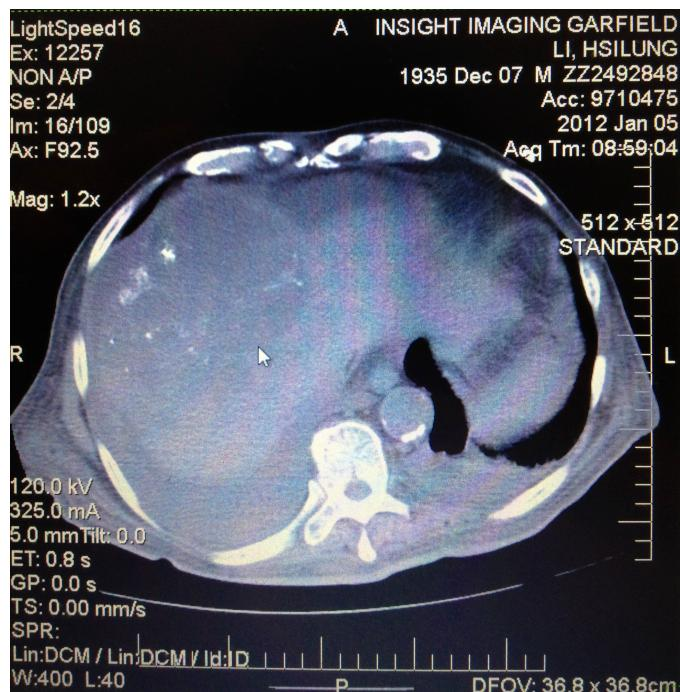

3 months into treatment

tumor continues to decreased in size

2 months into treatment

tumor became 12 x 10 x 13 cm



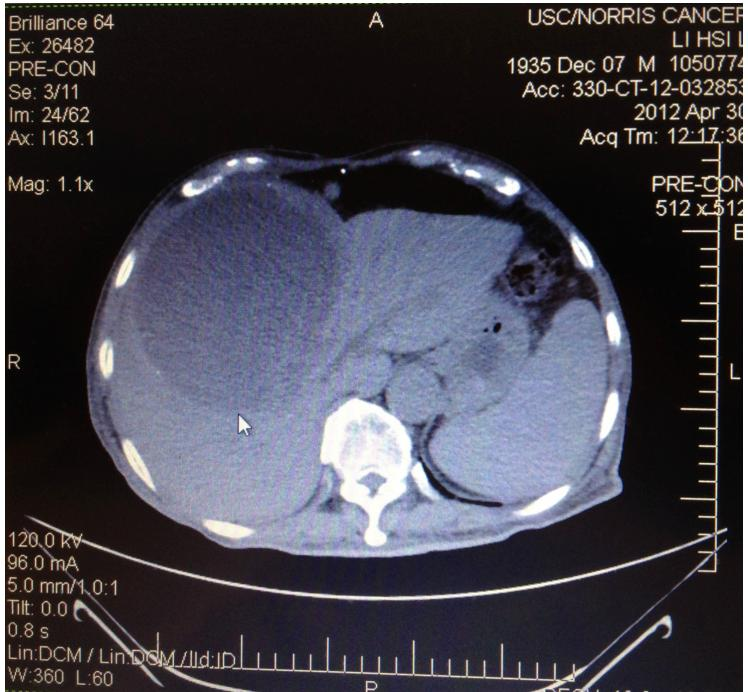

7 months into treatment

tumor is liquified, drained and removed