random lesion astrocytes (cyan outline): α SMA/vimentin only, normalised, common scale (magma)

MILD16



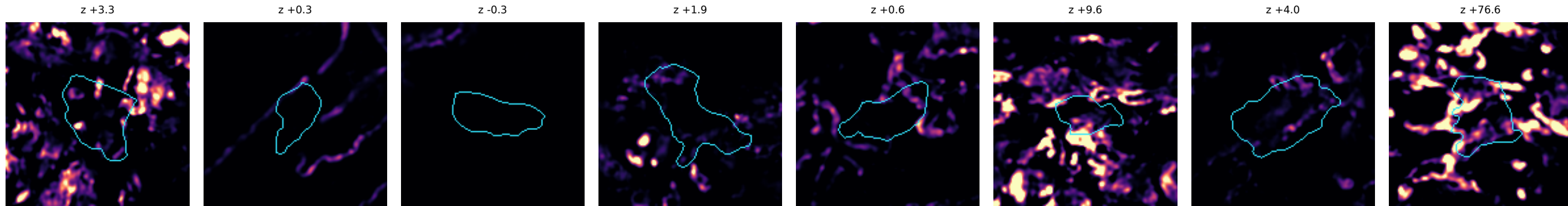

SEVERE16



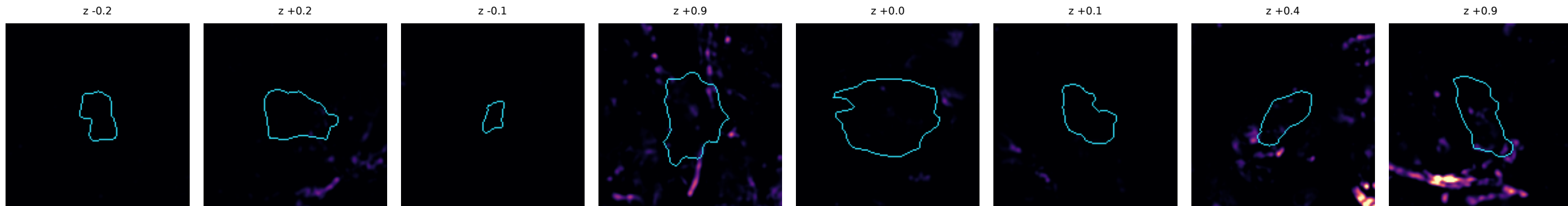

MONOPHASIC



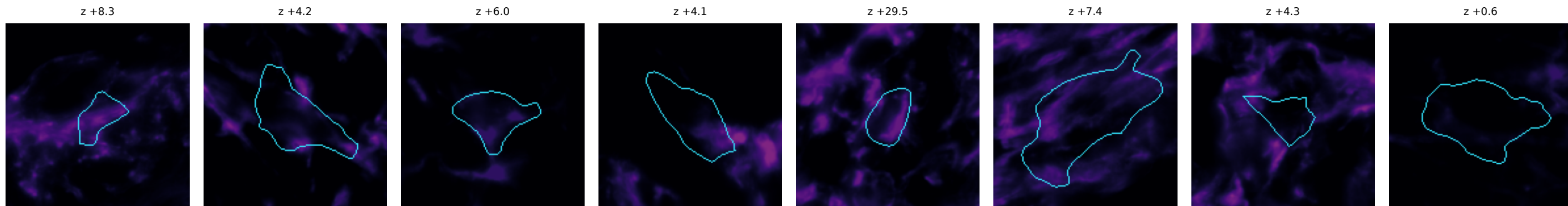

REMISSION1

