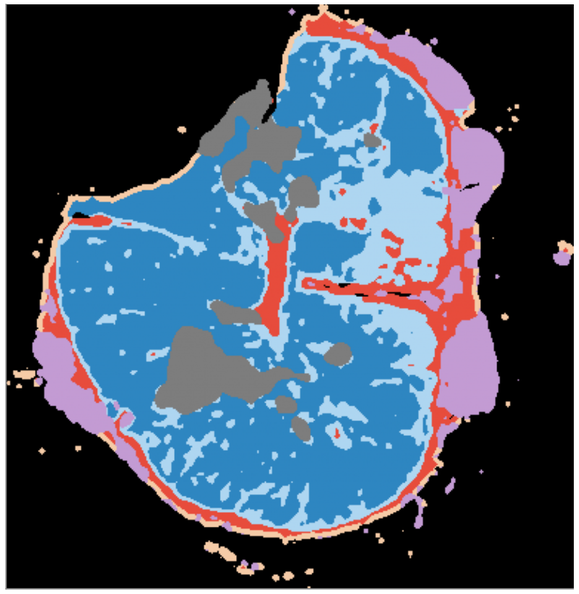
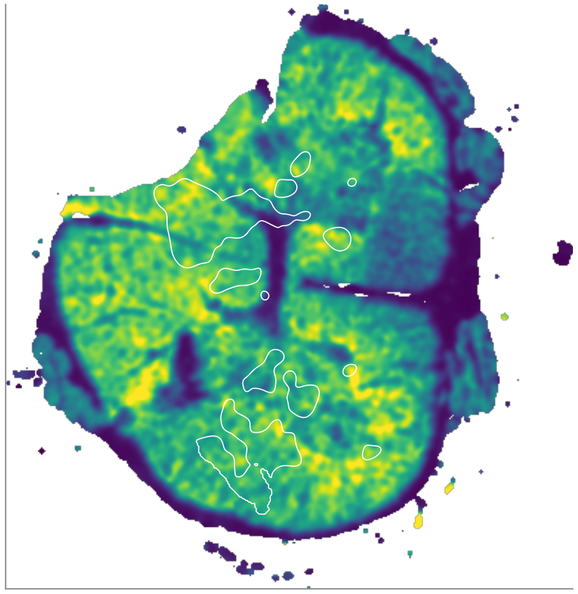
# S13-019: lesions from the RNA, and what the stains show there (25 µm bins)

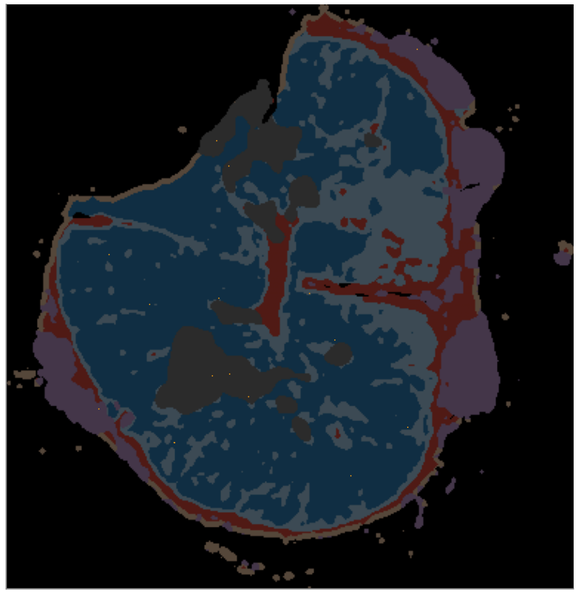
zones: WM myelinated (blue) / partial (light) / demyelinated (red), grey matter (grey), meninges & roots (violet), subpial rim (beige)



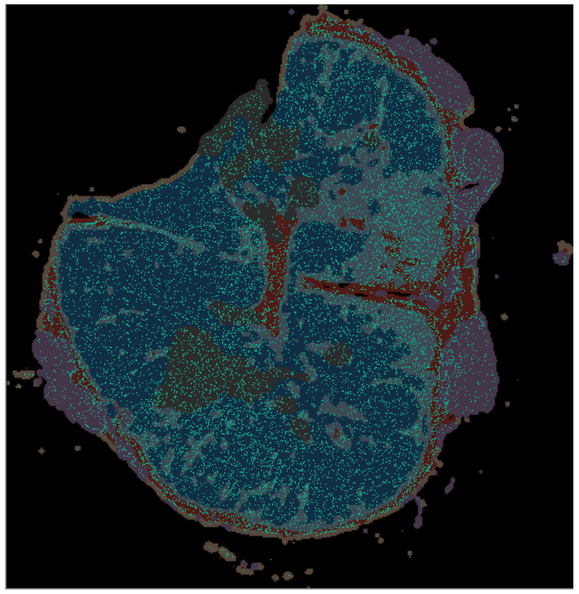
myelin RNA share ÷ section's myelinated WM; white contour = neuron share 0.05 (grey matter)



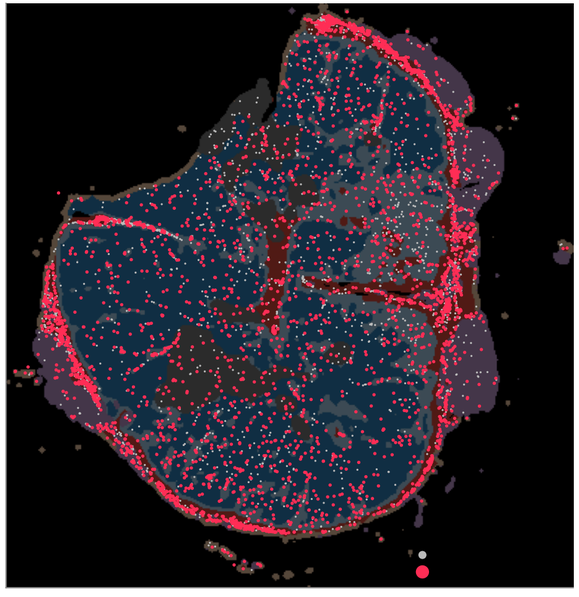
Myeloid (SPP1+ activated): 16



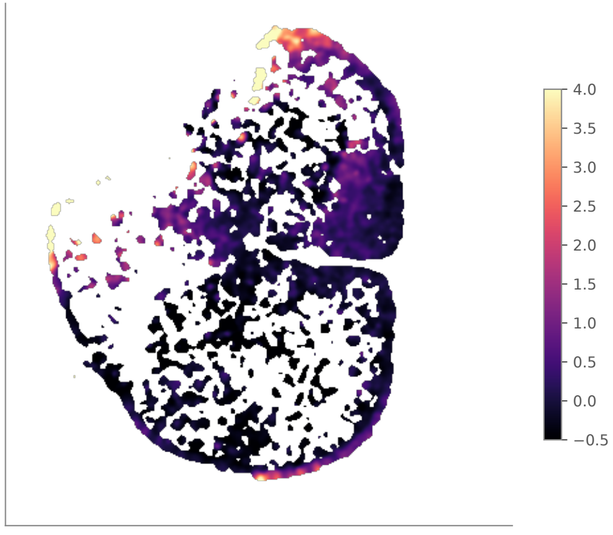
Myeloid: 19,801



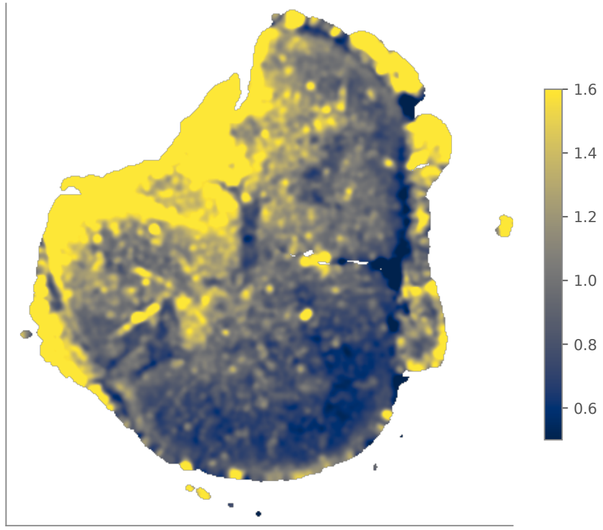
lymphocytes; CD45-bright in red



astrocyte vimentin (z within section)




ATP1A1 around cells (territory ÷ section median)




boundary-channel membrane contrast, all cells

