

# Ovarian Cyst Classification Report

Report Generated: 2025-11-23 16:30:50 UTC

## Patient Information

Patient Name:	Jecinta Aluoch	Gender:	Female
Patient ID:	3456	Date of Scan:	2025-11-23
Age:	56	Verification Score:	0.650

### Clinical Notes:

None just doing a checkup

## Classification Results

Predicted Class	P(Simple)	P(Complex)
Complex/Malignant Cyst	28.4%	71.6%

## Images

Original Ultrasound

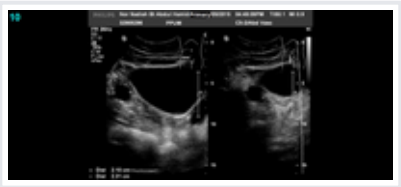

Explainability Visualization

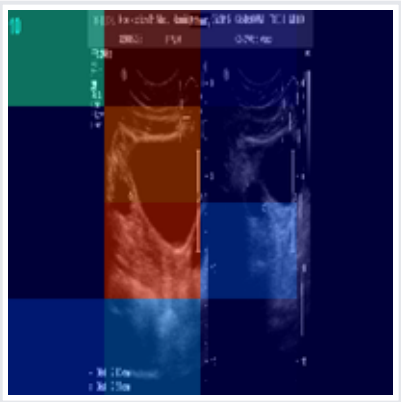

## Radiologist Annotation

---

**Radiologist:**

Dr. Cicily Mutheu

**Comments:**

The patient has a malignant cyst in their ovaries

**Severity:**

High

**Follow-up:**

The patient should immediately be started on malignant cyst treatment plan.

*Model Disclaimer: For clinical decision support only. Not a replacement for expert diagnosis.*

*Report Generated: 2025-11-23 16:30:50 UTC*

*Case Created: 2025-11-23 16:27:43 UTC*

*Clinician: Cicily Mutheu*