

12-Lead Electrocardiogram (ECG)

12导心电图

Patient: Lei Zhu (Clark) · Male · DOB 1992-06-23 | Exam date: 2026-04-01 | Southwest Hospital Health Management Center, Chongqing | Check-up ID: 8002262907

12-Lead ECG / 12导心电图

Diagnosis: Sinus arrhythmia (诊断: 窦性心律不齐)

Test	项目	Result	Reference	Unit	Flag
Rhythm	心律	Sinus / 窦性	-		
Ventricular rate	室率	78	60-100	bpm	
Atrial rate	房率	78	-	bpm	
P wave duration	P波时限	90	-	ms	
P-R interval	P-R间期	123	120-200	ms	
QRS duration	QRS时限	98	<120	ms	
QRS axis	QRS电轴	11	-30 to 90	deg	
QT / QTc	QT/QTc	340 / 389	-	ms	
RV5 + SV1	RV5+SV1	2.16	-	mV	

Sinus arrhythmia is a normal variant of the heart rhythm and is usually of no clinical concern.

The original examination image/waveform is appended on the following page(s). 原始检查图像/波形见后页。

English translation prepared for clinical reference (bilingual). Source: Southwest Hospital / Army Medical University First Affiliated Hospital, Chongqing, China — annual health check-up 2026-04-01. Values transcribed from the original Chinese report; if any discrepancy arises, the original report prevails.

陆军军医大学第一附属医院（西南医院）心电图报告

姓名: 朱雷
性别: 男
年龄: 33岁
科室: 体检中心

心率: 78 bpm
P-R间期: 123ms
QRS时限: 98 ms
QT/QTc: 340/389ms

心律: 窦性
申请单号: 43947882
P波时限: 90 ms
QRS电轴: 11°
RV5+SV1: 2.16mV

2026-04-01 08:10:07

25mm/s 10mm/mV



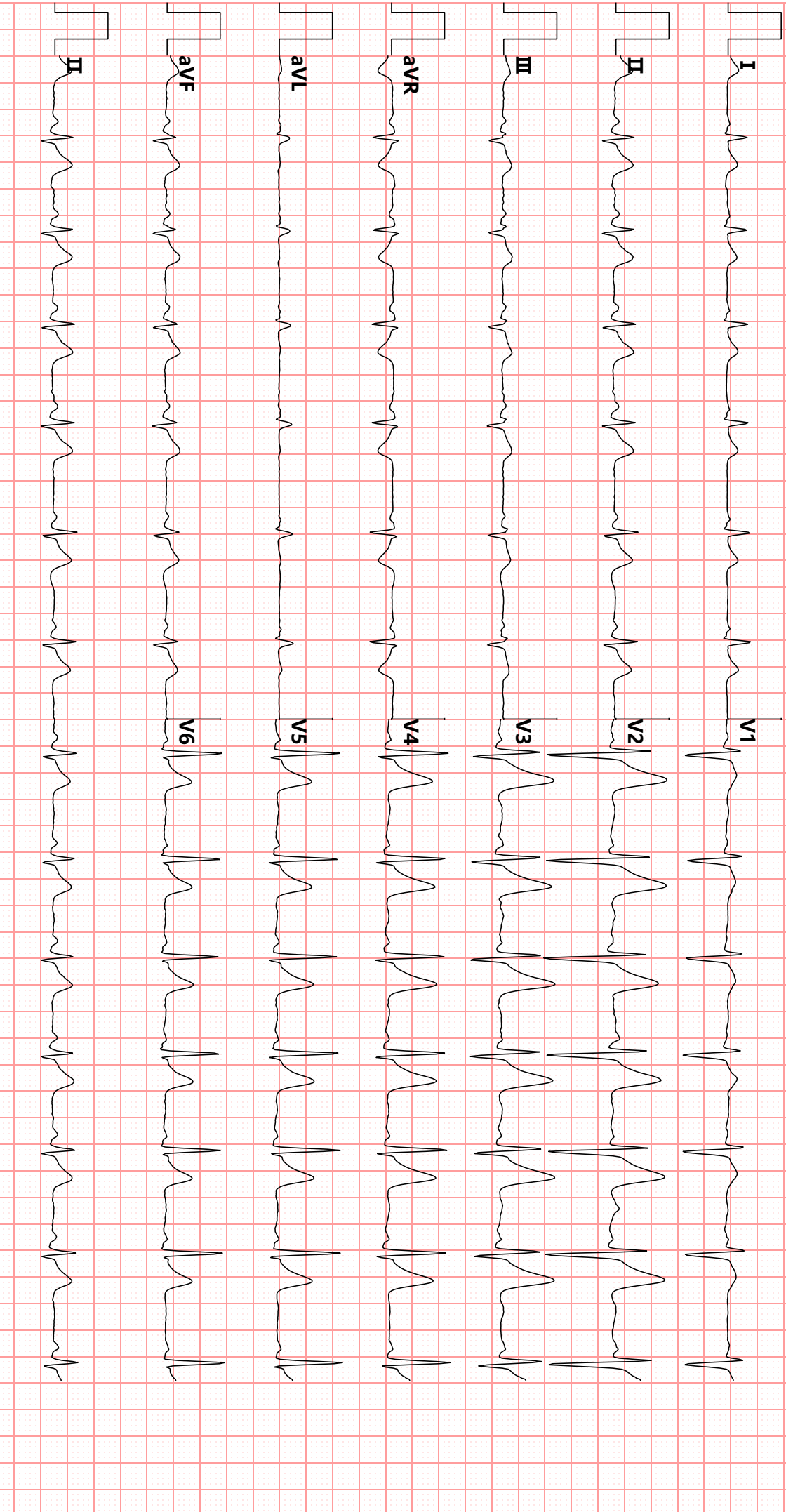

朱小英

朱小英