

Transcranial Doppler (TCD)

经颅多普勒

Patient: Lei Zhu (Clark) · Male · DOB 1992-06-23 | Exam date: 2026-04-01 | Southwest Hospital Health Management Center, Chongqing | Check-up ID: 8002262907

Transcranial Doppler (TCD) / 经颅多普勒

Impression / 印象

Pulsatility index normal. Flow velocities of the bilateral middle cerebral, internal carotid and posterior cerebral arteries and the vertebro-basilar arteries show no significant abnormality. Cerebral blood-flow study — no significant abnormality.

PI值正常，双侧大脑中动脉、双侧颈内动脉、双侧大脑后动脉、椎-基底动脉血流速度未见明显异常。脑血流图未见明显异常。

The original examination image/waveform is appended on the following page(s). 原始检查图像/波形见后页。

English translation prepared for clinical reference (bilingual). Source: Southwest Hospital / Army Medical University First Affiliated Hospital, Chongqing, China — annual health check-up 2026-04-01. Values transcribed from the original Chinese report; if any discrepancy arises, the original report prevails.

陆军军医大学第一附属医院（西南医院）

彩色经颅多普勒检查报告单

姓名：朱雷

性别：男

年龄：33 岁

ID 号：8002262907

LMCA 52mm(深度) PW 1.6MHz



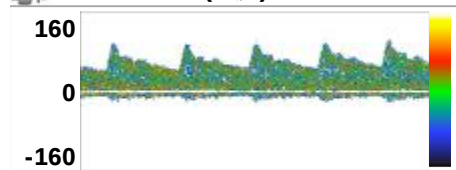

Vs:105.3 Vd:49.5 Vm:68.1
PI:0.82 RI:0.53 S/D:2.13

LTICA 62mm(深度) PW 1.6MHz



Vs:106.3 Vd:45.9 Vm:66.0
PI:0.92 RI:0.57 S/D:2.32

LPCA1 70mm(深度) PW 1.6MHz



Vs:39.7 Vd:17.3 Vm:24.8
PI:0.90 RI:0.56 S/D:2.29

RMCA 52mm(深度) PW 1.6MHz



Vs:87.0 Vd:39.1 Vm:55.1
PI:0.87 RI:0.55 S/D:2.23

RTICA 62mm(深度) PW 1.6MHz



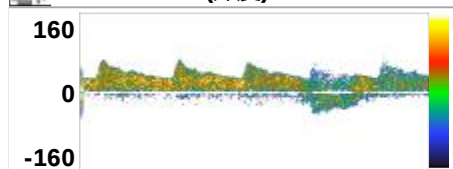

Vs:82.9 Vd:35.4 Vm:51.2
PI:0.93 RI:0.57 S/D:2.34

RPCA1 70mm(深度) PW 1.6MHz



Vs:41.0 Vd:18.2 Vm:25.8
PI:0.88 RI:0.56 S/D:2.25

BA 70mm(深度) PW 1.6MHz



Vs:38.7 Vd:18.4 Vm:25.1
PI:0.81 RI:0.53 S/D:2.11

LVA 60mm(深度) PW 1.6MHz



Vs:41.4 Vd:19.2 Vm:26.6
PI:0.84 RI:0.54 S/D:2.16

RVA 60mm(深度) PW 1.6MHz



Vs:37.9 Vd:19.2 Vm:25.4
PI:0.74 RI:0.49 S/D:1.98

【检查所见】：

PI值正常，双侧大脑中动脉，双侧颈内动脉，双侧大脑后动脉，椎-基底动脉血流速度未见明显异常。

【印象】：

脑血流图未见明显异常。

操作者：赵端

此报告仅供临床参考

检查日期：2026-04-01