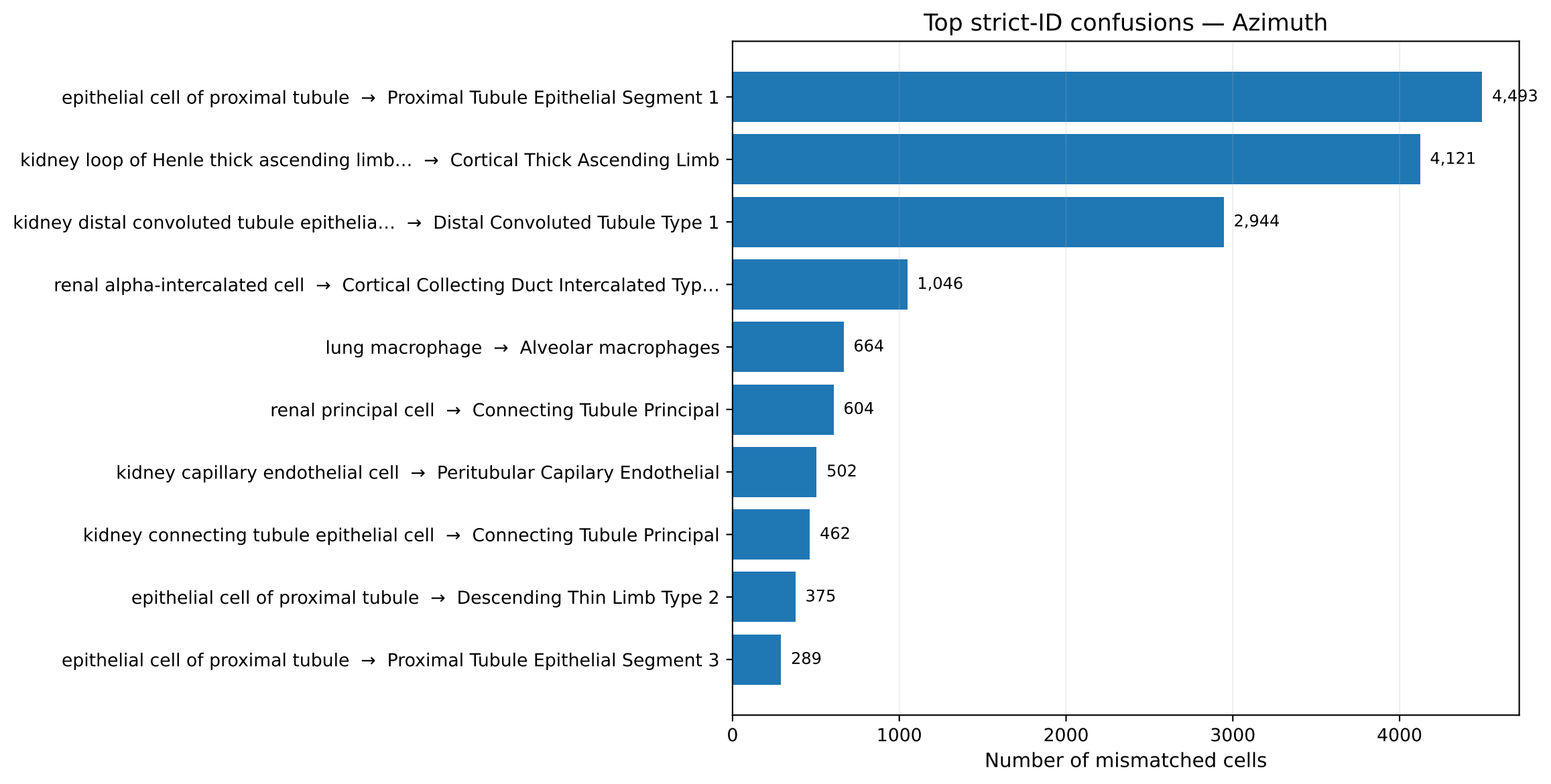
Top strict-ID confusions — Azimuth
epithelial cell of proximal tubule → Proximal Tubule Epithelial Segment 1
4,493
kidney loop of Henle thick ascending limb… → Cortical Thick Ascending Limb
4,121
kidney distal convoluted tubule epithelia… → Distal Convoluted Tubule Type 1
2,944
renal alpha-intercalated cell → Cortical Collecting Duct Intercalated Typ…
1,046
lung macrophage → Alveolar macrophages
664
renal principal cell → Connecting Tubule Principal
604
kidney capillary endothelial cell → Peritubular Capilary Endothelial
502
kidney connecting tubule epithelial cell → Connecting Tubule Principal
462
epithelial cell of proximal tubule → Descending Thin Limb Type 2
375
epithelial cell of proximal tubule → Proximal Tubule Epithelial Segment 3
289
0
1000
2000
3000
4000
Number of mismatched cells