K-Thyro therapeutic axes are related but not collapsed into one signal

TCGA patients



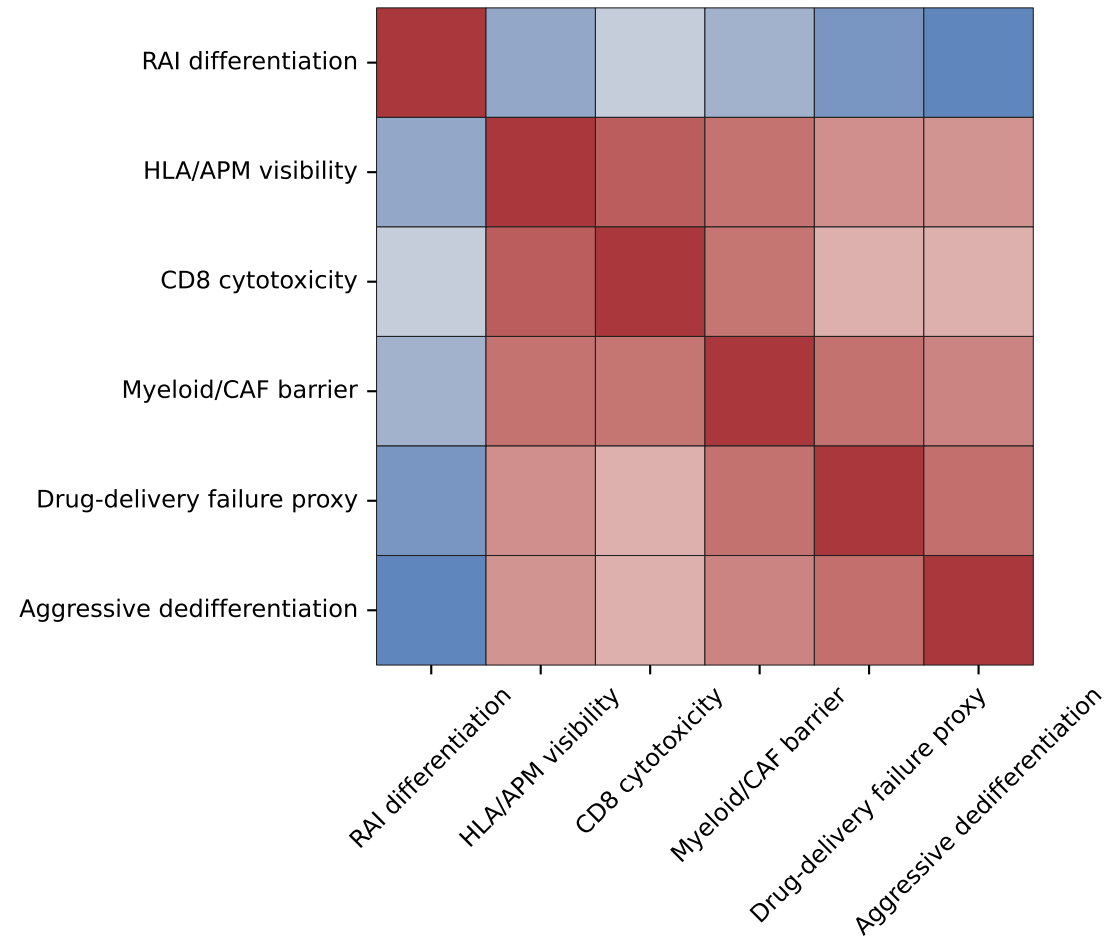

External bulk



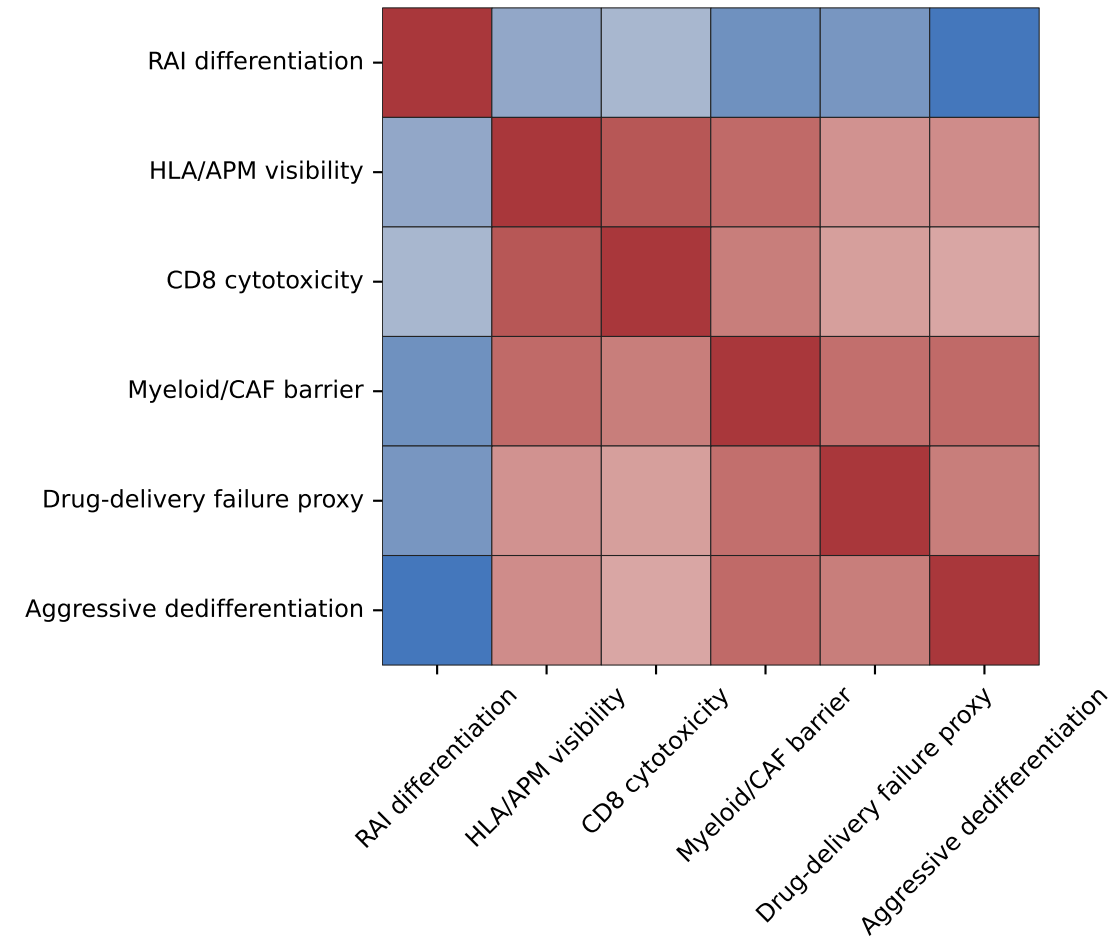

Spatial slide median

