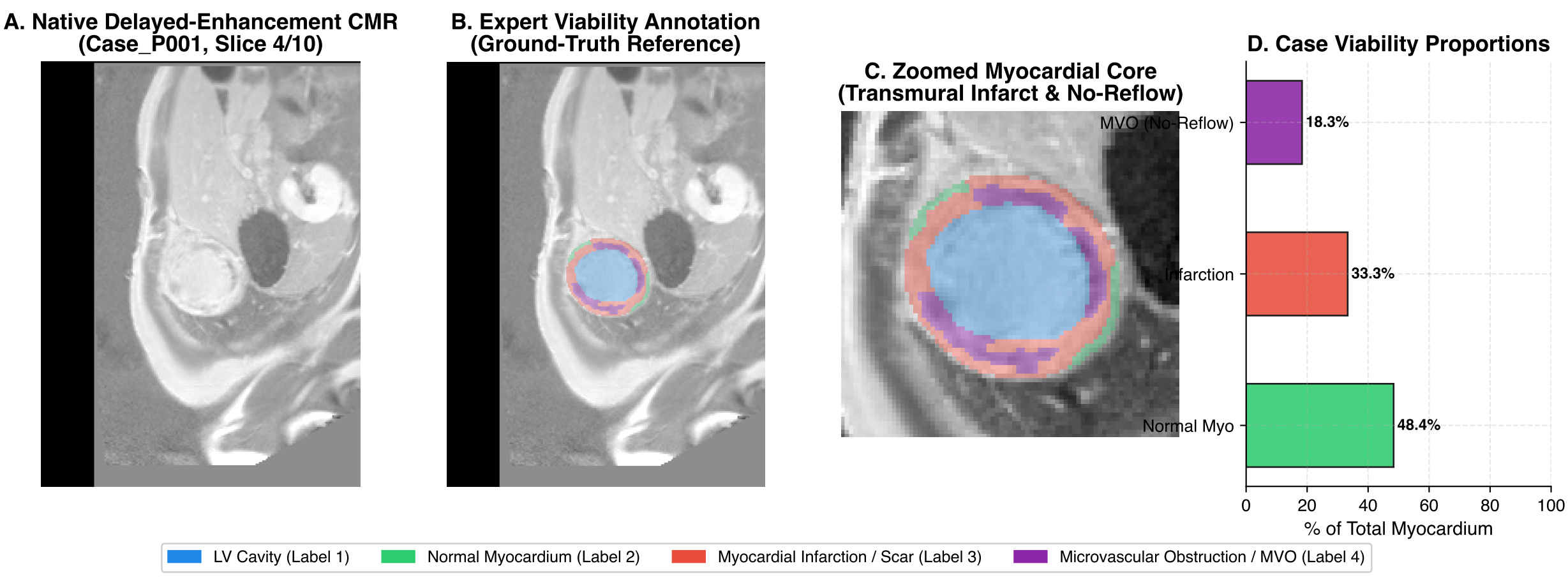


Figure 1: Representative delayed-enhancement CMR in acute myocardial infarction (Case_P001, Age: 32.0, Sex: M).
Expert segmentation delineates LV cavity (blue), normal viable myocardium (green), hyperenhanced infarct scar (red), and central no-reflow core (purple).