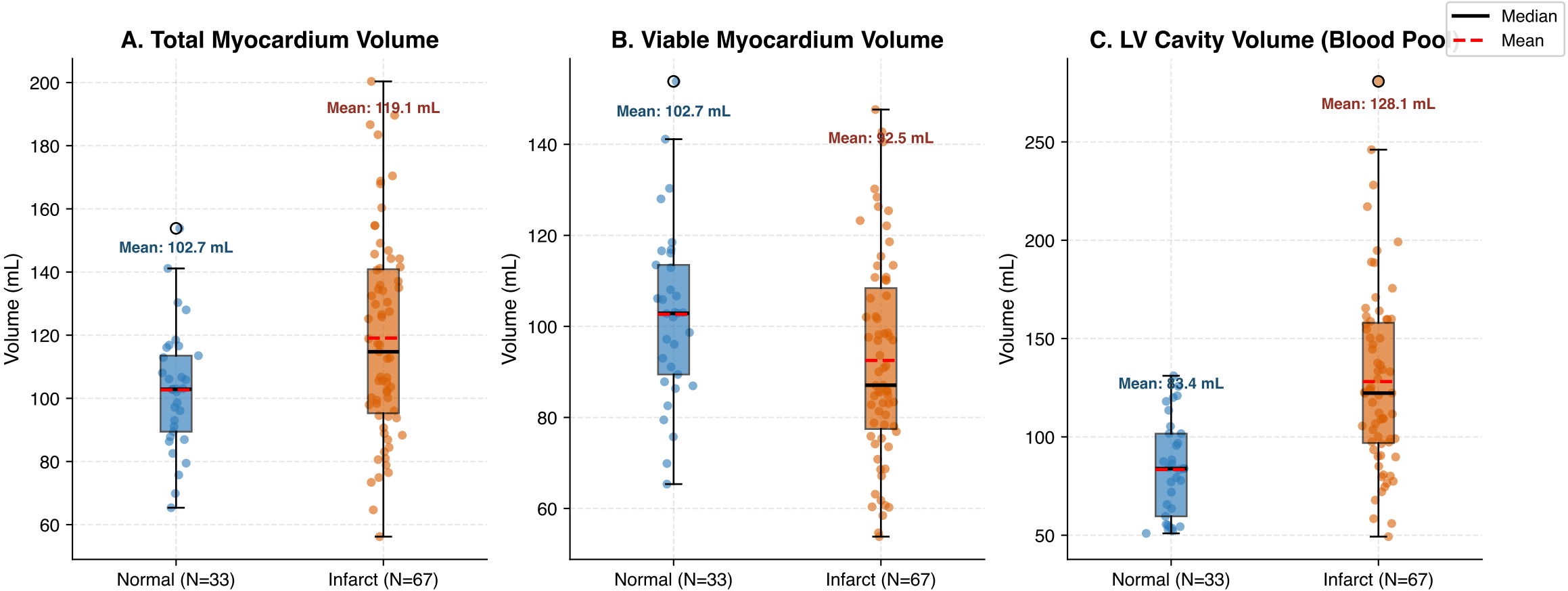

Figure 2: Comparison of physical tissue compartment volumes between Normal controls (N=33) and Pathological Infarct cohort (N=67).
Pathological cases display ventricular remodeling with increased total myocardial volume (119.1 vs. 102.7 mL) and LV chamber dilation (119.5 vs. 88.0 mL).