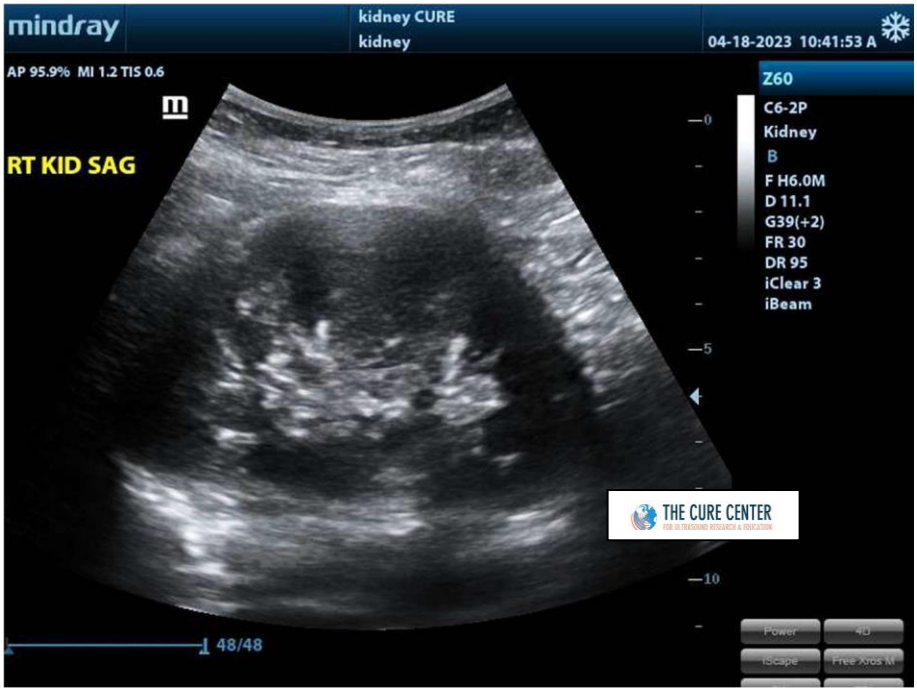
THE CURE CENTER
FOR ULTRASOUND RESEARCH & EDUCATION

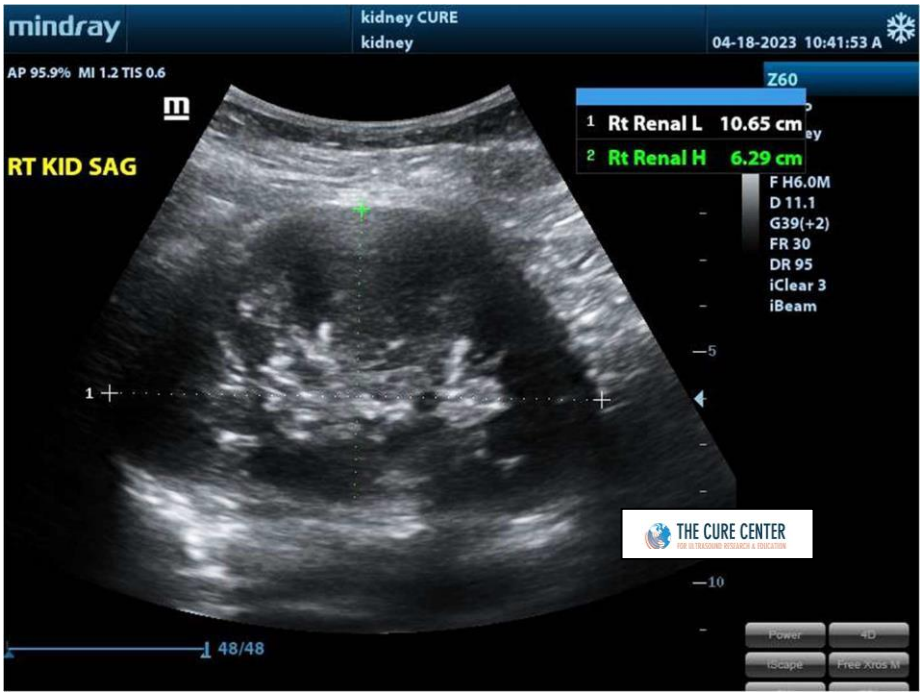
Kidney Protocol

Right Kidney Sagittal:

1. RT KD SAG – Mid View Grayscale



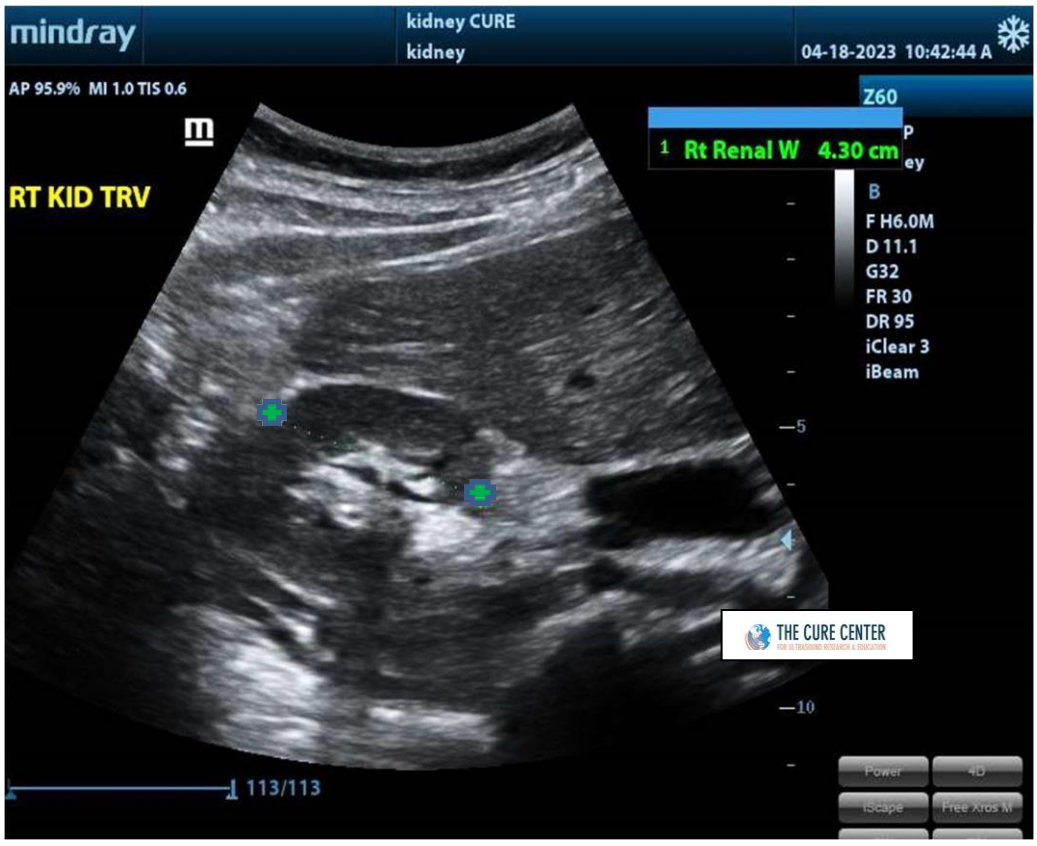
2. RT KD SAG – Mid View w/ Measurements



3. RT KD TRV – Mid Pole



4. RT KD TRV – Mid Pole w/ Measurement

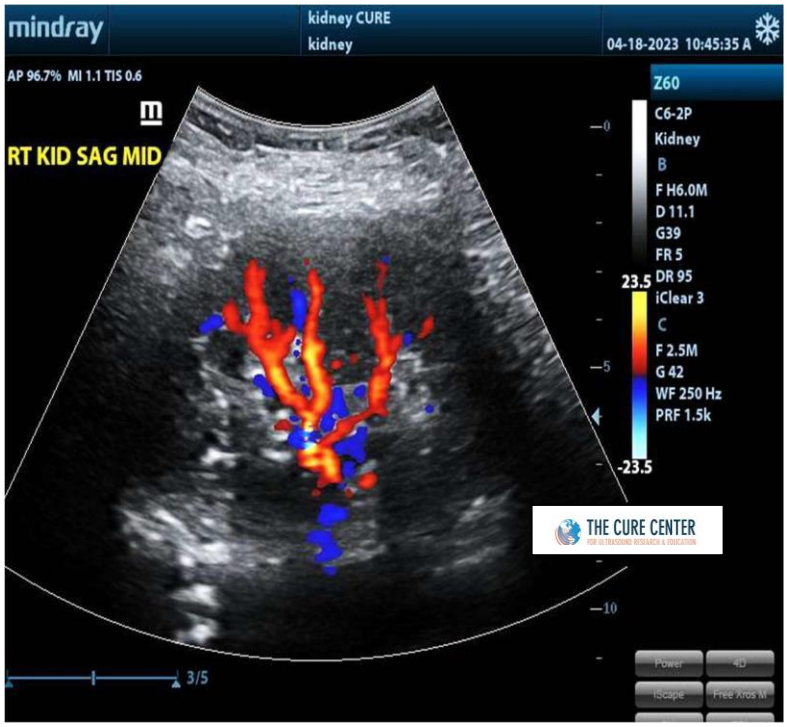


5. RT KD SAG – Lateral Views





6. RT KD SAG- Mid View w/ Color Doppler





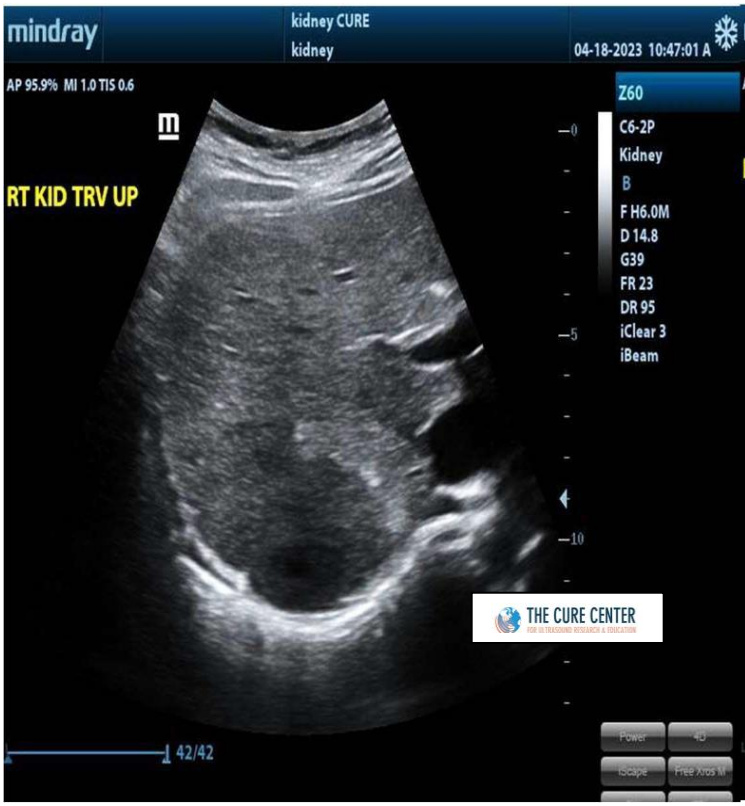
7. RT KD SAG – Medial View





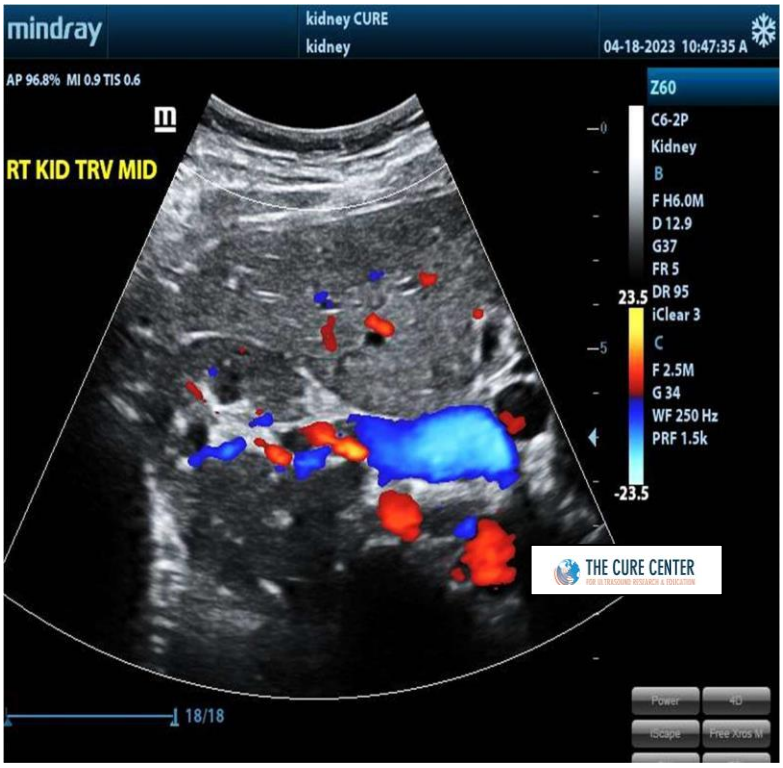
Right Kidney Transverse:

8. RT KD TRV – Upper Pole/ Liver





9. RT KD TRV – Mid Pole w/ and w/o Color Doppler





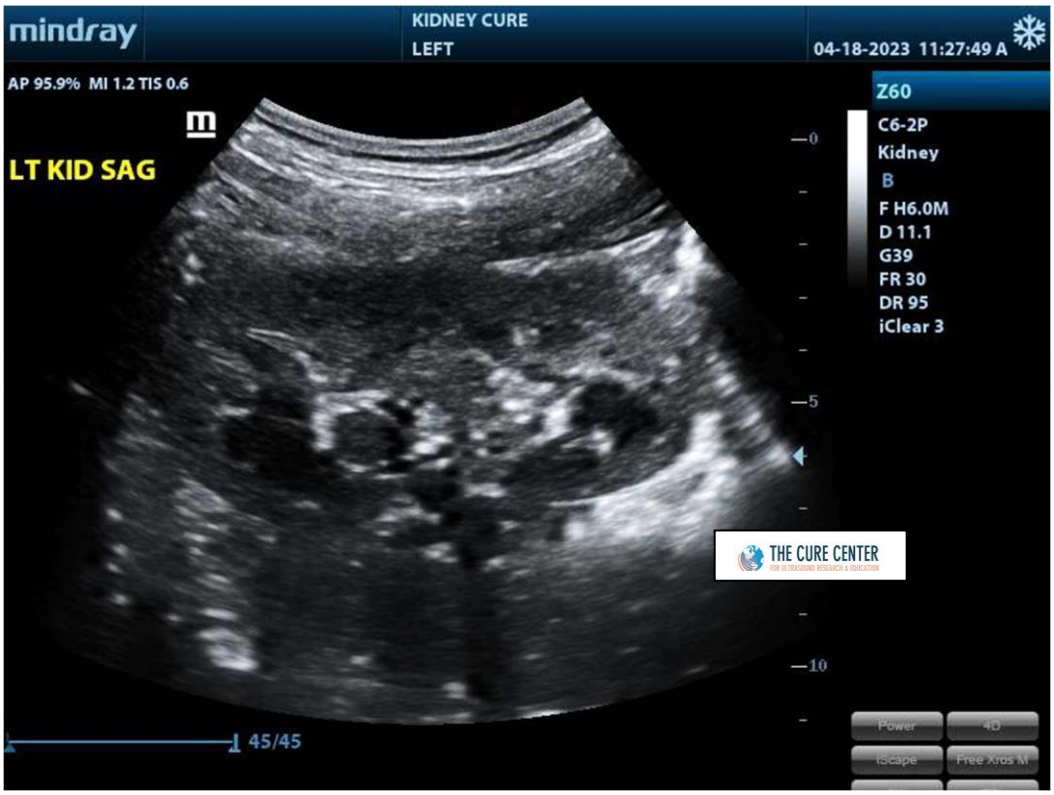
10. RT KD TRV – Lower Pole



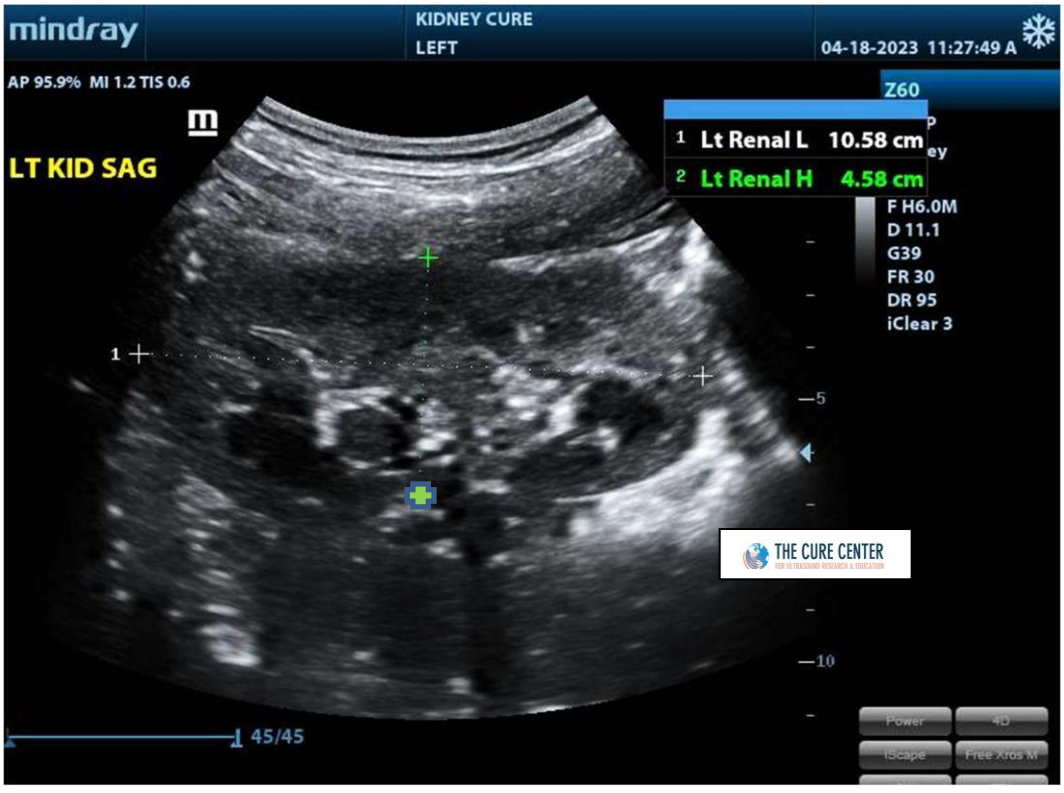


Left Kidney Sagittal:

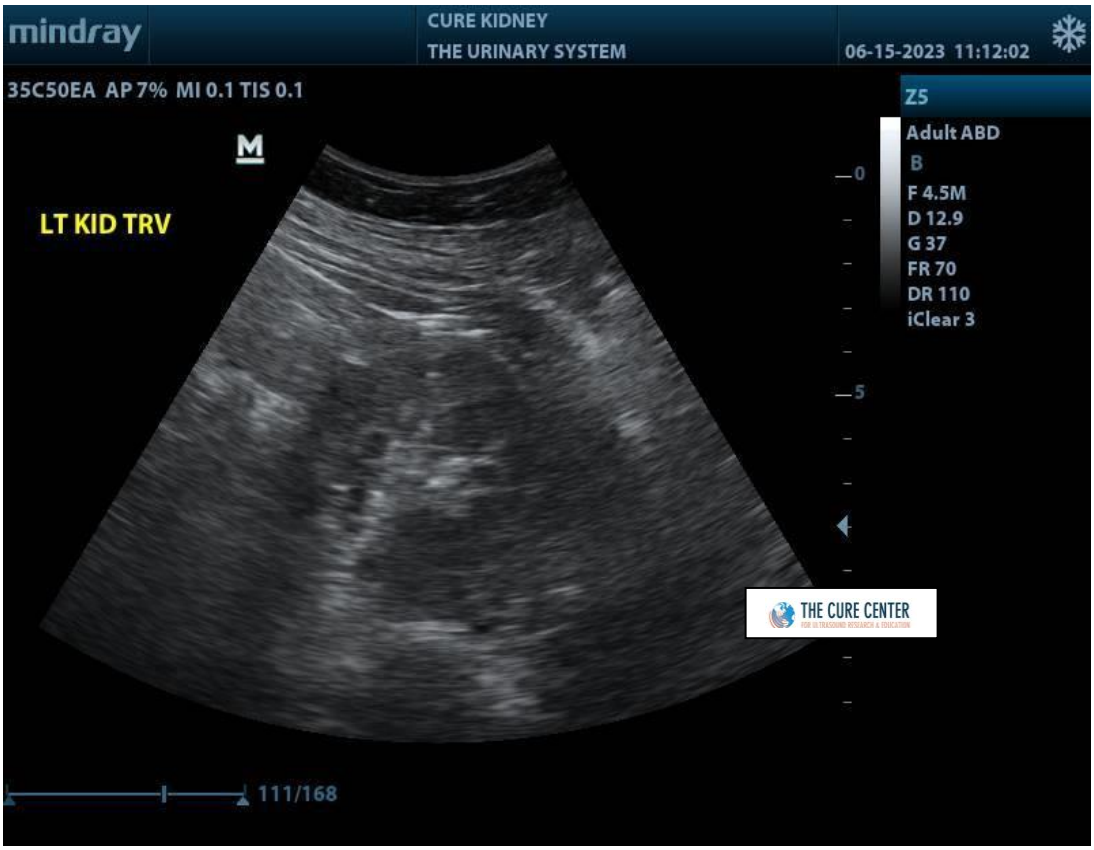
11. LT KD SAG – Mid View Grayscale



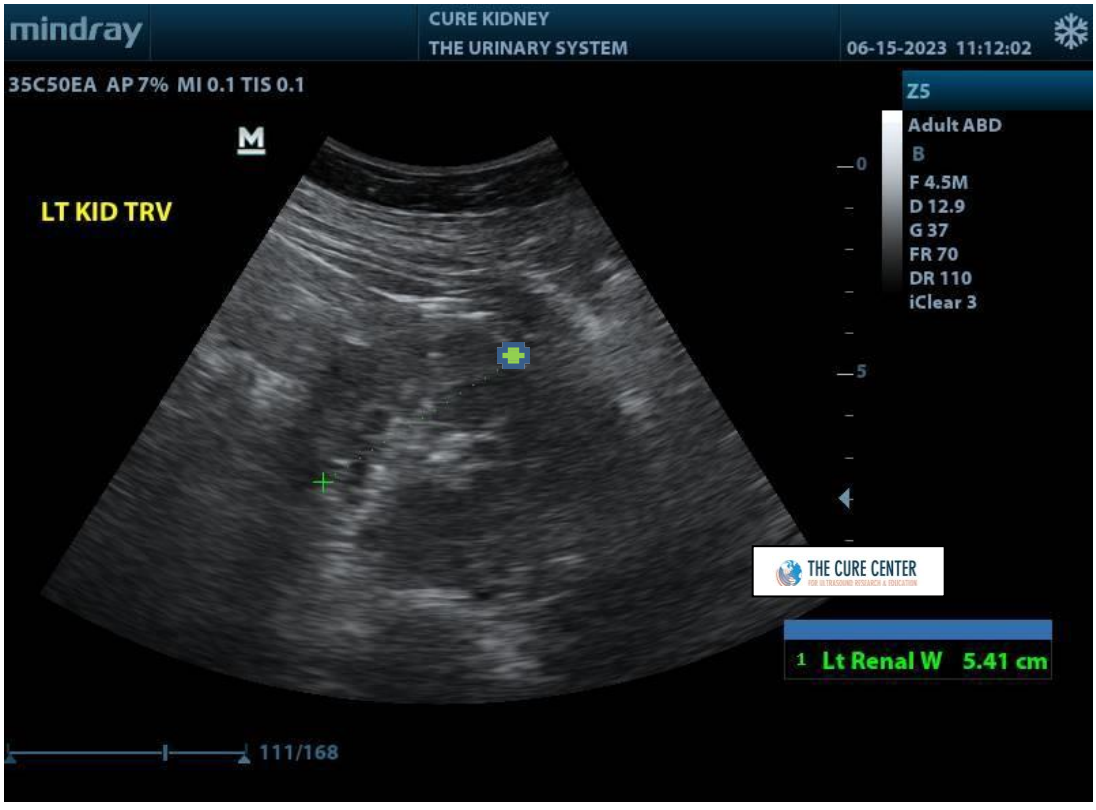
12. LT KD SAG – Mid View w/ Measurements



13. LT KD TRV– Mid View Grayscale



14. LT KD TRV – Mid View w/ Measurements

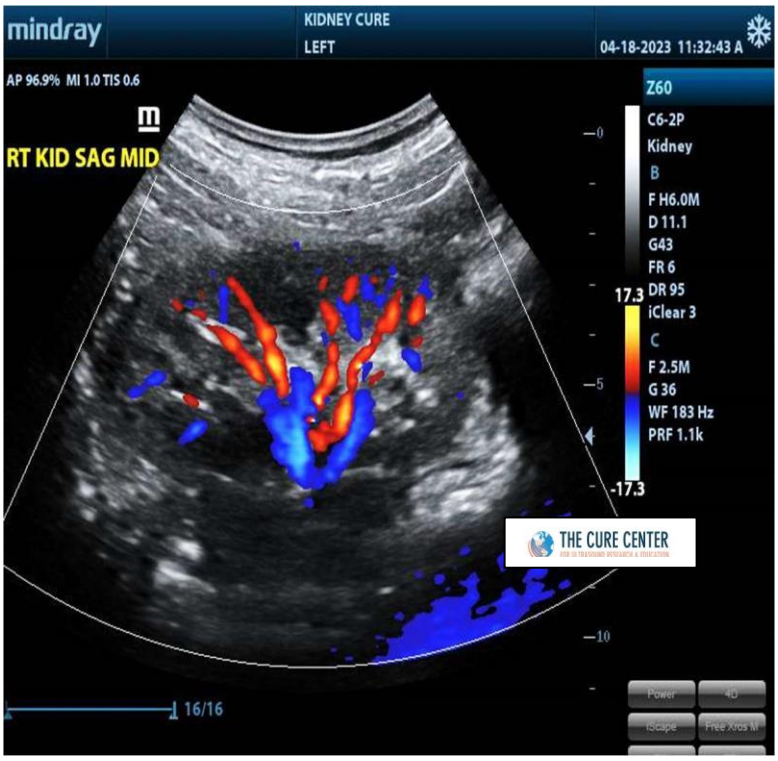


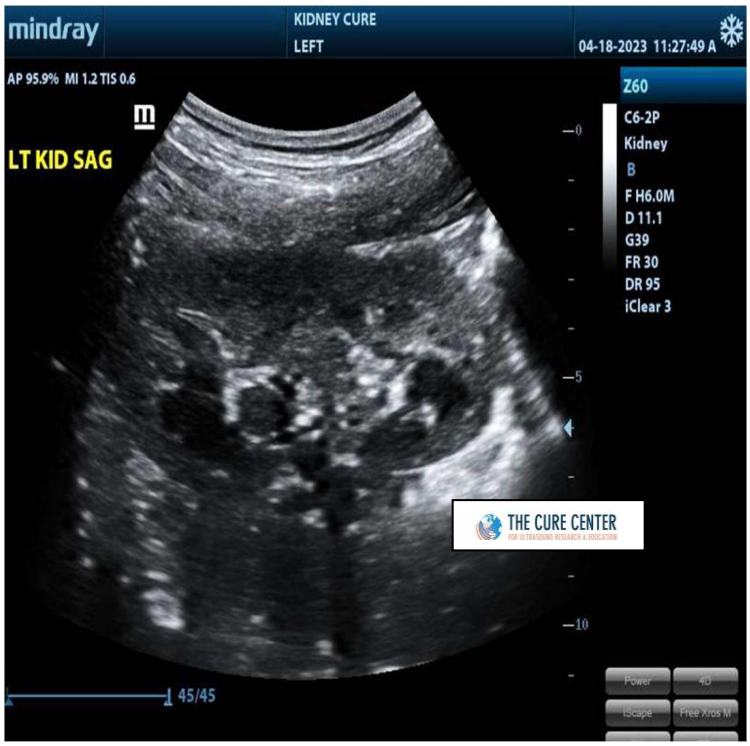
15. LT KD SAG – Lateral View





16. LT KD SAG – Mid View w/ and w/o Color Doppler





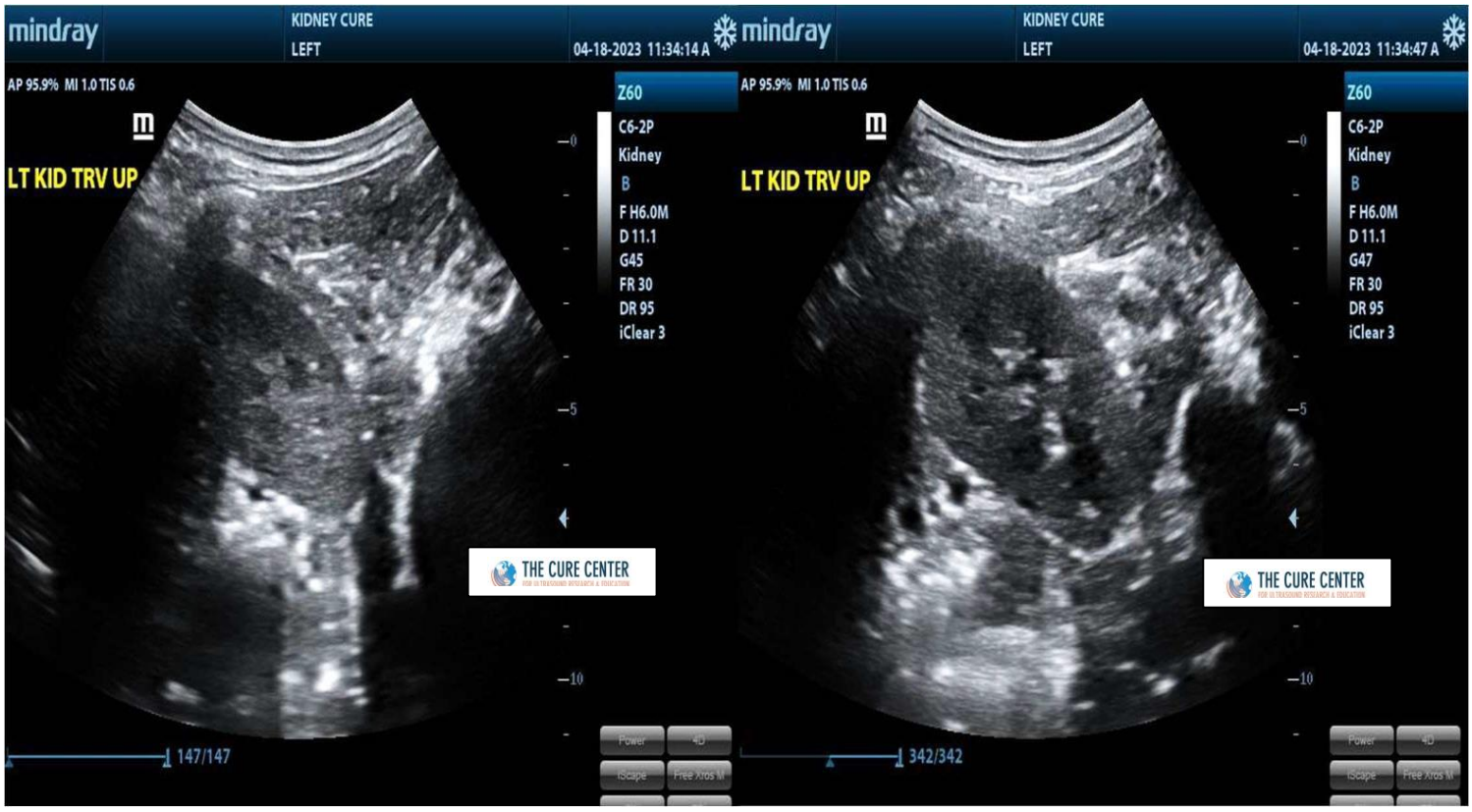
15. LT KD SAG -- Medial View



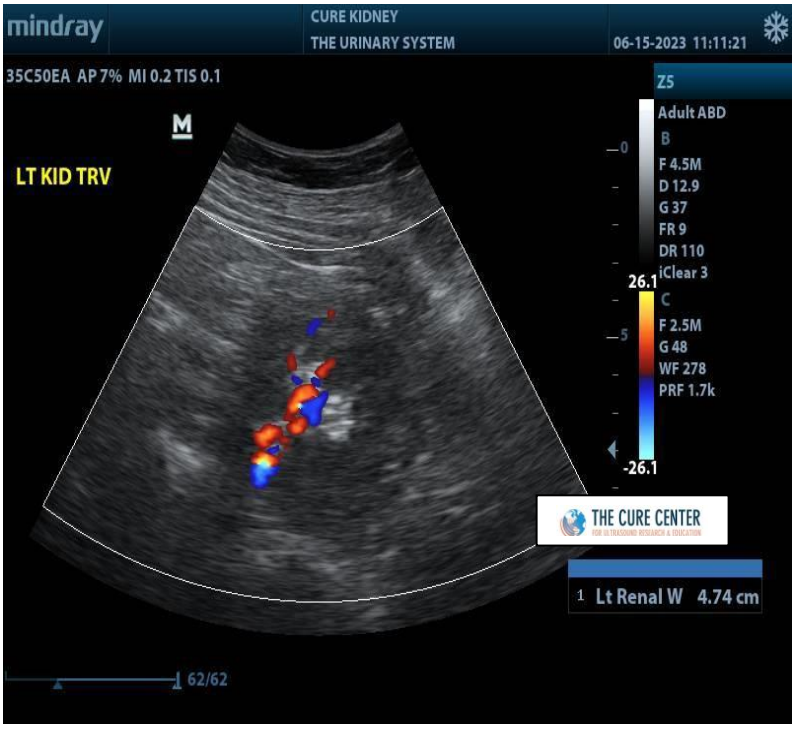


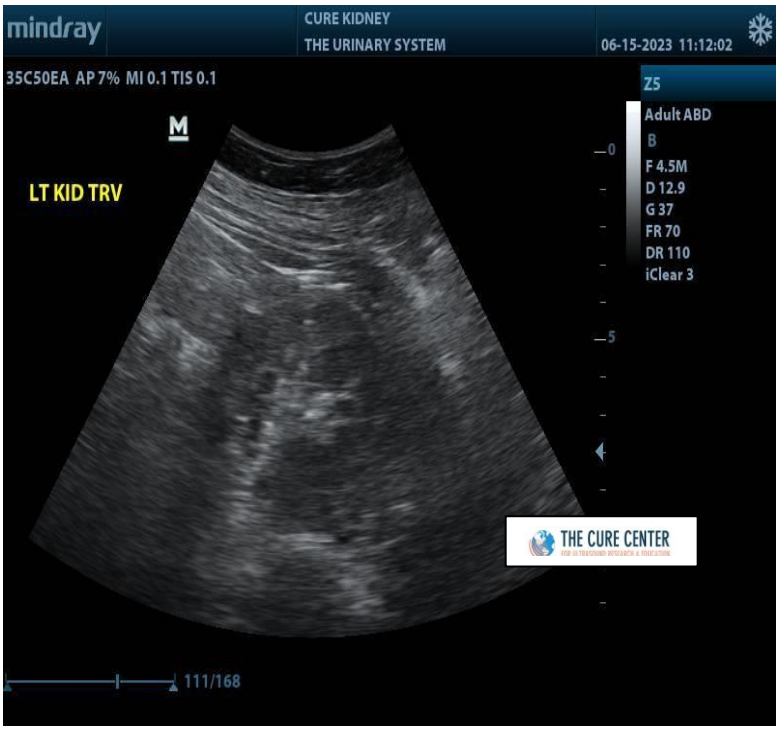
Left Kidney Transverse:

16. LT KD TRV – Upper Pole (some of the spleen might be seen in here)



17. LT KD TRV – Mid Pole w/ and w/o Color Doppler





18. LT KD TRV – Lower Pole



