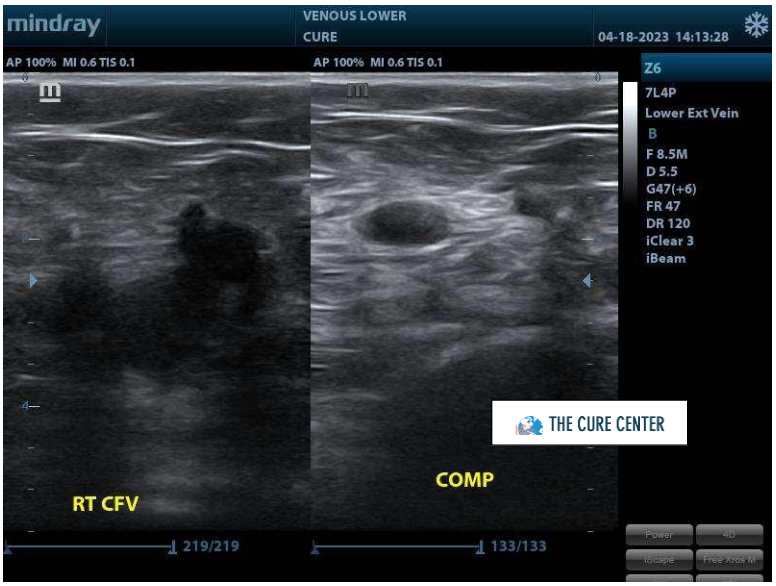
THE CURE CENTER
FOR ULTRASOUND RESEARCH & EDUCATION

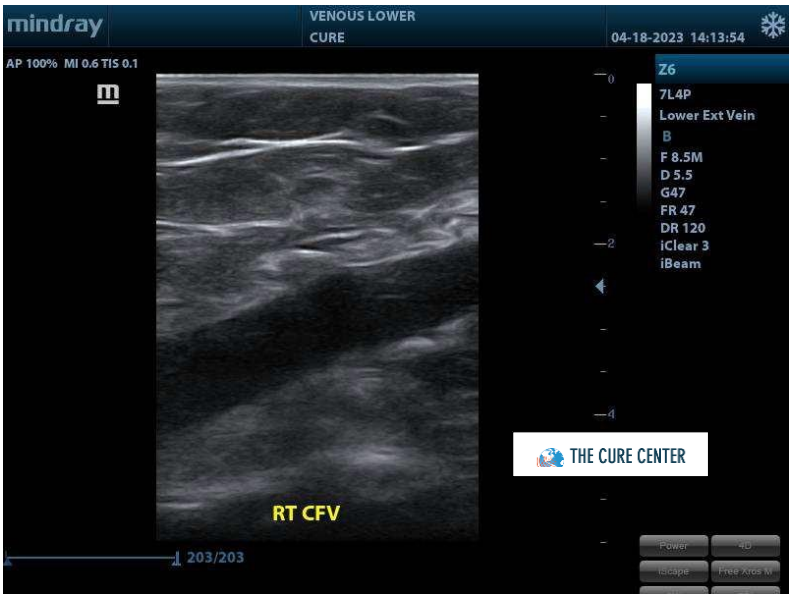
Lower Extremity Venous Duplex Protocol

Right Leg:

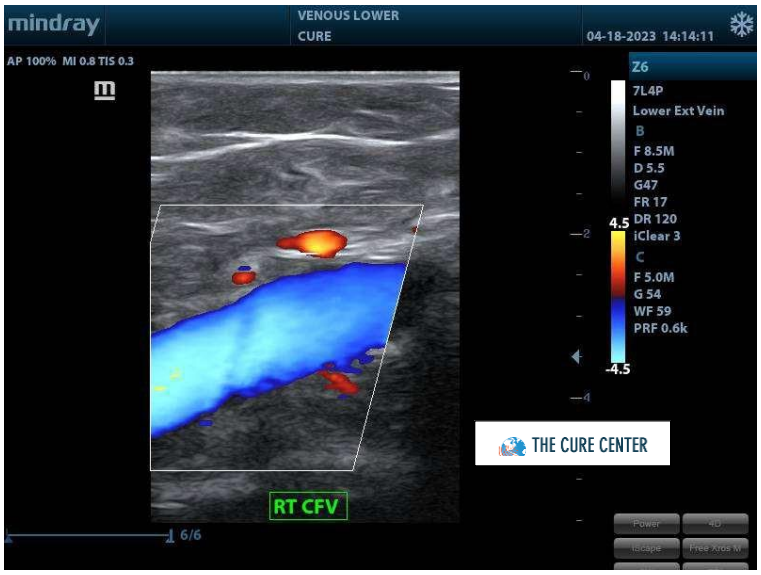
1. SHORT AXIS DUO: Common Femoral Vein/ Grayscale



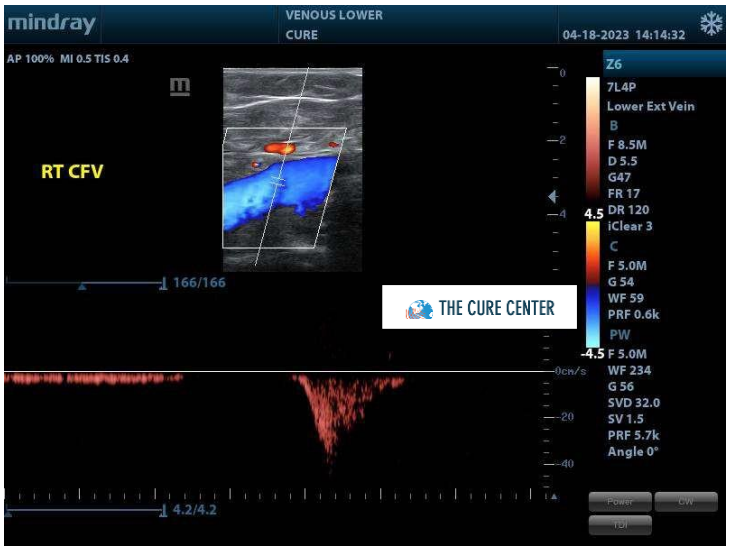
2. LONG AXIS: Common Femoral Vein/ Grayscale



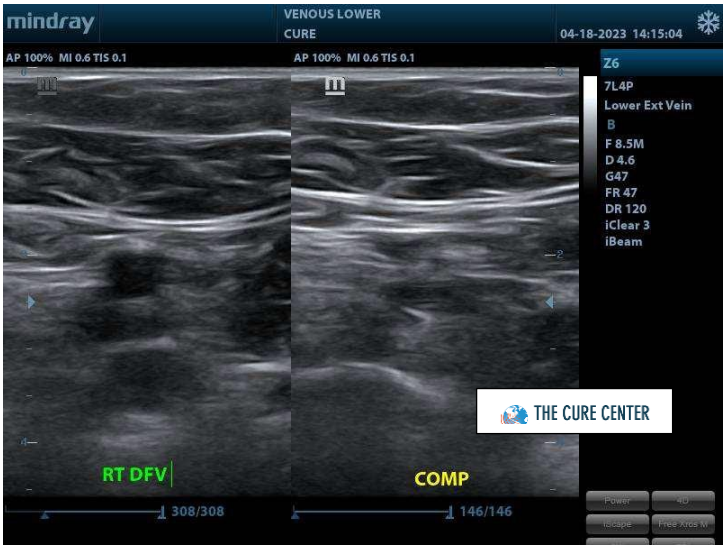
3. LONG AXIS: Common Femoral Vein/ Color



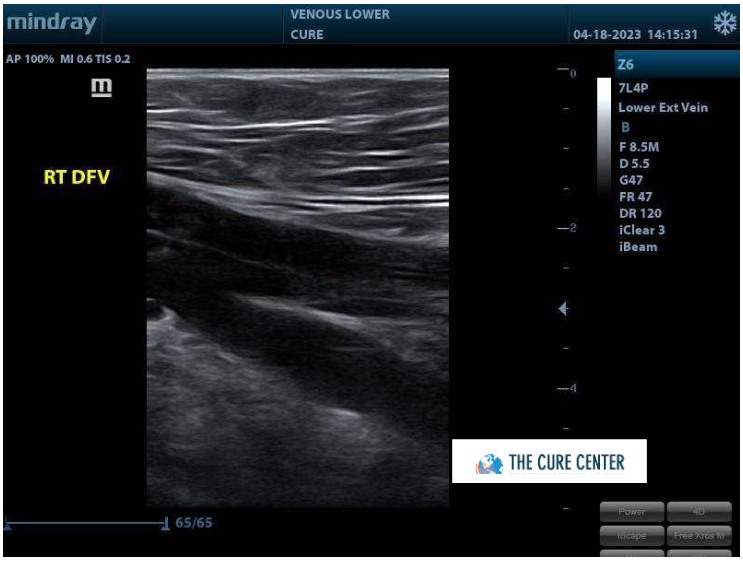
4. LONG AXIS: Common Femoral Vein/ Color Doppler w/ Aug



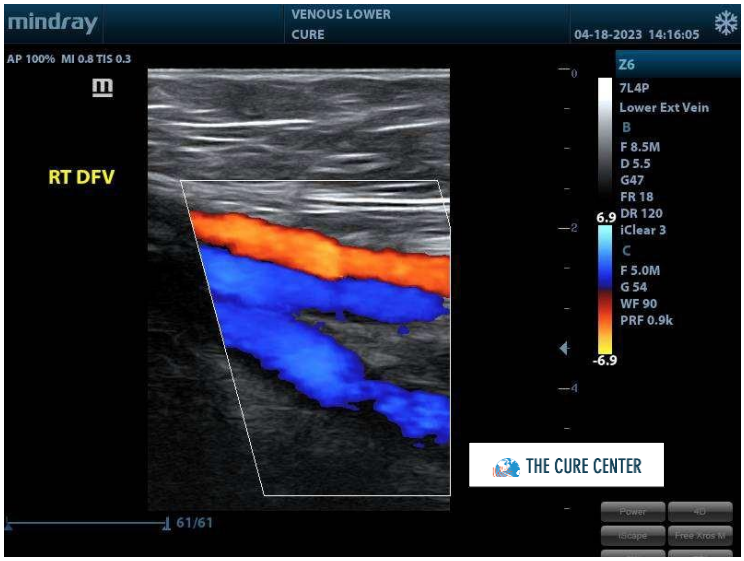
5. SHORT AXIS DUO: Deep Femoral Vein/ Grayscale



6. LONG AXIS: Deep Femoral Vein/ Grayscale



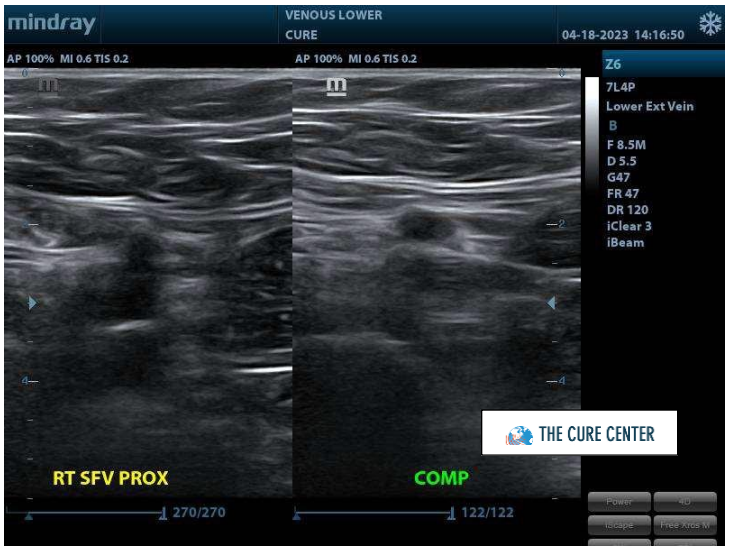
7. LONG AXIS: Deep Femoral Vein Bifurcation/ Color



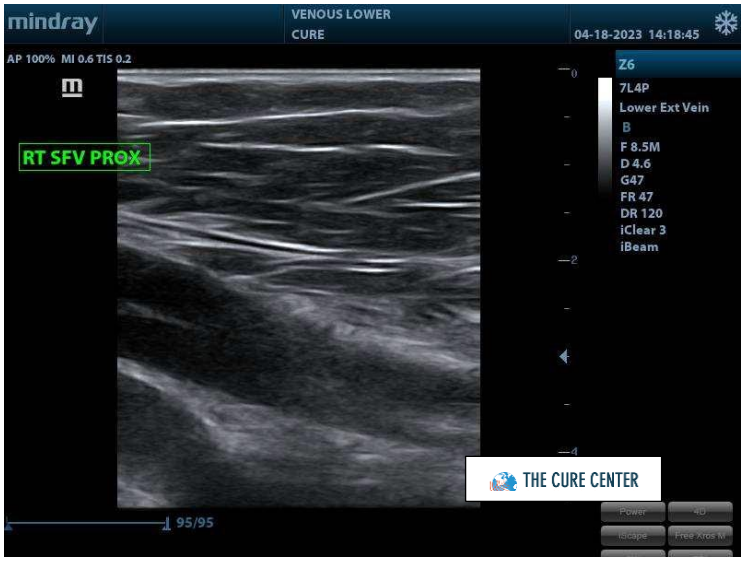
8. LONG AXIS: Deep Femoral Vein Bifurcation/ Color Doppler w/ Aug



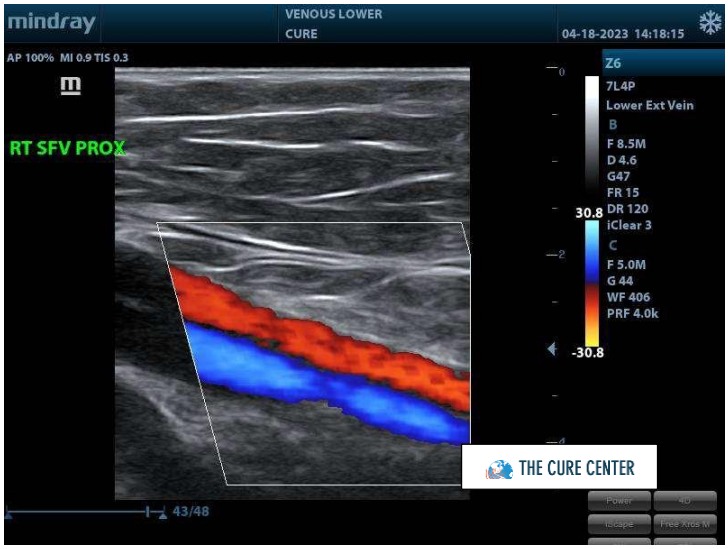
9. SHORT AXIS DUO: Femoral Vein Proximal/ Grayscale



10. LONG AXIS: Femoral Vein Proximal/ Grayscale



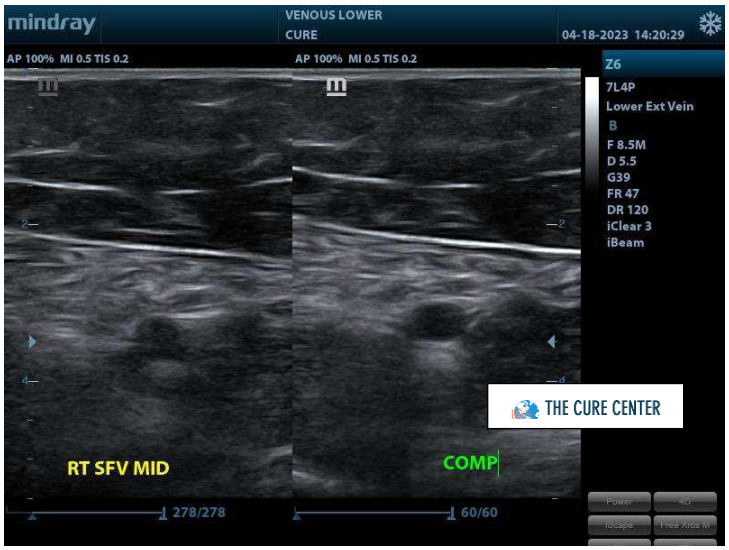
11. LONG AXIS: Femoral Vein Proximal/ Color



12. LONG AXIS: Femoral Vein Proximal/ Doppler w/ Aug



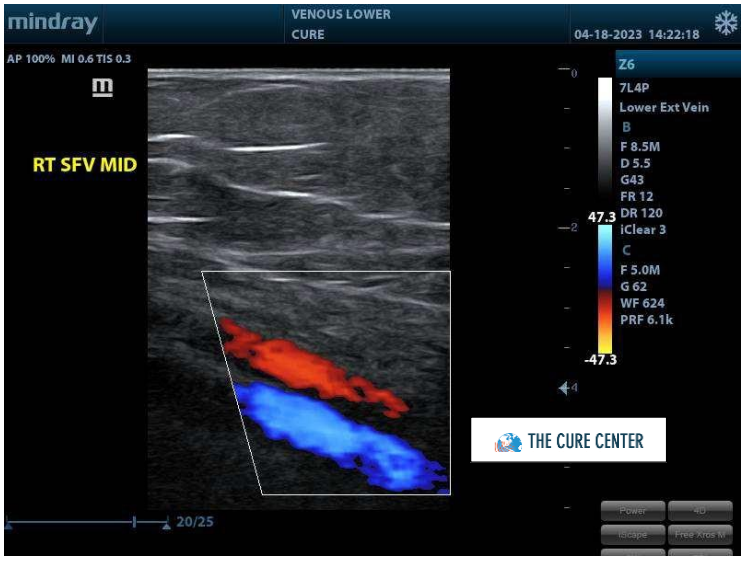
13. SHORT AXIS DUO: Femoral Vein Mid/ Grayscale



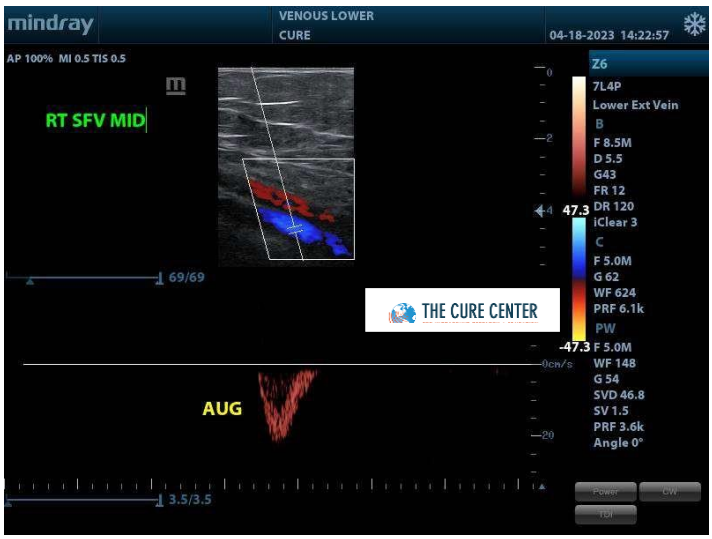
14. LONG AXIS: Femoral Vein Mid/ Grayscale



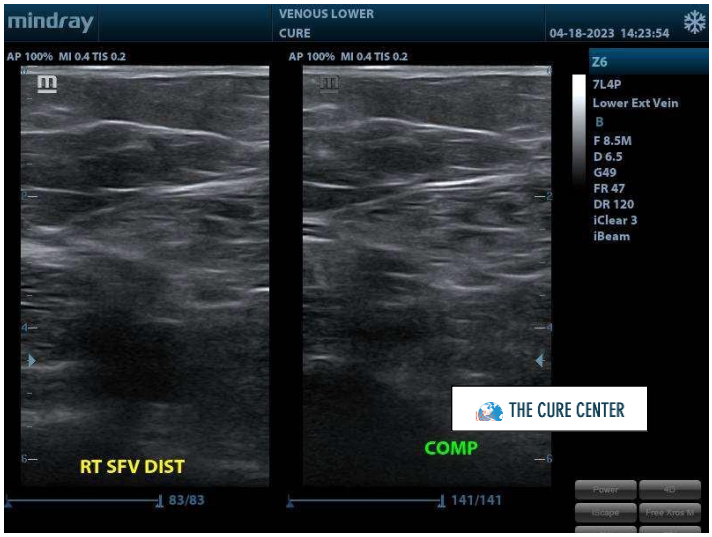
15. LONG AXIS: Femoral Vein Mid/ Color



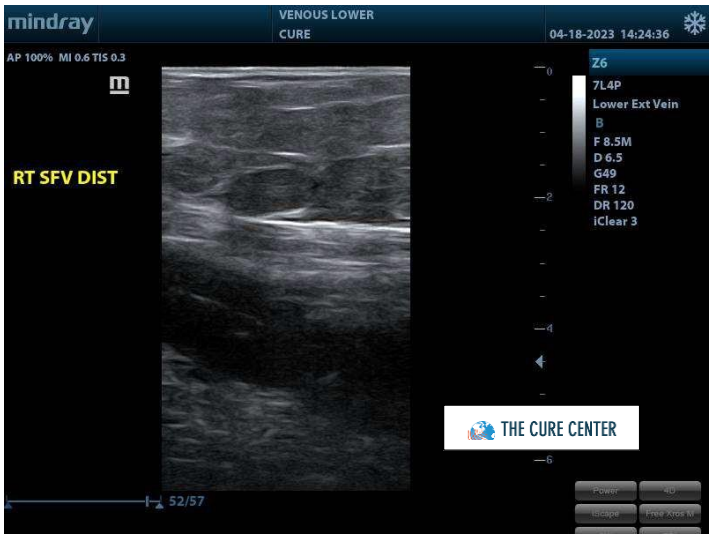
16. LONG AXIS: Femoral Vein Mid/ Doppler w/ Aug



17. SHORT AXIS DUO: Femoral Vein Distal/ Grayscale



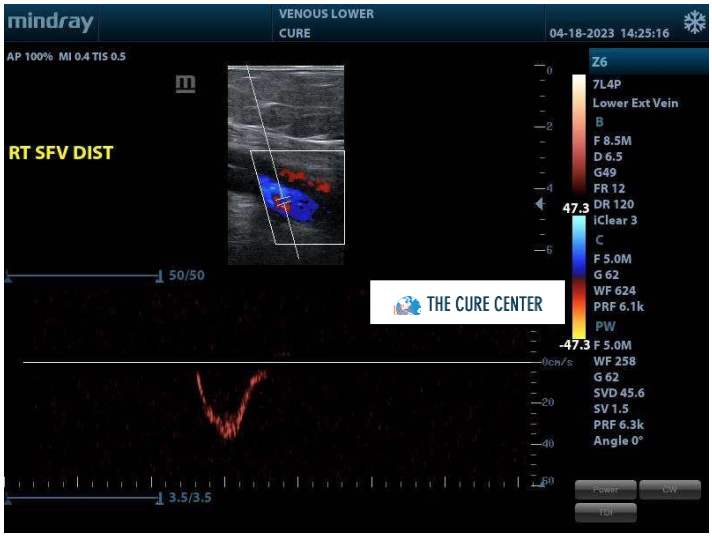
18. LONG AXIS: Femoral Vein Distal/ Grayscale



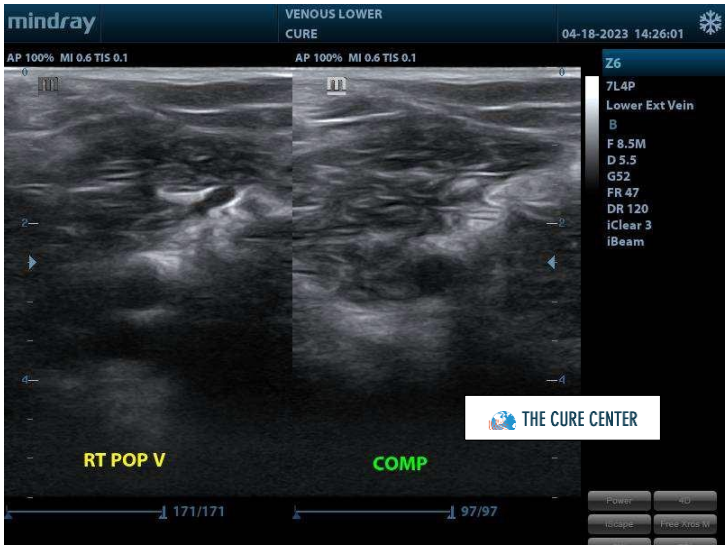
19. LONG AXIS: Femoral Vein Distal/ Color



20. LONG AXIS: Femoral Vein Distal/ Doppler/ Aug



21. SHORT AXIS DUO: Popliteal Vein/ Grayscale



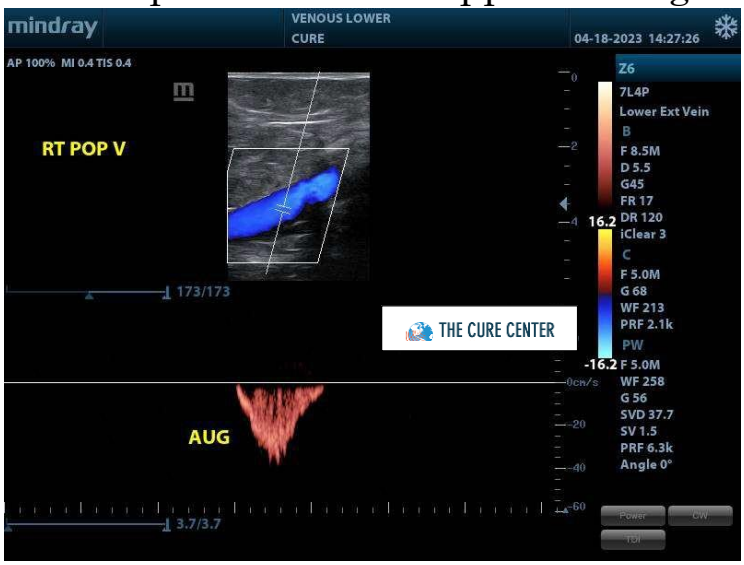
22. LONG AXIS: Popliteal Vein / Grayscale



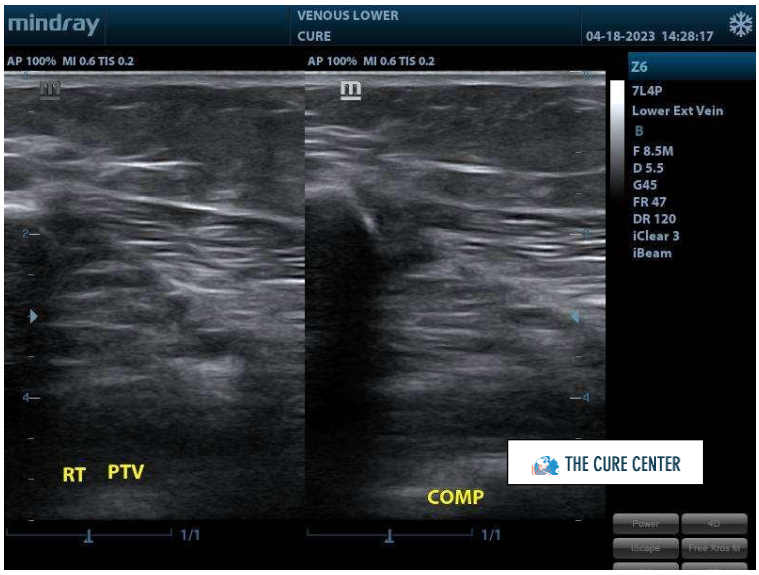
23. LONG AXIS: Popliteal Vein / Color



24. LONG AXIS: Popliteal Vein / Doppler w/ Aug



25. SHORT AXIS DUO: Posterior Tibial Vein/ Grayscale



26. LONG AXIS: Posterior Tibial Vein/ Grayscale



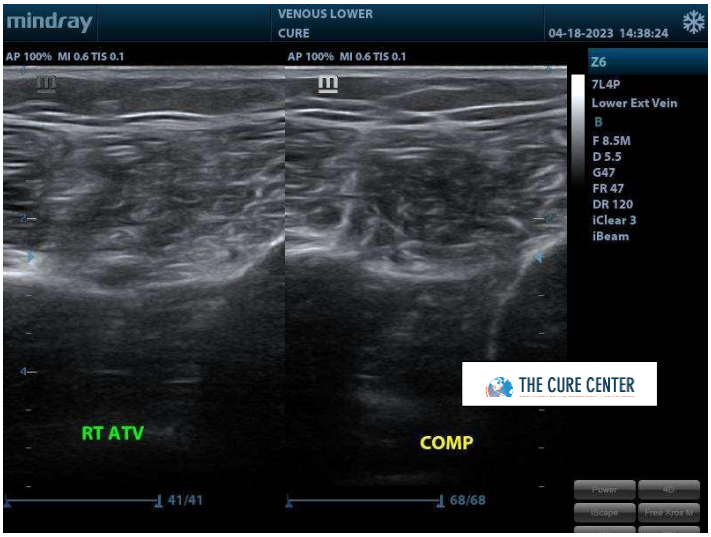
27. LONG AXIS: Posterior Tibial Vein/ Color



28. LONG AXIS: Posterior Tibial Vein/ Doppler w/ Aug



29. SHORT AXIS DUO: Anterior Tibial Vein/ Grayscale



30. LONG AXIS: Anterior Tibial Vein/ Grayscale



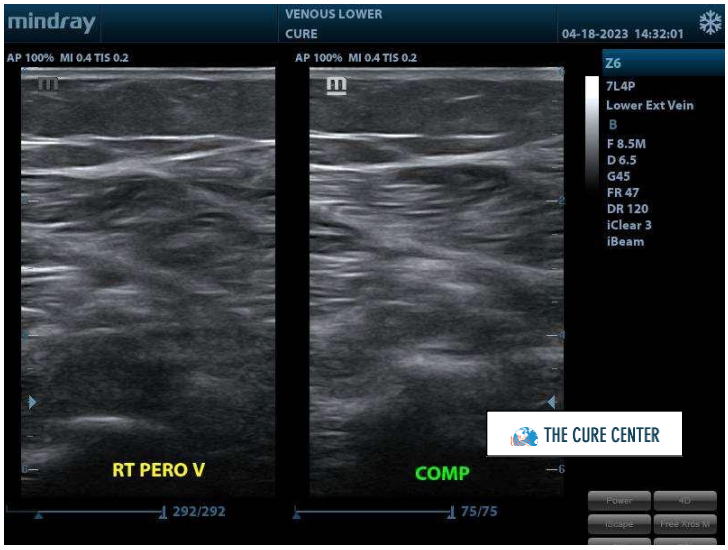
31. LONG AXIS: Anterior Tibial Vein/ Color



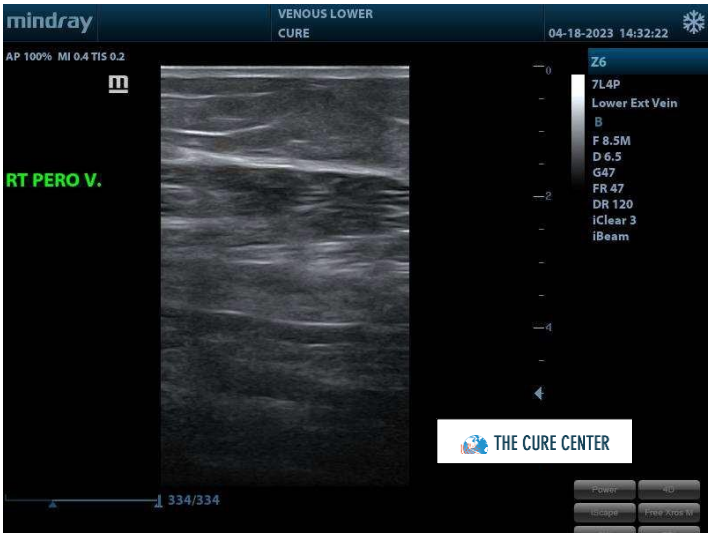
32. LONG AXIS: Anterior Tibial Vein/ Doppler w/ Aug



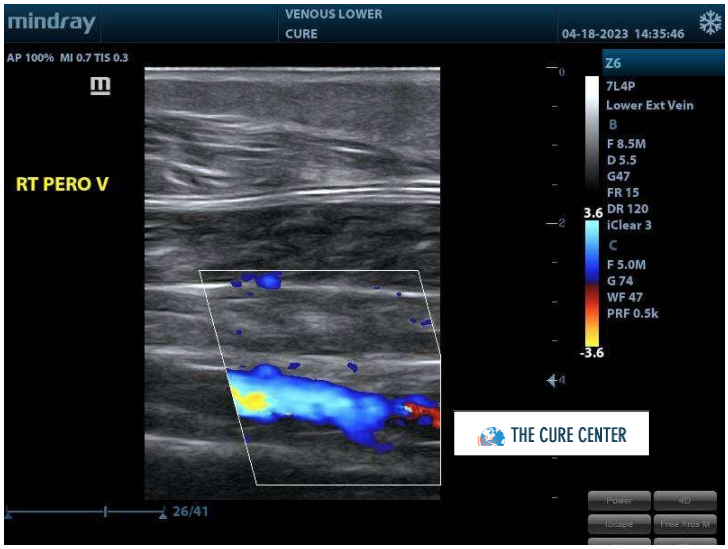
33. SHORT AXIS: Peroneal Vein/ Grayscale



34. LONG AXIS: Peroneal Vein/ Grayscale



35. LONG AXIS: Peroneal Vein/ Color



36. LONG AXIS: Peroneal Vein/ Doppler/ Aug

