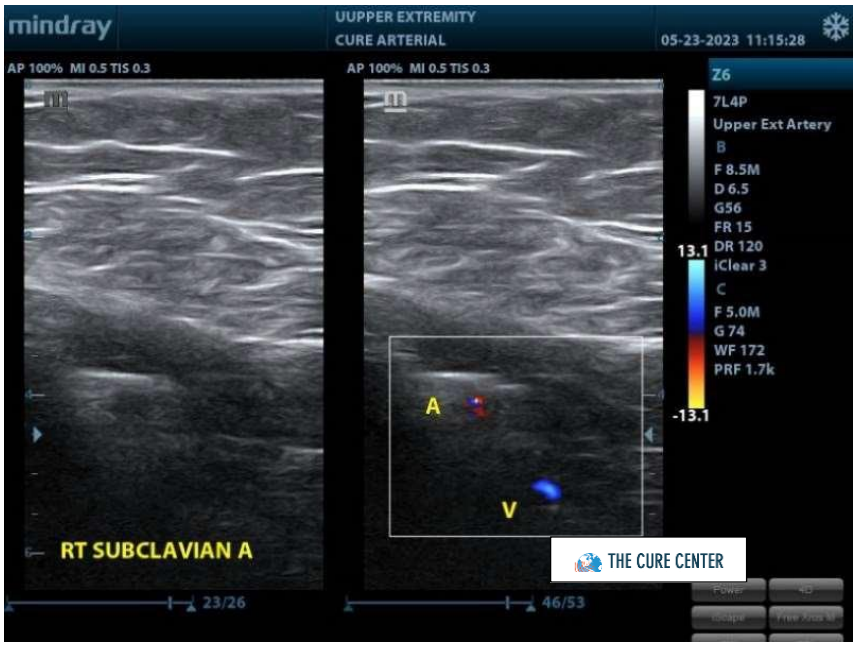
THE CURE CENTER
FOR ULTRASOUND RESEARCH & EDUCATION

Upper Extremity Arterial Protocol

Right Arm:

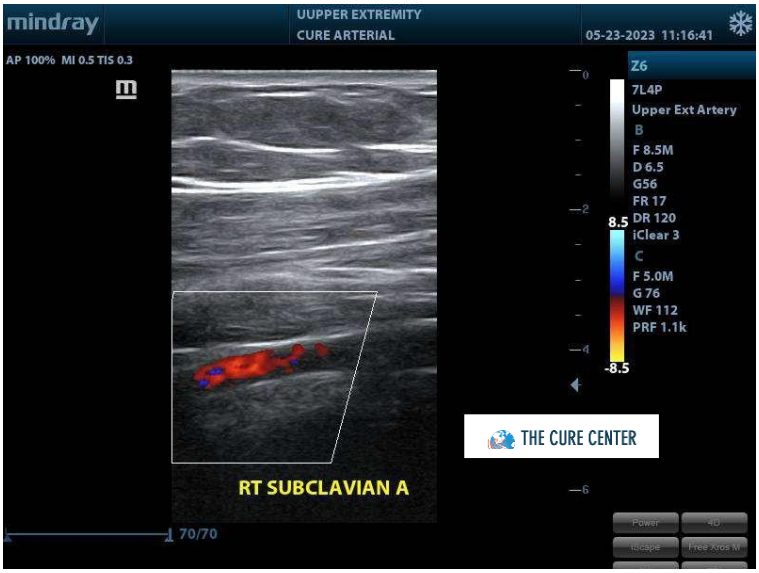
1. SHORT AXIS DUO: Subclavian Artery



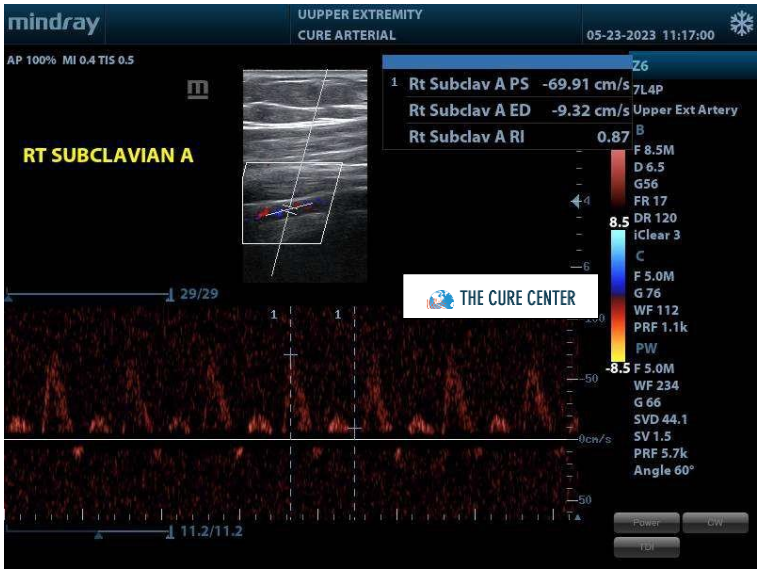
2. LONG AXIS: Subclavian Artery/ Grayscale



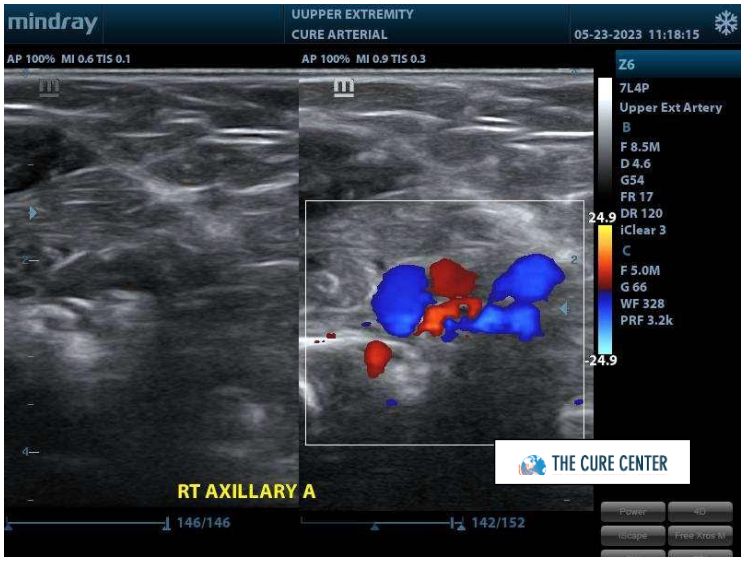
3. LONG AXIS: Subclavian Artery/ Color



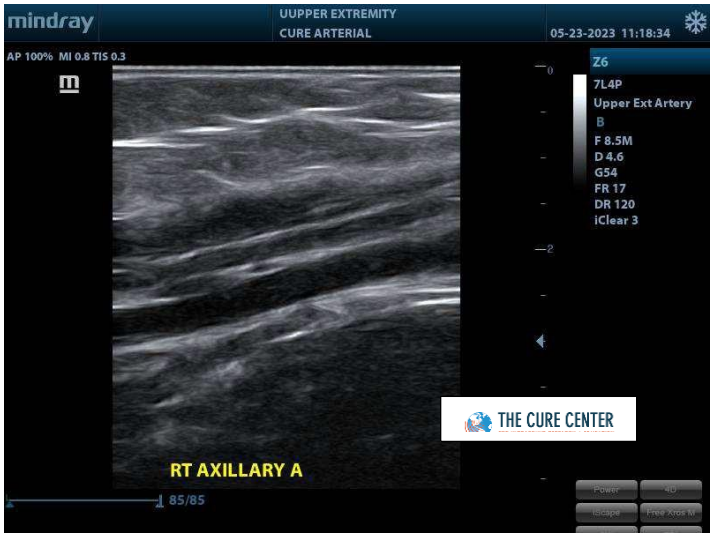
4. LONG AXIS: Subclavian Artery/ Color Doppler w/Measurement



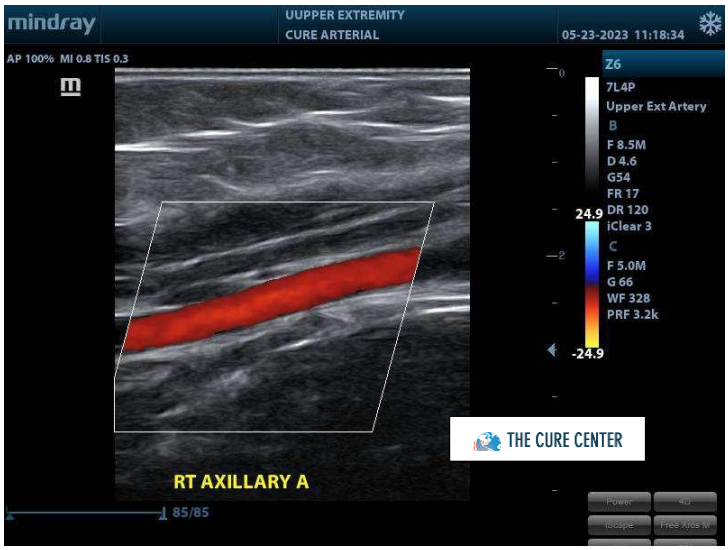
5. SHORT AXIS DUO: Axillary Artery



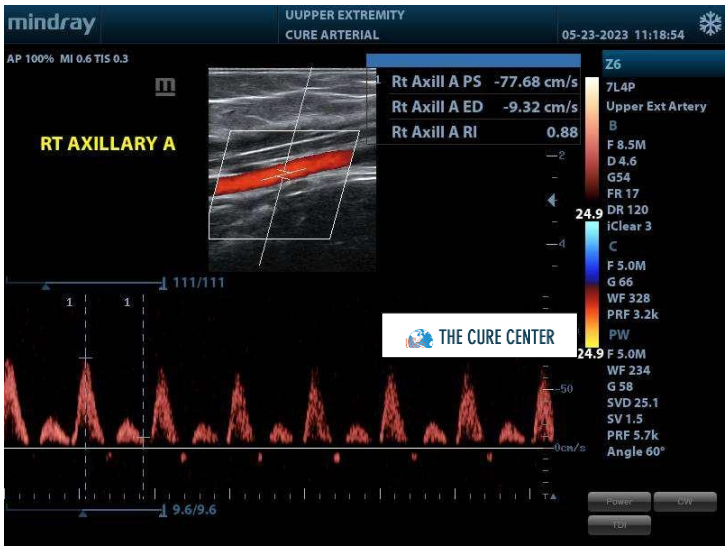
6. LONG AXIS: Axillary Artery/ Grayscale



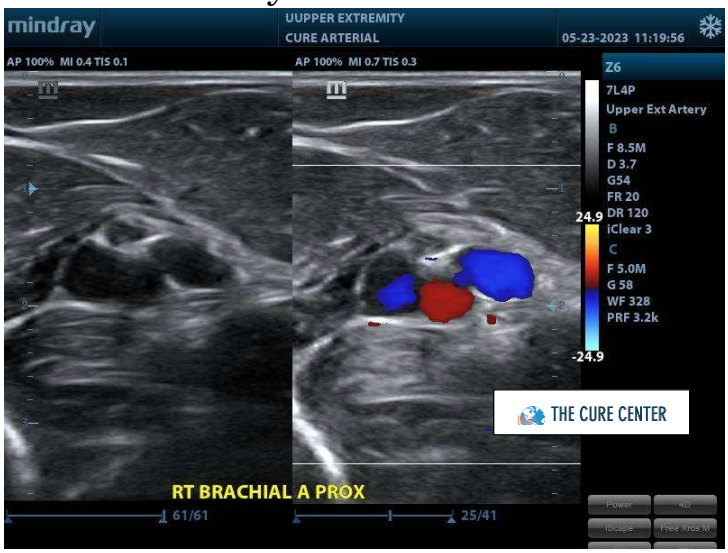
7. LONG AXIS: Axillary Artery/ Color



8. LONG AXIS: Axillary Artery/ Color Doppler w/ Measurement



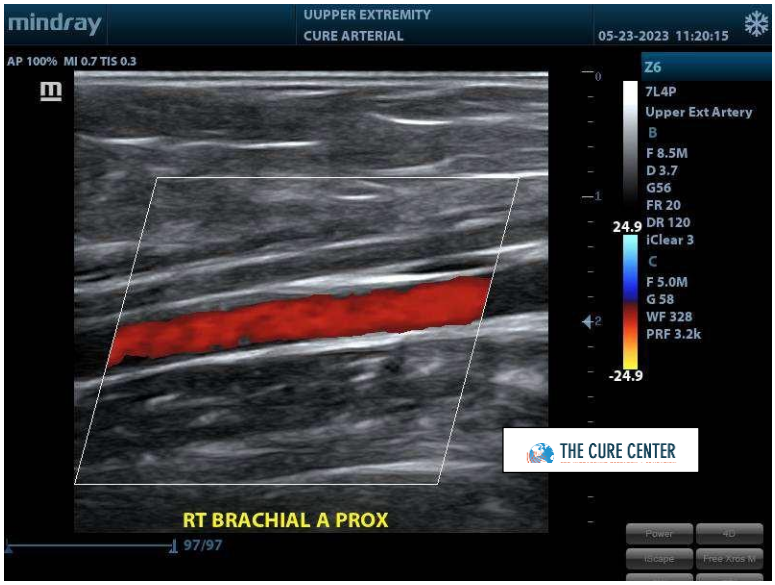
9. SHORT AXIS DUO: Brachial Artery Prox



10. LONG AXIS: Brachial Artery Prox/ Grayscale



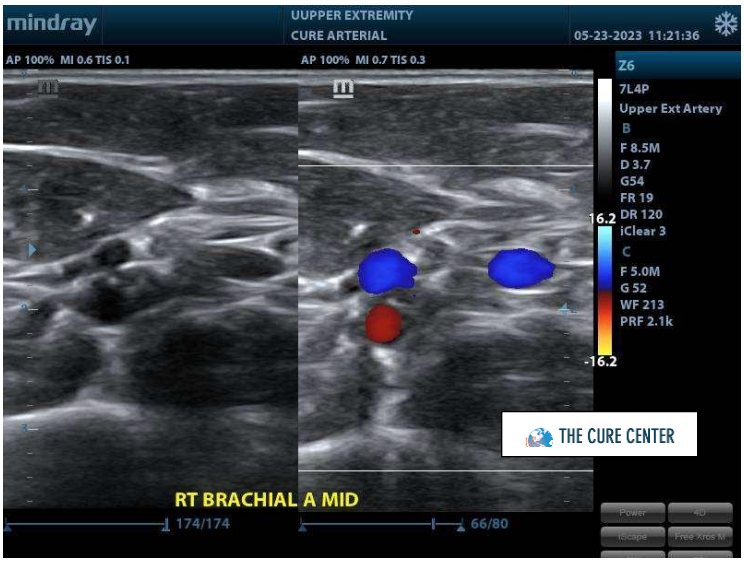
11. LONG AXIS: Brachial Artery Prox/ Color



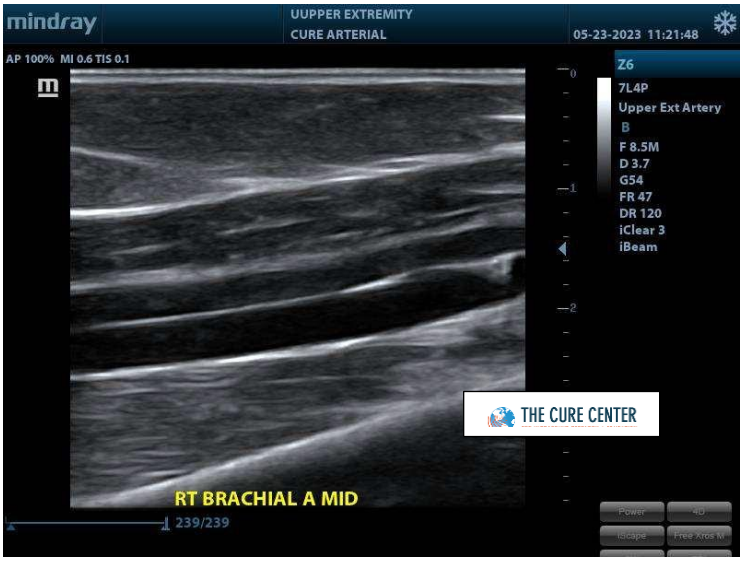
12. LONG AXIS: Brachial Artery Prox/ Color Doppler w/ measurement



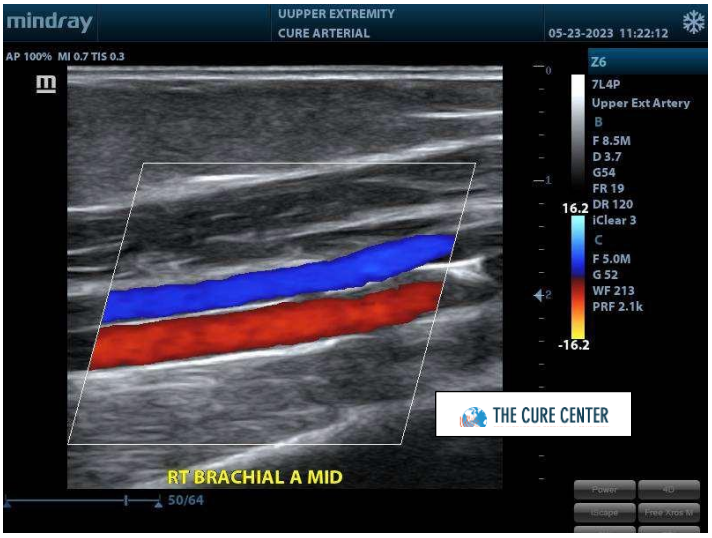
13. SHORT AXIS: Brachial artery Mid



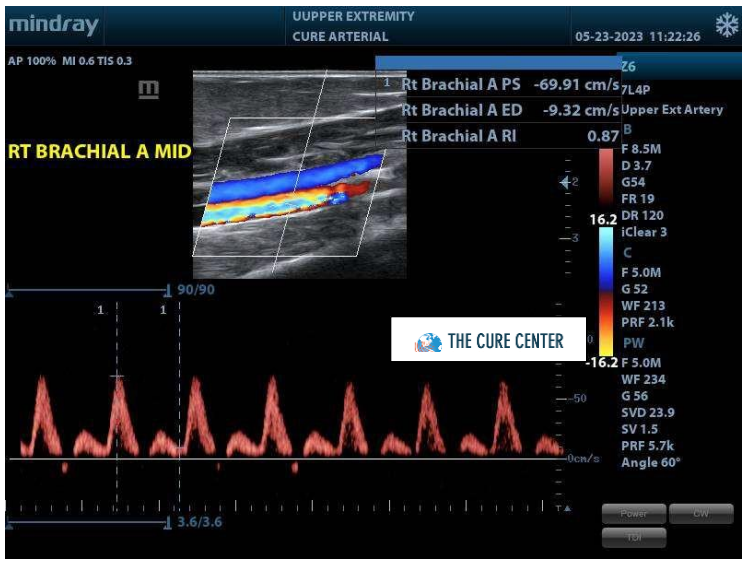
14. LONG AXIS: Brachial artery Mid/ Grayscale



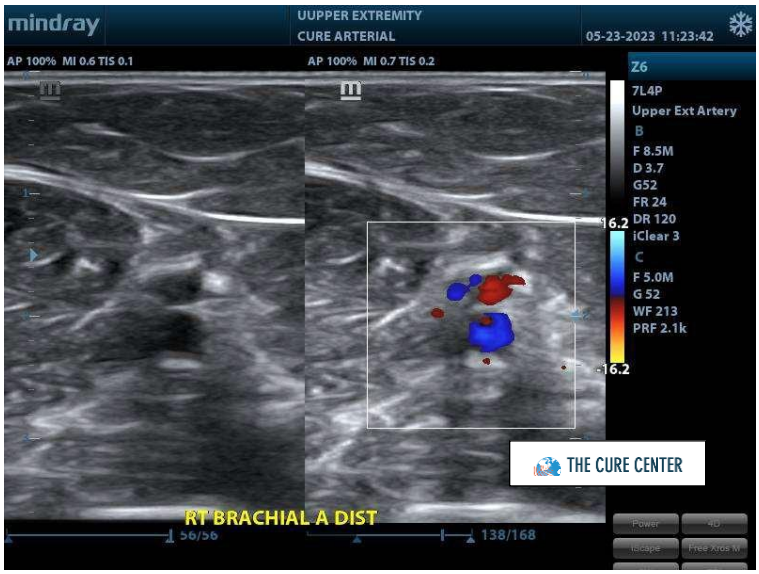
15. LONG AXIS: Brachial Artery Mid/ Color



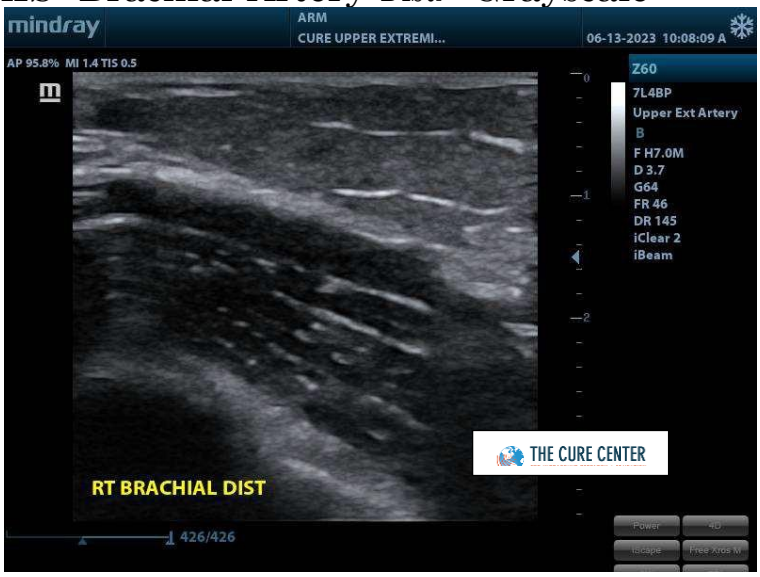
16. LONG AXIS: Brachial Artery Mid/ Color Doppler w/ Measurement



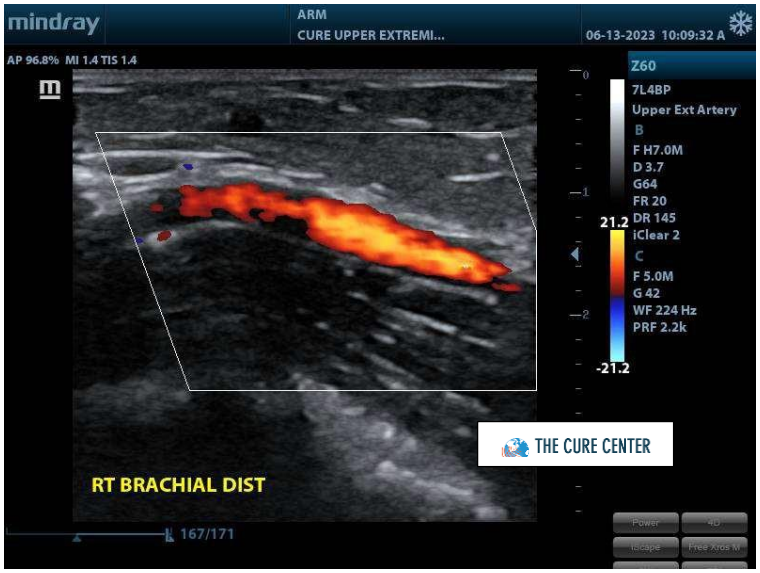
17. SHORT AXIS DUO: Brachial Artery Dist



18. LONG AXIS: Brachial Artery Dist/ Grayscale



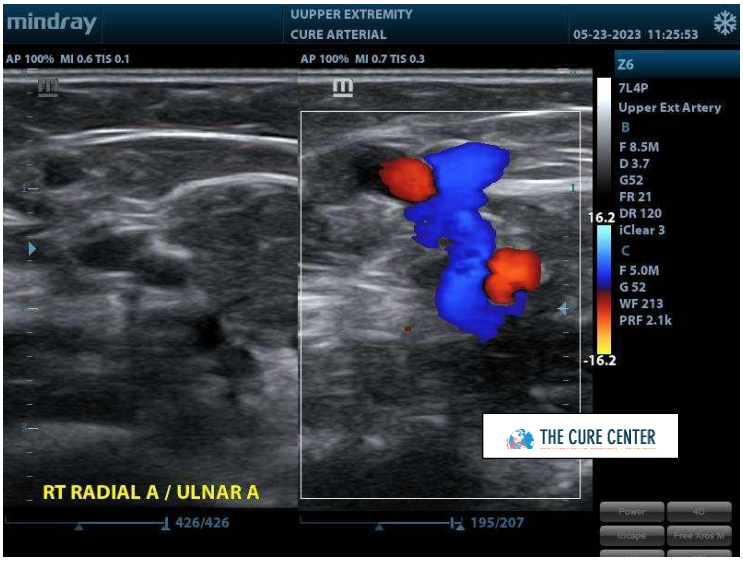
19. LONG AXIS: Brachial Artery Dist/ Color



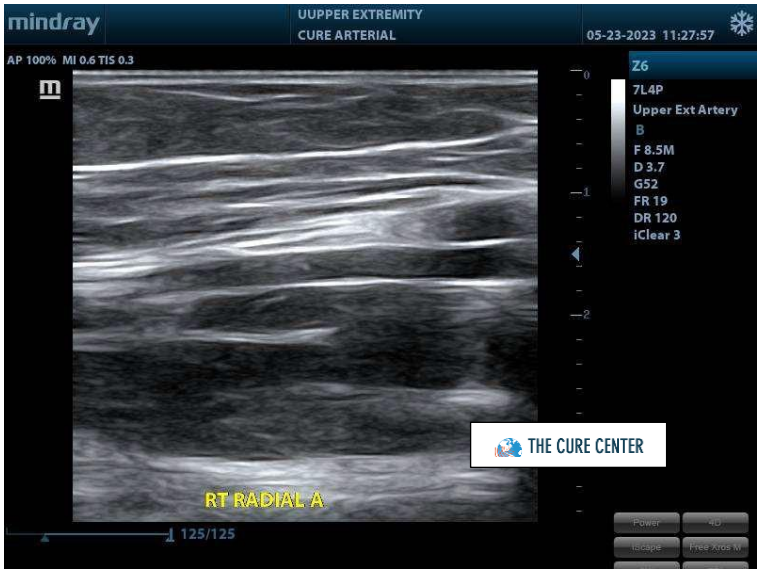
20. LONBG AXIS: Brachial Artery Dist/ Color Doppler w/ Measurements



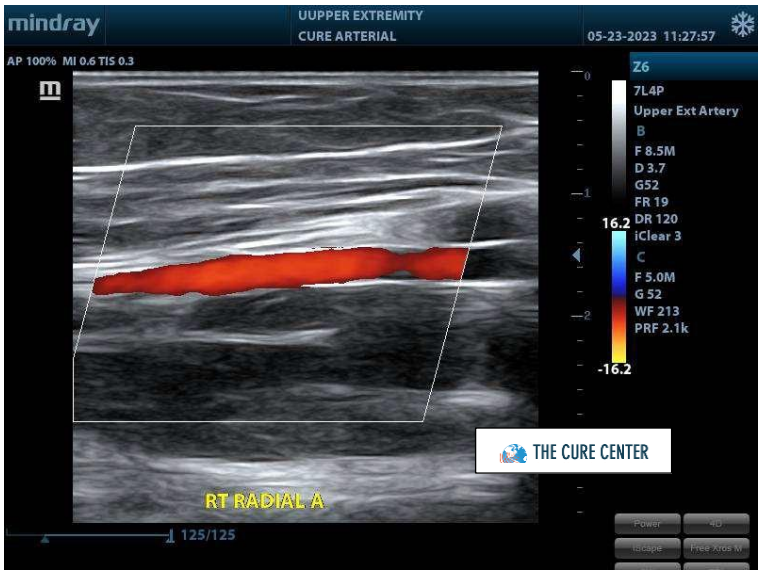
21. SHORT AXIS DUO: Radial/ Ulnar Arteries



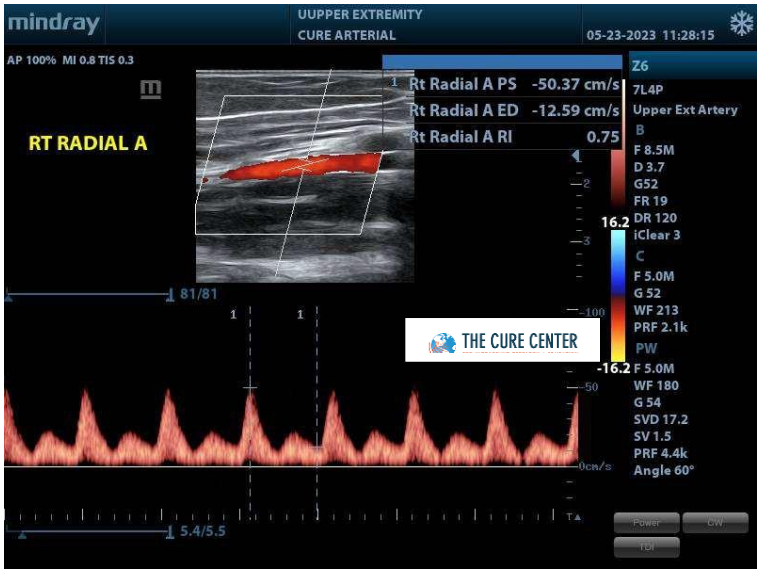
22. LONG AXIS: Radial Artery/ Grayscale



23. LONG AXIS: Radial Artery/ Color



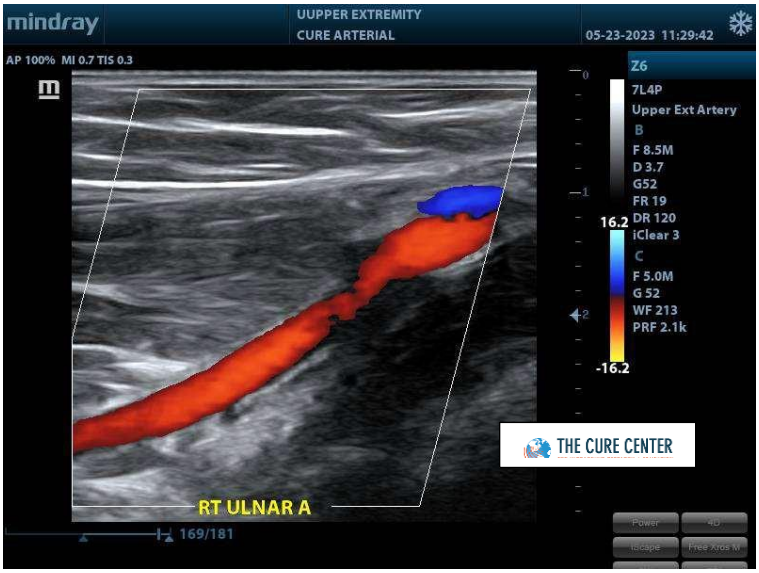
24. LONG AXIS: Radial Artery/ Color Doppler w/ Measurement



25. LONG AXIS: Ulnar Artery/ Grayscale



26. LONG AXIS: Ulnar Artery/ Color



27. LONG AXIS: Ulnar Artery/ Color Doppler w/ Measurement

