# SEFALOMETRIK RENTGEN TASVIRINING INTERPRITATSIYASI

Temur Nizamov



**Ortho** Academy

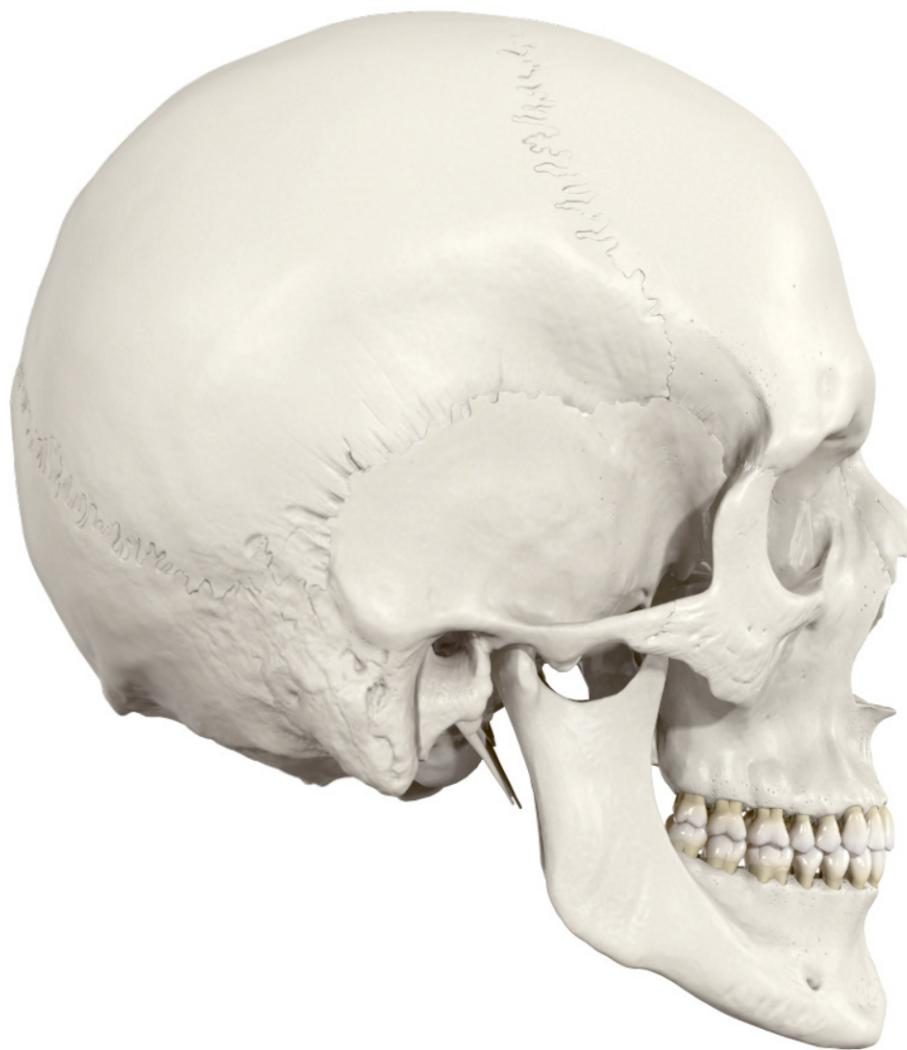

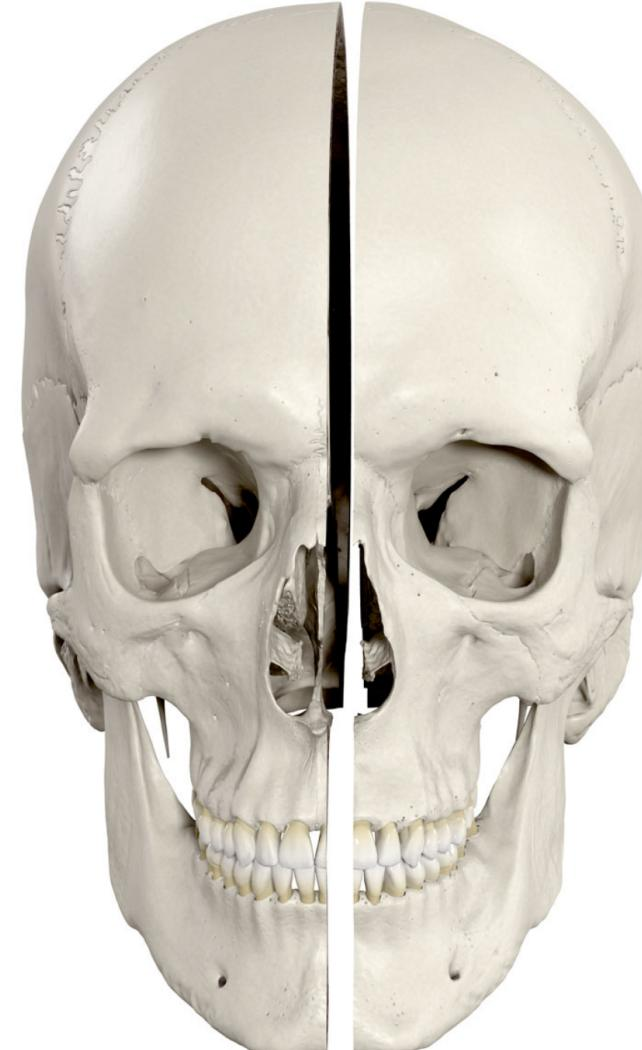

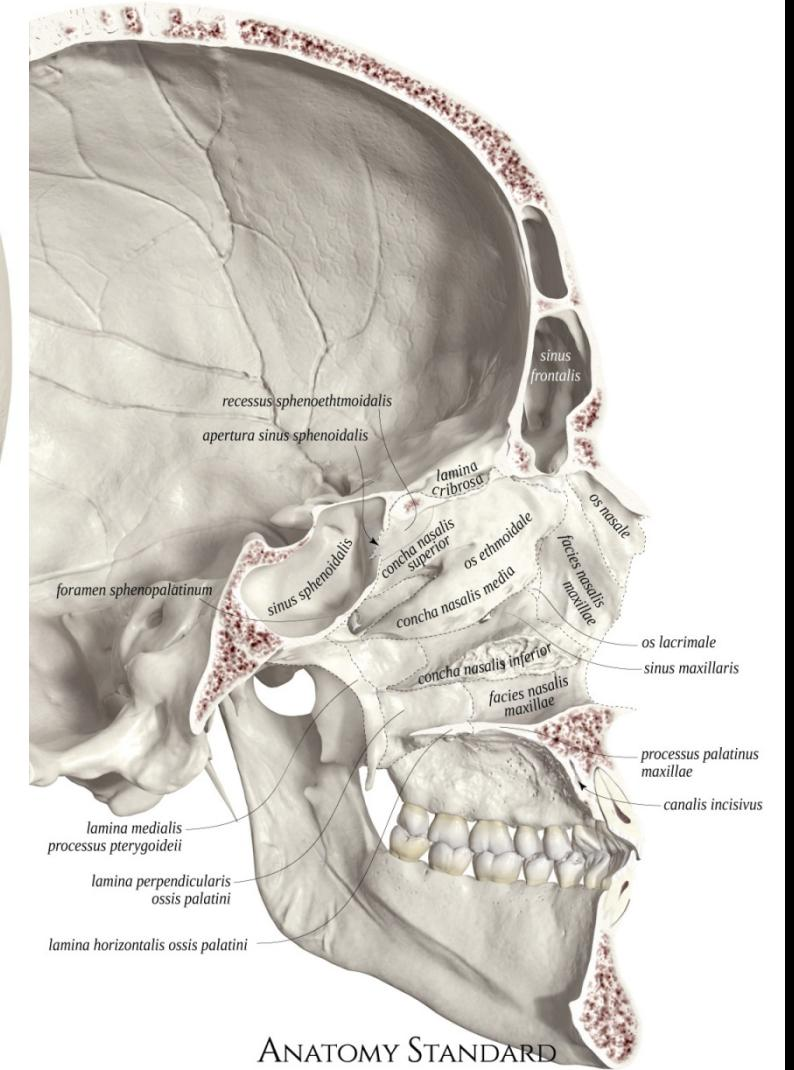

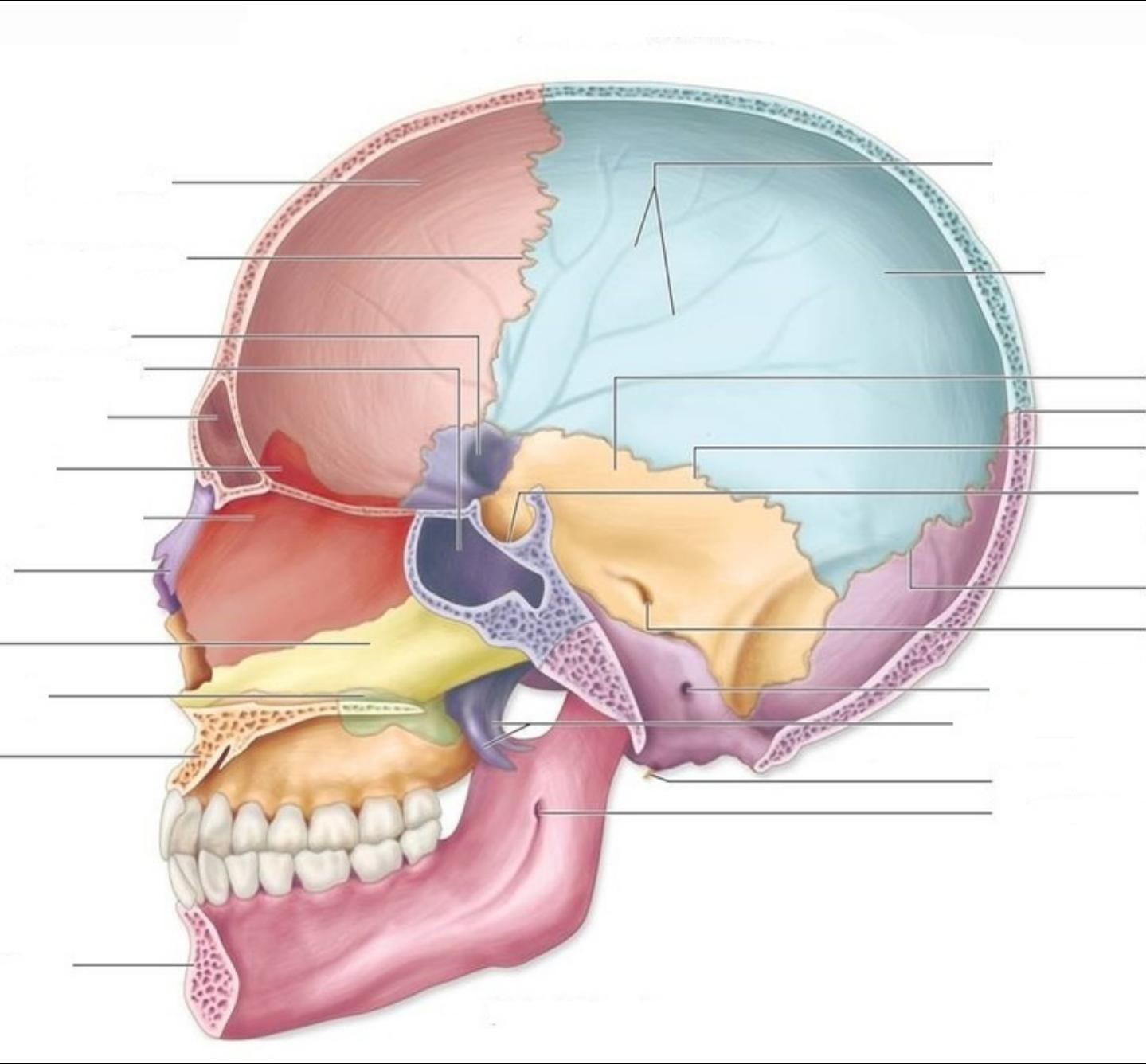

ЧТО МЫ ДОЛЖНЫ УВИДЕТЬ ?  
Nimani ko'rishimiz kerak ?

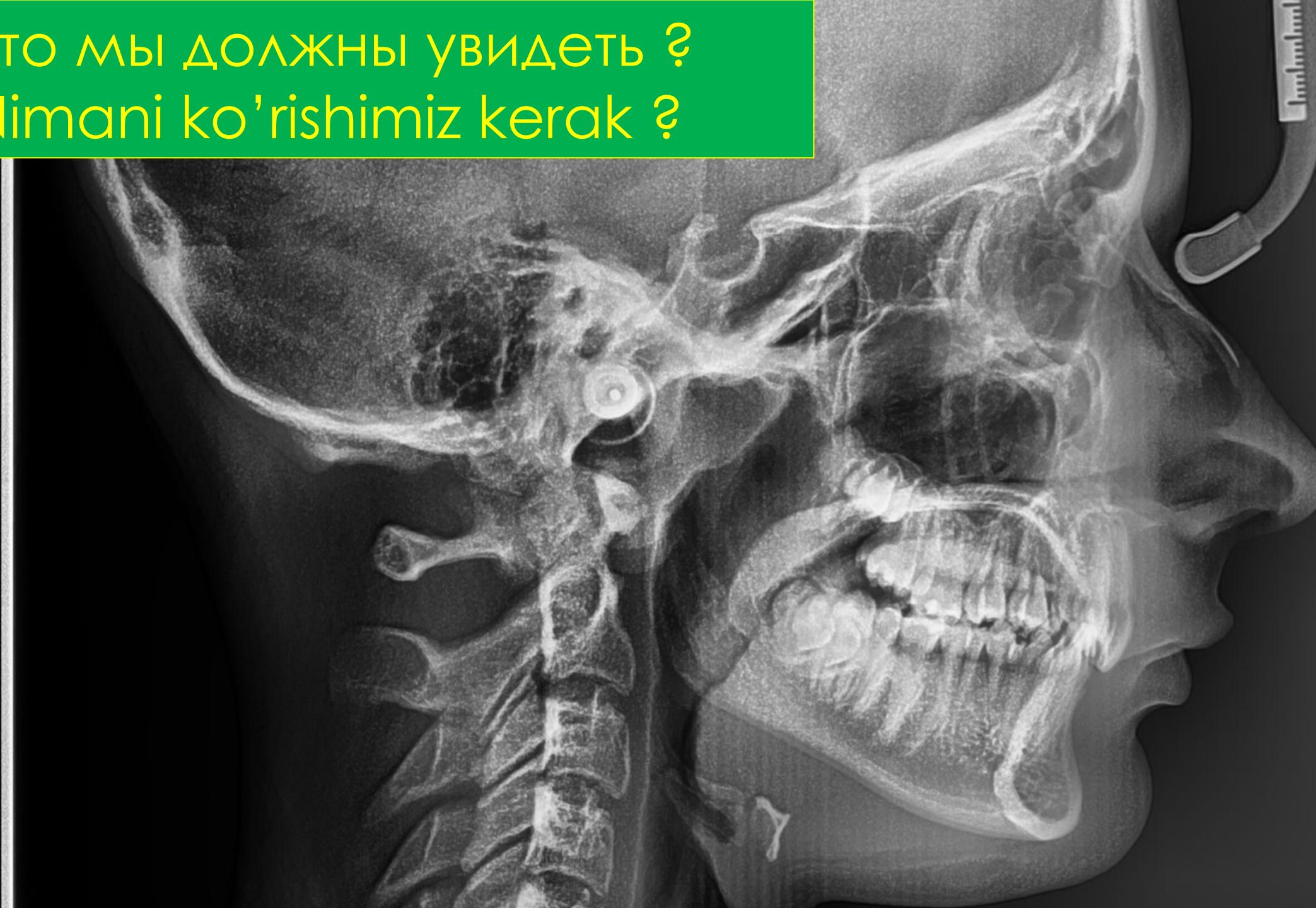

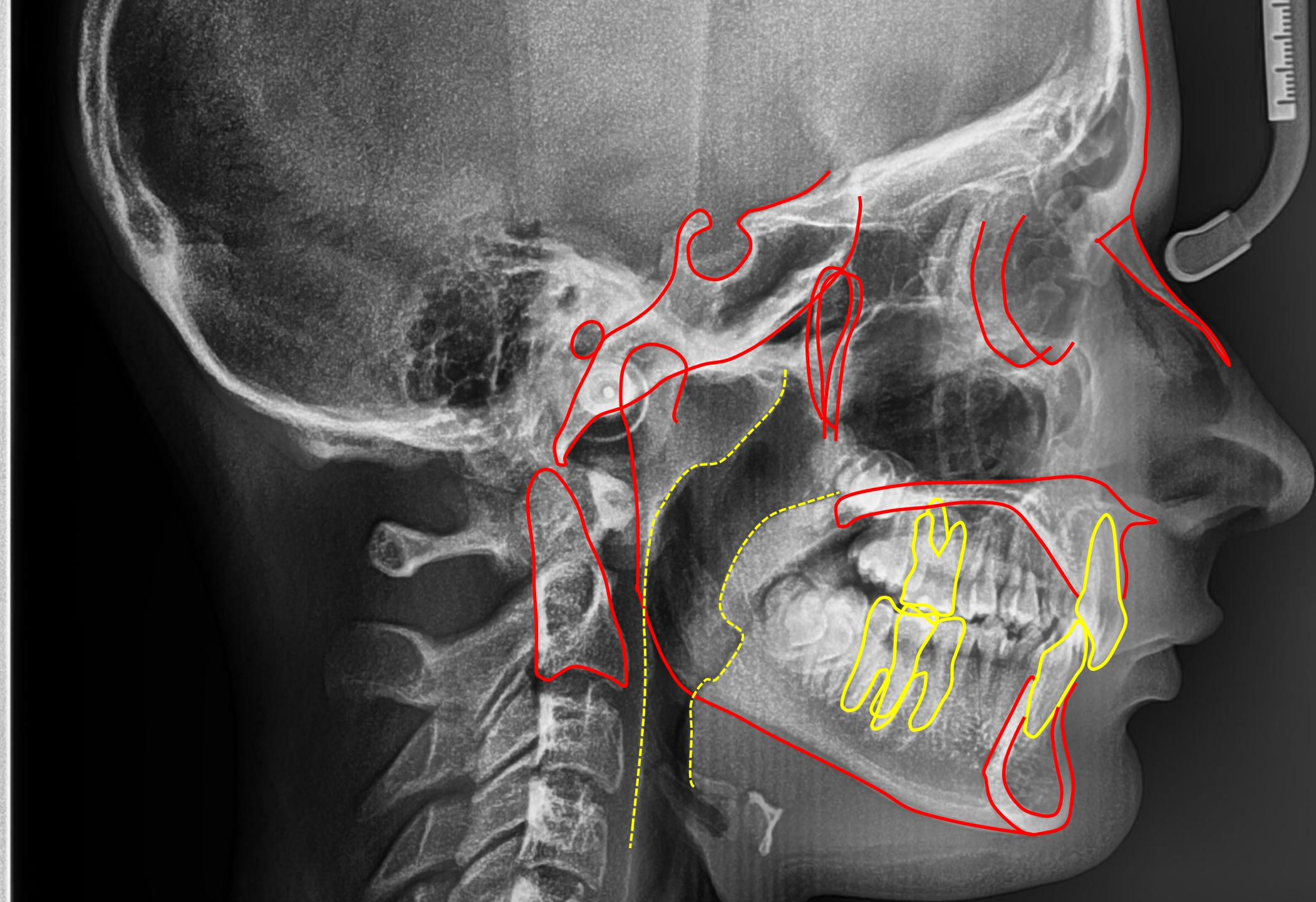

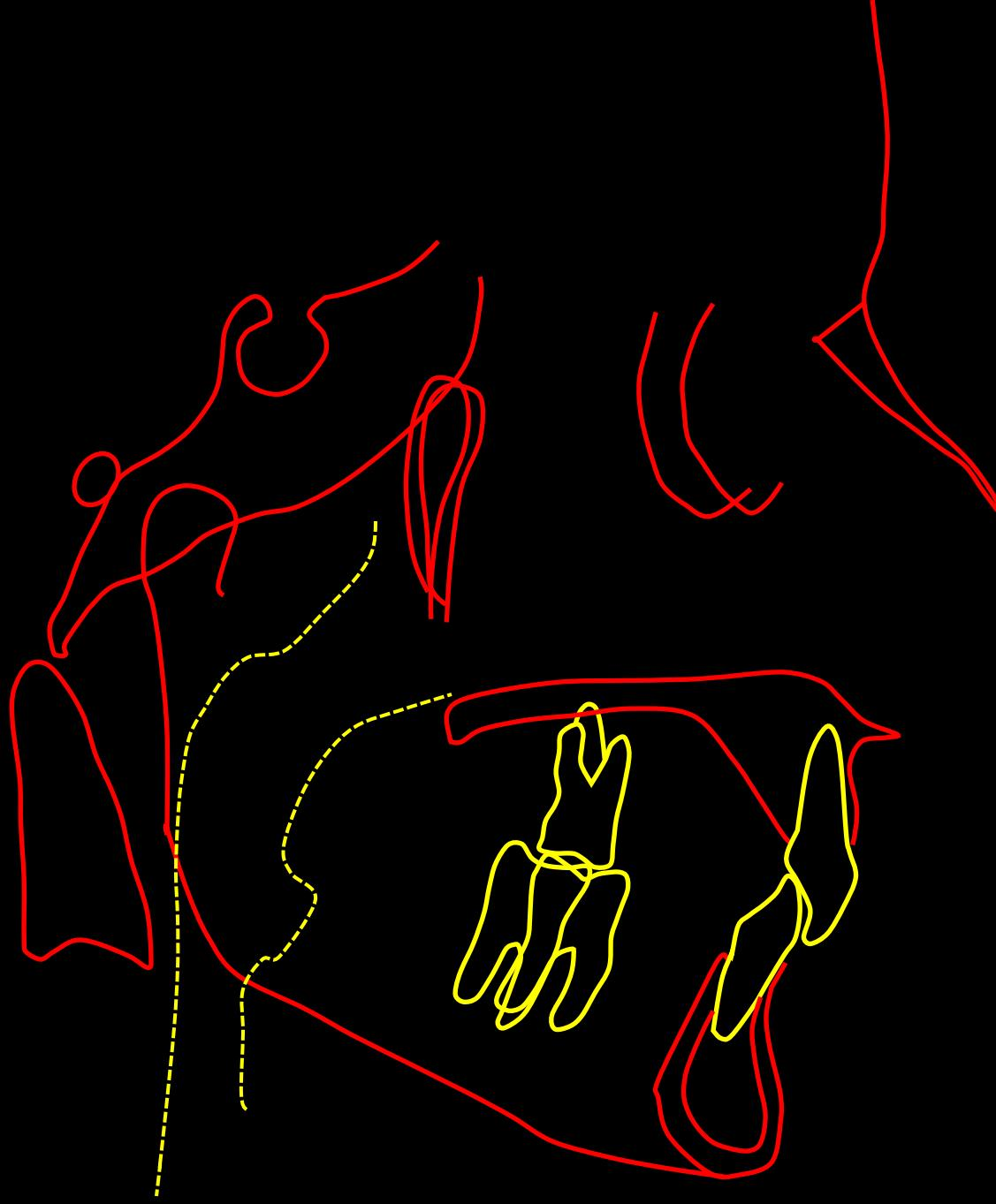

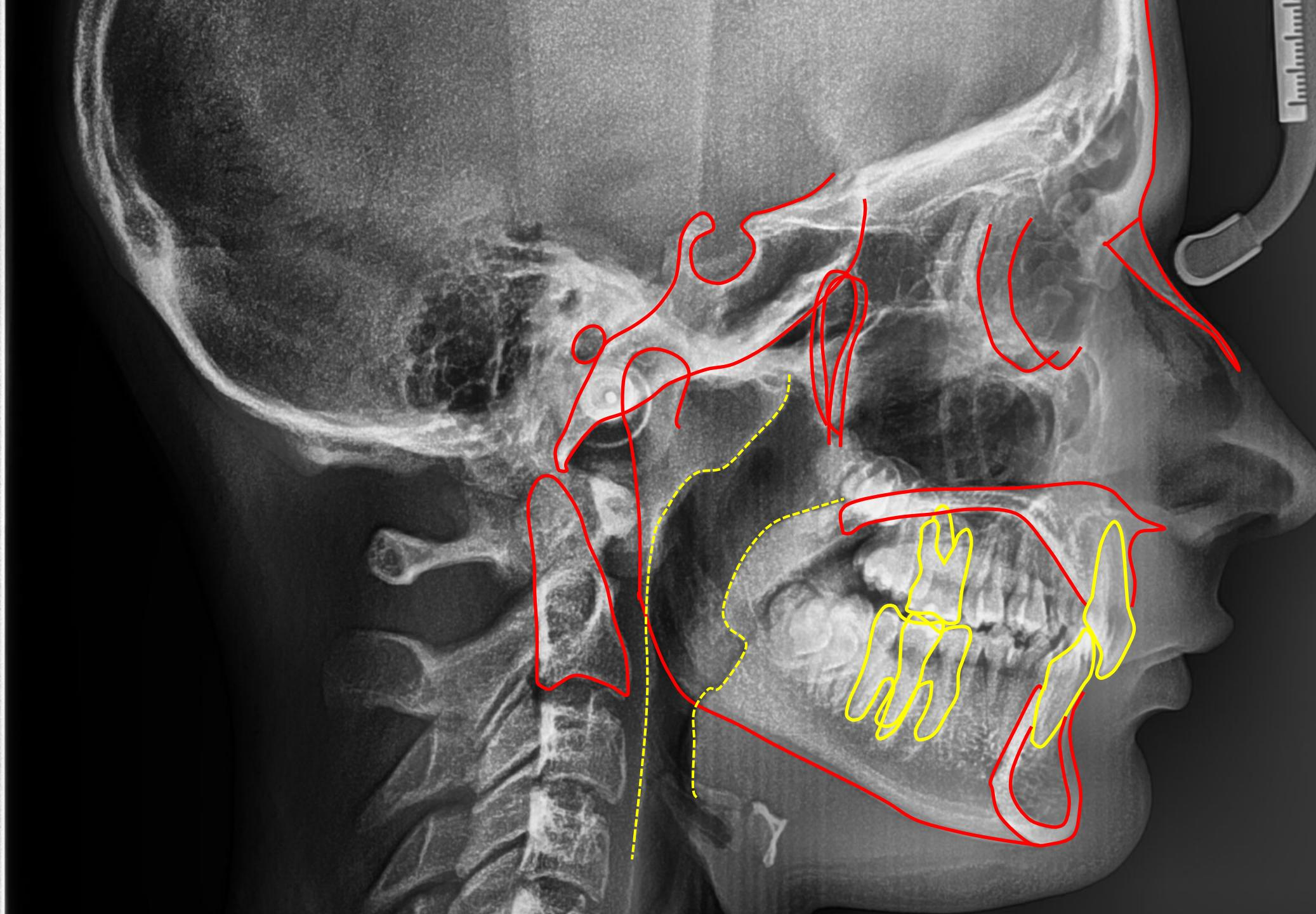

1mm 1mm 1mm

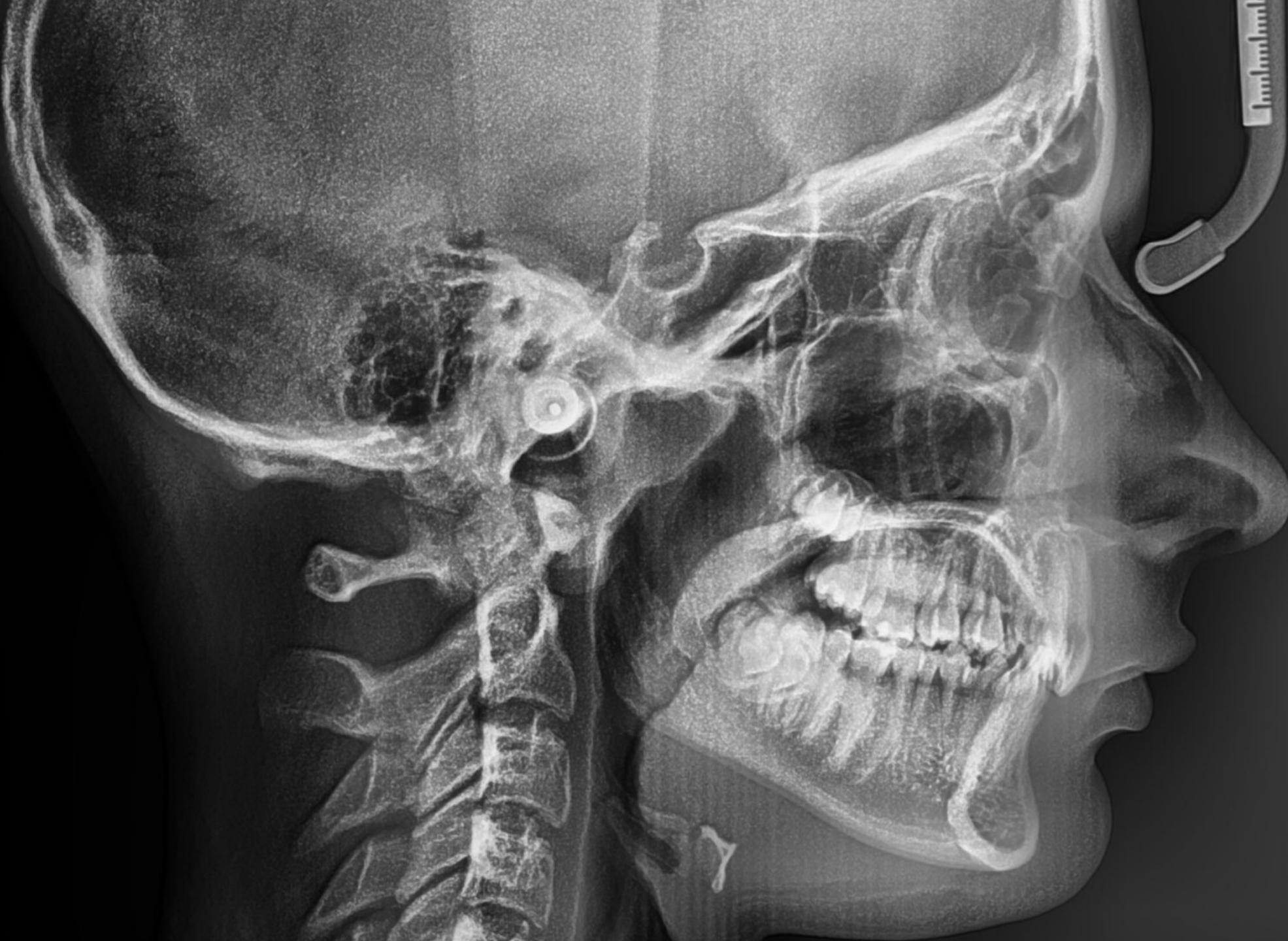

# Sella









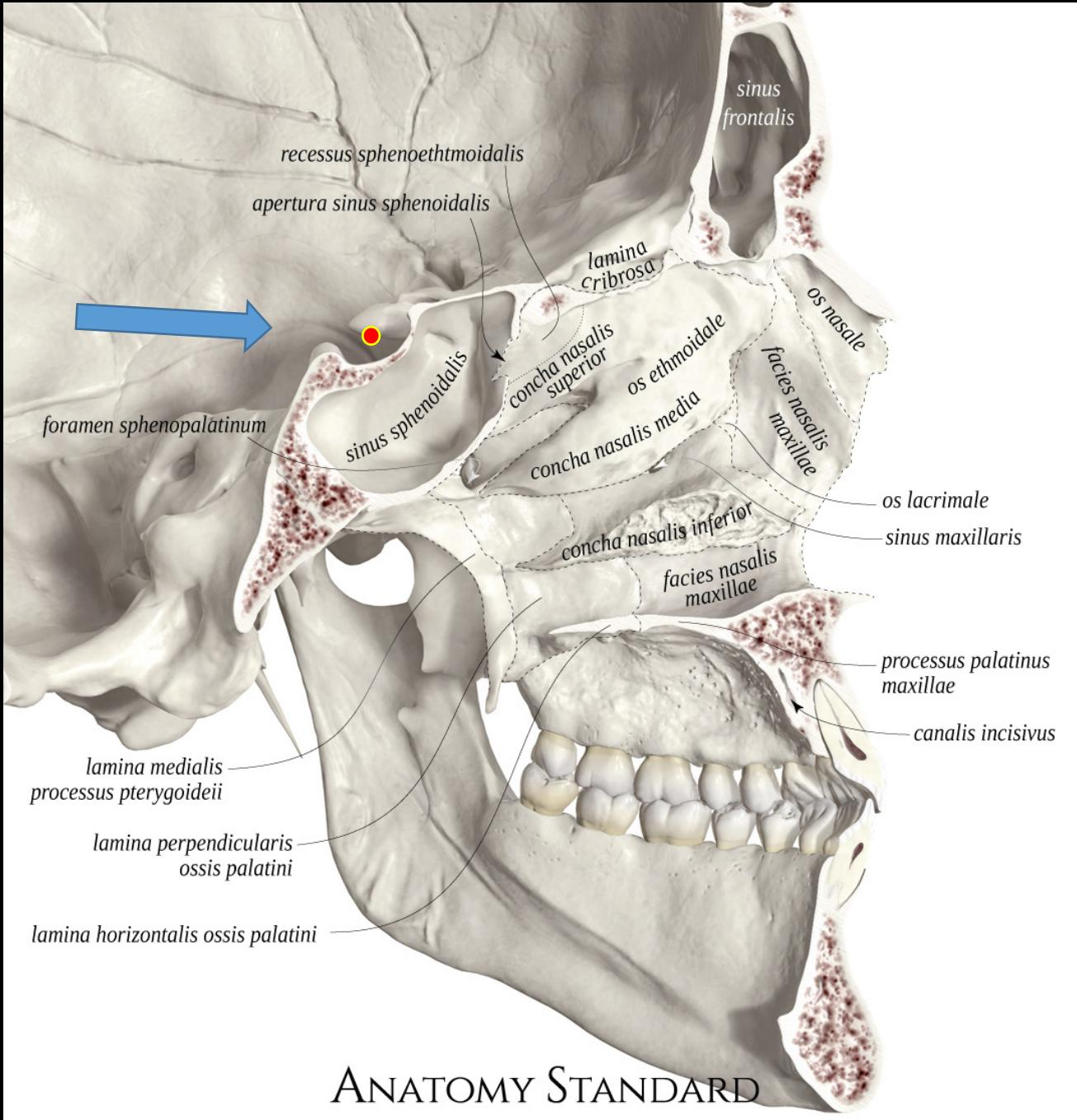

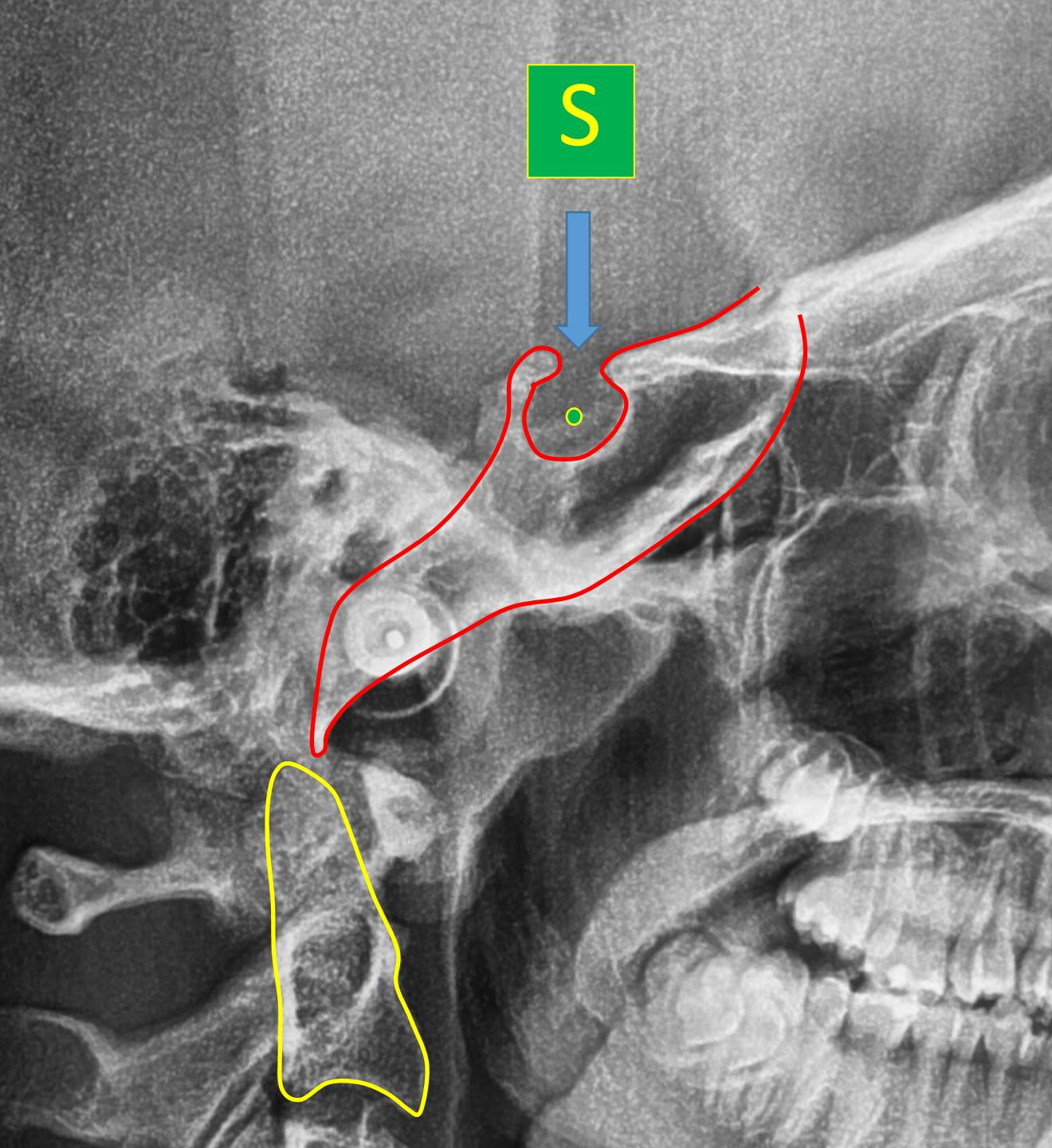

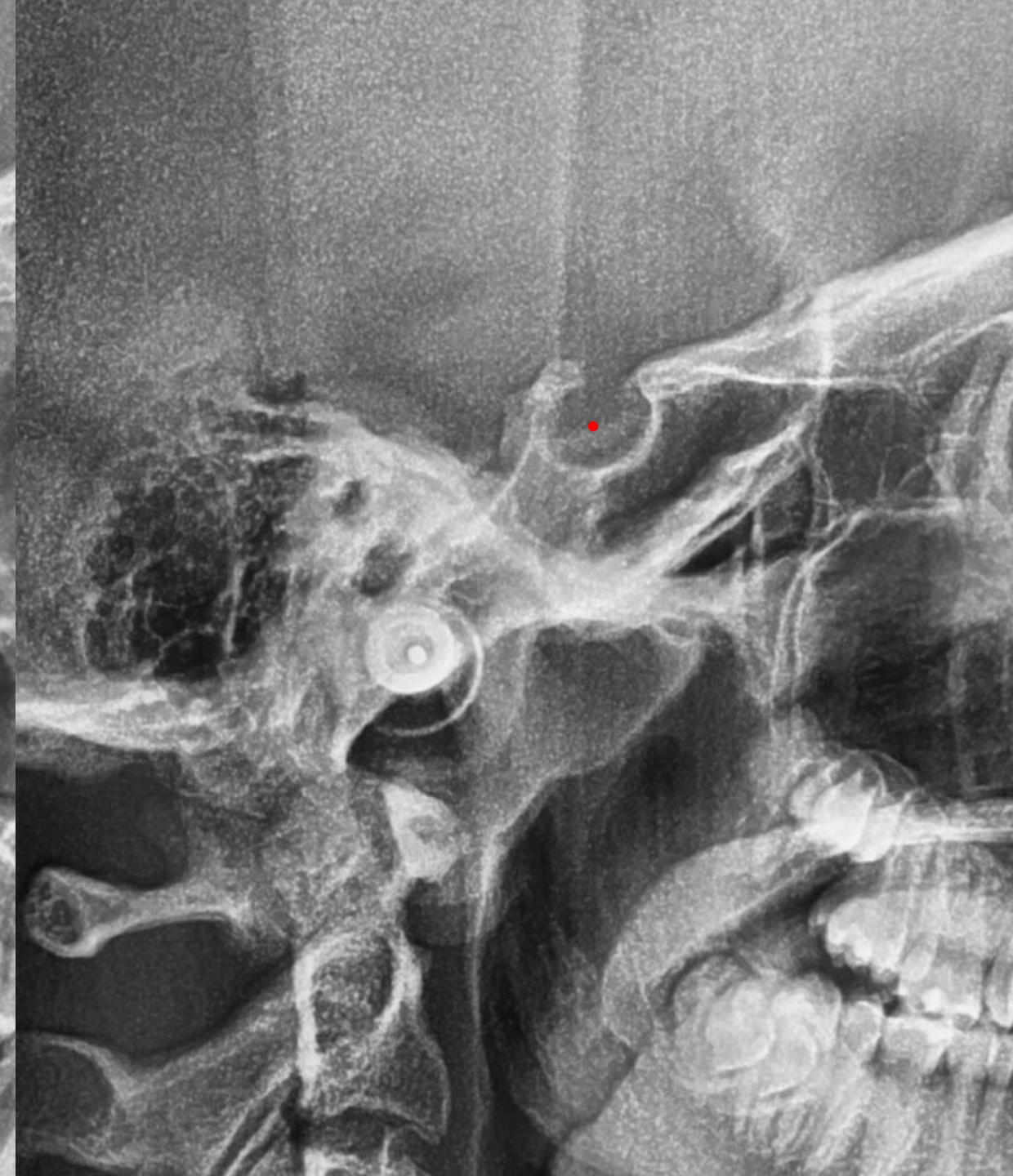

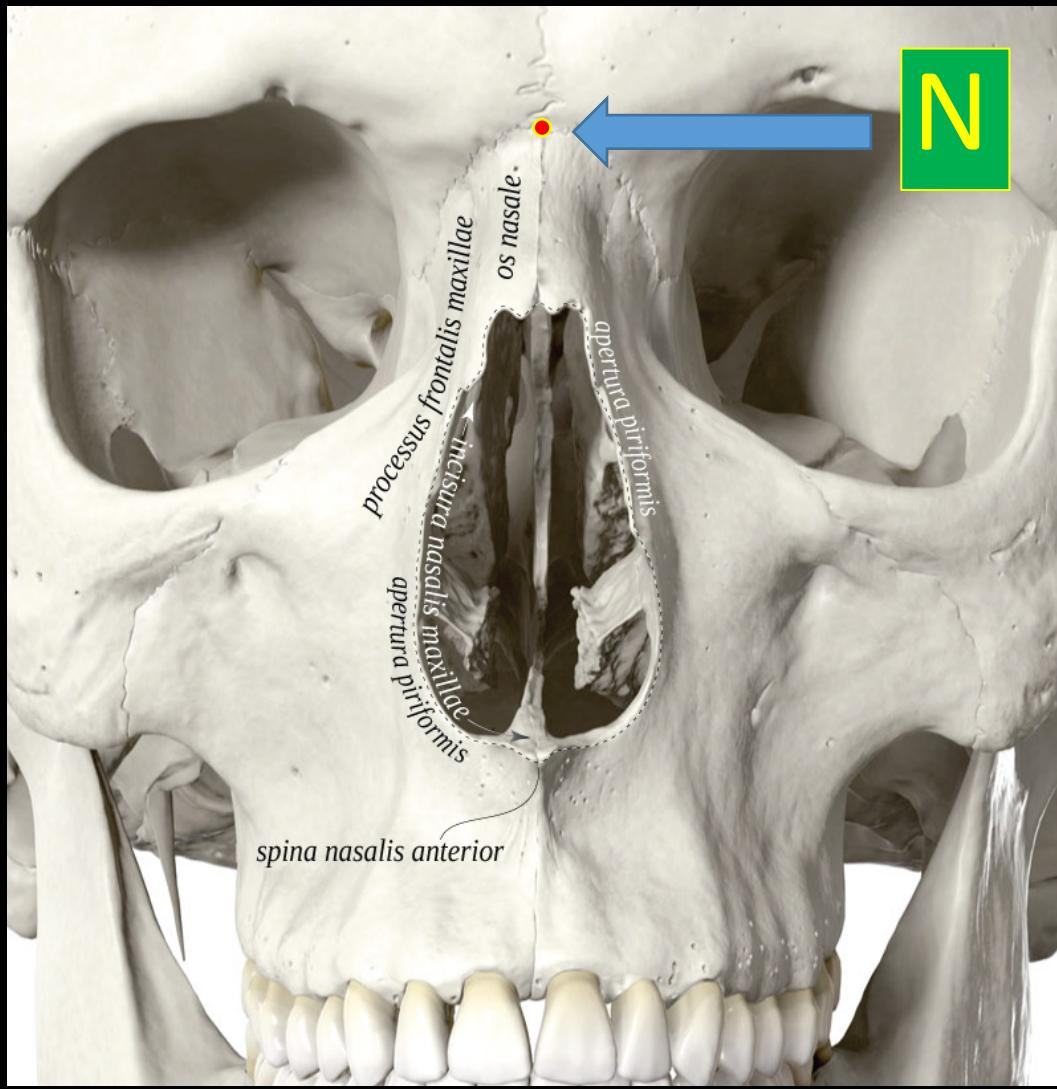

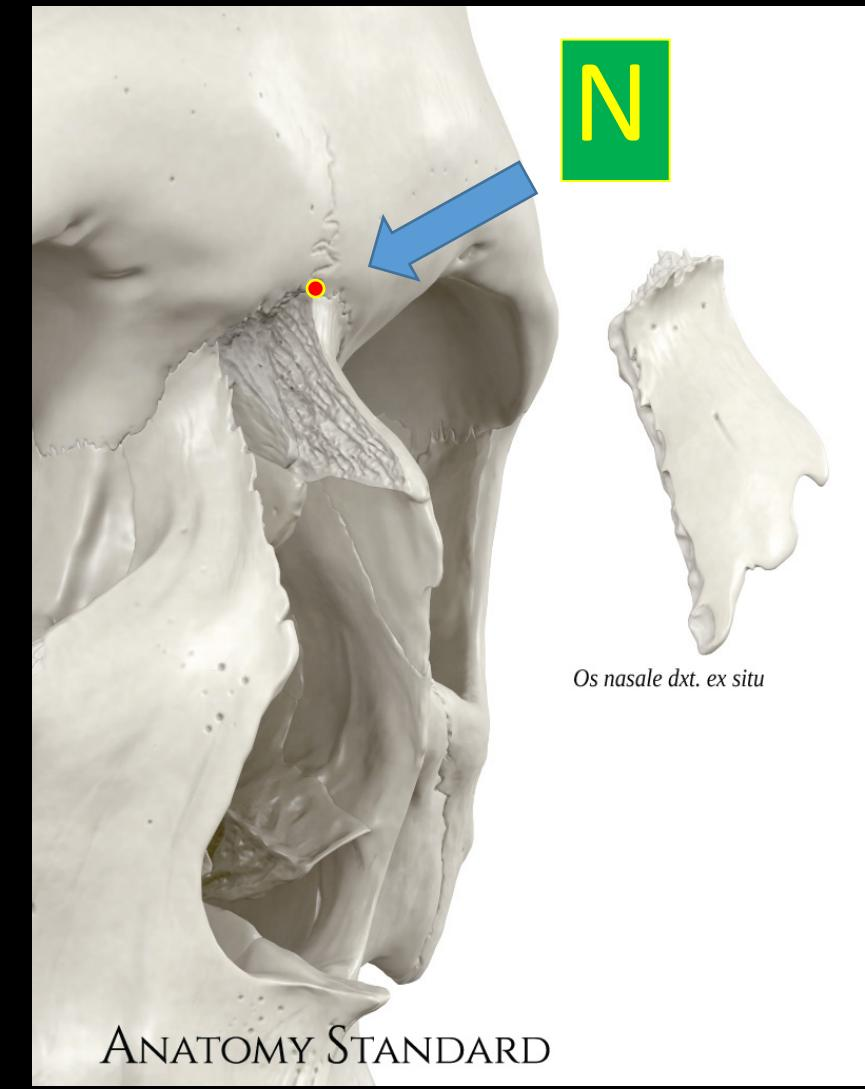

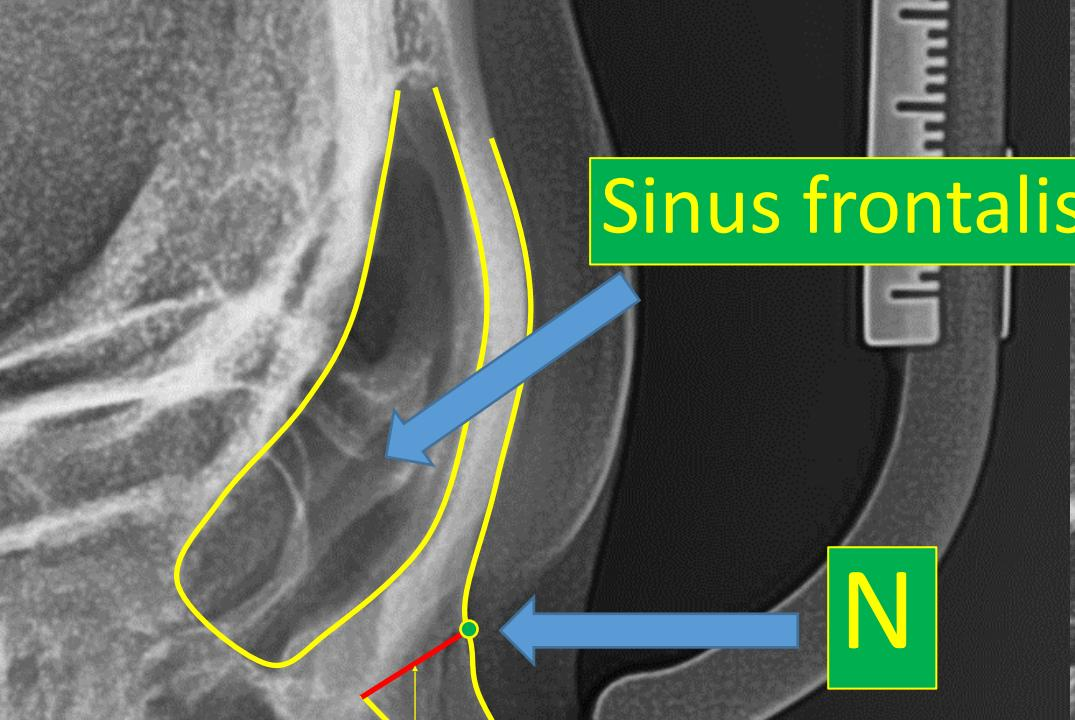

Sinus frontalis



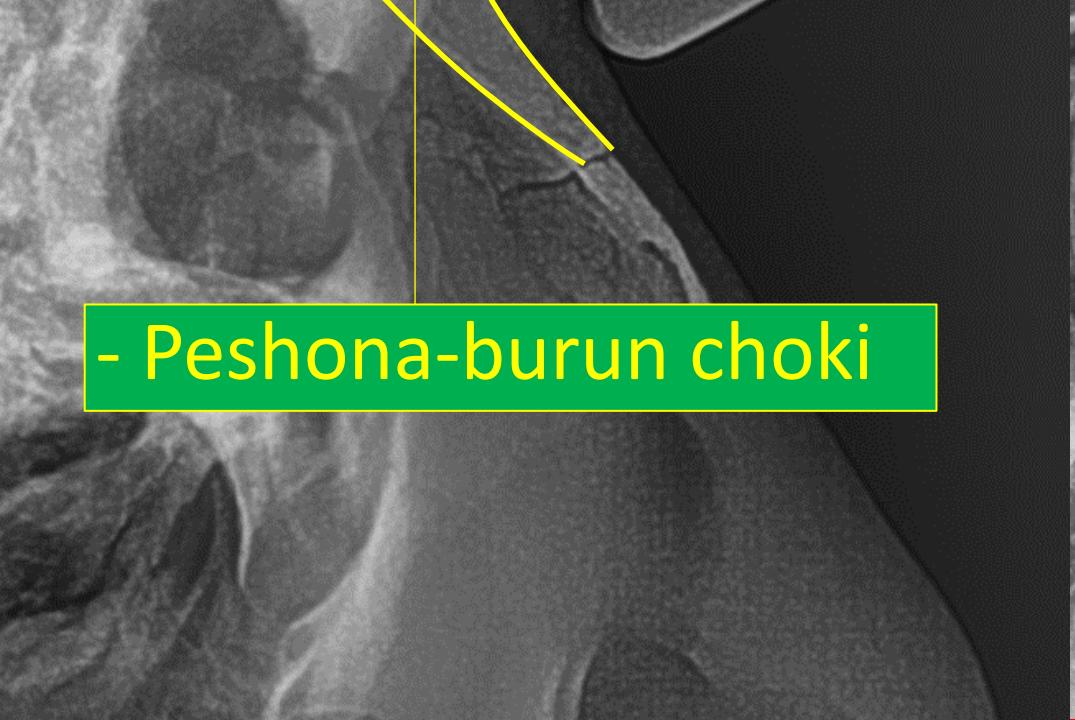

N

- Peshona-burun choki





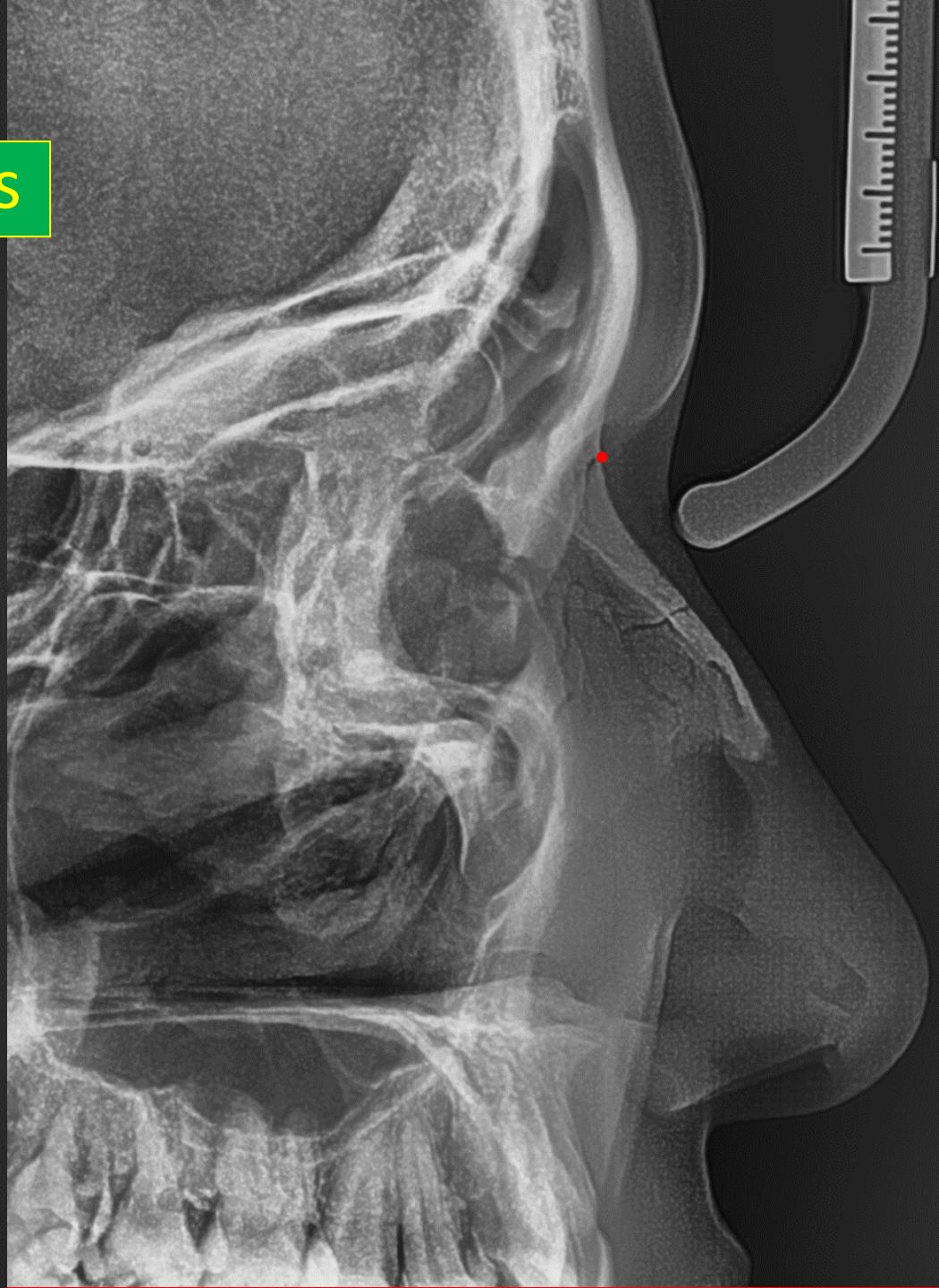

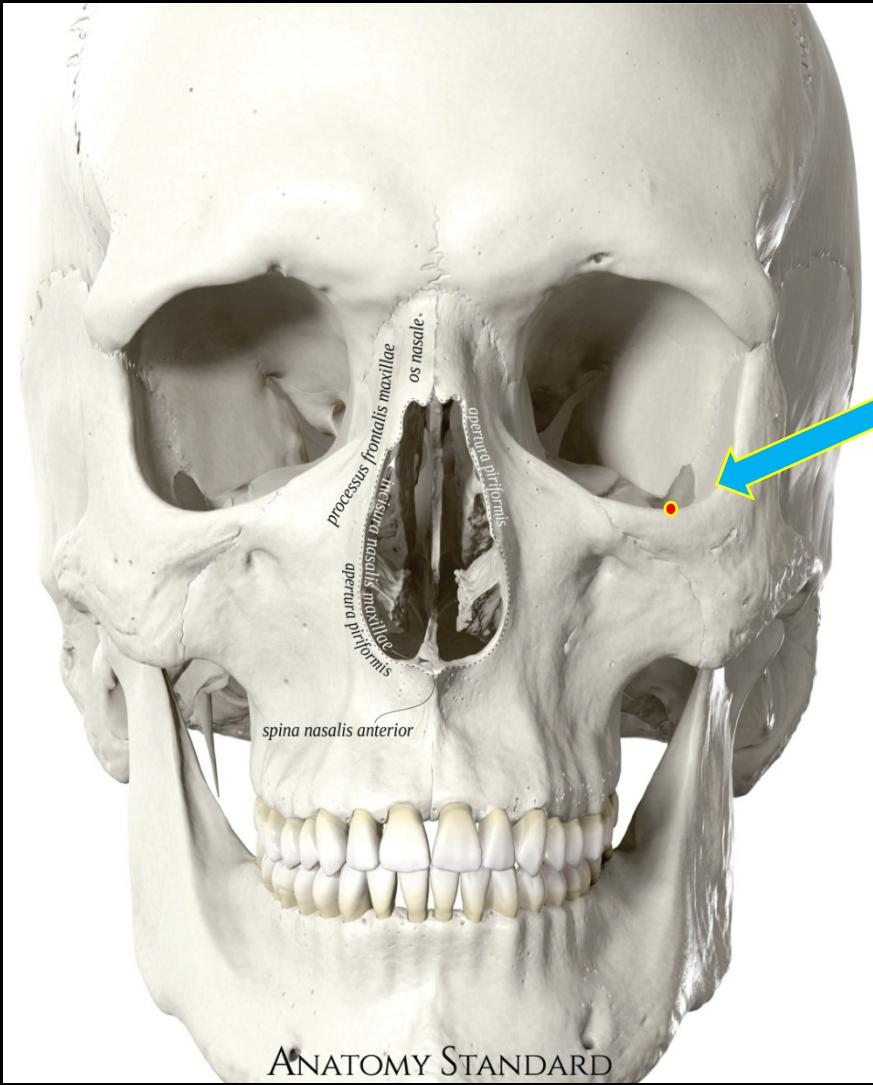

ANATOMY STANDARD

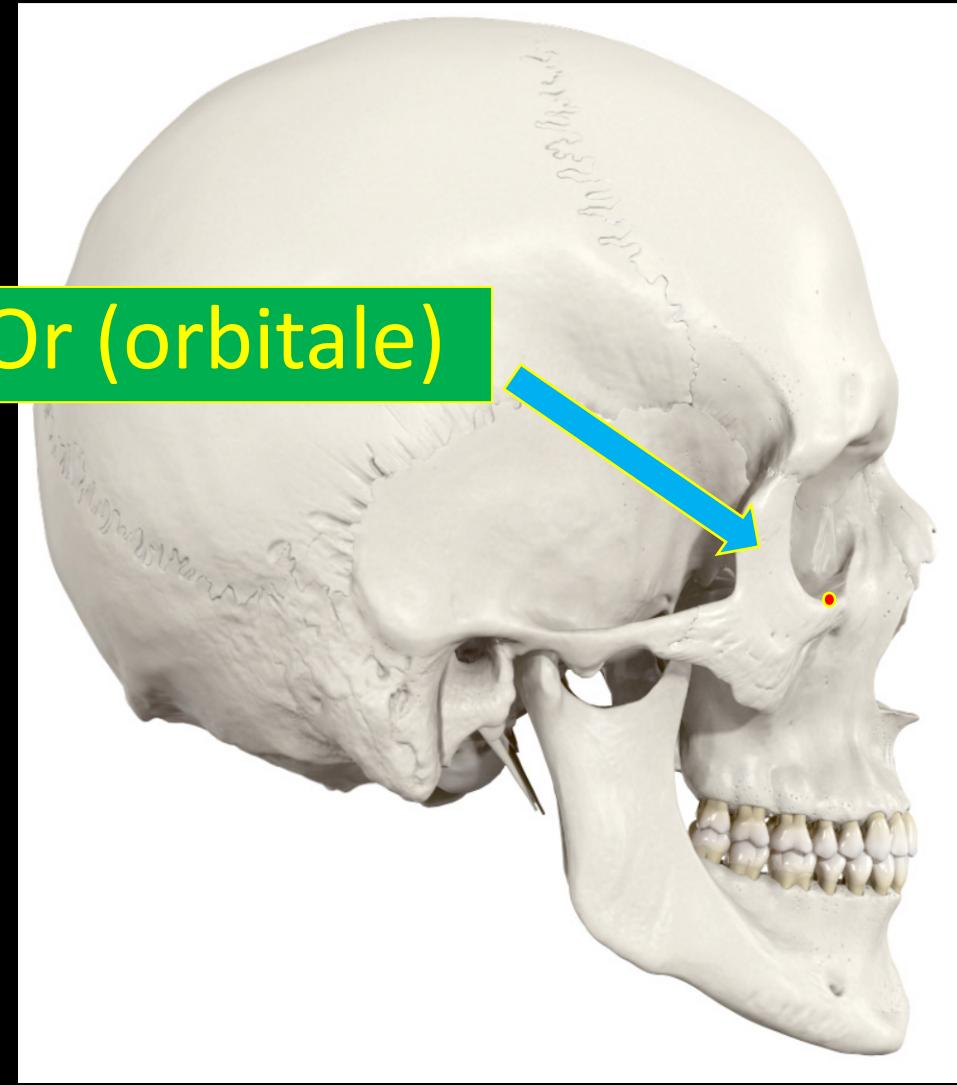

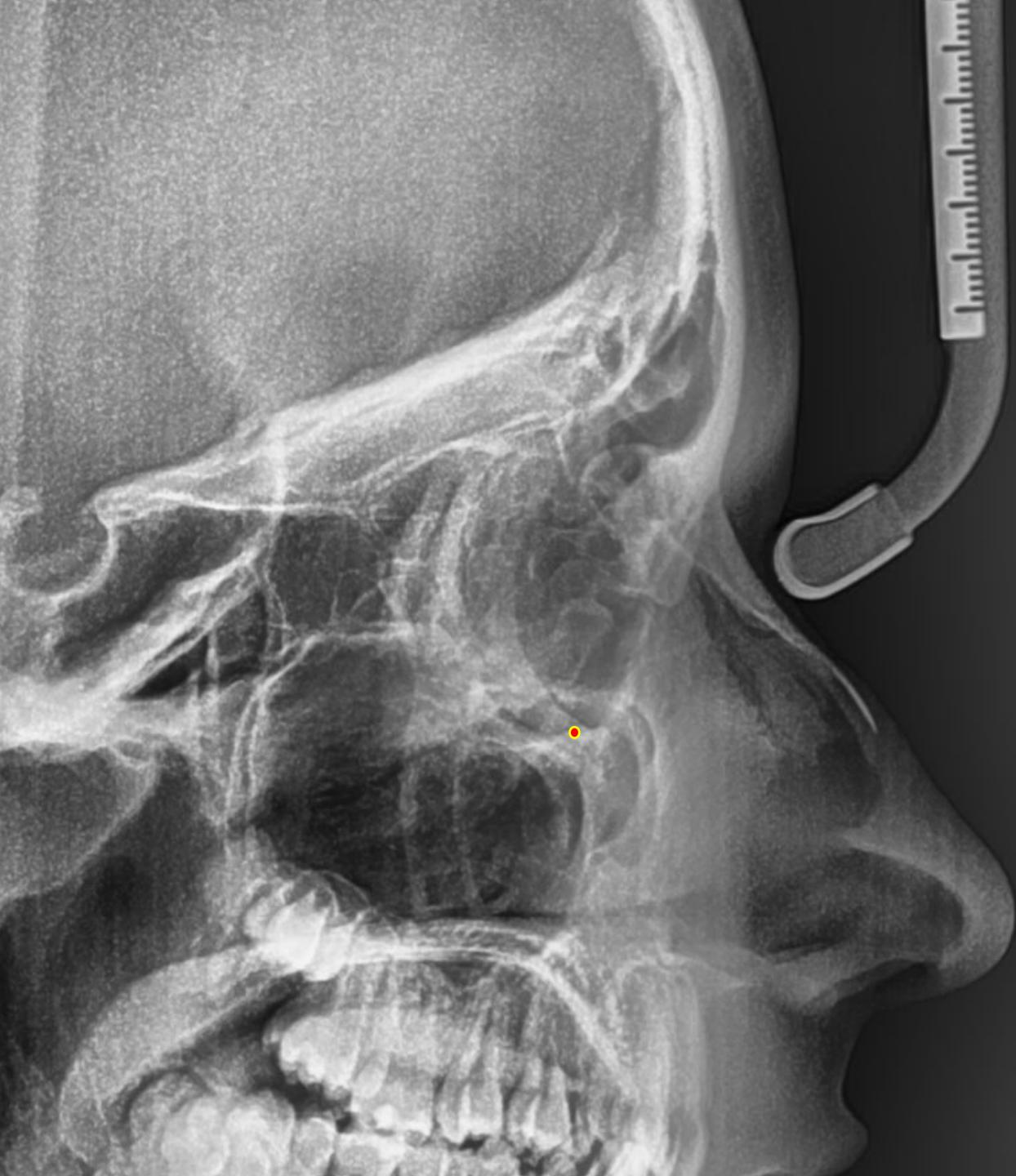

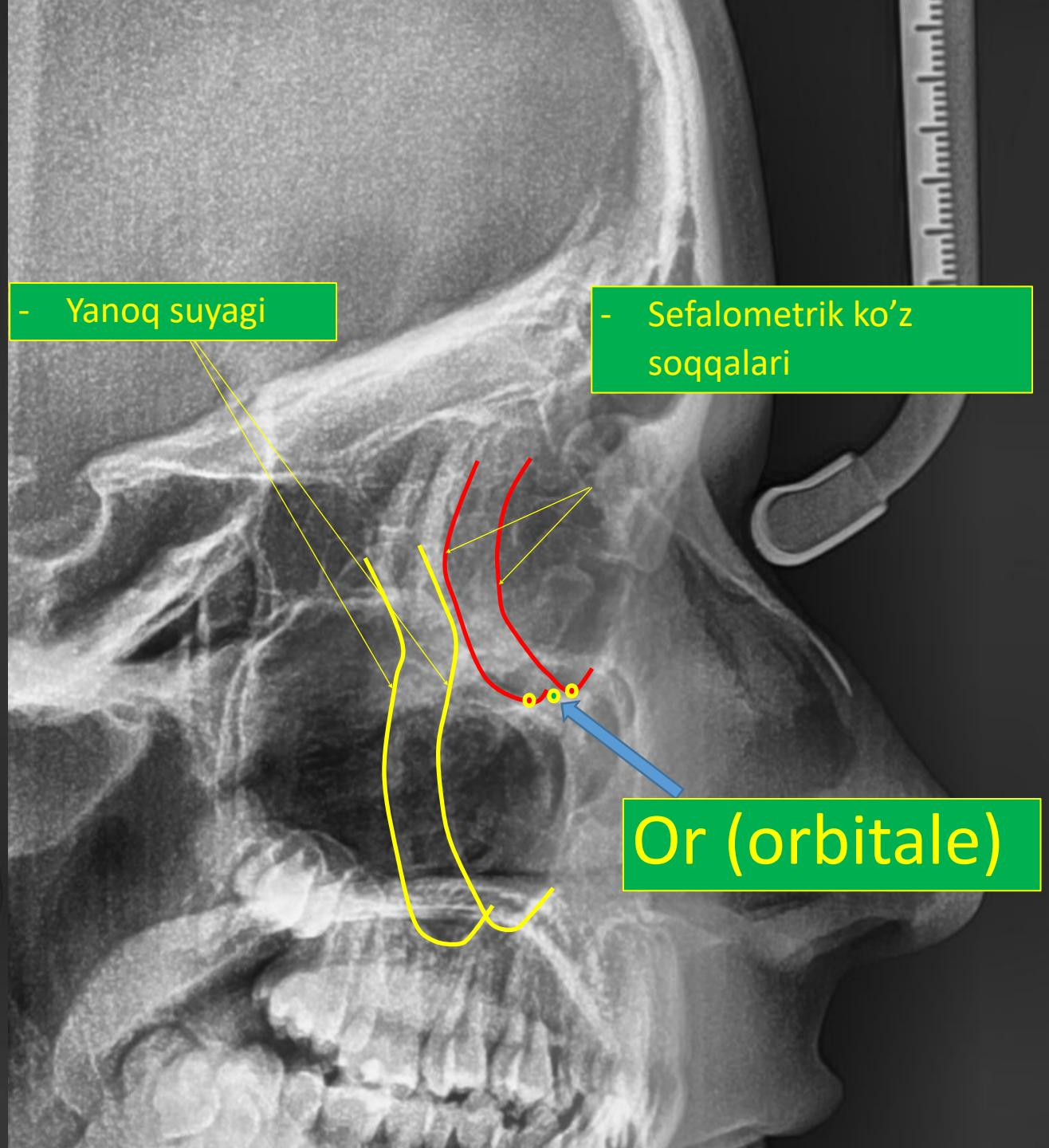

- Yanoq suyagi

- Sefalometrik ko'z  
soqqalari

Or (orbitale)

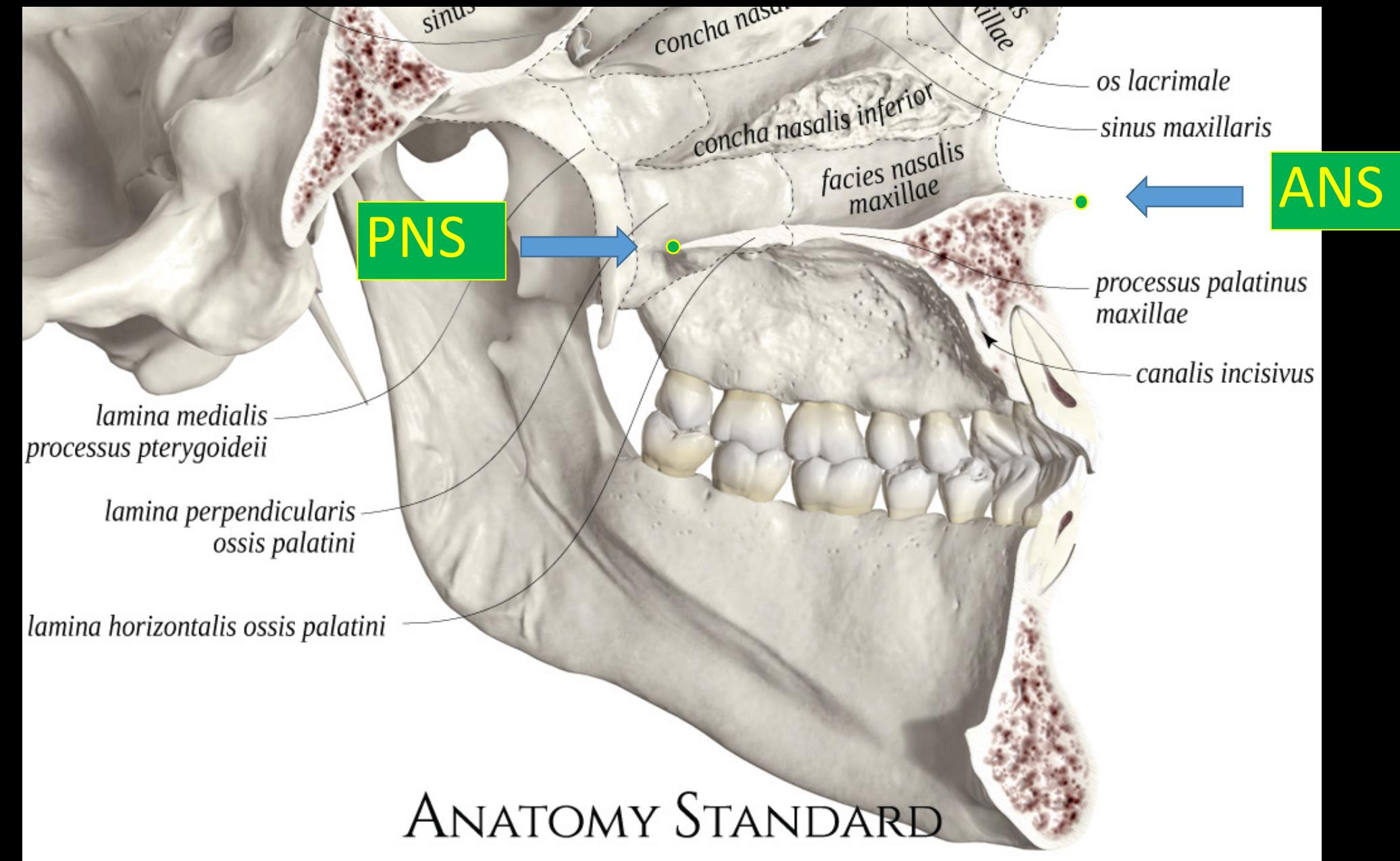

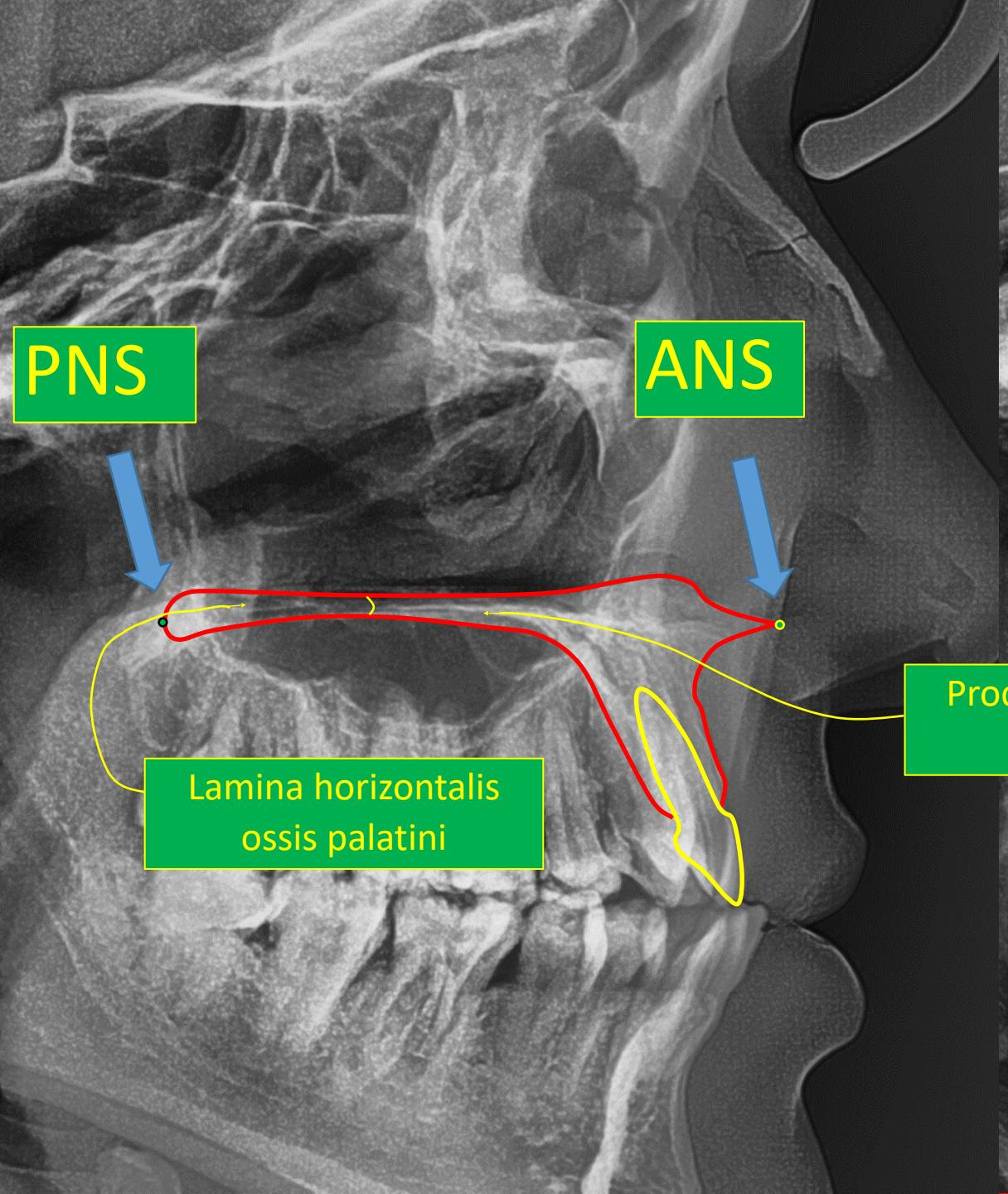

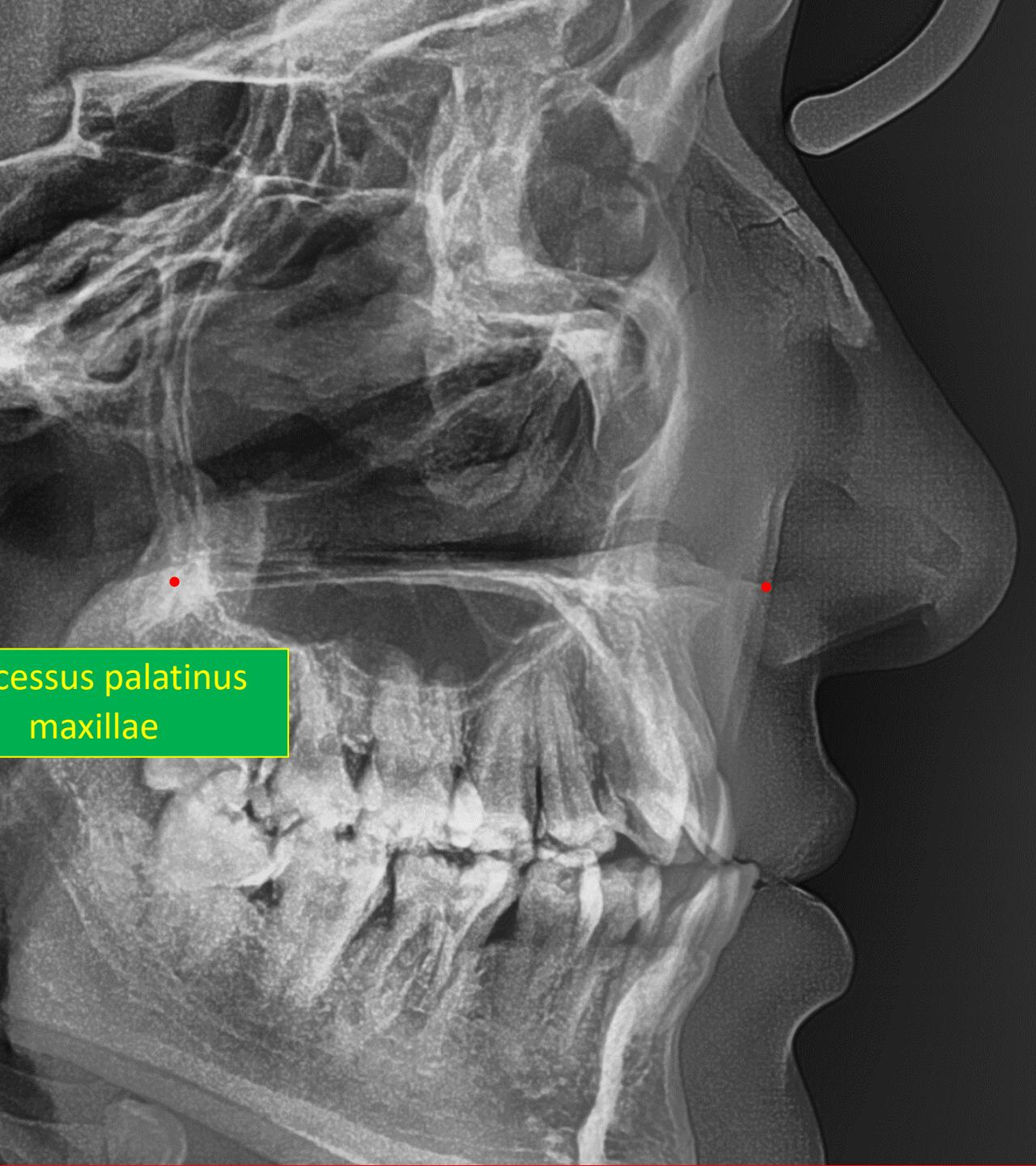

Processus palatinus  
maxillae



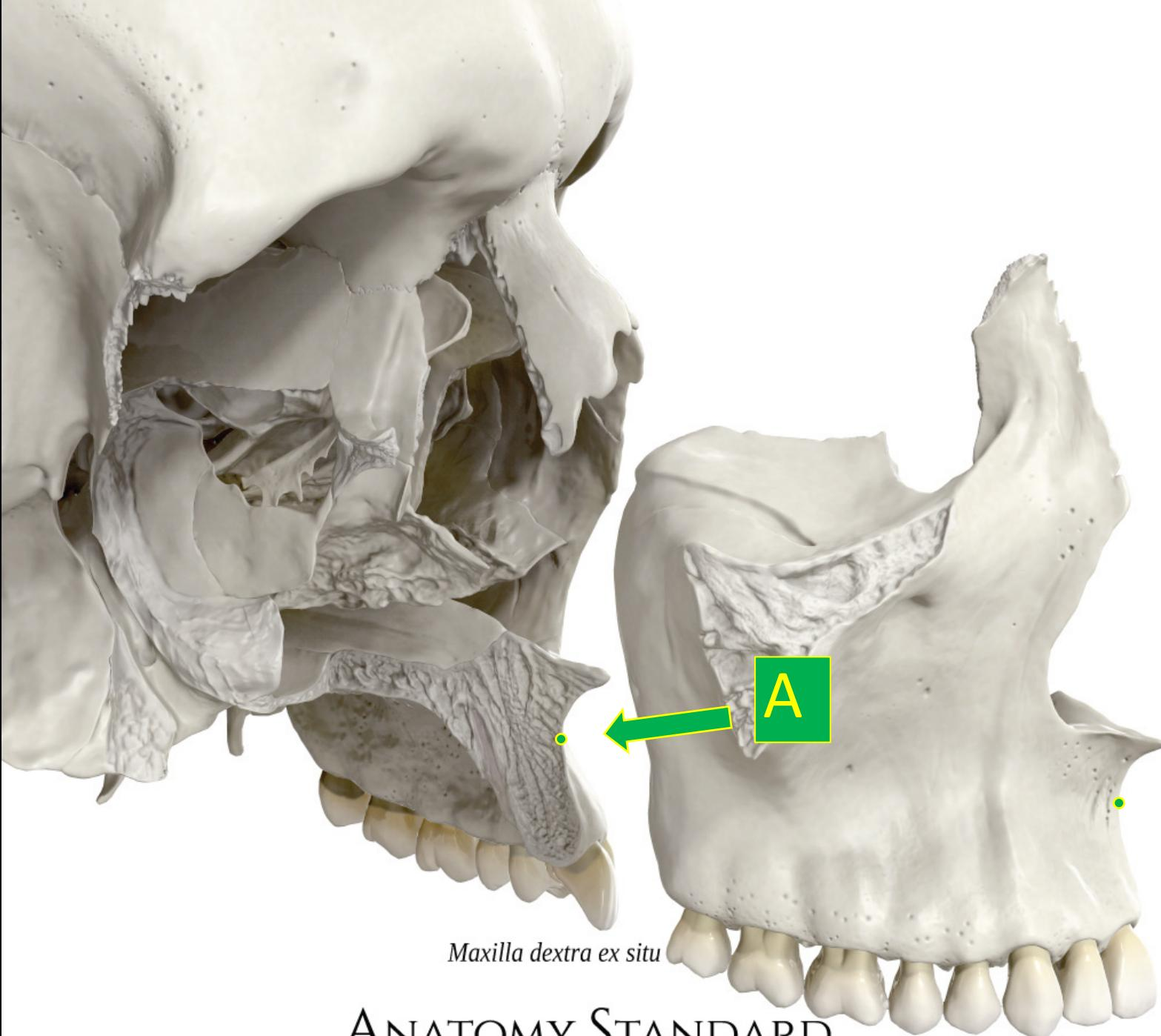

ANATOMY STANDARD



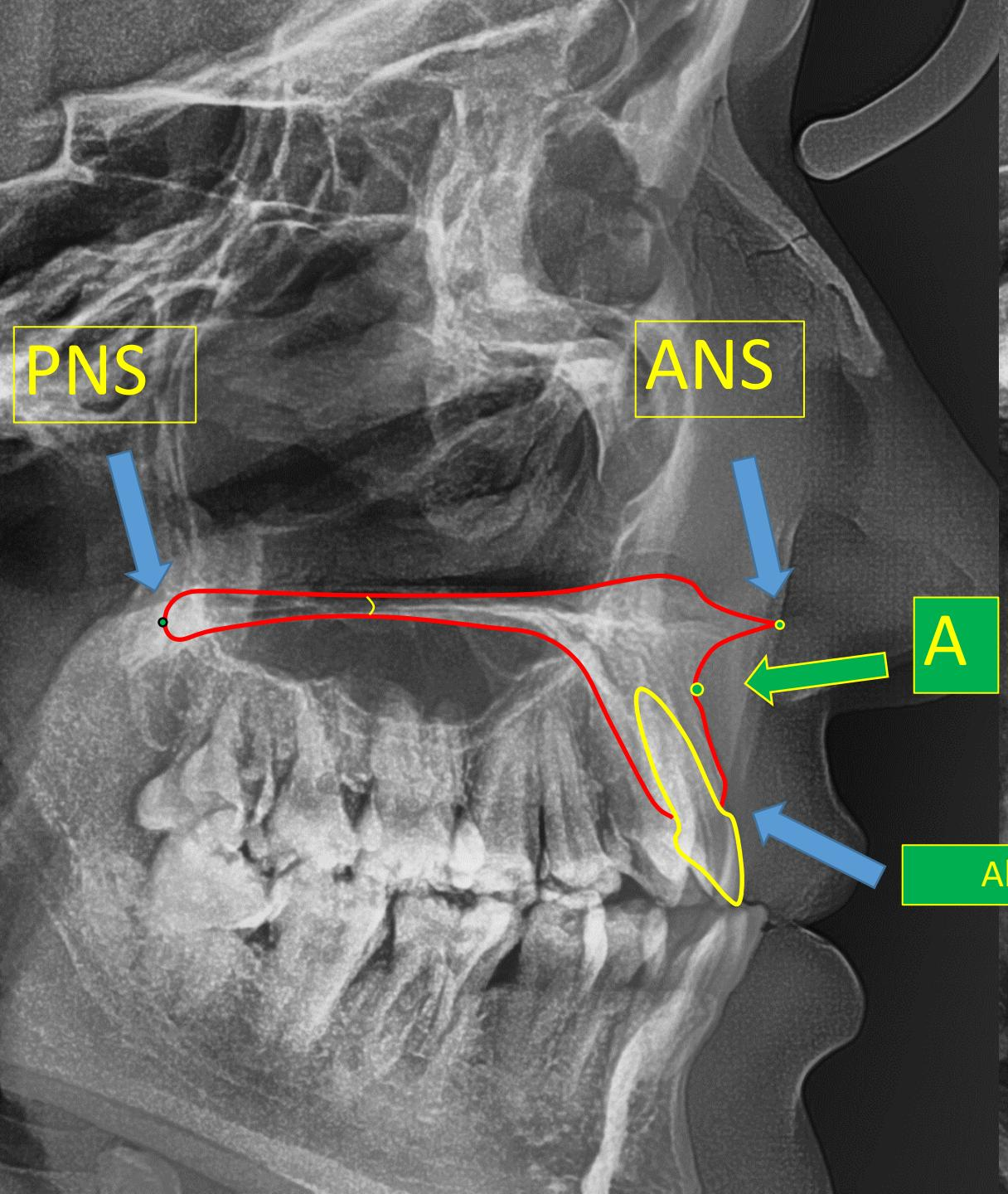

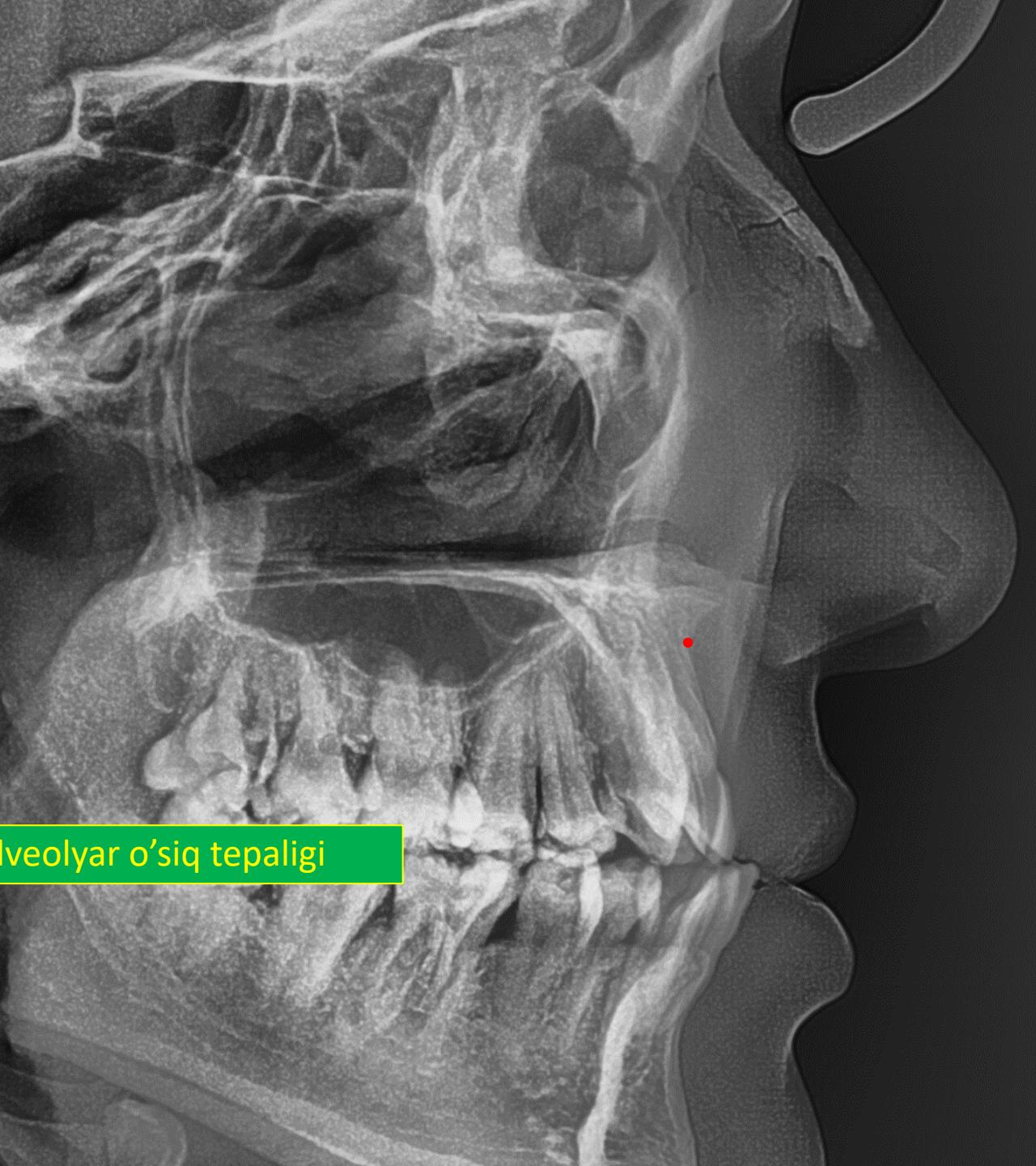

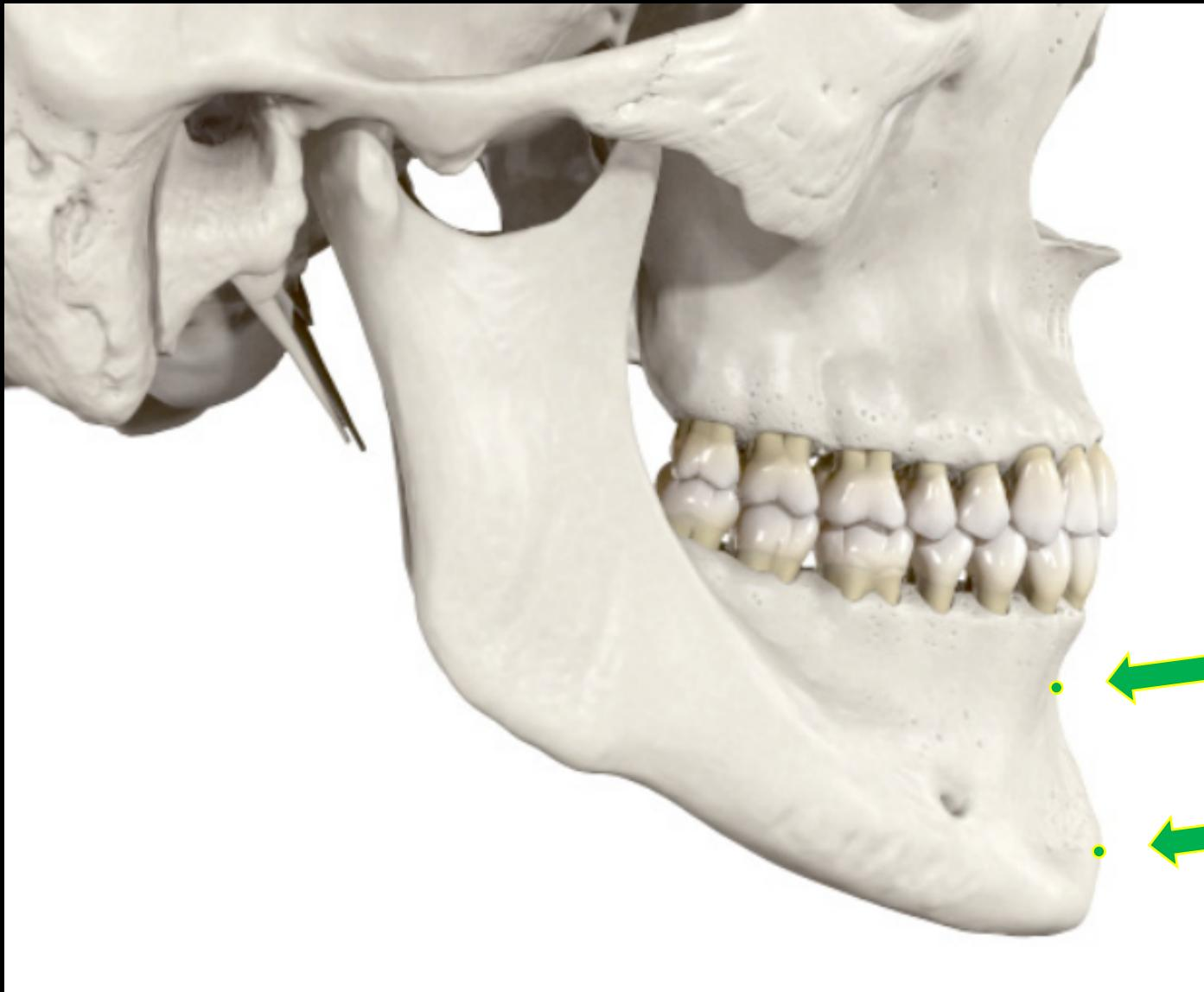

B

Pog

- Pastki markaziy kurak tishlarining oldinroqda joylashgani

- Simfiz

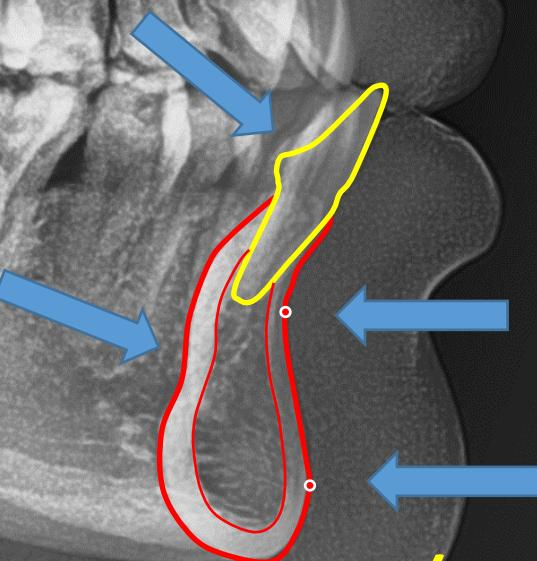

B  
Pog  
(pogonion)

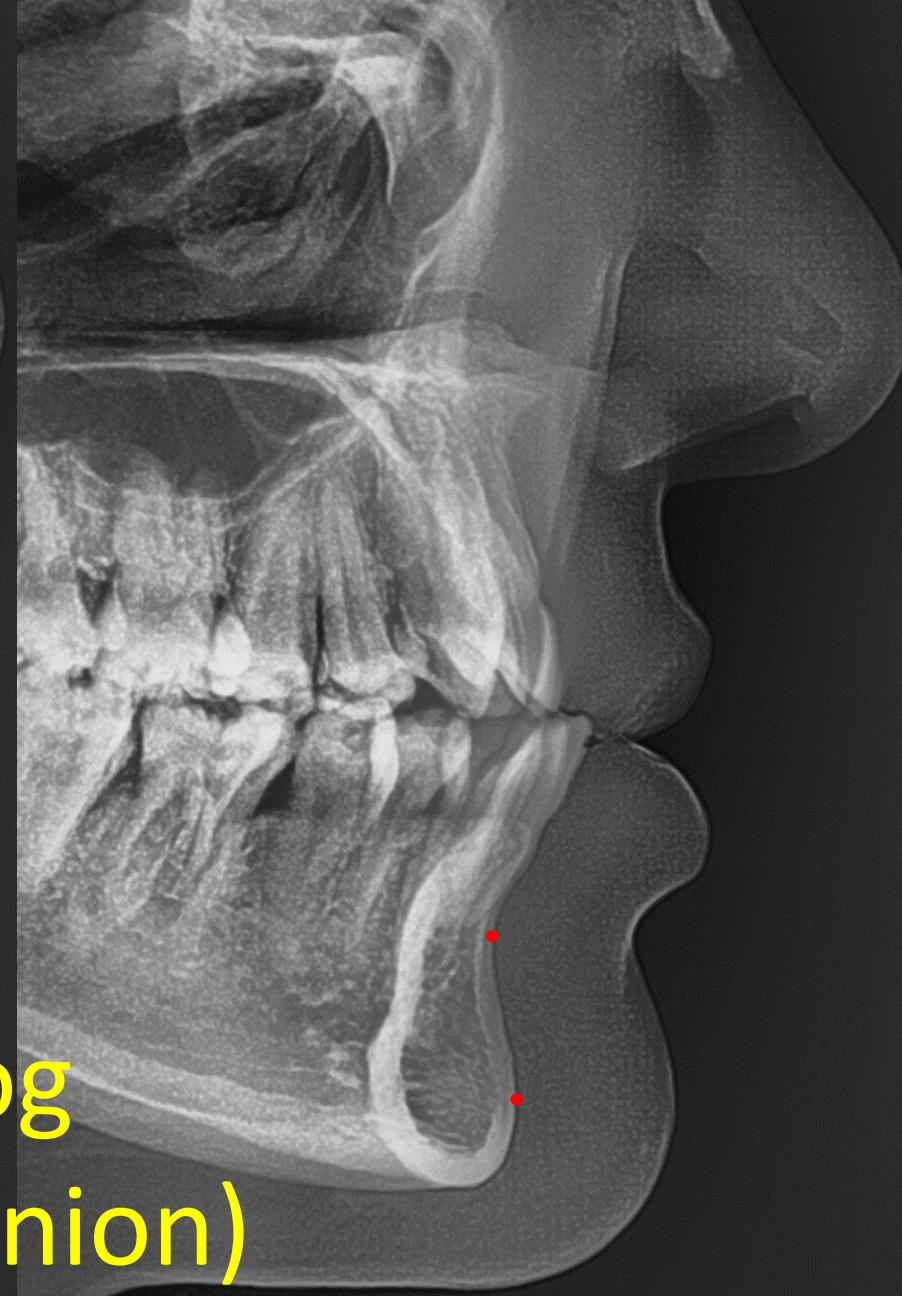

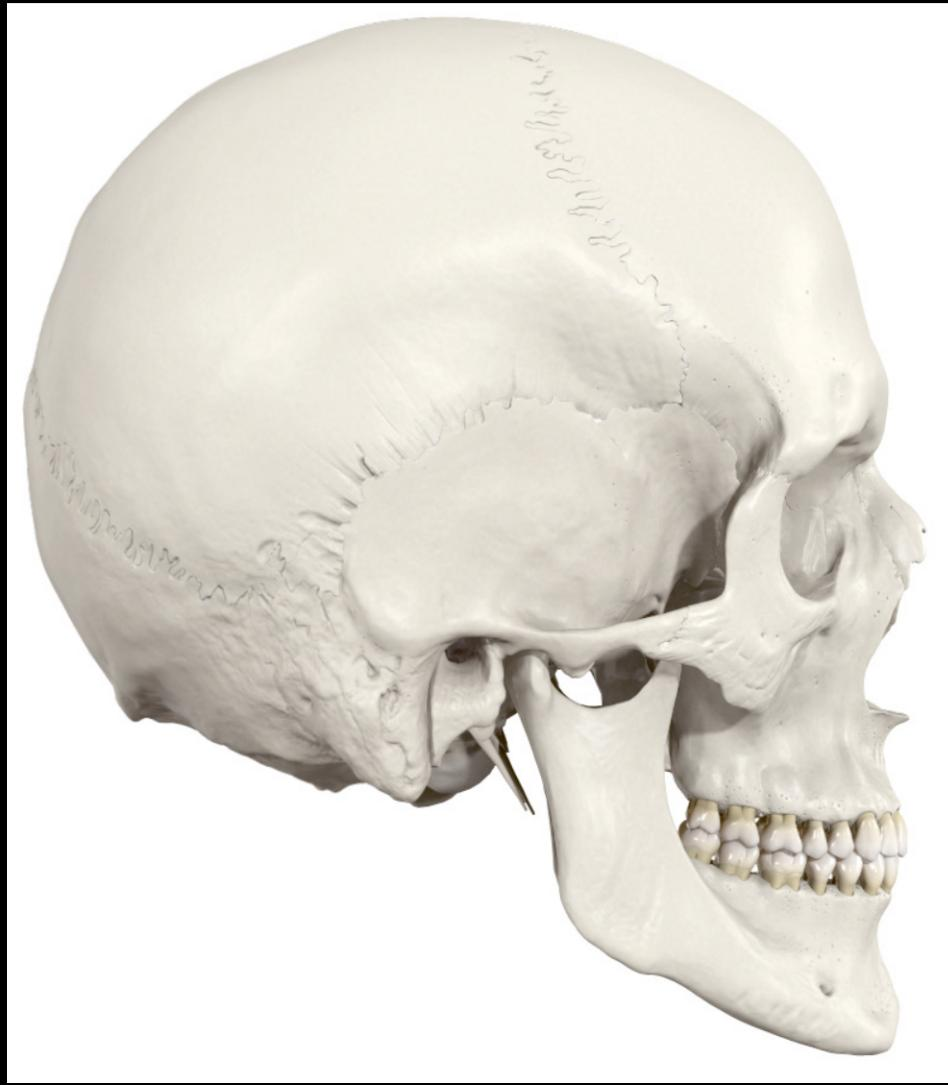

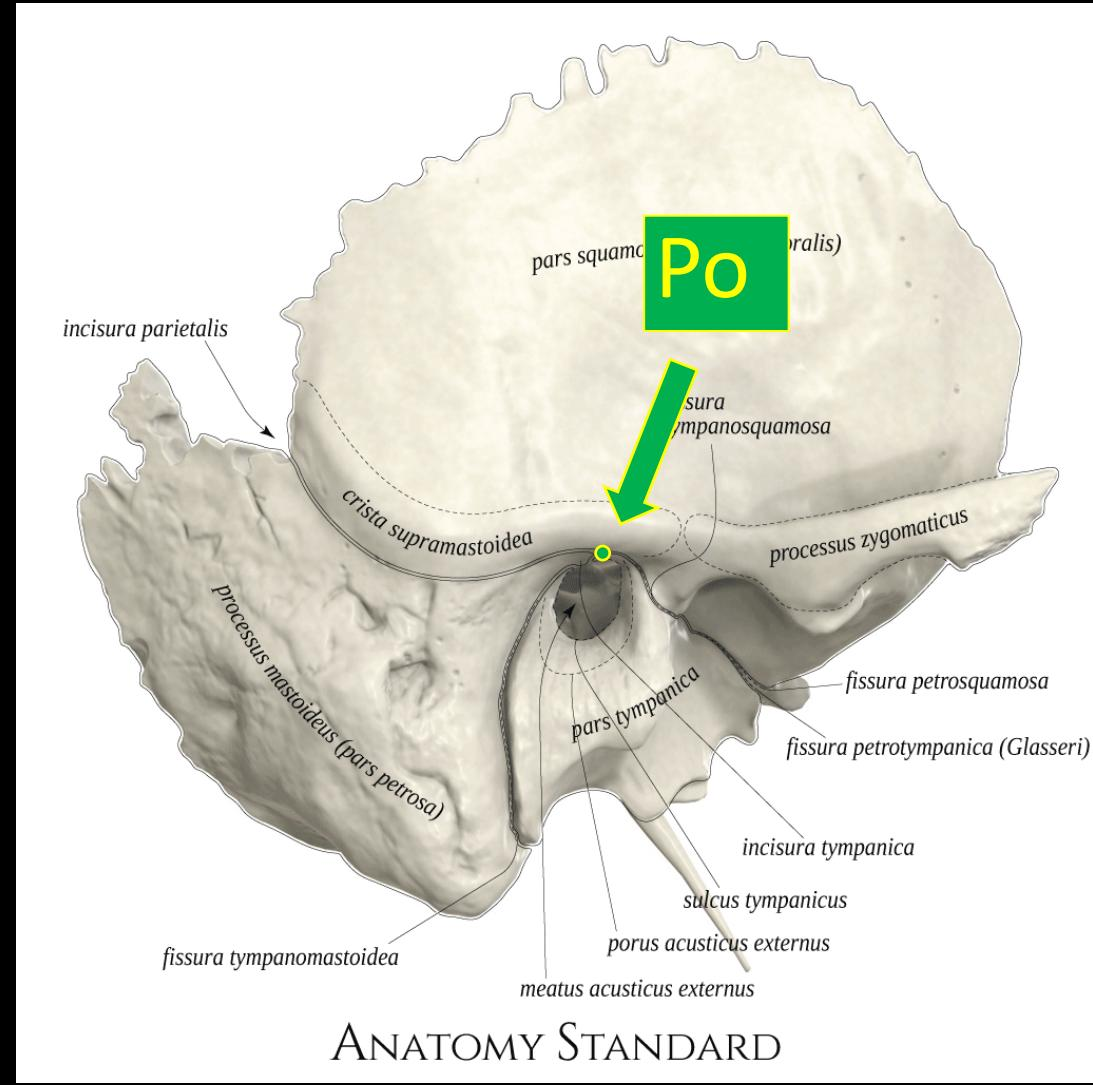

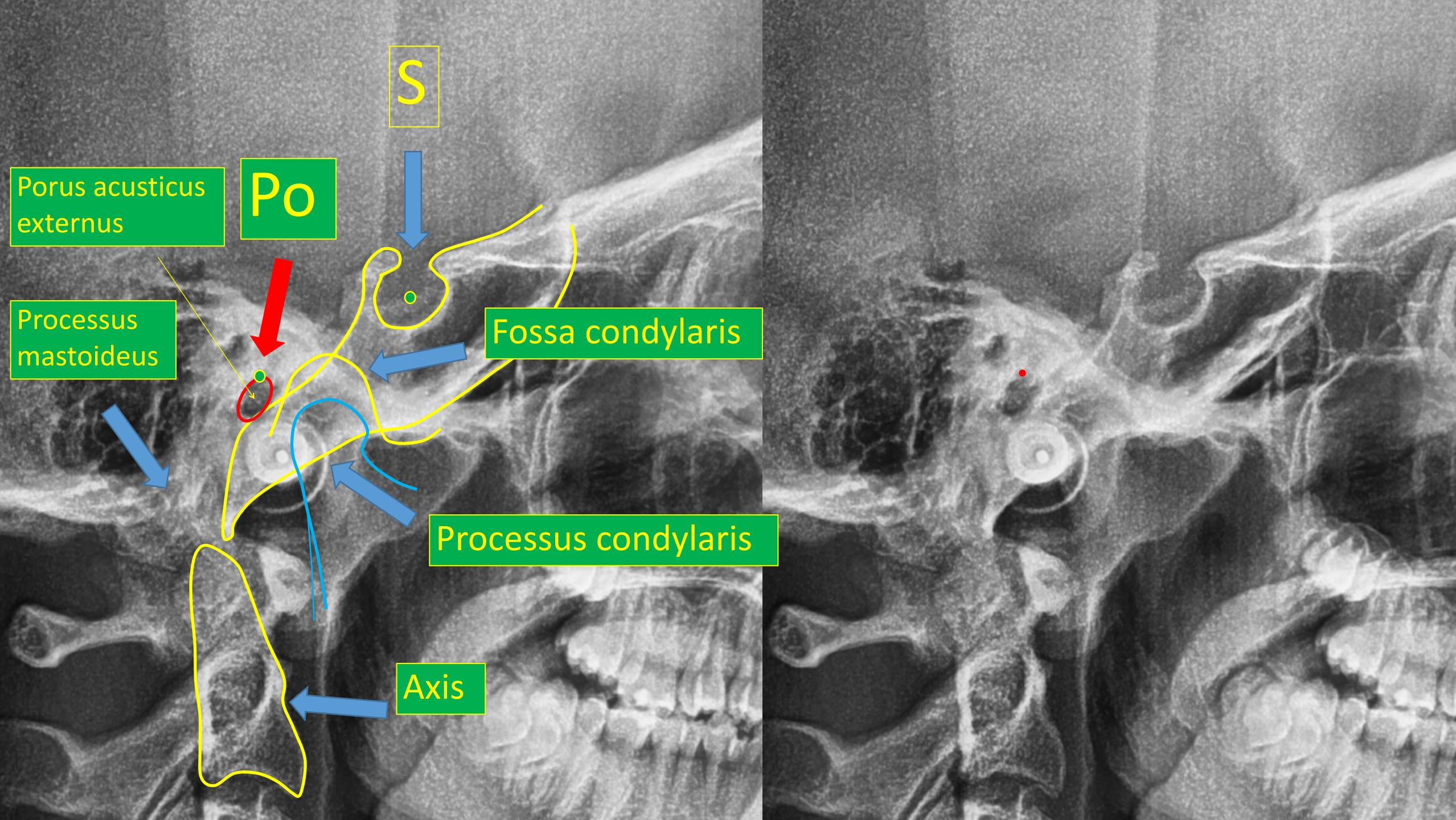

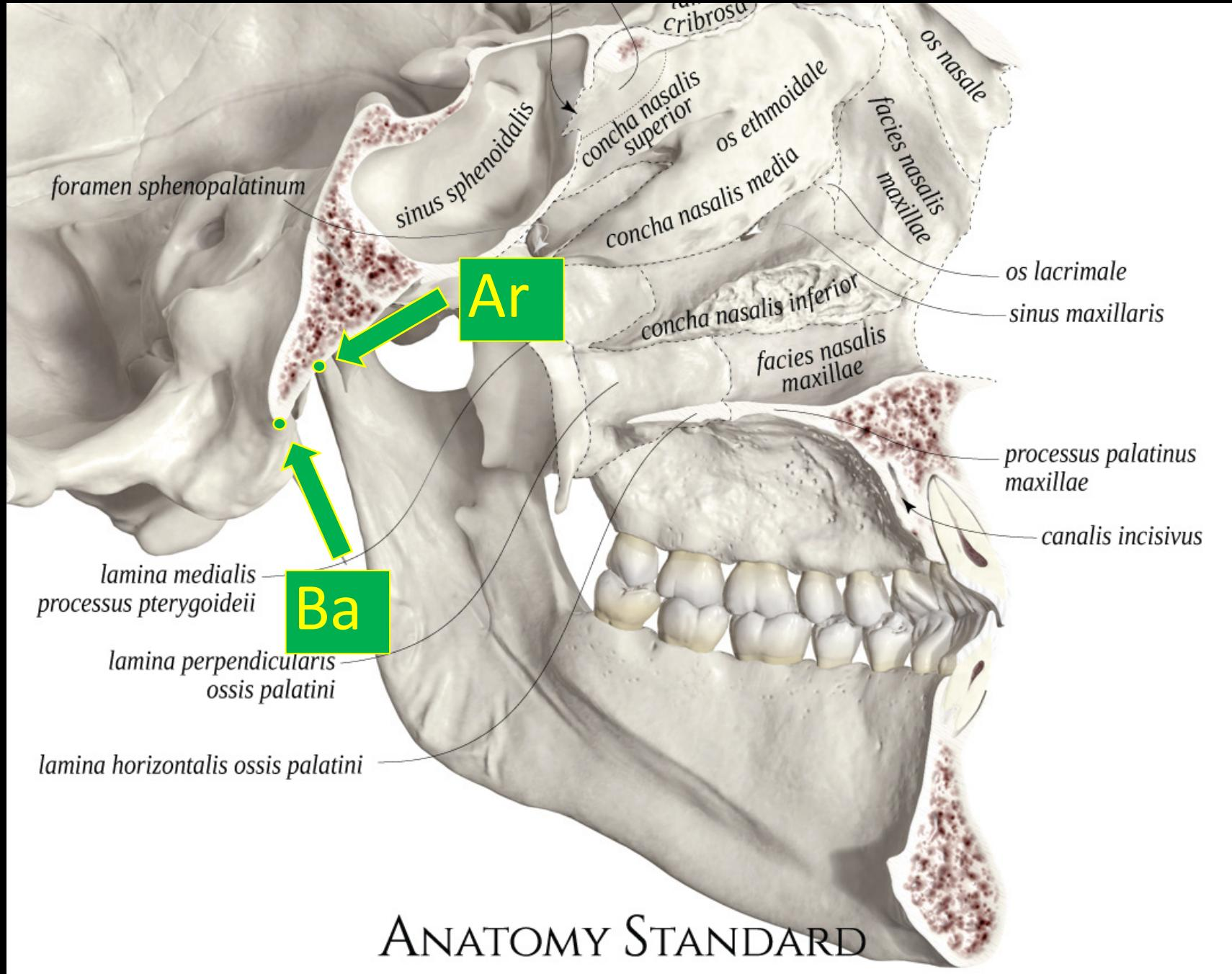

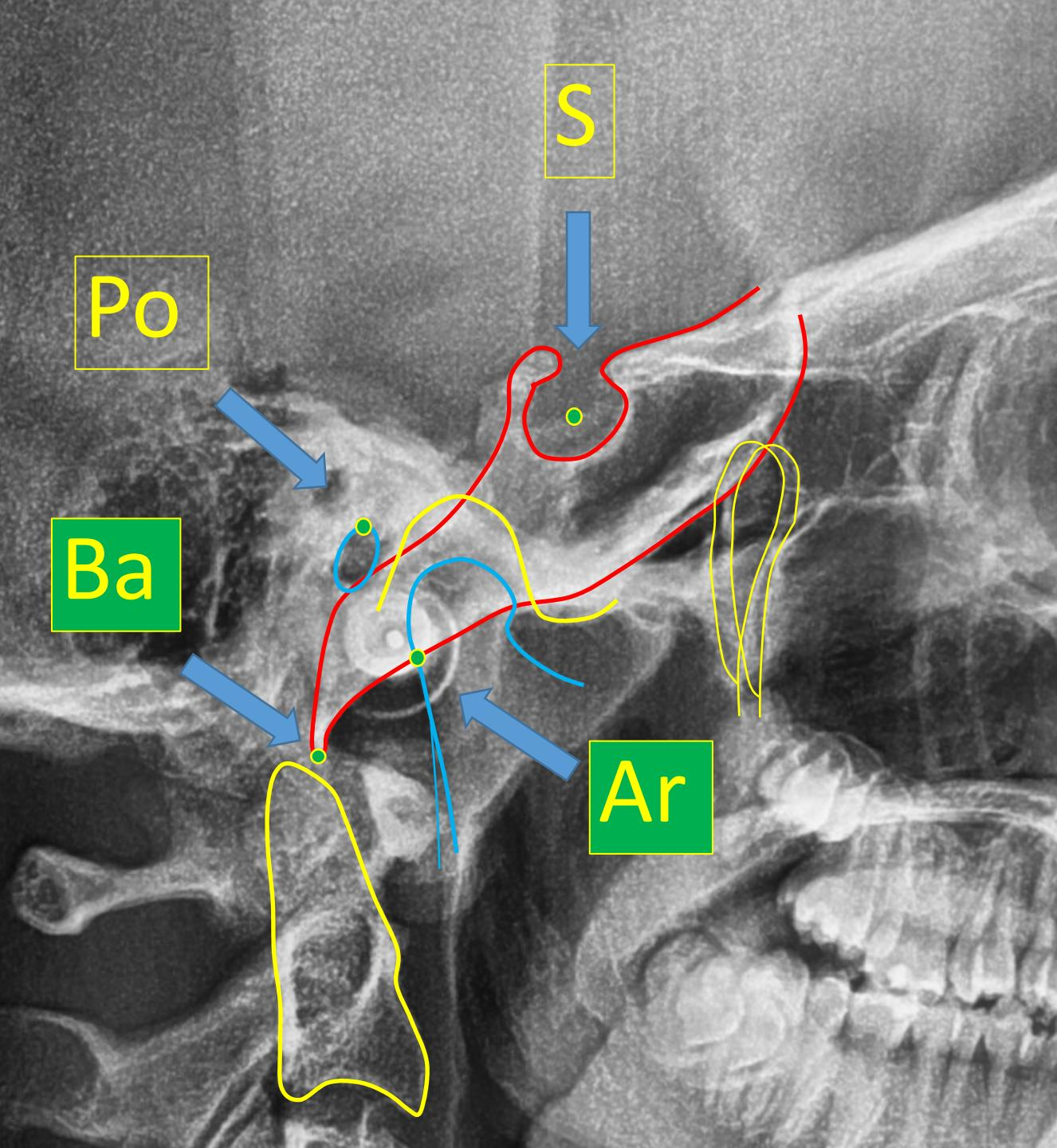

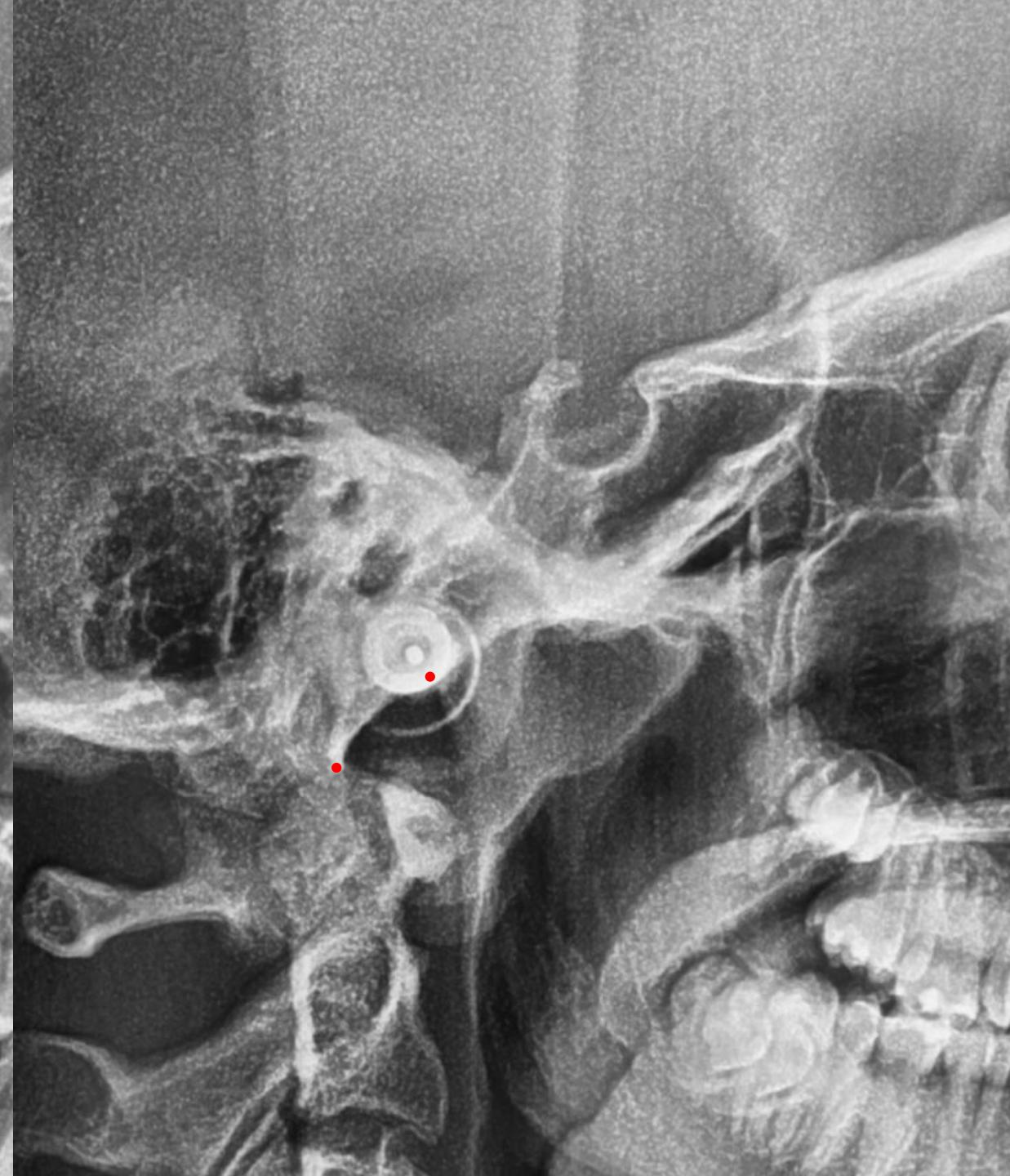

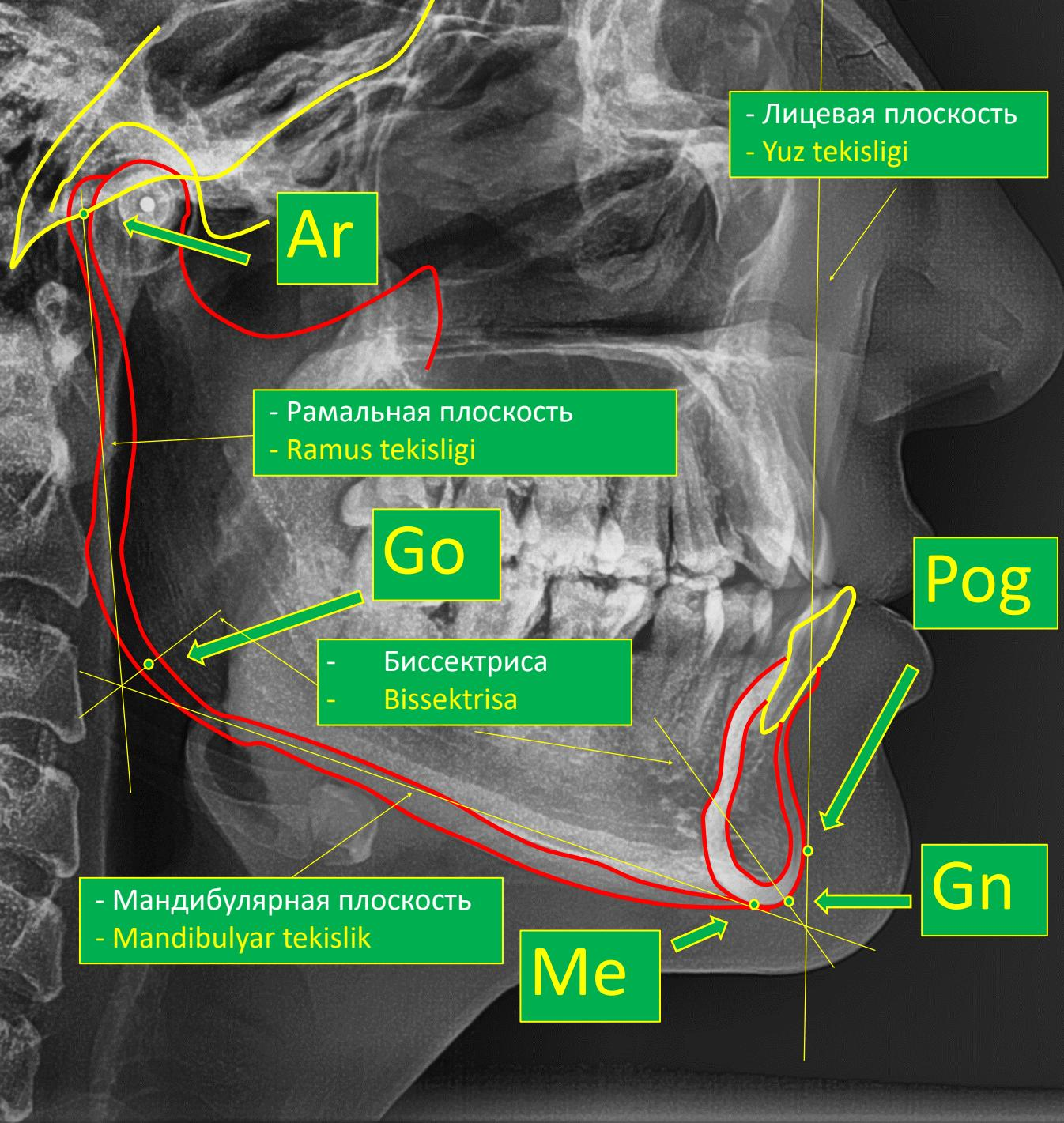

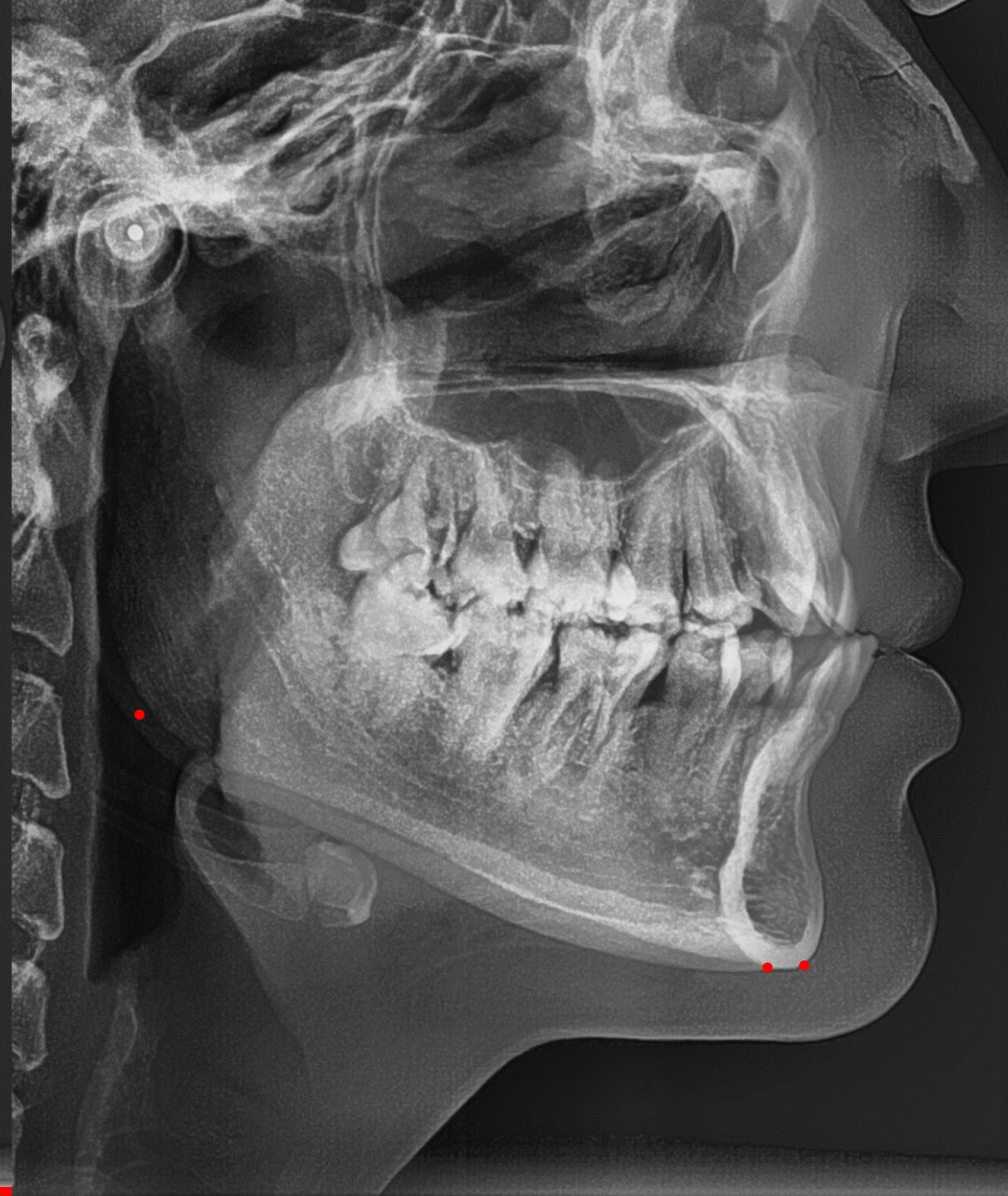

PNS

ANS

- Наиболее передние из верхних и нижних центральных резцов  
- Pastki va yuqirigi markaziy kurak tishlarining oldinroqda joylashgani

- Симфиз  
- Simfiz

UIA

UIT

LIT

LIA







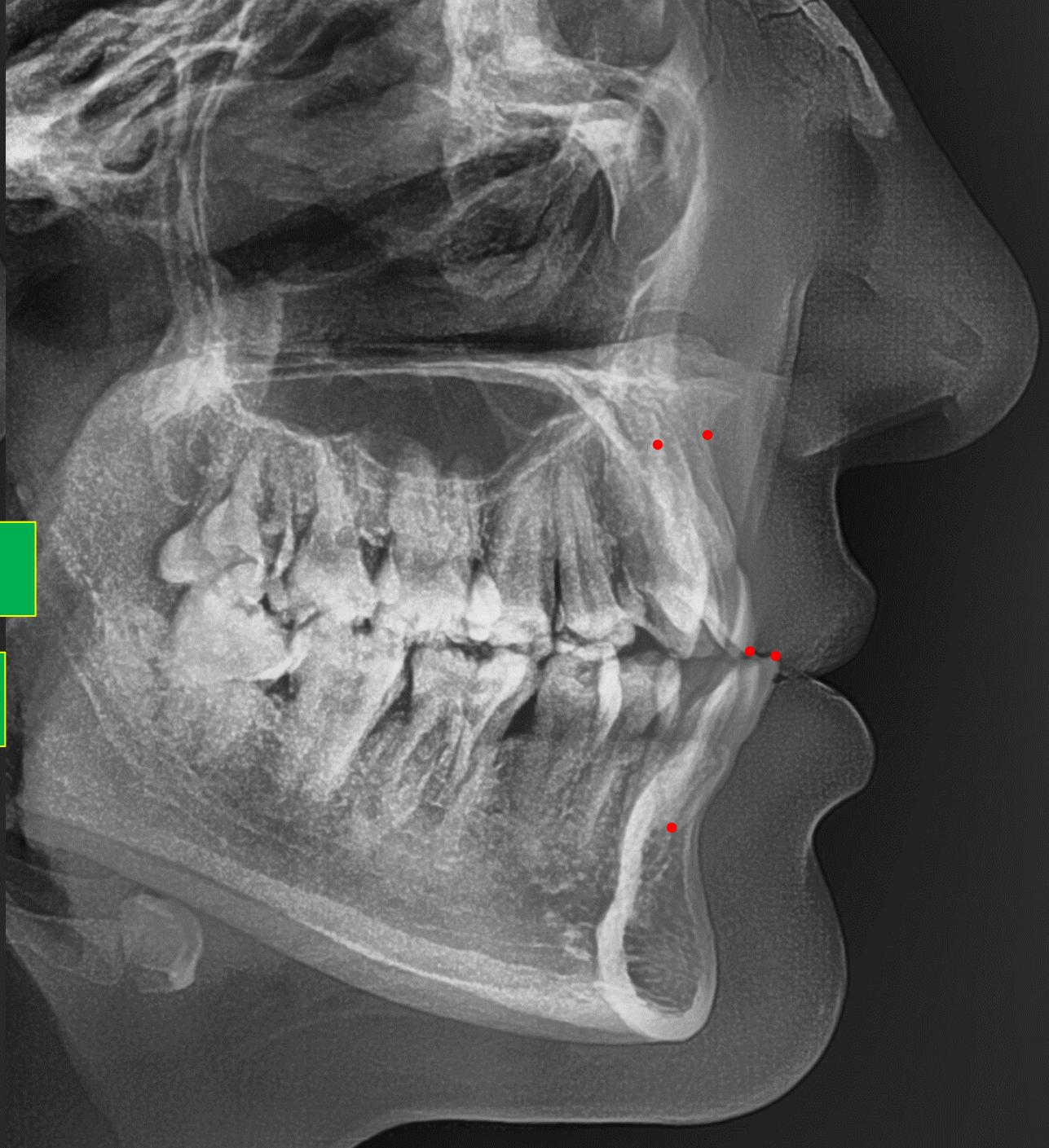

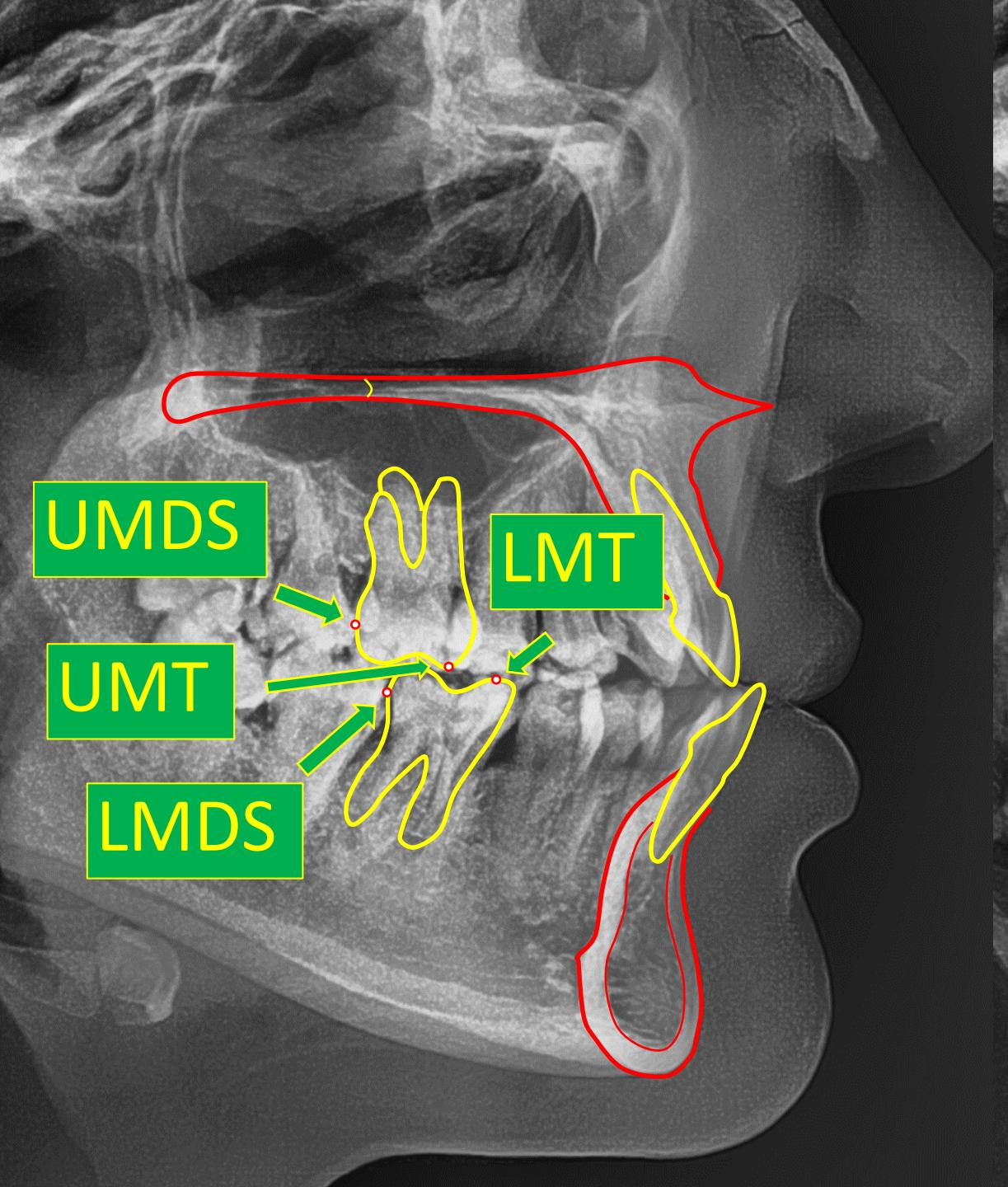

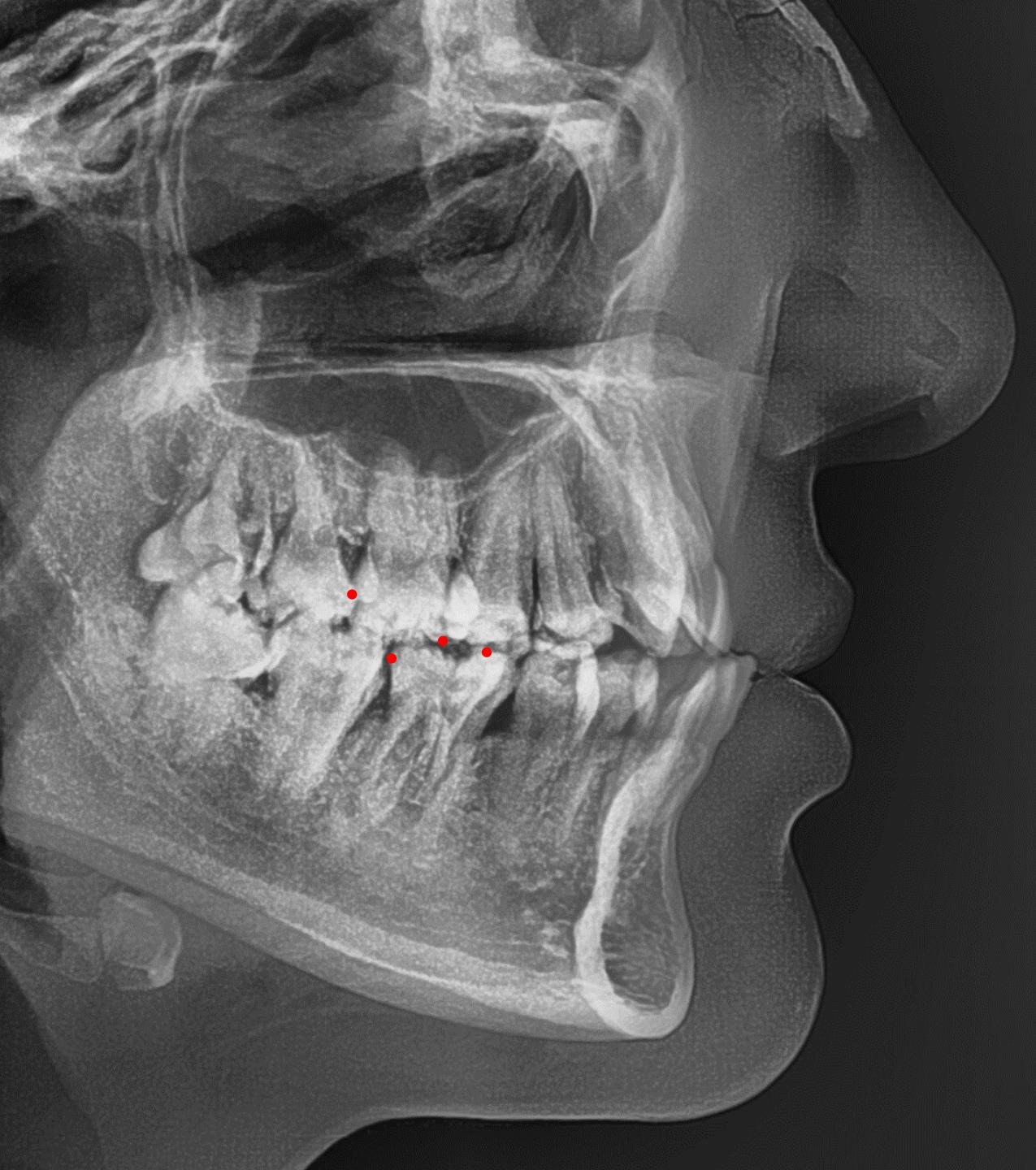

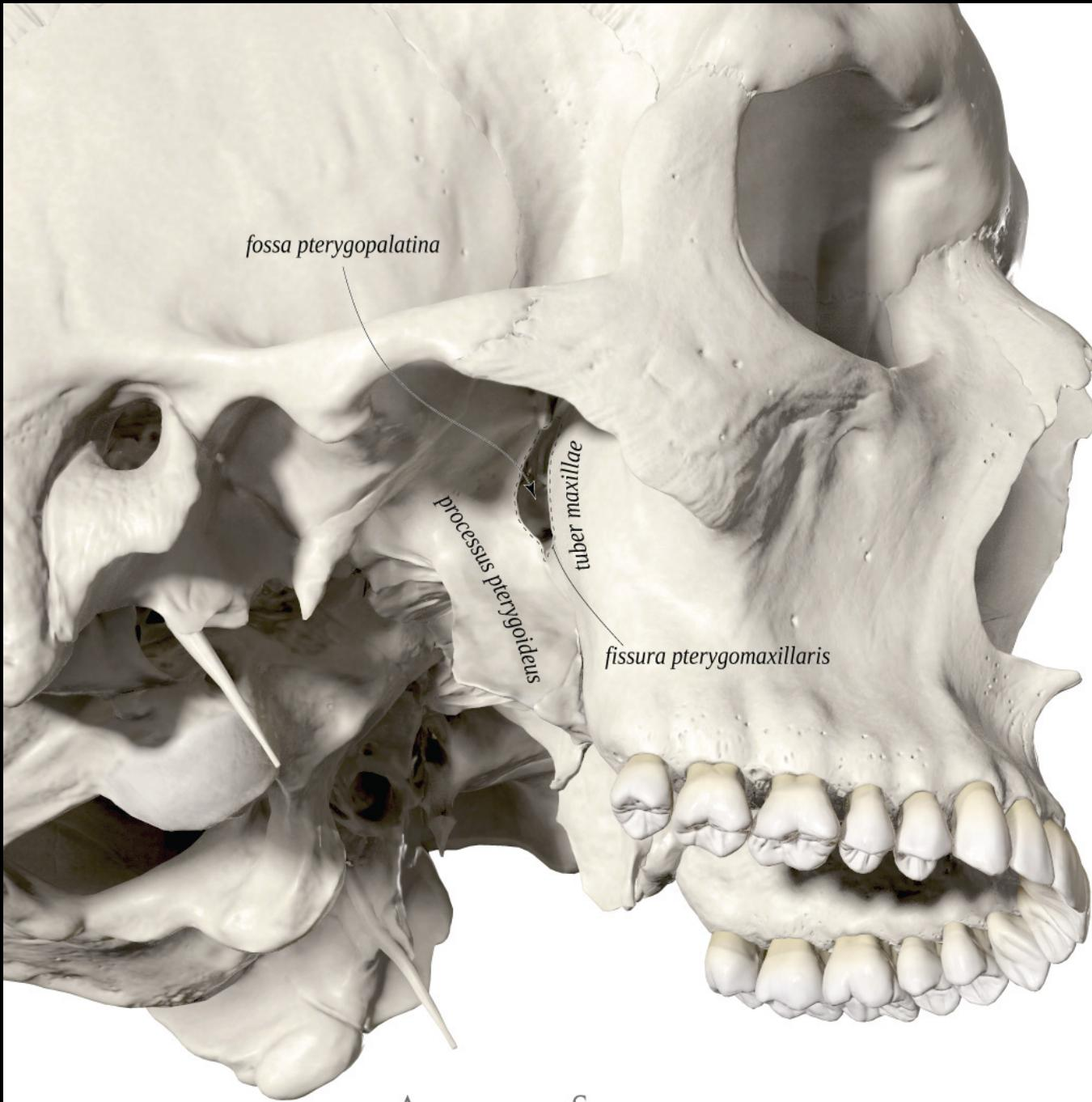

ANATOMY STANDARD



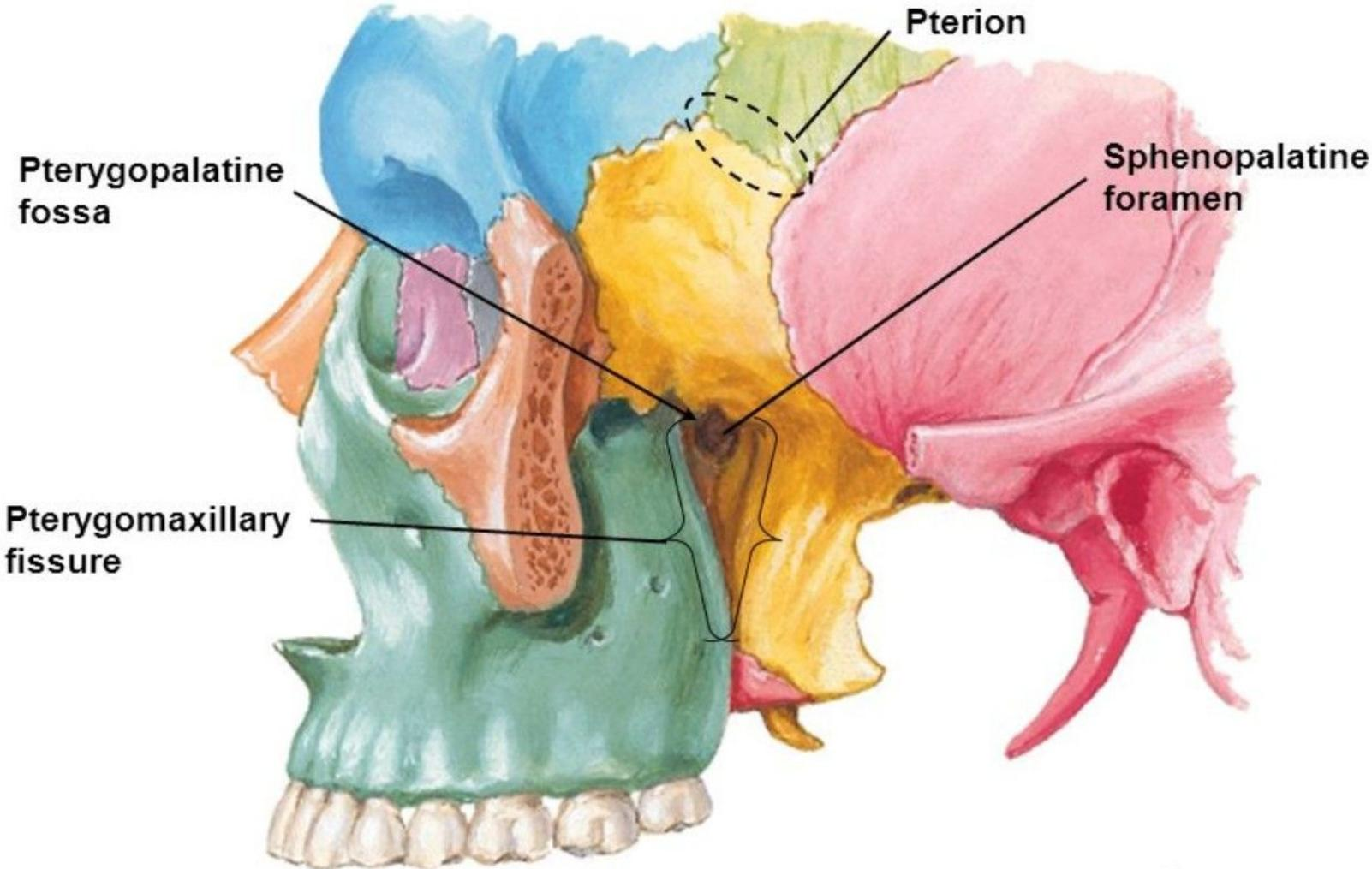

F. Netter  
M.D.  
© IBN

