

## MRI Report

Name: MD.Sifat Hossain

Age: 22

---

Voxel Dimensions: (1.0, 1.0, 1.0) mm

Voxel Volume: 1.00 mm<sup>3</sup>

---

Tumor Volumes States (in mm<sup>3</sup>):

---

Blank Space or No Tumor (BT): 2070016.00 mm<sup>3</sup>

Necrotic and Non-enhancing tumor core(NCR/NET): 6941.00 mm<sup>3</sup>

Peritumoral edema(ED): 15615.00 mm<sup>3</sup>

Enhancing tumor (ET): 4580.00 mm<sup>3</sup>

---

Tumor Volumes State Percentages (of total tumor volume):

---

Necrotic and Non-enhancing tumor core(NCR/NET): 25.58 %

Peritumoral edema(ED): 57.54 %

Enhancing tumor (ET): 16.88 %

---

Total Tumor Volume (excluding Blank Space or No Tumor (BT)): 27136.00 mm<sup>3</sup>

# Tumor Analysis Report



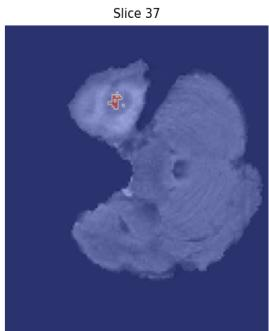

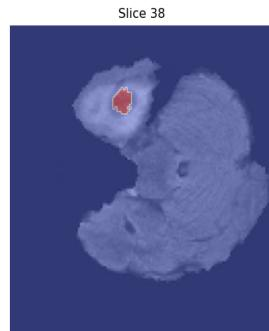

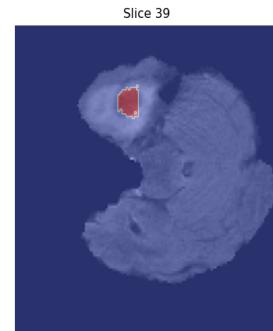

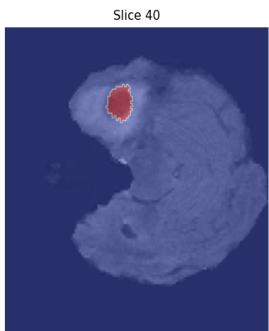

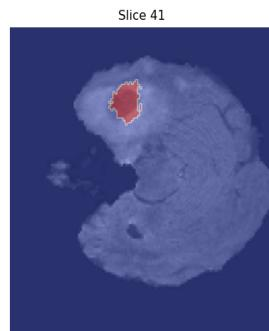

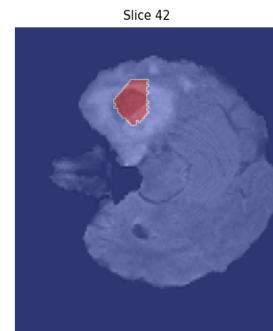

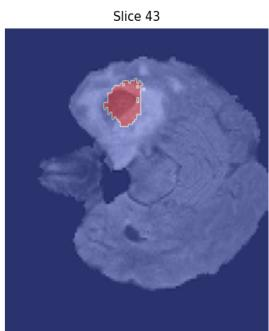

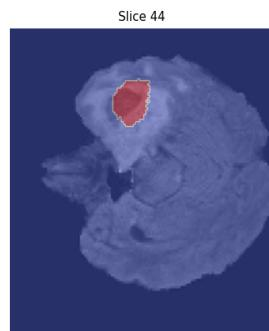

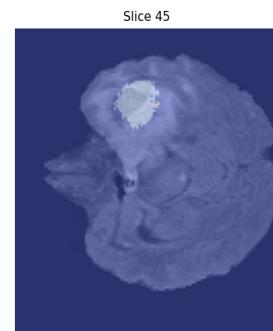

# Tumor Analysis Report



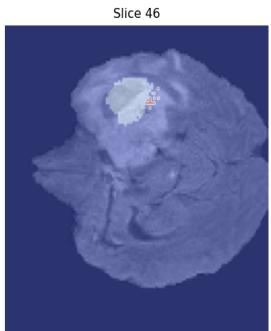

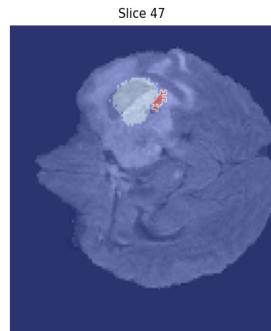

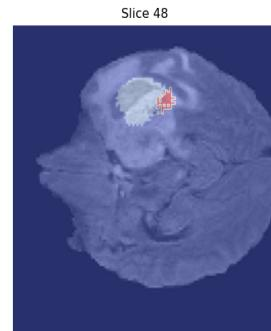

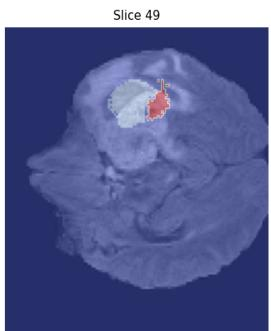

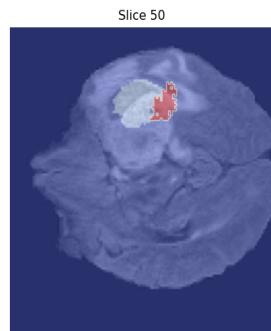

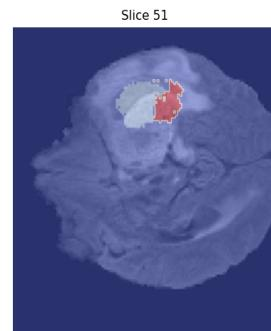

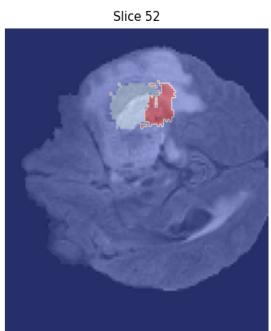

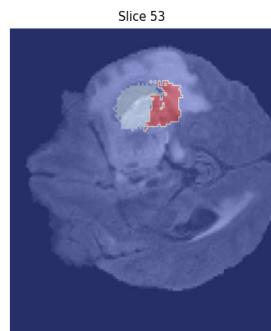

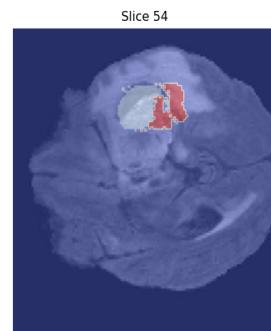

# Tumor Analysis Report



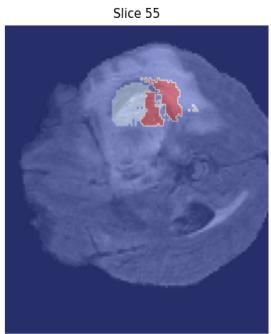

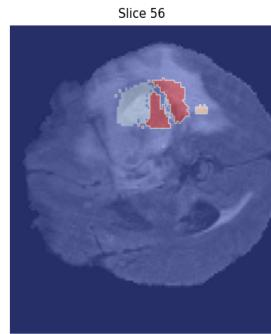

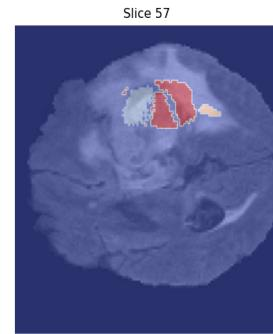

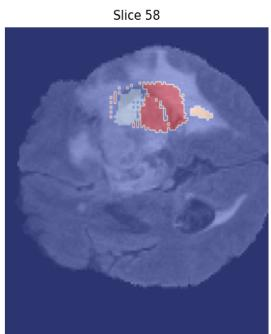

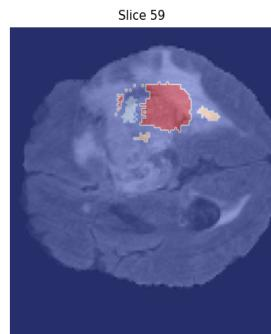

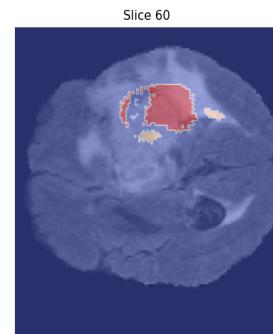

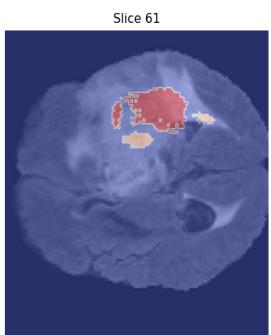

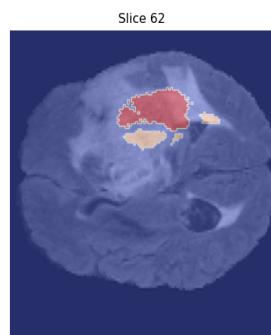

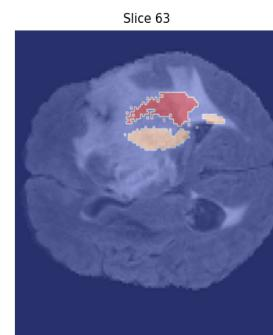

# Tumor Analysis Report



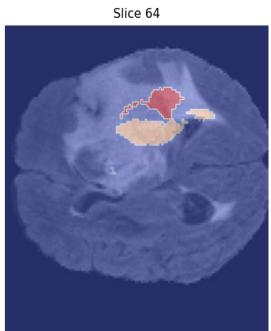

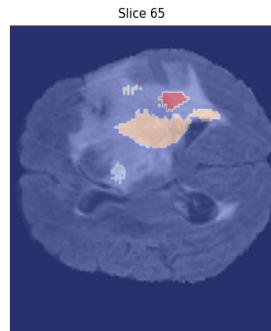

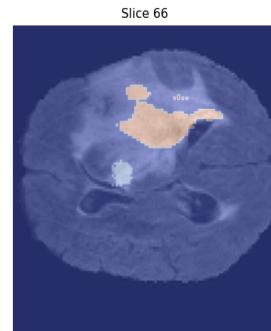

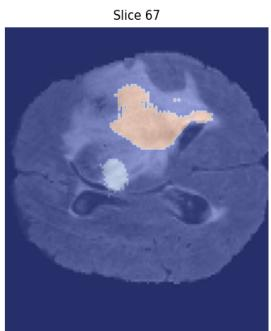

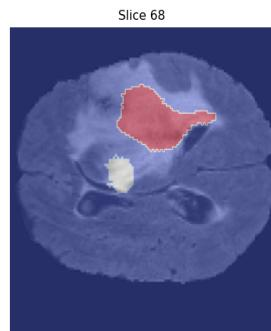

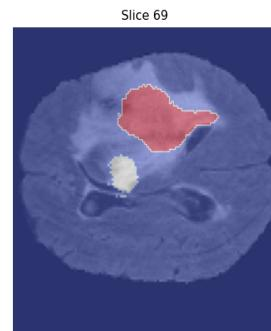

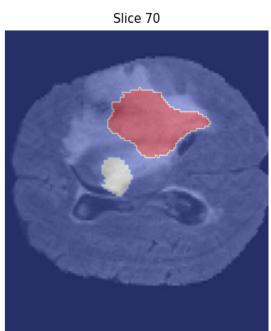

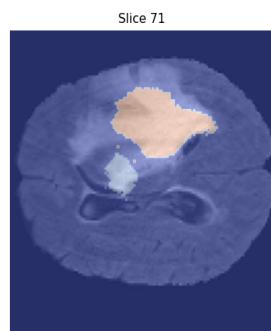

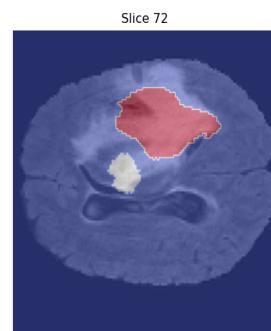

# Tumor Analysis Report



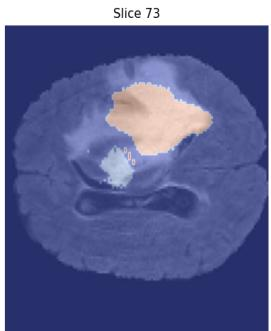

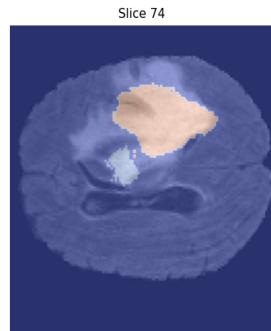

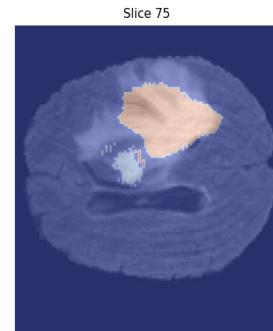

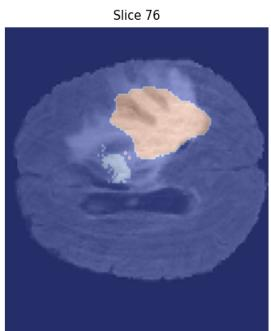

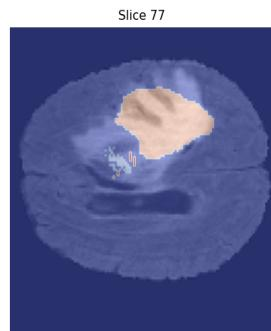

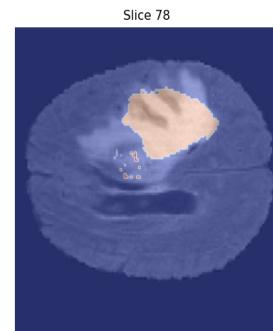

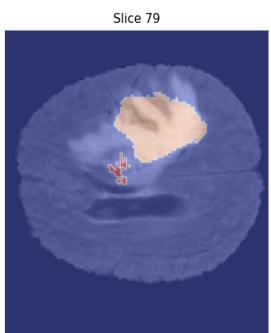

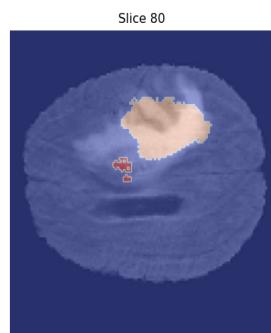

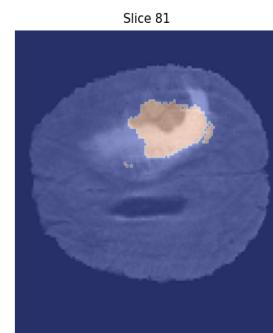

# Tumor Analysis Report

