sclerosis



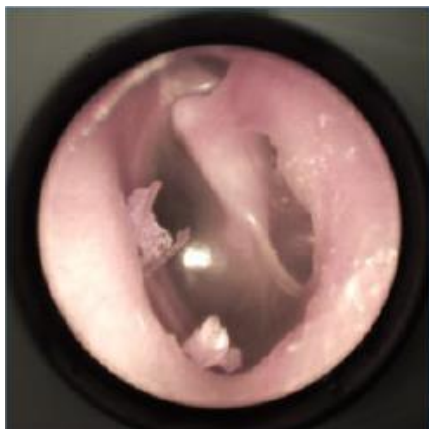

retraction



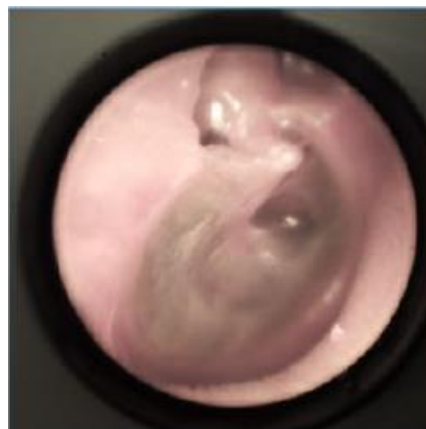

cholesteatoma



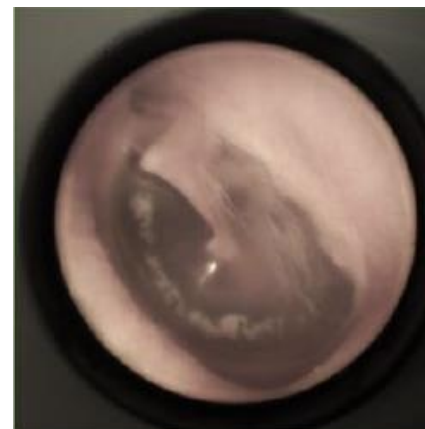

healthy



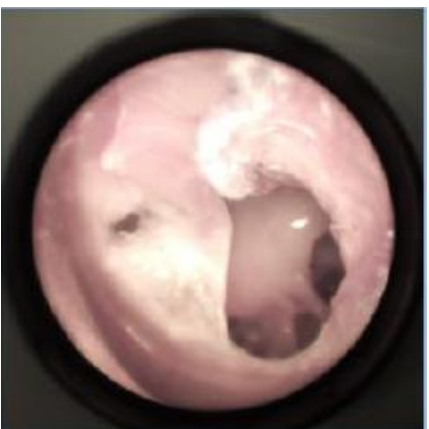

perforation



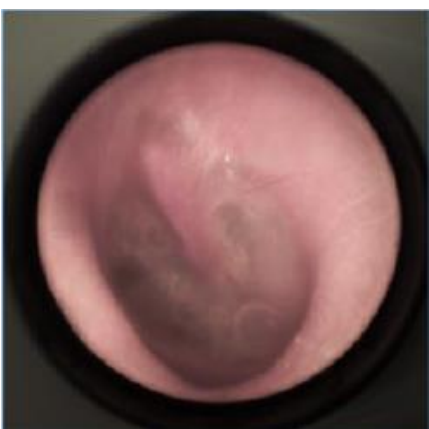

otitis media



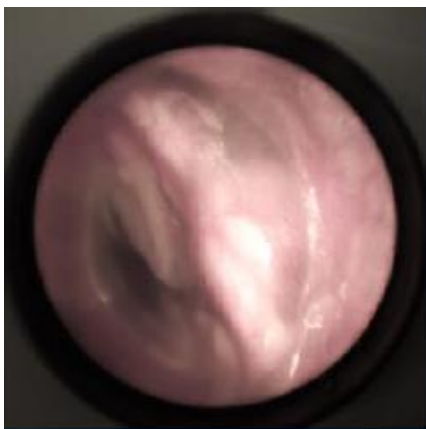

reconstruction