SYNTHETIC ILLUSTRATION · NOT A RADIOGRAPH · DeskGate dental showcase · not a real patient record

BRIGHTARC DENTAL EHR · IMAGING

Full-mouth radiographic series (FMX) · 20-Aug-2026 · 18 images

Okafor, Daniel R. · DOB 07/22/1984 · Member ID SYN-DM-550219 · interpreted by Priya Raman, DDS (NPI 1234567893)

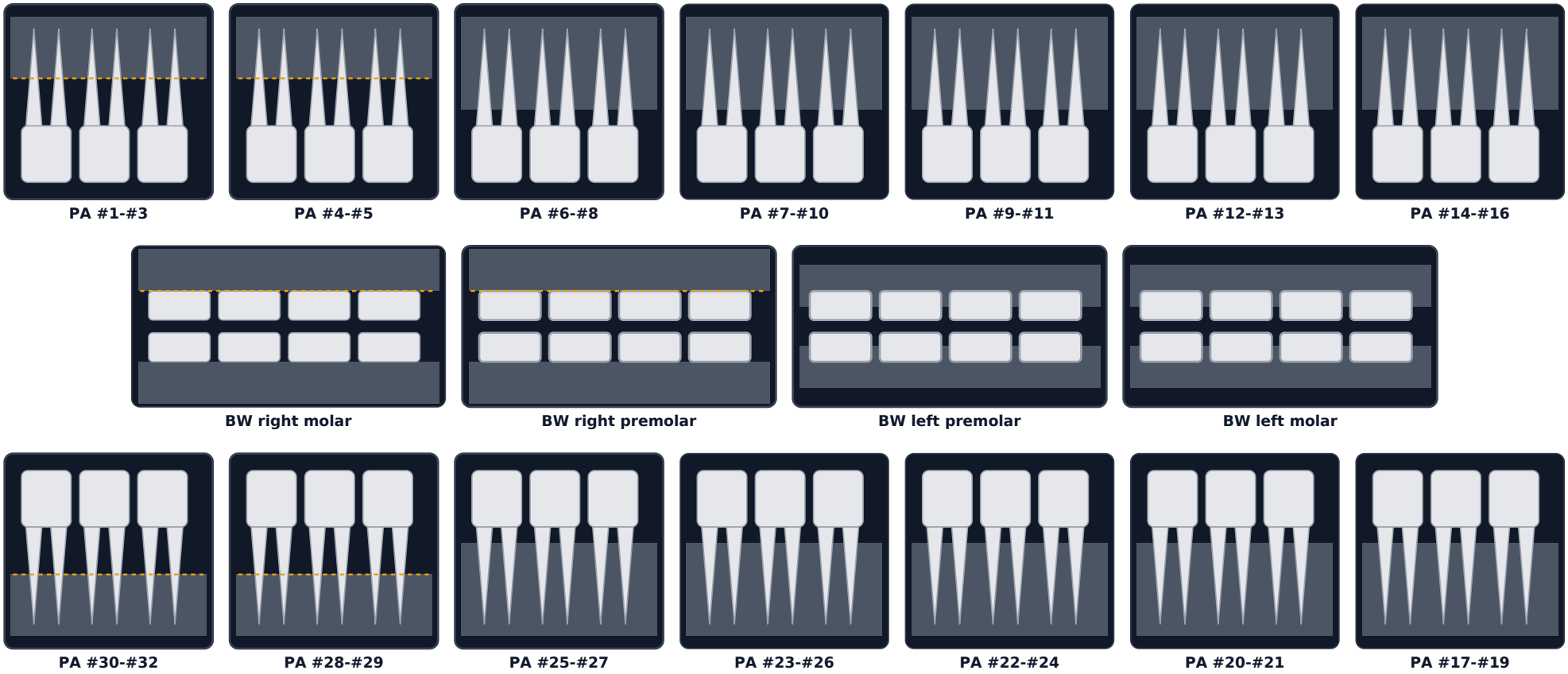

------ Bone level drawn lower where the series shows bone loss (upper right #2 to #5, lower right #28 to #31). Schematic only.

Radiographic findings

Full-mouth series (FMX) taken 20-Aug-2026 shows horizontal bone loss of 30 to 40% at teeth #2 to #5 and #28 to #31, with subgingival calculus on #3, #30 and #31. Other quadrants: bone levels within normal limits.