

BRAIN TUMOR ANALYSIS REPORT

REPORT NO: qefq3f

SCAN DATE: 14/8/2023

PATIENT ID: q3f13f

ANALYSIS DATE: 21/8/2023

PATIENT AGE: 19

IMAGE TYPE: MRI - T1, T2 and FLAIR

RESULTS

QUALITATIVE RESULTS:

Name Of the Pathology: Astrocytoma

Grade: G3

Idh Status: Mutant

MGMT: Unmethylated

1p/19q Codeletion Status: Codeleted

VISUAL RESULTS:

Segmented Region of Interest (ROI)



Heatmap - GRADCAM

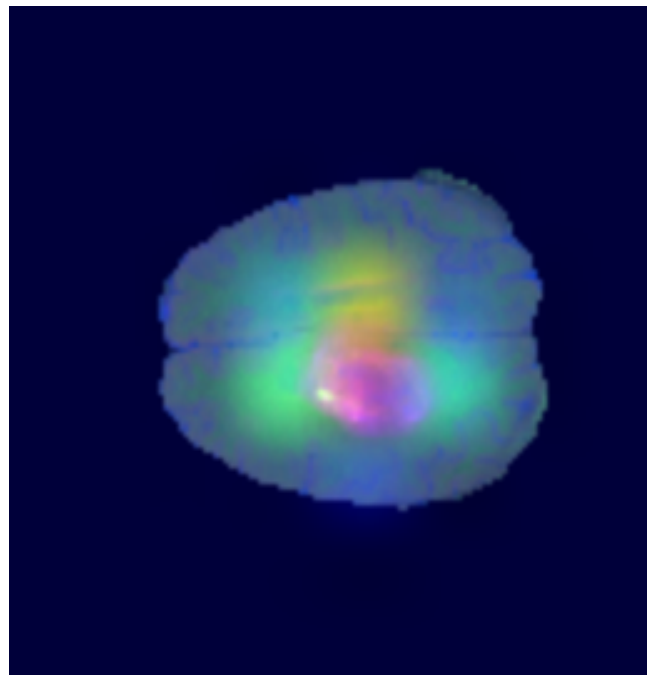

****Note- The necrotic, edema and active centers of the tumor are represented by red, yellow and green colors respectively. ****