

BRAIN TUMOR ANALYSIS REPORT

REPORT NO: 13001369

SCAN DATE: 12 / 2 / 2004

PATIENT ID: 9-11-ak47

ANALYSIS DATE: 19/8/2023

PATIENT AGE: 23

IMAGE TYPE: MRI - T1, T2 and FLAIR

RESULTS

QUALITATIVE RESULTS:

Name Of the Pathology: Astrocytoma

Grade: G3

Idh Status: Mutant

MGMT: Unmethylated

1p/19q Codeletion Status: Codeleted

VISUAL RESULTS:

Segmented Region of Interest (ROI)



Heatmap - GRADCAM



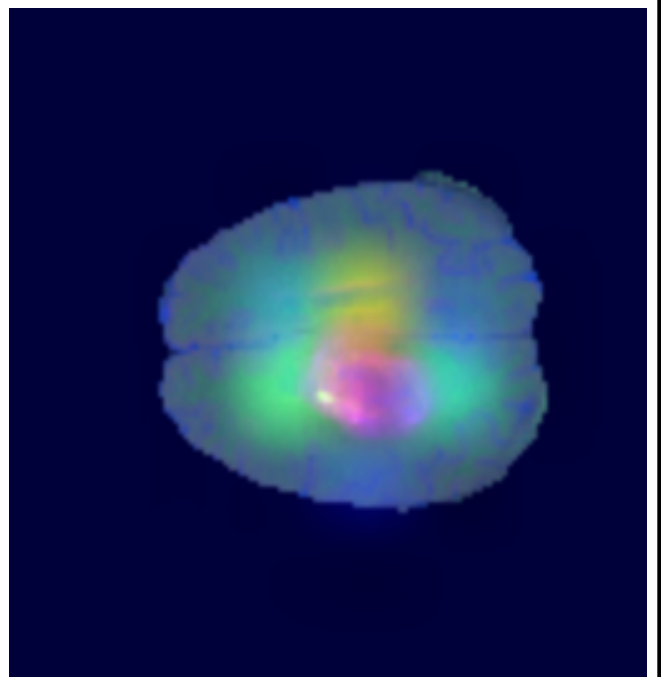

****Note- The necrotic, edema and active centers of the tumor are represented by red, yellow and green colors respectively. ****