

Diabetic Retinopathy Screening Report

Generated on: 30 October 2025, 01:32 AM

Physician Information

Physician: sakshi joshi

Medical ID: 1001

Hospital/Clinic: Apex Hospital

Patient Details

Patient Name: devashri shastri

Patient ID (Email): devashri@gmail.com

Age: 20

Gender: Female

Diabetes Duration: 5

Blood Pressure: 100

Screening Results

Left Eye Diagnosis: No_DR

Right Eye Diagnosis: Moderate

Overall Assessment: Moderate

Fundus Images

Left Eye:



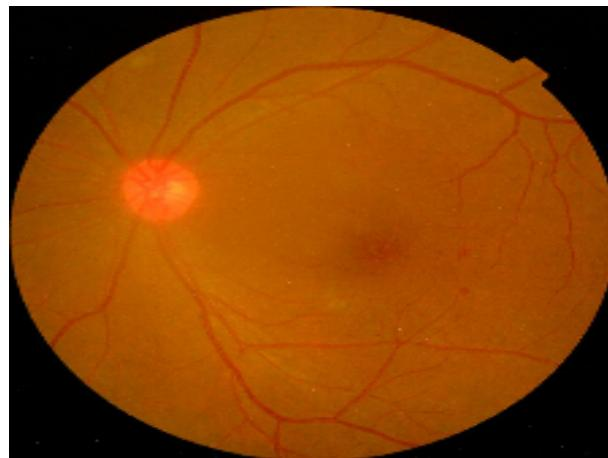

Right Eye:



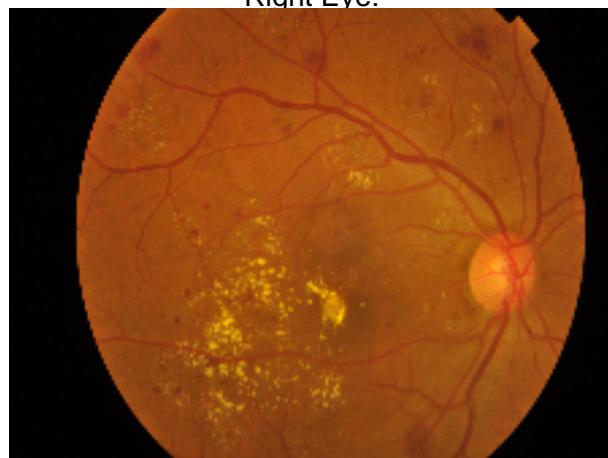

Disclaimer: This AI-generated report is a screening tool and not a substitute for a comprehensive examination by an ophthalmologist.