

Diabetic Retinopathy Screening Report

Generated on: 08 November 2025, 02:25 PM

Physician: sakshi joshi

Medical ID: 1001

Hospital/Clinic: Apex Hospital

Patient Name: sayee patne

Patient Email: sayee@gmail.com

Age: 30

Gender: Female

Patient Medical Information

Diabetes Duration: 5

Blood Pressure: 120

Medications:

Other Conditions:

Screening Results

Left Eye Diagnosis: Moderate

Right Eye Diagnosis: Moderate

Overall Assessment: Moderate

Fundus Images

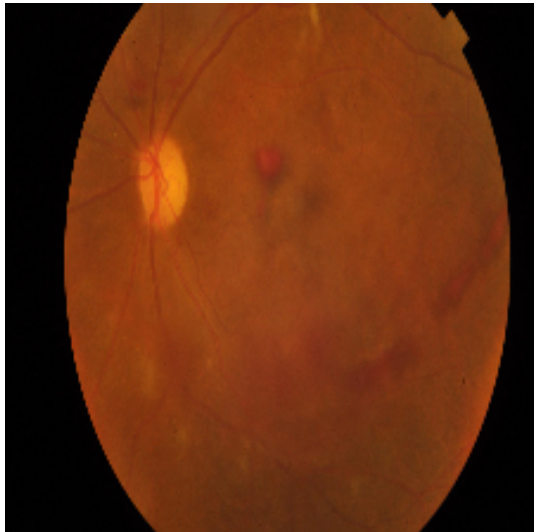

Left Eye

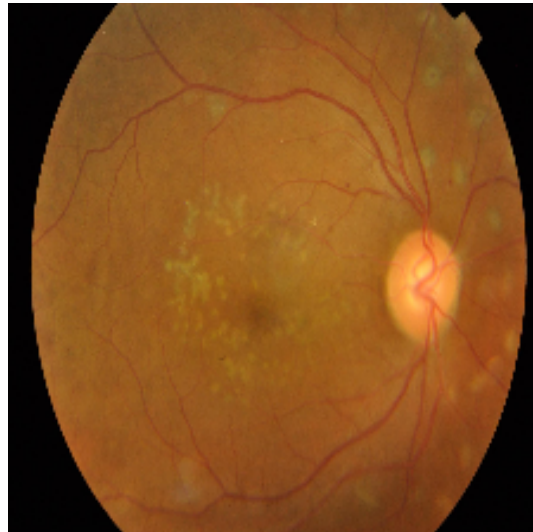

Right Eye

Disclaimer: This AI-generated report is a screening aid and not a substitute for a detailed ophthalmic examination.