

Diabetic Retinopathy Screening Report

Generated on: 08 November 2025, 02:15 PM

Physician sakshi joshi
Medical ID 1001
Hospital/Clinic Apex Hospital

Patient Name siddhi deshpande
Patient ID (Email) siddhi@gmail.com
Age 30
Gender Female
Report ID 60bc7c57-1d4a-4dfe-b28c-47a67d721ced

Patient Medical Information

Diabetes Duration 10
Blood Pressure 120

Screening Results

Left Eye Diagnosis Moderate
Right Eye Diagnosis Moderate

Overall Assessment: Moderate

Fundus Images

Left Eye



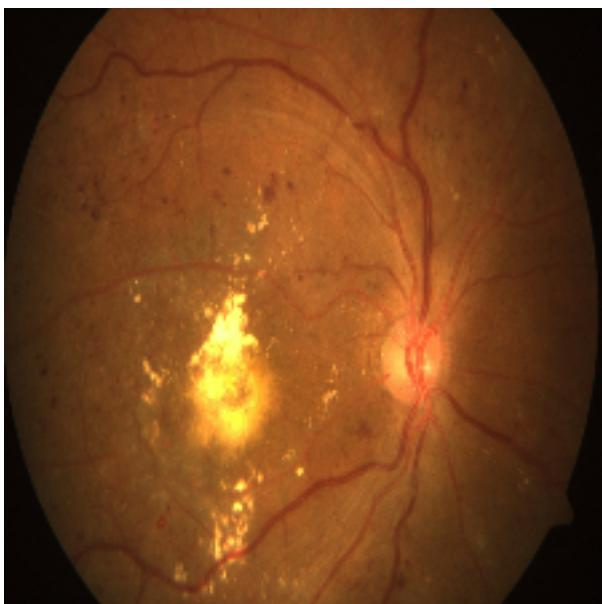

Right Eye



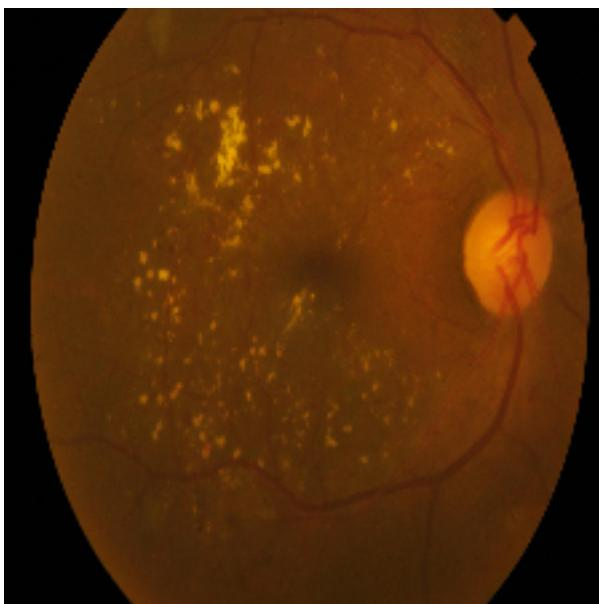

Disclaimer: This AI-generated report is a screening aid and not a substitute for a comprehensive ophthalmic examination.