

Diabetic Retinopathy Screening Report

Generated on: 08 November 2025, 02:43 PM

Physician

sakshi joshi

Medical ID

1001

Hospital/Clinic

Apex Hospital

Patient Details

Name: kalpesh Kulkarni

Patient ID (Email): kalpesh@gmail.com

Age: 20

Gender: Male

Patient Medical Information

Diabetes Duration: 2

Blood Pressure: 100

Medications: merformin

Other Conditions: hypertension

Screening Results

Left Eye Diagnosis: Mild

Right Eye Diagnosis: Moderate

Overall Assessment: Moderate

Fundus Images



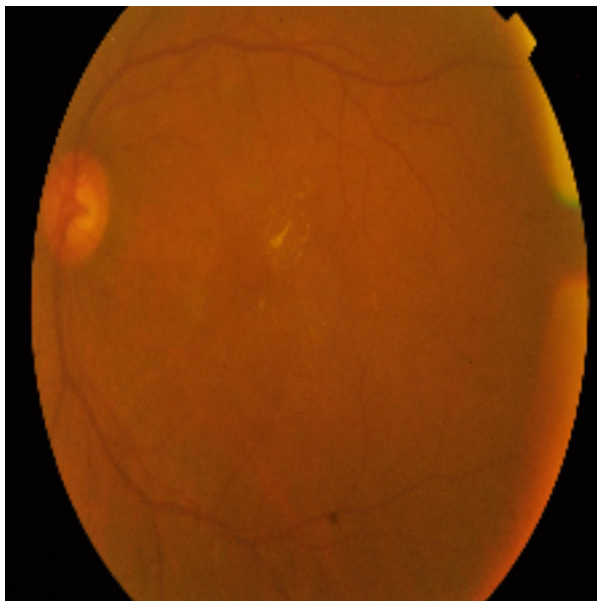

Left Eye



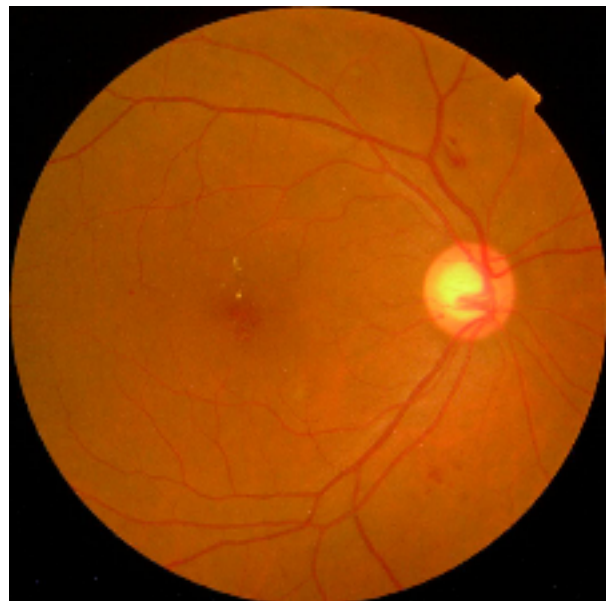

Right Eye

Disclaimer: This AI-generated report is a screening aid and not a substitute for a detailed ophthalmic examination.