

Diabetic Retinopathy Screening Report

Generated on: 30 October 2025, 02:10 AM

Physician Information

| | |
|------------------|---------------|
| Physician: | sakshi joshi |
| Medical ID: | 1001 |
| Hospital/Clinic: | Apex Hospital |

Patient Details

| | |
|---------------------|--------------------|
| Patient Name: | devashri shastri |
| Patient ID (Email): | devashri@gmail.com |
| Age: | 20 |
| Gender: | Female |
| Diabetes Duration: | 5 |
| Blood Pressure: | 100 |

Screening Results

| | |
|----------------------|----------|
| Left Eye Diagnosis: | Moderate |
| Right Eye Diagnosis: | Moderate |

Overall Assessment: Moderate

Fundus Images

Left Eye:



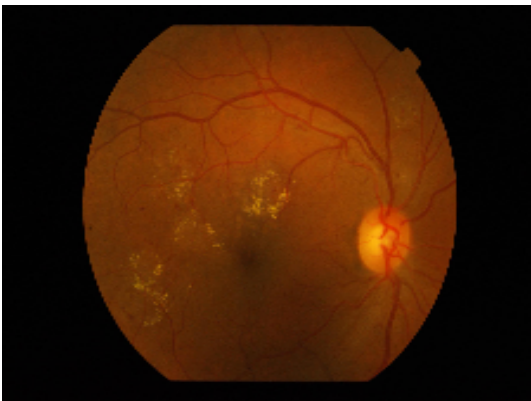

Right Eye:



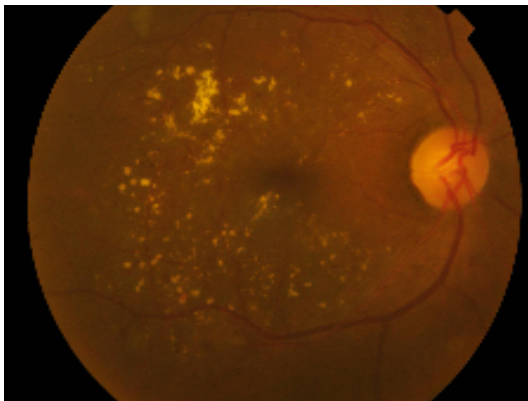

Disclaimer: This AI-generated report is a screening tool and not a substitute for a comprehensive examination by an ophthalmologist.