

Patient Report

Patient Name: John Doe

Patient ID: 123456

Date: July 15, 20XX

Findings

The eye x-ray examination reveals normal structures and features within the ocular region. The sclera and cornea exhibit healthy integrity with no visible abnormalities. The anterior chamber shows adequate depth, and the iris appears symmetrical and well-defined.

Possible Diseases

- Cataract.
- Glaucoma.
- Amblyopia.
- Strabismus.
- Age-Related Macular Degeneration.

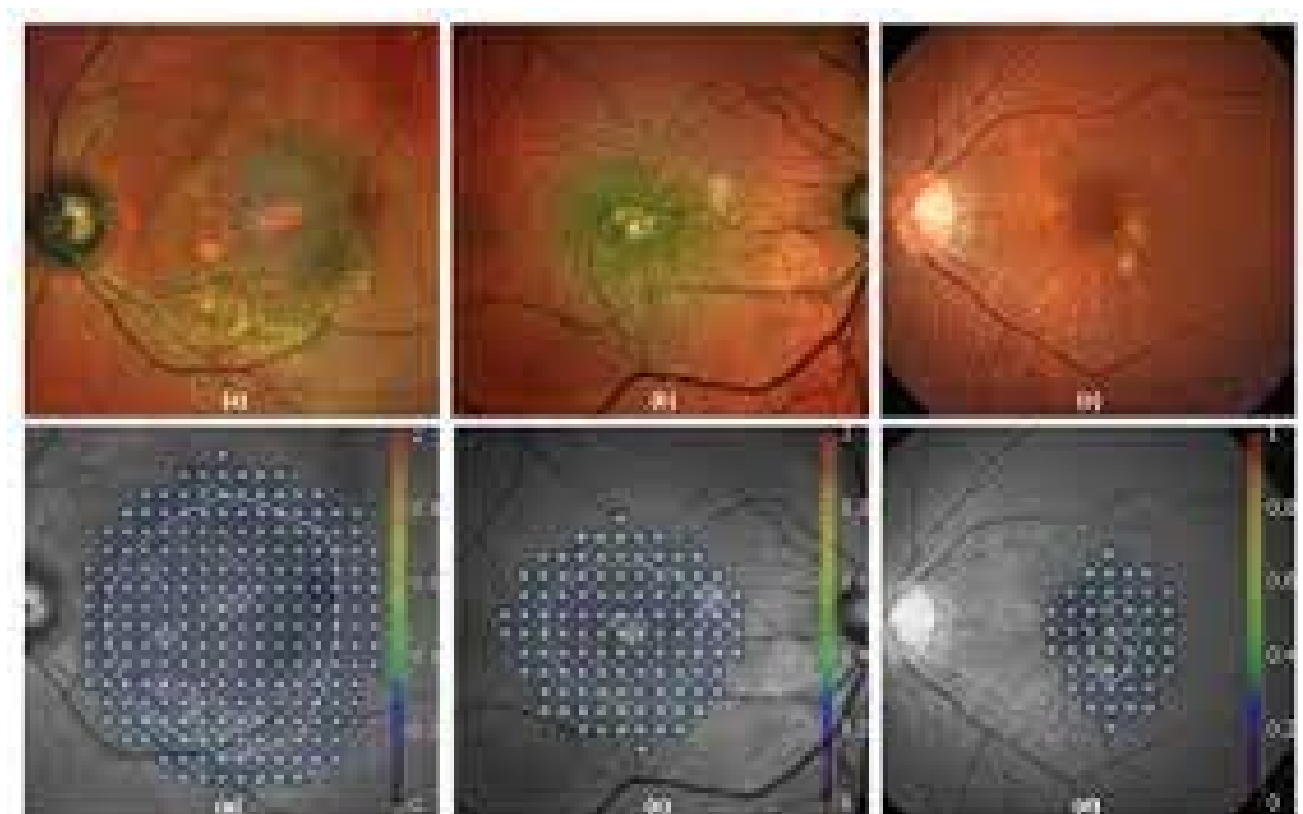

Patient ID	Patient Name	Report Date
123456	John Doe	July 15, 20XX
789012	Jane Smith	August 3, 20XX
567890	Michael Brown	September 21, 20XX